Arg Neuropsiquiatr 2011;69(4):724

Hyperintense basal ganglia on MR imaging in hematopoietic stem cell transplantation recipient

Plínio M.G. de Lima¹, Flávia Z. Piazera², Marco A. Bitencourt², Elenaide C. Nunes², Juliane Morando², Sérgio C. Fortier², Adriana Koliski², Ricardo Pasquini², Jorge Zavala¹, Hélio A.G. Teive¹

A 13-year-old boy presented seizures on day +37 after allogenic hematopoietic stem cell transplantation (HSCT) for Fanconi anemia. After HSCT this patient had received total parental nutrition (TPN) for 21 days. Neurological examination was normal. A MRI of the brain (Figure A-B) showed symmetric areas of hyperintensity in the basal ganglia. Serum manganese (Mn) was $7.7 \,\mu\text{g/L}$ (reference value <3.3 $\,\mu\text{g/L}$).

Basal ganglia Mn deposition, associated to elevated blood Mn levels, has been described in children receiving long-term TPN^{1-3} .

REFERENCES

- Fell JM, Reynolds AP, Meadows N, et al. Manganese toxicity in children receiving long-term parenteral nutrition. Lancet 1996;347:1218-1221.
- 2. Quaghebeur G, Taylor WJ, Kingsley DPE. MRI in children receiving total parenteral nutrition. Neuroradiology 1996;38:680-683.
- 3. Kim Y. Neuroimaging in manganism. Neurotoxicology 2006;27:369-372.

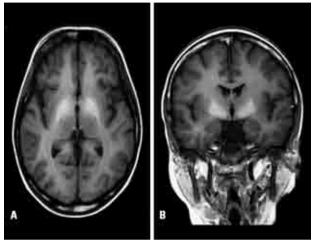

Figure. [A] Axial and [B] Coronal T1-weighted MRI of the brain, showed bilateral, symmetric, areas of hyperintensity in the basal ganglia

HIPERINTENSIDADE NOS GÂNGLIOS DA BASE EM RESSONÂNCIA MAGNÉTICA DO CRÂNIO EM PACIENTE PÓS-TRANSPLANTE DE CÉLULAS TRONCO HEMATOPOIÉTICA.

Internal Medicine Department, Hospital de Clínicas, Federal University of Paraná, Curitiba PR, Brazil: ¹Neurology; ²Bone Marrow Transplantation Services.

Correspondence: Hélio A.G. Teive - Rua General Carneiro 1103/102 - 80060-150 Curitiba PR - Brasil. E-mail: hagteive@mps.com.br

Received 12 March 2011. Accepted 31 March 2011.