## Isolated involvement of external capsules and claustrum in status epilepticus

Acometimento isolado da cápsula externa e claustro no status epilepticus

Rodrigo Alencar e SILVA<sup>1</sup>, Thadeu Alexandre Paulino de SOUSA<sup>2</sup>

A 16-year-old previously-healthy girl started with one episode of fever and loss of consciousness a month earlier. After 15 days, she complained of a short-term memory impairment and six days later presented with status epilepticus. Cerebrospinal fluid, including PCR for *herpes virus*, was normal. Brain MRI revealed hyperintensities lesions in bilateral external capsules and claustrum, which disappeared four months later (Figure). The occurrence of external capsule and claustrum lesions secondary to status epilepticus has been described in few cases<sup>1,2</sup>. Transient cognitive and behavioral disturbances have been reported, and claustrum lesions may also be a clue for autoimmune epilepsy<sup>1</sup>.

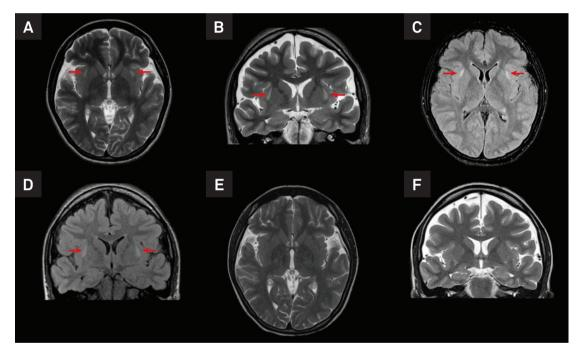

**Figure.** Axial (A/C) and coronal (B/D) T2-weighted and FLAIR MRI sequences – hyperintensities in bilateral external capsules and claustrum. Diffusion-weighted MRI images were unremarkable. Axial and coronal T2-weighted (E/F) MRI sequence showed no abnormalities at the four-month follow up.

## References

- Steriade C, Tabg-Wai D.F, Krings T, Wennberg. Claustrum hyperintensities: A potencial clue to autoimmune epilepsy. Epilepsia Open 2017 Aug;2(4):476-80. https://doi.org/10.1002/epi4.12077
- Hwang K.J, Park K, Yoon S.S, Ahn T. Unusual lesion in the bilateral external capsule following status epilepticus: a case report. J Epilepsy Res. 2014 Dec;4(2):88-90. https://doi.org/10.14581/jer.14019

<sup>1</sup>Universidade Federal do Rio Grande do Norte, Hospital Universitário Onofre Lopes, Natal RN, Brasil; <sup>2</sup>Hospital Monsenhor Walfredo Gurgel, Natal RN, Brasil.

Rodrigo Alencar e Silva (iD) https://orcid.org/0000-0002-3311-0164

Correspondence: Rodrigo Alencar e Silva; Rua Henri Koster, 1029 / apt.1202 Tirol; 59015-090 Natal RN, Brasil. E-mail: alencar-rodrigo@hotmail.com Conflict of interest: There is no conflict of interest to declare.

Received 09 October 2018; Received in final form 01 January 2019; Accepted 01 February 2019.