Surgical Treatment of Pseudoaneurysm of the Ascending Aorta in a Patient with Sepsis

Igor Zivkovic¹, MD; Stefan Stankovic¹, MD; Stasa Krasic², MD; Miodrag Peric¹, MD, PhD; Ivan Stojanovic¹, MD, PhD

DOI: 10.21470/1678-9741-2020-0258

Abstract

Pseudoaneurysm of the ascending aorta (PAA) is a hazardous and potentially fatal cardiovascular disease. This condition is caused by the rupture of at least one layer of the vessel and contained by the remaining vascular layers or the surrounding mediastinal structures. We presented the surgical treatment of a patient with sepsis and large PAA and brachiocephalic trunk, which was compressing the brachiocephalic trunk leading to syncope. Keywords: Aneurysm, False. Brachiocephalic Trunk. Aorta.

Sepsis. Cardiovascular Diseases. Syncope.

Abbreviations, acronyms & symbols	
СРВ	= Cardiopulmonary bypass
MSCT	= Multi-slice computed tomography
PAA	= Pseudoaneurysm of the ascending aorta
RBC	= Red blood cells
WBC	= White blood cells

INTRODUCTION

Pseudoaneurysm of the ascending aorta (PAA) is a hazardous and potentially fatal condition. This disease is caused by the rupture of at least one layer of the vessel and contained by the remaining vascular layers or the surrounding mediastinal structures^[1]. The incidence of PAA is less than 1%^[2]. The etiology of PAA is related to previous cardiac surgery procedures, and the most common place of occurrence is at the aortic cannulation site. The proximal and distal aortic anastomoses are also common^[3]. The location of PAA produces different clinical symptomatology; the most common symptoms are chest

pain, pulsatile mass in the chest, compression of mediastinal structures, syncope^[4].

We describe the surgical treatment of a patient with sepsis and large a pseudoaneurysm of the aortic arch and brachiocephalic trunk.

CASE PRESENTATION

Clinical Data

A 62-year-old female patient, agitated, disorientated, with hypothyroidism and hypertension, was hospitalized due to a syncopal episode. The clinical examination was inadequate due to hemodynamic instability.

Laboratory Analysis

Upon arrival, laboratory analyses showed WBC 35×109/L, hematocrit 25%, RBC 3,2×109/L, C-reactive protein level 418.9 mg/L, procalcitonin level 0.7 ng/mL, lactate dehydrogenase value was 746 U/L, and body temperature was 33°C, which led to a diagnosis of sepsis.

Correspondence Address: **Igor Zivkovic** Dhttps://orcid.org/0000-0001-9601-4201 Department of cardiac surgery, Dedinje Cardiovascular Institute Heroja Milana Tepica 1, Belgrade, Serbia - Zip code: 11000 E-mail: igor88zivkovic@gmail.com

Article received on May 3rd, 2020. Article accepted on May 29th, 2020.

¹Department of Cardiac Surgery, Dedinje Cardiovascular Institute, Belgrade, Serbia. ²Department of Cardiology, Mother and Child Health Institute of Serbia, Belgrade, Serbia.

This study was carried out at the Department of Cardiac Surgery, Dedinje Cardiovascular Institute, Belgrade, Serbia.

Echocardiography

The echocardiography showed a 20-mm pericardial effusion and the color Doppler scan showed passable internal and external carotid arteries as well as vertebral arteries; however, left internal jugular and subclavian veins showed the presence of sizeable fresh coagulum. The aortic root was of regular dimension, and the ascending aorta was 39 mm, without sings of aortic dissection. To make the diagnosis, a multi-slice computed tomography (MSCT) was performed.

Multi-Slice Computed Tomography (MSCT)

Computed tomography with contrast agent was performed and a 58×58 mm PAA with a 10 mm proximal neck, partially deriving from the aorta and partially from the brachiocephalic trunk, was discovered (Figure 1A and B). It contained a 22-mm circumferential coagulum, which was in sternal contact and compressing the brachiocephalic trunk. Due to the high risk of rupture of the pseudoaneurysm, it was decided that the patient undergoes surgery despite the septic condition.

TECHNICAL DESCRIPTION

Cardiopulmonary bypass (CPB) was instituted by right femoral artery perfusion and right femoral venous drainage. After median sternotomy, the mediastinal swab was performed due to the presence of adhesions and suspicion of an inflammatory process.

The patient's body temperature decreased to 25°C, and the aneurysm was incised during a hypothermic circulatory arrest. Surgical repair was performed with Dacron patch, which was placed and fixed in the part of the aortic arch where the brachiocephalic trunk separates from the aorta. Due to the poor quality of the brachiocephalic trunk tissue, debranching and reconstruction of the trunk with Dacron tubular were performed (Figure 2). De-airing maneuvers were performed, cardiopulmonary bypass was reestablished, and rewarming was carried out.

Postoperative Outcome

Postoperatively, there were no neurological or ischemic complications. The patient's blood analyses showed inflammatory factors decreasing; however, body temperature was back to normal. Hemoculture was obtained, and the patient was given empirical antibiotic therapy. After five days, hemoculture came back negative. Control computed tomography scan showed retrosternal air and fluid collection, as well as a 10-mm pericardial effusion with no signs of extravasation (Figure 3). The patient was discharged from the hospital on the 20th postoperative day with no signs of pericardial effusion or extravasation, and laboratory results were within the normal range. The control

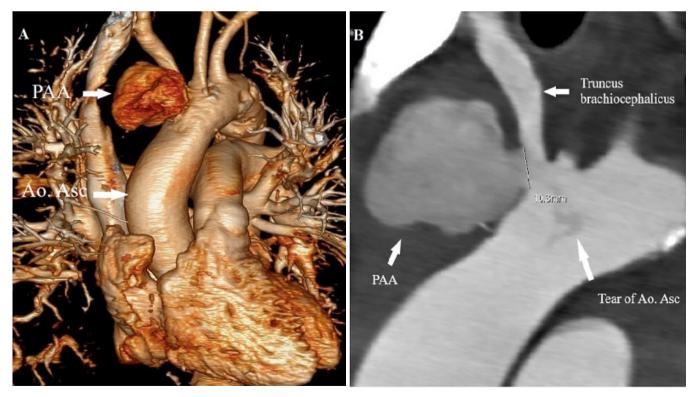

Fig. 1 - (A) MSCT volume rendering reconstruction showed a PAA near to the origin of the truncus brachiocephalicus. (B) MSCT scan reveals a 58 mm×58 mm PAA and truncus brachiocephalicus.

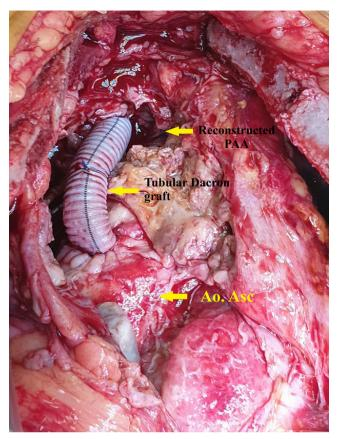

Fig. 2 - Surgical view of the reconstructed ascending aorta and truncus brachiocephalicus.

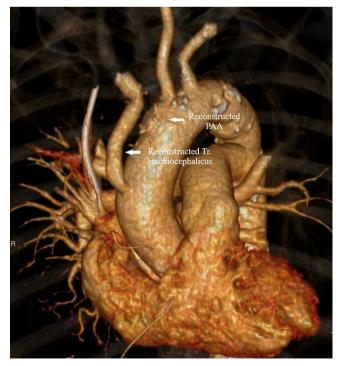

Fig. 3 - MSCT scan examination after surgical reconstruction of ascending aorta and truncus brachiocephalicus.

echocardiography one month after hospital discharge was normal.

DISCUSSION

PAA results from transmural rupture of the aortic wall, whit leakage contained by the surrounding structures^[2,5]. The predisposing factors for PAA were the dissection of the native aorta, infection, connective tissue disorders, preoperative chronic hypertension, aortic calcification, infections, vasculitis, and rupture of the aortotomy site^[6]. The incidence of PAA is less than 1%, and mortality in these patients is high^[2]. Due to the high risk of rupture, a pseudoaneurysm requires an immediate operation when diagnosed. Untreated patients had a high mortality rate of 29 to 46% due to fatal bleeding^[7]. About 20% of patients with PAA had sepsis-related symptoms^[5]. Our case had a similar clinical picture.

Despite recent reports of percutaneous exclusion of false aneurysms, surgery is still necessary in most cases and has presented definitive treatment options^[4].

PAA surgery is seldomly performed without technical challenges, even more in this specific case, considering that the patient was in a septic state. Even though there are different variations of establishing CPB when performing this type of surgery, femoro-femoral bypass and deep hypothermia have been widely used with satisfactory results^[7]. This strategy prevented PAA rupture during sternotomy and tissue preparation with following exsanguination^[2,5].

Aortic arch pseudoaneurysm is a life-threatening condition that requires immediate surgery. Even though the patient was in a septic state and the mortality rate is high, although there is a high risk of operative treatment, surgery could be performed with satisfactory results.

No financial support. No conflict of interest.

Authors' roles & responsibilities

- IZ Substantial contributions to the conception or design of the work; or the acquisition, analysis, or interpretation of data for the work; final approval of the version to be published
- SS Substantial contributions to the conception or design of the work; or the acquisition, analysis, or interpretation of data for the work; final approval of the version to be published
- SK Drafting the work or revising it critically for important intellectual content; final approval of the version to be published
- MP Final approval of the version to be published
- IS Agreement to be accountable for all aspects of the work in ensuring that questions related to the accuracy or integrity of any part of the work are appropriately investigated and resolved; final approval of the version to be published

REFERENCES

- Sullivan KL, Steiner RM, Smullens SN, Griska L, Meister SG. Pseudoaneurysm of the ascending aorta following cardiac surgery. Chest. 1988;93(1):138-43. doi:10.1378/chest.93.1.138.
- 2. Atik FA, Navia JL, Svensson LG, Vega PR, Feng J, Brizzio ME, et al. Surgical treatment of pseudoaneurysm of the thoracic aorta. J Thorac Cardiovasc Surg. 2006;132(2):379-85. doi:10.1016/j.jtcvs.2006.03.052.
- Parihar B, Choudhary LS, Madhu AP, Alpha MK, Thankachen R, Shukla V. Pseudoaneurysm of ascending aorta after aortic valve replacement. Ann Thorac Surg. 2005;79(2):705-7. doi:10.1016/j.athoracsur.2003.09.125.
- 4. Krasic SD, Zivkovic IS, Kovacevic Z, Vukomanovic V. Double pseudoaneurysms of the aortic bulbus after aortic valve replacement

surgery. Kardiochir Torakochirurgia Pol. 2019;16(3):141-3. doi:10.5114/kitp.2019.88606.

- Katsumata T, Moorjani N, Vaccari G, Westaby S. Mediastinal false aneurysm after thoracic aortic surgery. Ann Thorac Surg. 2000;70(2):547-52. doi:10.1016/s0003-4975(00)01300-x.
- Saad NE, Saad WE, Davies MG, Waldman DL, Fultz PJ, Rubens DJ. Pseudoaneurysms and the role of minimally invasive techniques in their management. Radiographics. 2005;25 Suppl 1:S173-89. doi:10.1148/ rg.25si055503.
- 7. Jung TE, Lee DH. Surgery for pseudoaneurysm of the ascending aorta under moderate hypothermia. J Cardiothorac Surg. 2011;6:125. doi:10.1186/1749-8090-6-125.



This is an open-access article distributed under the terms of the Creative Commons Attribution License.