Filling the nasal dorsum with Gore-tex in rhinoplasties

Uso do Gore-tex para preenchimento do dorso nasal em rinoplastias

Rodrigo Otávio Gontijo
Tostes¹
Felipe Pacheco Martins
Ferreira²
João Carlos Cisneiros
Guedes de Andrade Júnior²
José Cesário da Silva
Almada Lima²
Patrícia Noronha de
Almeida²
Alexandre Alcides Mattos
de Meira²
Eduardo de Melo Ferreira³
Anna Cristina de Freitas
Coelho³

ABSTRACT

Background: Many autogenous and exogenous materials have been frequently used for the production of grafts and implants in rhinoplasties. The ideal graft or implant should be biocompatible, biointegrated, non-absorbable, and easily moldable and should not cause an inflammatory response. Gore-tex, an expandable form of polytetrafluoroethylene (PTFE) has been used since the 1970s for vascular graft production. Although Gore-tex is extremely versatile and has extensive uses and low complication rates, the demonstration of Gore-tex use in aesthetic surgery is very limited in medical literature. **Methods:** We performed a retrospective study of 7 patients who received Gore-tex implants in order to fill the nasal dorsum from January 2005 to December 2007. All patients were assessed for aesthetic and functional factors and for the presence or absence of complications. **Results:** All patients had good postoperative evolution, with great satisfaction in terms of aesthetic and functional aspects and no complications. **Conclusions:** Gore-tex is a satisfactory synthetic material as it is inexpensive, easily moldable, has good biocompatibility, and has shown no incidence of extrusion or infection in implants used for nasal dorsum filling in previously reported cases.

Keywords: Rhinoplasty. Polytetrafluoroethylene. Nose/surgery.

RESUMO

Introdução: Muitos materiais autógenos e exógenos vêm sendo utilizados com frequência para confecção de enxertos e implantes nas rinoplastias. O enxerto ou implante ideal deve ser biocompatível, biointegrável, não-absorvível, facilmente moldável e não deve causar resposta inflamatória. O Gore-tex, uma forma expansível do politetrafluoretileno (PTFE), é usado desde a década de 1970 na confecção de próteses vasculares. Apesar de seu uso ser extremamente versátil e extenso, oferecendo baixas taxas de complicação, a demonstração na literatura médica de seus resultados, quando usado na cirurgia estética, é muito restrita. Método: Realizado estudo retrospectivo sobre a evolução de 7 pacientes submetidos a implantes de Gore-tex visando ao preenchimento do dorso nasal, no período de janeiro de 2005 a dezembro de 2007. Todos os pacientes foram avaliados quanto a fatores estéticos e funcionais, e quanto à presença ou não de complicações. Resultados: Todos os pacientes tiveram boa evolução pós-operatória, com grande satisfação do ponto de vista estético e funcional, e sem complicações. Conclusões: O Gore-tex mostrou-se um material sintético satisfatório, de baixo custo, facilmente moldável, com boa biocompatibilidade e com incidência nula de extrusão ou infecção para implantes de preenchimento de dorso nasal nos casos apresentados.

Descritores: Rinoplastia. Politetrafluoretileno. Nariz/cirurgia.

Study conducted at Hospital Universitário São José and at Clínica Notre Dame, Belo Horizonte, MG, Brazil.

Submitted to SGP (Sistema de Gestão de Publicações/Manager Publications System) of RBCP (Revista Brasileira de Cirurgia Plástica/Brazilian Journal of Plastic Surgery).

> Received: June 15, 2011 Accepted: August 13, 2011

^{1.} Plastic surgeon, assistant professor of plastic surgery at Universidade Federal de Minas Gerais (UFMG), Belo Horizonte, MG, Brazil.

^{2.} Plastic surgeon, member of the Brazilian Society of Plastic Surgery (SBPC), Belo Horizonte, MG, Brazil.

^{3.} Resident practitioner of the Department of Plastic Surgery, Hospital Universitário São José (HUSJ), Belo Horizonte, MG, Brazil.

INTRODUCTION

Many autogenous and exogenous materials have been used for the production of grafts and implants in rhinoplasties.

The ideal graft or implant should be biocompatible, biointegrated, non-absorbable, and easily moldable and should not cause an inflammatory response.

Autogenous cartilage, especially septal cartilage, is still the most appropriate graft material for use in rhinoplasty, as it has biocompatibility, long-term stability and a low complication rate. The major limitation is its poor availability, as in cases of major trauma, secondary rhinoplasty, and non-Caucasian noses with relatively low and slightly convex nasal dorsa. In these cases, an alloplastic material is required for the implant^{1,2}.

Several alloplastic materials were used in the past in nasal surgery, such as Silastic, Proplast, and Plastipore. These materials had high rates of migration, reabsorption, extrusion, and infection. Other materials, such as Mersilene and Supramid, were difficult to remove when necessary³.

Polytetrafluoroethylene (PTFE) is widely accepted in the field of facial plastic surgery and reconstructive surgery⁴. The material has micropores with sizes ranging from $10~\mu m$ to $30~\mu m$, into which host cells penetrate, promoting suitable fixing of the implant and enabling easy removal when necessary. Results have showed that this material is, biocompatible, biointegrated, and does not induce inflammatory reactions in animal models¹.

Gore-tex, an expandable form of PTFE, was developed by Gore in mid-1960 and has been used since the 1970s for the manufacture of vascular grafts^{5,6}. This material was approved for use in facial plastic surgery in the United States by the Food and Drug Administration (FDA) in 1993⁷.

Although this material is extremely versatile and extensive, offering low complication rates, demonstration of its use is very limited in medical literature.

Here, we report our experience with Gore-tex for nasal dorsum filling.

METHODS

This is a retrospective study on the postoperative evolution of 7 patients who received Gore-tex implants to fill the nasal dorsum at Hospital Universitário São José and at Clínica Notre Dame (Belo Horizonte, MG) from January 2005 to December 2007.

All patients were assessed for subjective aesthetic and functional factors and for the presence or absence of complications.

The procedures were performed with the patient under general anesthesia (5 patients) or intravenous sedation (2

patients), with infiltration of an anesthetic solution with adrenaline in the area to be operated to enhance local hemostasis.

Exo-rhinoplasty was performed for 5 patients; endorhinoplasty for 1 patient; and for the remaining patient, an incision was made over a traumatic scar on the nasal dorsum.

Rhinoplasty was primary in 5 cases and secondary in 2 cases. Osteotomy was performed for 4 patients.

Each Gore-tex implant was prepared manually; the material was cut into progressively less wide sheets in order to form a pyramid and was stabilized with absorbable sutures (Figure 1).

Perioperative antibiotic prophylaxis was performed with cephalothin.

The implant was introduced through the periosteal and subperichondral tunnels with minimal dissection; this ensured implant stability without fixing with sutures.

Adhesive tapes (1 month) and plaster splint (1 week) were used postoperatively for 7 and 4 patients, respectively.

Patients were followed-up for 2 to 5 years, and the outcome measures included patient satisfaction and the desired aesthetic and functional benefits. We also conducted medical assessments of the aesthetic improvement, technical considerations, complications, and the preoperative and postoperative photographic documentation.

RESULTS

The patients' ages ranged from 19 to 46 years (average, 28.2 years). All patients showed good evolution in the postoperative period and were satisfied in terms of aesthetics and functionality (Figures 2 to 5).

There were no complications such as infection, reaction to foreign body, and graft extrusion or migration in any case in this study. The implant was perceptible by palpation in only 2 patients. No patient had a visually perceptible implant.

For assessment of results, a table was created with scores from 0 to 5, according to the aesthetic improvement



Figure 1 – Polytetrafluoroethylene prepared for implant.

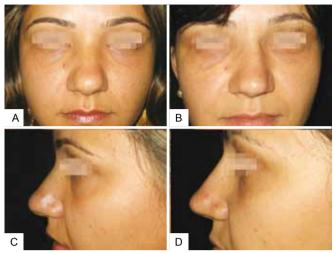

Figure 2 – In A, preoperative period of primary rhinoplasty with the use of polytetrafluoroethylene (PTFE) in the nasal dorsum, front view. In B, postoperative period of primary rhinoplasty with the use of PTFE in the nasal dorsum, front view. In C, preoperative period of primary rhinoplasty with the use of PTFE in the nasal dorsum, left lateral view. In D, postoperative period of primary rhinoplasty with the use of PTFE in the nasal dorsum, left lateral view.

achieved with the procedure and the presence or absence of functional alterations and complications (Table 1). The grades correspond to the aesthetic assessment made by the surgeon, the presence or absence of early and late surgical complications, and subjective functional assessment reported by patients. The primary objective of the procedure is aesthetic improvement with no change in or improvement of function.

DISCUSSION

Gore-tex use is widespread in other surgical specialties such as vascular surgery, in which millions of grafts have been employed, with more than 20 years of monitoring. No case of rejection or carcinogenesis has been reported. Goretex has also been widely used in hernia and abdominal wall surgeries and vaginal and rectal prolapses.

The combination of minimal inflammatory response with a tendency to gradually increase its stability over time are 2 excellent features of Gore-tex implants, as demonstrated in the study of Maas et al.⁸ in an animal model.

Owsley and Taylor⁵ noted no complications among 106 patients who used Gore-tex implants for a period exceeding 5 years. In 1999, Godin et al.⁴ monitored 309 patients for an average of 40.4 months and reported a complication rate of 3.2%. Another study, published by Conrad and Gillman⁹, reported 7 instances of complications in 189 patients followed-up for 17.5 months.

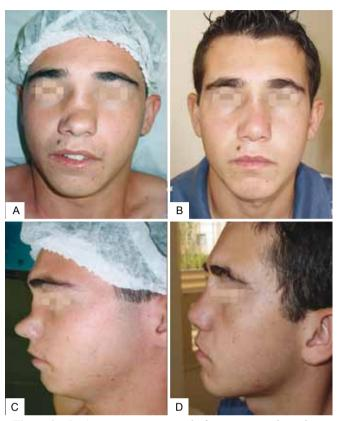

Figure 3 – In A, preoperative period of post trauma rhinoplasty with the use of polytetrafluoroethylene (PTFE) in the nasal dorsum, front view. In B, postoperative period of primary rhinoplasty with the use of PTFE in the nasal dorsum, front view. In C, preoperative period of primary rhinoplasty with the use of PTFE in the nasal dorsum, left lateral view. In D, postoperative period of post trauma rhinoplasty with the use of PTFE in the nasal dorsum, left lateral view.

Schoenrock and Reppucci¹⁰ demonstrated the importance of avoiding direct contact between the graft and dermis, as this approach might predispose to increased inflammatory reaction and graft rejection.

Complications such as infections or foreign body reactions may occur with Gore-tex use. However, there was no evidence of resorption or changes in shape and contour in cartilage and bone grafts. In cases where an infection is non-responsive to antibiotic therapy, the Gore-Tex implant should be removed. According to Godin et al.⁴ and Conrad and Gillman⁹, implant removal can be easily performed without resulting in permanent deformity.

Grafts or implants, especially synthetic ones, should be used with caution in secondary rhinoplasty, as scarring and changes in lymphatic drainage may predispose the patient to complications.

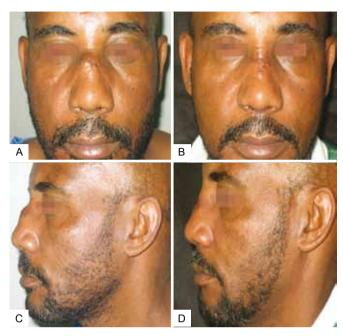

Figure 4 – In A, preoperative period of post trauma rhinoplasty with the use of polytetrafluoroethylene (PTFE) in the nasal dorsum, front view. In B, postoperative period of post trauma rhinoplasty with the use of PTFE in the nasal dorsum, front view. In C, preoperative period of post trauma rhinoplasty with the use of PTFE in the nasal dorsum, left lateral view. In D, postoperative period of post trauma rhinoplasty with the use of PTFE in the nasal dorsum, left lateral view.

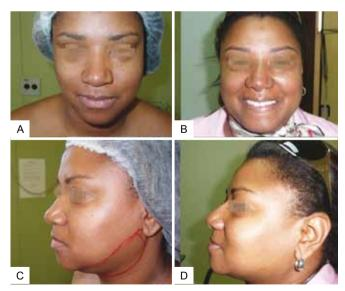

Figure 5 – In A, preoperative period of primary rhinoplasty with the use of polytetrafluoroethylene (PTFE) in the nasal dorsum, front view. In B, postoperative period of primary rhinoplasty with the use of PTFE in the nasal dorsum, front view. In C, preoperative period of primary rhinoplasty with the use of PTFE in the nasal dorsum, left lateral view. In D, postoperative period of primary rhinoplasty with the use of PTFE in the nasal dorsum, left lateral view.

Table 1 – Result assessment according to the aesthetic improvement achieved with the procedure and the presence or absence of functional alteration as well as complications.

	Aesthetic improvement (0 to 5)	Subjective functional variation (improvement/ worsening/ no change)	Complications (yes/no)
Patient 1	4/5	Improvement	No
Patient 2	4/5	Improvement	No
Patient 3	5/5	Improvement	No
Patient 4	5/5	No change	No
Patient 5	4/5	No change	No
Patient 6	4/5	No change	No
Patient 7	5/5	Improvement	No

Patient selection in this study was based on the need for nasal dorsum filling, regardless of whether the rhinoplasty was primary or not. The choice of Gore-tex for the implant was based on safety, the low rate of complication in published literature, and ease of use. The features of Gore-tex, such as ease of use and a low learning curve for surgery, justify its use, since it is a safe implant, provides excellent nasal contour, and requires minimal surgical time.

CONCLUSION

Gore-tex is a satisfactory synthetic material, as it is inexpensive, easily moldable, has good biocompatibility, and has shown no incidence of extrusion or infection in implants used for nasal dorsum filling in reported cases. The surgeon must weigh factors such as skin density, technical difficulty, and degree of deformity before suggesting and implementing the use of Gore-tex, as is true when considering any other implant.

Long-term studies are needed to determine complication rates and success in a larger number of patients for establishing precise criteria and indications for the use of Gore-Tex in nasal surgery.

REFERENCES

- 1. Inanli S, Sari M, Baylancicek S. The use of expanded polytetrafluoroethylene (Gore-Tex) in rhinoplasty. Aesthetic Plast Surg. 2007;31(4):345-8.
- 2. Ortiz Monasterio F, Michelena J. The use of augmentation rhinoplasty techniques for the correction of the non-Caucasian nose. Clin Plast Surg. 1988;15(1):57-72.
- Conrad K, Torgerson CS, Gillman GS. Applications of Gore-tex implants in rhinoplasty reexamined after 17 years. Arch Facial Plast Surg. 2008;10(4):224-31.

- Godin MS, Waldman SR, Johnson CM Jr. Nasal augmentation using Gore-Tex: a 10-year experience. Arch Facial Plast Surg. 1999;1(2):118-21.
- Owsley TG, Taylor CO. The use of Gore-tex for nasal augmentation: a retrospective analysis of 106 patients. Plast Reconstr Surg. 1994;94(2):241-8.
- 6. Soyer T, Lempinen M, Cooper P, Norton L, Eiseman B. A new venous prosthesis. Surgery. 1972;72(6):864-72.
- 7. W. L. Gore & Associates. Gore-tex soft tissue patch: technical bulletin. Flagstaff: W. L. Gore & Associates; 1994.
- 8. Maas CS, Gnepp DR, Bumpous J. Expanded polytetrafluoroethylene (Gore-tex soft tissue patch) in facial augmentation. Arch Otolaryngol Head Neck Surg. 1993;119(9):1008-14.
- 9. Conrad K, Gillman G. A 6-year experience with the use of expanded polytetrafluoroethylene in rhinoplasty. Plast Reconstr Surg. 1998;101(6):1975-83.
- Schoenrock LD, Reppucci AD. Correction of subcutaneous facial defects using Gore-Tex. Facial Plast Surg Clin North Am. 1994;2:373-

Correspondence to:

Rodrigo Otávio Gontijo Tostes Rua Primavera, 112/302 – Santo Antônio – Belo Horizonte, MG, Brazil – CEP 30330-260 E-mail: rtostes@terra.com.br