# Revista da Sociedade Brasileira de Medicina Tropical

Journal of the Brazilian Society of Tropical Medicine Vol.:54:(e20200201): 2021



https://doi.org/10.1590/0037-8682-0201-2020

## **Images in Infectious Diseases**

### Gelatinous pseudocysts in cryptococcal meningoencephalitis

### Bruno Niemeyer de Freitas Ribeiro[1],[2] and Edson Marchiori[3]

[1]. Instituto Estadual do Cérebro Paulo Niemeyer, Departamento de Radiologia, Rio de Janeiro, RJ, Brasil. [2]. Grupo Fleury, São Paulo, SP, Brasil.

[3]. Universidade Federal do Rio de Janeiro, Departamento de Radiologia, Rio de Janeiro, RJ, Brasil.

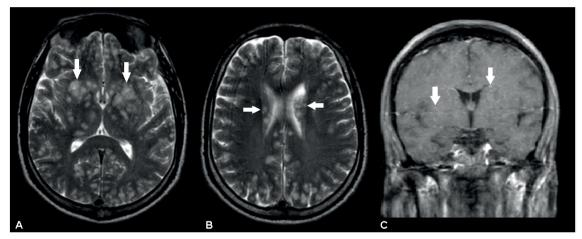

**FIGURE 1:** Multiple intra-axial lesions scattered throughout the cerebral hemispheres, sometimes confluent, characterized by a hyperintense T2 signal (**A and B**) without significant enhancement with gadolinium (**C**). Such lesions have no significant mass effect and perilesional edema, suggesting perivascular impairment due to gelatinous pseudocysts. Absence of meningeal enhancement (**C**), a common finding in cryptococcal meningoencephalitis in immunocompromised patients.

A 26-year-old man was admitted with fever and headache that persisted for 2 weeks, progressing with reduced consciousness and seizures. Serological tests for HIV showed positive results and the CD4 count was 76 cells/mm³. The serological test for syphilis showed negative results. Cerebrospinal fluid analysis revealed pleocytosis (42/mm³) with lymphocytic predominance, increased protein concentration (125 mg/mL), a negative VDRL test result, and a positive cryptococcal capsular polysaccharide antigen test result with fungal culture positive for *Cryptococcus neoformans*. Brain magnetic resonance imaging showed multiple intra-axial lesions scattered throughout the cerebral hemispheres (**Figure A and Figure B**) without significant enhancement with gadolinium (**Figure C**), suggesting perivascular impairment due to

gelatinous pseudocysts. Treatment with intravenous amphotericin B deoxycholate 0.7 mg/kg/d and flucytosine 100 mg/kg/d was initiated, but the patient died 1 week later.

Cryptococcosis is a disease caused by *Cryptococcus neoformans*, an encapsulated yeast that usually affects immunocompromised patients. It is the third most common intracranial pathogen in acquired immunodeficiency syndrome (AIDS) patients, only surpassed by HIV itself and *Toxoplasma gonditi*<sup>1-3</sup>. In AIDS patients, cryptococcal infection generally manifests as meningoencephalitis or a disseminated disease. Meningeal infection may involve the brain parenchyma or may extend along the Virchow-Robin spaces, causing dilation of perivascular spaces due to mucous gelatinous material produced by the fungal capsule. In these cases, neuroimaging studies show multiple, small, round/oval lesions in the basal ganglia and thalami nucleus without significant enhancement with gadolinium<sup>1-3</sup>.

Cryptococcosis should be considered in the differential diagnosis in immunocompromised patients with dilated Virchow-Robin spaces.

Corresponding author: Bruno Niemeyer de Freitas Ribeiro.

Received 22 April 2020 Accepted 15 May 2020

#### **ACKNOWLEDGMENTS**

We offer our deepest gratitude to the institutions that provided technical support for the development and implementation of this study.

#### **AUTHORS' CONTRIBUTION**

**BNFR:** Elaboration of the manuscript; **EM:** Manuscript revision.

#### **CONFLICT OF INTEREST**

The authors declare that there is no conflict of interest.

#### **REFERENCES**

- Corti M, Villafañe MF, Negroni R, Arechavala A, Maiolo E. Magnetic resonance imaging findings in AIDS patients with central nervous system cryptococcosis. Rev Iberoam Micol. 2008;25(4):211-4.
- Duarte SBL, Oshima MM, Mesquita JVDA, do Nascimento FBP, de Azevedo PC, Reis F. Magnetic resonance imaging findings in central nervous system cryptococcosis: comparison between immunocompetent and immunocompromised patients. Radiol Bras. 2017;50(6):359-65. doi: 10.1590/0100-3984.2016.0017.
- Zhang P, Lian L, Wang F. Magnetic resonance imaging features of gelatinous pseudocysts in cryptococcal meningoencephalitis. Acta Neurol Belg. 2019;119(2):265-7. doi: 10.1007/s13760-018-1033-6.