

Revista da Sociedade Brasileira de Medicina Tropical

Journal of the Brazilian Society of Tropical Medicine

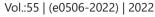





doi https://doi.org/10.1590/0037-8682-0506-2022

Images in Infectious Diseases

Progressive multifocal leukoencephalopathy: the challenge of opportunistic infections in patients with human immunodeficiency virus infection

Paula Pires da Costa[1] , António José Cruz[2] and João Nuak[2]

[1]. Hospital do Divino Espírito Santo de Ponta Delgada, Serviço de Medicina Interna, Ponta Delgada, Portugal. [2]. Centro Hospitalar Universitário de São João, Serviço de Doenças Infeciosas, Porto, Portugal.

A 78-year-old man was admitted to the emergency department because of disorientation, gait imbalance, and dysarthria for 3 weeks. Brain magnetic resonance imaging (MRI) on admission revealed frontal subcortical lesions, with hypointense signals in T1weighted images and hyperintense signals in T2-weighted images, and some round lesions with peripheral restriction of diffusion and slight vasogenic edema (Figure 1). Laboratory tests on admission showed a positive human immunodeficiency virus (HIV) serology, with a viral load of 971,000 copies and a CD4⁺T-lymphocyte count of 111 cells/mm³. Under suspected cerebral toxoplasmosis, the patient underwent therapy with sulfadiazine, pyrimethamine, and folinic acid, which was interrupted after 3 weeks considering the lack of clinical improvement and negative polymerase chain reaction for *Toxoplasma* in cerebrospinal fluid with a concomitant negative serum serology. The cerebrospinal fluid analysis also revealed positivity for both John Cunningham (33,000 copies/mL) and Epstein-Barr (5,000 copies/mL) viruses, raising the hypothesis of progressive multifocal leukoencephalopathy (PML) and primary lymphoma of the central nervous system. A new MRI examination showed a persistent lack of enhancement and involvement of U-fibers (Figure 2). Based on all available data, the patient was diagnosed with PML secondary to an initial HIV infection. The patient progressed with clinical worsening with an unfavorable outcome, despite having started combined antiretroviral therapy. PML is a rare, progressive, and often fatal disease that should be included in the differential diagnosis of immunocompromised patients who present with progressive neurological symptoms¹. The diagnosis is challenging and is usually madTe based on MRI findings² and high suspicion.

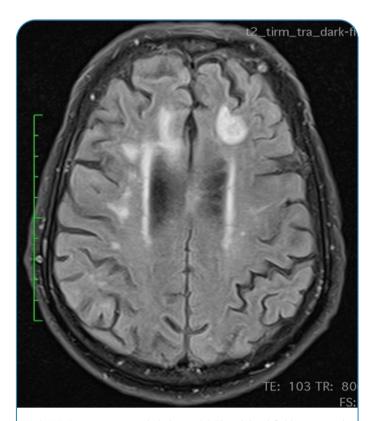

FIGURE 1: MRI scan on admission. Axial T2-weighted fluid-attenuated inversion recovery. Bilateral frontal subcortical lesional areas with peripheral restriction on difusion and slight vasogenic edema.

Corresponding author: Dr. Paula Pires da Costa. e-mail: paulapirescosta@gmail.com

Authors' contribution: PPC: Data collecting and analysis, Scientific review, Clinical handling, Paper writing and submission; AJC: Data collecting and analysis, Critical revision; JN: Scientific review, Critical revision.

Conflict of interest: The authors declare that there is no conflict of interest.

Financial Support: No funding to declare.

Received 14 October 2022 | Accepted 9 November 2022







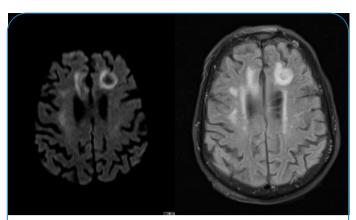

FIGURE 2: MRI scan 2 weeks after admission. Axial diffusion-weighted imaging and T2-weighted fluid-attenuated inversion recovery showing a persistent peripheral restriction and lack of enhancement with involvement of U-fibers.

REFERENCES

- Cortese I, Reich DS, Nath A. Progressive multifocal leukoencephalopathy and the spectrum of JC virus-related disease. Nat Rev Neurol. 2021;17(1):37-51. Available from: https:// doi.org/10.1038/s41582-020-00427-y
- Berger JR, Aksamit AJ, Clifford DB, Davis L, Koralnik IJ, Sejvar JJ, et al. PML diagnostic criteria: consensus statement from the AAN Neuroinfectious Disease Section. Neurology. 2013;80(15):1430-8. Available from: https://doi.org/10.1212/WNL.0b013e31828c2fa1