einstein Official Publication of the Instituto Israelita de Ensino e Pesquisa Albert Einstein

ISSN: 1679-4508 | e-ISSN: 2317-6385

How to cite this article:

Matos MJ, Rosa ME, Brito VM, Amaral LT, Beraldo GL, Fonseca EK, et al. Differential diagnoses of acute ground-glass opacity in chest computed tomography: pictorial essay. einstein (São Paulo). 2021;19:eRW5772.

Corresponding author:

Marina Justi Rosa de Matos Avenida Albert Einstein, 607/701 – Morumbi Zip code: 05652-900 – São Paulo, SP, Brazil Phone: (5511) 99831-4571 E-mail: marinajrm@gmail.com

Received on:

Apr 27, 2020

Accepted on:

Oct 23, 2020

Copyright 2021



This content is licensed under a Creative Commons Attribution 4.0 International License.

REVIEW

Differential diagnoses of acute ground-glass opacity in chest computed tomography: pictorial essay

Diagnósticos diferenciais de opacidade em vidro fosco aguda na tomografia computadorizada de tórax: ensaio pictórico

Marina Justi Rosa de Matos¹, Marcela Emer Egypto Rosa¹, Vanessa Mizubuti Brito¹, Lucas Tadashi Wada Amaral¹, Gabriel Laverdi Beraldo¹, Eduardo Kaiser Ururahy Nunes Fonseca¹, Rodrigo Caruso Chate¹, Rodrigo Bastos Duarte Passos¹, Murilo Marques Almeida Silva¹, Patrícia Yokoo¹, Roberto Sasdelli Neto¹, Gustavo Borges da Silva Teles¹, Marina Carolina Bueno da Silva¹, Gilberto Szarf¹

¹ Hospital Israelita Albert Einstein, São Paulo, SP, Brazil.

DOI: 10.31744/einstein_journal/2021RW5772

ABSTRACT

Ground-glass opacity is a very frequent and unspecified finding in chest computed tomography. Therefore, it admits a wide range of differential diagnoses in the acute context, from viral pneumonias such as influenza virus, coronavirus disease 2019 and cytomegalovirus and even non-infectious lesions, such as vaping, pulmonary infarction, alveolar hemorrhage and pulmonary edema. For this diagnostic differentiation, ground glass must be correlated with other findings in imaging tests, with laboratory tests and with the patients' clinical condition. In the context of a pandemic, it is extremely important to remember the other pathologies with similar findings to coronavirus disease 2019 in the imaging exams.

Keywords: Coronavirus infections; COVID-19; Pandemics; SARS-CoV-2; Thorax/diagnostic imaging; Tomography, X-ray computed; Diagnosis, differential

RESUMO

A opacidade em vidro fosco é uma alteração muito frequente e pouco específica na tomografia computadorizada de tórax. Ela admite grande leque de diagnósticos diferenciais no contexto agudo, desde pneumonias virais, como as causadas pelo vírus influenza, pela doença do coronavírus 2019 e pelo citomegalovírus, até mesmo lesões de origem não infecciosa, como vaping, infarto pulmonar, hemorragia alveolar e edema pulmonar. Para essa diferenciação diagnóstica, deve-se correlacionar o vidro fosco com os demais achados nos exames de imagem, exames laboratoriais e quadro clínico do paciente. É de suma importância, no contexto de pandemia, recordar as demais patologias com os achados semelhantes aos da doença do coronavírus 2019 nos exames de imagem.

Descritores: Infecções por coronavírus; COVID-19; Pandemia; SARS-CoV-2; Tórax/diagnóstico por imagem; Tomografia computadorizada por raios X; Diagnóstico diferencial

INTRODUCTION

The tomographic pattern of ground-glass opacities is a non-specific finding, and may reflect interstitial thickening, partial filling or partial collapse of the

alveoli, increased blood supply or even a combination of these findings. Radiographically, it is defined as an increase in the lung parenchyma density, but with preservation of the bronchovascular markings, differing from consolidation. (1,2)

The causes of ground-glass opacities can be divided into acute and chronic. Among the acute causes are infections (atypical bacterial and viral infections), alveolar hemorrhage, pulmonary edema, diffuse alveolar damage, pulmonary embolism, and some neoplasms. (3-9)

In the context of the pandemic caused by the coronavirus 2 of severe acute respiratory syndrome (SARS-CoV-2), early diagnosis is mandatory to reduce the risk of infection and its spreading.

Despite being a frequent finding in coronavirus 2019 disease (COVID-19), ground-glass opacities are not pathognomonic of coronavirus infection. Therefore, none of the other causes should be neglected in the differential diagnosis. To help determine a suggestive diagnosis from computed tomography (CT) imaging, this finding should be correlated with the other characteristics of the image and the patients' clinical and laboratory data. (10) The objective of this study was to review and help differentiate pathologies with ground-glass opacities in the lung parenchyma on CT, through a literature review based on tomographic images from our service.

■ DIFFERENTIAL DIAGNOSIS OF GROUND-GLASS OPACITIES

Alveolar hemorrhage

Alveolar hemorrhage is bleeding that originates from pulmonary microcirculation. The patient may present with hemoptysis and anemia among the clinical symptoms, and the imaging findings help narrow down the differential diagnosis. The alterations in CT include alveolar infiltrates with central distribution, sparing apices and costophrenic angles and not respecting fissures, and these infiltrates may converge in consolidations. Pulmonary involvement is usually bilateral and diffuse. In its clinical course, when the cause of the hemorrhage ceases, the pulmonary alterations tend to disappear. The definitive diagnosis is established by bronchoscopy and bronchoalveolar lavage⁽¹¹⁾ (Figure 1).

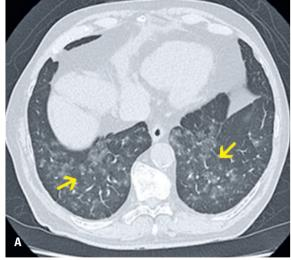

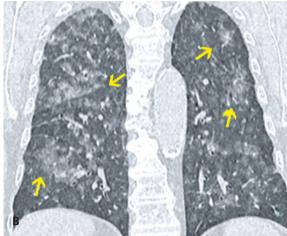

Figure 1. An 85-year-old male patient presented with epistaxis and hematuria for one day. He reported having had recently increased the dose of warfarin. Computed tomography in (A) Axial section and (B) Coronal reformation image: numerous centrilobular ground-glass opacities distributed in all pulmonary lobes

Pulmonary edema

Pulmonary edema is caused by the accumulation of fluid in the extravascular compartments, according to the capillary membrane permeability and the oncotic pressure. Radiologically, the typical aspect is the batwing sign, characterized by ground-glass opacities associated with bilateral and symmetric smooth septal thickening, sparing the periphery of the lungs. (1,2) When there is an asymmetric distribution of the edema, this is probably related to mitral valve regurgitation or chronic obstructive pulmonary disease. In these cases, tomographic changes predominate, respectively, in the right upper lobe and in the regions least affected by the previous disease. When the pulmonary edema is cardiogenic, pleural effusion may be present⁽⁷⁾ (Figure 2).

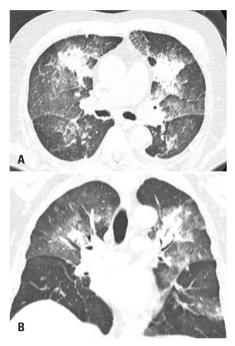

Figure 2. A 65-year-old male patient presented with dyspnea. Computed tomography with (A) Axial and (B) Coronal section planes: confluent ground-glass opacities and areas of alveolar consolidation with relative symmetrical distribution in the central region of both lungs, associated with diffuse smooth septal thickening and small bilateral pleural effusion, predominating on the right. Such findings are suggestive of pulmonary edema

Viral pneumonia

Viruses are the most common causes of respiratory infection. The imaging findings of viral pneumonias are diverse and overlap with those of non-viral infections and inflammatory conditions. Although a definitive diagnosis cannot be made with imaging findings alone, recognition of viral pneumonia patterns can help differentiate viral pathogens, and reduce the use of antibiotics. (4,12)

Cytomegalovirus usually causes an asymptomatic infection or mild flu-like symptoms in immunocompetent patients. However, it can cause life-threatening lung infection in immunocompromised patients. The predominant radiological findings are bilateral and asymmetric ground-glass opacities, small, poorly defined centrilobular nodules, and alveolar consolidations. Thickening of interlobular septa may also be associated with this condition⁽⁴⁾ (Figure 3).

The influenza virus (H1N1) causes seasonal infections of the respiratory tract, including trachea and bronchi. These infections can be periodic, endemic or pandemic. The main tomographic findings are unilateral or bilateral ground-glass opacities, which may be associated with focal or multifocal consolidation areas. These changes have a predominantly peribronchovascular and subpleural distribution, with an aspect similar to organizing pneumonia⁽⁵⁾ (Figure 4).

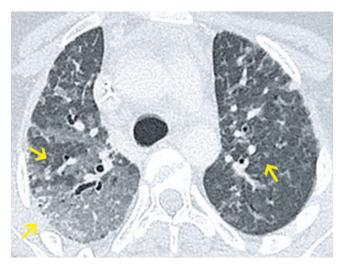

Figure 3. A 15-year-old female patient presented with sudden dyspnea. Personal medical history: immunosuppression. Computed tomography (axial): ground-glass opacities and bilateral peribronchovascular micronodules, accompanied by small foci of irregular consolidation. Diagnosis confirmed by bronchoalveolar lavage

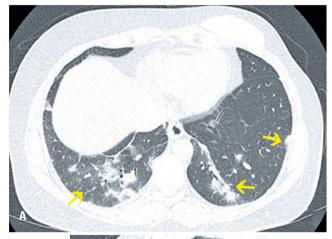

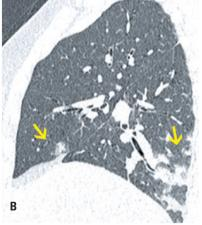

Figure 4. A 47-year-old female patient presented with a productive cough and myalgia. Computed tomography (A) Axial section and (B) Sagittal reformation image: micronodules and ground-glass opacities in both lungs, especially in the lower lobes, where they converge in foci of alveolar consolidation, some with a grossly nodular aspect. Respiratory C-reactive protein positive for influenza virus

COVID-19 has become increasingly prevalent worldwide and it reached a pandemic level in March 2020. Ground-glass opacities with bilateral distribution, with or without consolidations, preferably with peripheral distribution and in the posterior segments, are the hallmarks of COVID-19. Other CT imaging findings are crazy paving, reversed halo and consolidation foci⁽¹⁰⁾ (Figure 5).

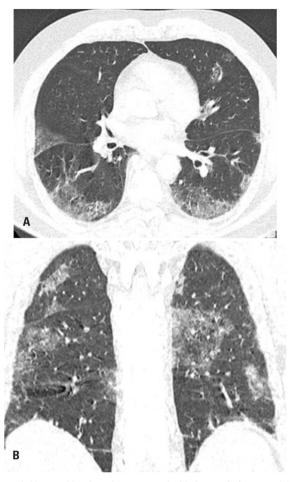

Figure 5. A 68-year-old male patient presented with dry cough, fever, myalgia and dyspnea. Computed tomography (A) Axial section and (B) Coronal reformation image: multiple ground-glass pulmonary opacities, sometimes associated with thickening of interlobular septa and intermingled reticulate, in multifocal, bilateral, predominantly peripheral and posterior distribution

Measles is a cause of infection mainly in childhood. Even with active immunization, a significant number of older patients develop the disease, probably due to vaccine failure or non-immunization and late exposure in adulthood. Tomographic findings of measles pneumonia include ground-glass opacities, halo sign, alveolar consolidations and centrilobular micronodules. Increased hilar lymph nodes and pleural effusion are often associated with this condition^(13,14) (Figure 6).

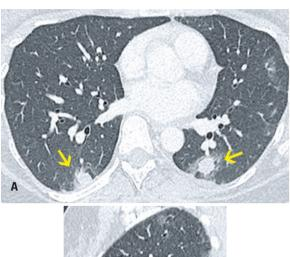

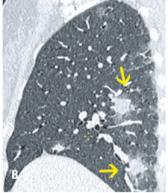

Figure 6. A 39-year-old female patient with cough. Computed tomography (A) Axial section (B) Sagittal reformation image: multiple pulmonary nodules with a ground-glass halo spread through the lungs, larger and more numerous in the middle and lower fields. Confirmed using measles serology

Mycoplasma pneumoniae pneumonia

Mycoplasma pneumonia is one of the most common cause of community-acquired pneumonia in young adults. Histologically, it is characterized by the presence of acute cellular bronchiolitis, which can progress to bronchopneumonia.

The most prevalent imaging findings are thickening of the peribroncovascular bundle and centrilobular nodules. Other findings are consolidations, at electasias and ground-glass opacities^(8,15,16) (Figure 7).

Pulmonary infarction

Pulmonary thromboembolism is the main cause of pulmonary infarction. Its diagnosis, during the acute phase, follows a protocol with laboratory and imaging tests. A computed tomography angiography using a dedicated protocol is the gold standard imaging diagnostic method, in which a filling failure is observed in the pulmonary artery and/or its branches. The findings in a pulmonary parenchyma infarction include an reversed halo opacity (peripheral consolidation and a ground-glass opacity center), which is wedge-shaped, with the base facing the pleura and the apex facing the hilum^(17,18) (Figure 8).

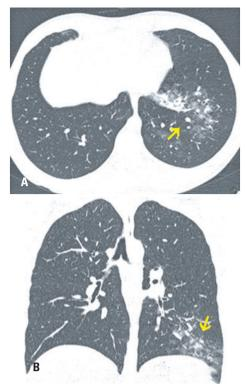

Figure 7. A 28-year-old male patient complaining of cough, headache and fever for 4 days. Computed tomography (A) Axial section and (B) Coronal section: thickening of bronchial walls, associated with confluent bronchocentric ground-glass opacities in the basal segments of the left lower pulmonary lobe. Such findings are compatible with a pulmonary infectious process of bronchopneumonia. Confirmed by respiratory C-reactive protein test: *Mycoplasma pneumoniae*

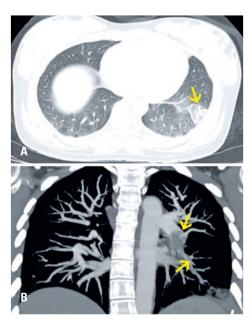

Figure 8. A 30-year-old woman complaining of sudden dyspnea. Computed tomography (A) Axial section and (B) Coronal reformation image with reconstruction (maximum intensity projection) of the soft tissue window: positive computed tomography angiography for pulmonary thromboembolism, with filling defects in the left interlobar artery and the segmental branches for the left lower lobe. Small reversed halo opacity. The opacity is wedge-shaped, with the apex facing the subpleural hilum in the lateral basal segment of the left lower lobe, which may correspond to the area of pulmonary infarction

Fat embolism

Fat embolism results in capillaritis induced by fat globules released into the blood after long bone trauma. It manifests as well-demarcated bilateral ground-glass opacities or as poorly defined centrilobular nodules⁽¹⁸⁾ (Figure 9).

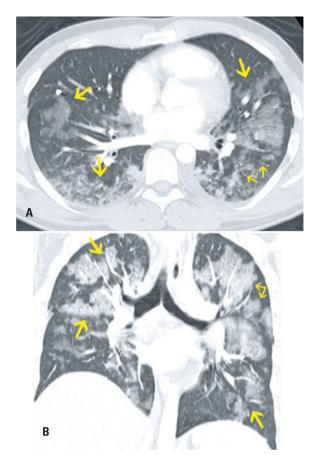

Figure 9. A 26-year-old male patient presented with sudden dyspnea after surgical correction of a tibial fracture using an external fixator. Computed tomography (A) Axial section and (B) Coronal reformation image: extensive ground-glass opacities and confluent alveolar consolidations predominating in the central regions of both lungs, compatible with fat embolism in the clinical context

Pulmonary contusion

In cases of chest trauma, chest radiography is the first exam performed to assess pneumothorax. In negative cases, further investigation is recommended using chest CT, which has greater sensitivity and specificity for all other changes related to trauma. Pulmonary contusion is the most common lung injury in the context of non-penetrating chest trauma. It is defined as a traumatic lesion in the alveoli with alveolar hemorrhage, but with no significant alveolar rupture. It appears on tomography

in 6 hours after the event, and resolution begins within 24 to 48 hours. Chest CT is characterized by ground-glass opacities and/or irregular consolidations, which tend to spare the periphery of the parenchyma close to the pleura (subpleural sparing), located at the site of the trauma or in the opposite side (contrecoup injury), not respecting fissures and/or bronchial distribution⁽¹⁹⁾ (Figure 10).

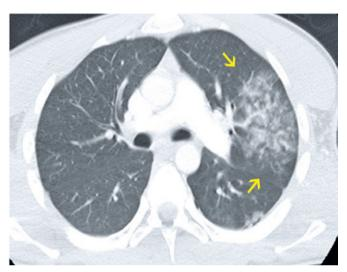

Figure 10. A 19-year-old man had been in a motorcycle accident. Computed tomography shows foci of consolidations located in the upper left lobe and, to a lesser extent, in the lower lobe on the same side. These findings are compatible with pulmonary contusions within the clinical context

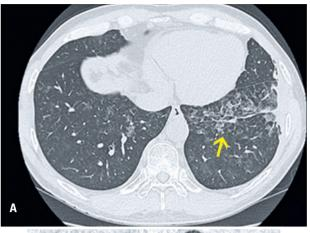

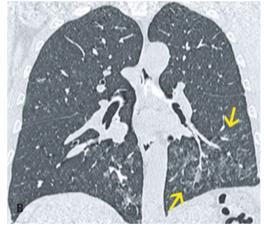

Figure 11. A 50-year-old asymptomatic man had the test for a medical check-up. Computed tomography (A) Axial section and (B) Coronal reformation image: multiple alveolar ground-glass opacities in both lungs, predominantly in the lower centrilobular fields. The findings were maintained in the 3-month control examination, after a biopsy was performed. The definitive diagnosis was lipoid pneumonia

Lipoid pneumonia

Lipoid pneumonia is an uncommon condition, resulting from the suction of oils into the alveoli. In adults, the most common cause is the use of mineral oil to treat constipation, followed by the use of oily nose drops to treat chronic rhinitis. Computed tomography may show alveolar consolidations, ground-glass opacities, interlobular septum and intralobular interstitial thickening, and poorly defined centrilobular micronodules. Crazy paving pattern, which consists of thickening of interlobular septa overlaid with ground-glass opacities, is frequently observed. The most characteristic sign of lipoid pneumonia is the presence of pulmonary consolidations with fat attenuation (negative attenuation values)⁽²⁰⁾ (Figure 11).

Pneumocystis pneumonia

It is caused by *Pneumocystis jirovecii*, an atypical fungus. It is not commonly found in the lungs of immunocompetent individuals. It is considered an opportunistic infection in immunosuppressed patients, such as patients with HIV/AIDS, cancer, undergoing chemotherapy or in chronic use of corticosteroids. On computed tomography, the main findings are extensive ground-glass opacities, usually with central distribution, relatively sparing the periphery, and there may also be a crazy paving with diffuse distribution. In more advanced disease stages, intralobular lines overlapping ground-glass opacities (mosaic pavement) and consolidation may occur. Pulmonary cysts with thick walls, of different shapes and sizes, are observed in approximately one third of patients^(8,21) (Figure 12).

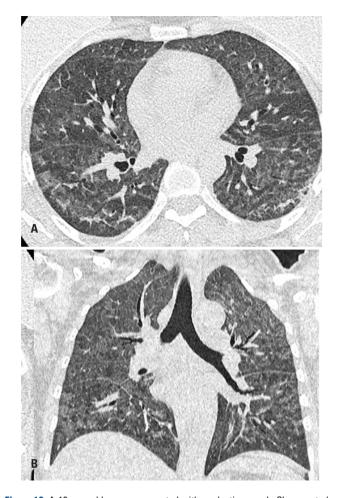

Figure 12. A 46-year-old woman presented with productive cough. She reported history of AIDS. Computed tomography (A) Axial section and (B) Coronal reformation image: extensive opacities affecting the pulmonary fields diffusely, with a heterogeneous ground-glass pattern associated with slight septal thickening. There was no pulmonary consolidation

E-cigarette, or Vaping, product use-associated lung injury

Electronic cigarettes are devices that aerosolize nicotine concentrates mixed with other solvents and are sold as an alternative to cigarettes. They have become increasingly popular, but they are not innocuous substitutes for traditional cigarettes. Several patterns of lung injury associated with vaping inhalation (Evali, standing for E-cigarette, or Vaping, product use-associated lung injury) have been described. There are several forms of radiological presentation, including hypersensitivity pneumonia, with ground-glass opacity findings, poorly defined centrilobular nodules and, occasionally, mosaic attenuation with predominance in the middle and upper lung fields. In addition, it may present as diffuse alveolar hemorrhage with centrilobular

nodules, ground-glass opacities and consolidations, sparing the subpleural region; as acute lung injury, with ground-glass opacities, consolidations, and crazy paving, frequently in a gravity-dependent distribution in the acute phase; as organizing pneumonia characterized by ground-glass opacities, consolidations with peripheral or perilobular distribution, and an reversed halo sign, as well as lipoid pneumonia with ground-glass opacities, consolidations, and crazy paving, with fat attenuation in consolidations⁽²²⁾ (Figure 13).

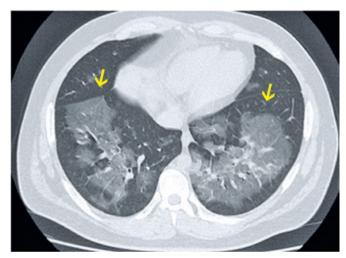

Figure 13. A 24-year-old male patient presented with dyspnea and cough. He reported the use of vaping. Computed tomography (axial): ground-glass opacities with diffuse peribronchovascular distribution, with predominance in the pulmonary bases, associated with thickening of the bronchial walls and sometimes thickening of the interlobular septa, in addition to small areas of consolidation in the bases

Organizing pneumonia

The histological pattern is characterized by granulation tissue buds inside the alveoli and alveolar ducts, with chronic inflammation of the adjacent parenchyma. When it has no known cause, it is classified as primary or cryptogenic. When a causal relation can be established, it is classified as secondary. The causes are numerous and include infections, iatrogenic causes (reactions to drugs or radiation therapy), use of illicit drugs, and autoimmune diseases. Typical CT findings include ground-glass opacities, consolidations, and reversed halo images with peribronchovascular distribution⁽²³⁾ (Figure 14).

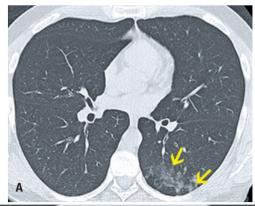

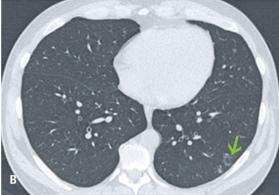

Figure 14. A 44-year-old male smoker had the initial exam (A) For a medical check-up. After 10 months, he had another exam (B) Due to cough and malaise. (A) Computed tomography with axial section of the pulmonary window: centrilobular ground-glass opacities, sometimes confluent, sparsely distributed in the lower left lobe; (B) Computed tomography with axial section of the pulmonary window: density reduction of centrilobular ground-glass opacities - some showing an reversed halo sign (green arrow)

CONCLUSION

Ground-glass opacities on chest computed tomography are very common and, for the most part, nonspecific. Therefore, for an accurate diagnosis, it is necessary to correlate the patient's clinical and laboratory data with other computed tomography imaging findings.

AUTHORS' INFORMATION

Matos MJ: http://orcid.org/0000-0002-2133-0434
Rosa ME: http://orcid.org/0000-0003-0423-3402
Brito VM: http://orcid.org/0000-0002-3246-5684
Amaral LT: http://orcid.org/0000-0002-2831-6934
Beraldo GL: http://orcid.org/0000-0002-9191-737X
Fonseca EK: http://orcid.org/0000-0002-0233-0041
Chate RC: http://orcid.org/0000-0002-0233-0041
Chate RC: http://orcid.org/0000-0003-2428-2287
Silva MM: http://orcid.org/0000-0003-3748-5649
Yokoo P: http://orcid.org/0000-0002-3493-8641
Sasdelli Neto R: http://orcid.org/0000-0003-3493-8649
Teles GB: http://orcid.org/0000-0002-5405-5029
Silva MC: http://orcid.org/0000-0001-6616-302X
Szarf G: http://orcid.org/0000-0002-1941-7899

REFERENCES

- Hansell DM, Bankier AA, MacMahon H, McLoud TC, Müller NL, Remy J. Fleischner Society: glossary of terms for thoracic imaging. Radiology. 2008; 246(3):697-722.
- Silva CI, Marchiori E, Souza Júnior AS, Müller NL; Comissão de Imagem da Sociedade Brasileira de Pneumologia e Tisiologia. Illustrated Brazilian consensus of terms and fundamental patterns in chest CT scans. J Bras Pneumol. 2010;36(1):99-123. Review.
- Rossi SE, Erasmus JJ, McAdams HP, Sporn TA, Goodman PC. Pulmonary drug toxicity: radiologic and pathologic manifestations. Radiographics. 2000; 20(5):1245-59. Review.
- 4. Koo HJ, Lim S, Choe J, Choi SH, Sung H, Do KH. Radiographic and CT features of viral pneumonia. Radiographics. 2018;38(3):719-39. Review.
- Aviram G, Bar-Shai A, Sosna J, Rogowski O, Rosen G, Weinstein I, et al. H1N1 influenza: initial chest radiographic findings in helping predict patient outcome. Radiology. 2010;255(1):252-9.
- Moore EH. Atypical mycobacterial infection in the lung: CT appearance. Radiology. 1993;187(3):777-82.
- 7. Gluecker T, Capasso P, Schnyder P, Gudinchet F, Schaller MD, Revelly JP, et al. Clinical and radiologic features of pulmonary edema. Radiographics. 1999;19(6):1507-31; discussion 1532-3. Review.
- 8. Khan AN, Irion K, Ganem SA, Bamefleh H, Venyo AK, Rajiah P, et al. A pictorial assay of ground opacification of the lungs. EC Pulmonol Respir Med. 2017;53-134.
- MacMahon H, Naidich DP, Goo JM, Lee KS, Leung AN, Mayo JR, et al. Guidelines for management of incidental pulmonary nodules detected on CT images: from de Fleischner Society 2017. Radiology. 2017;284(1):228-43.
- Ye Z, Zhang Y, Wang Y, Huang Z, Song B. Chest CT manifestations of new coronavirus disease 2019 (COVID-19): a pictorial review. Eur Radiol. 2020; 30(8):4381-9. Review.
- Borges ER, Ab'Saber AM, Barbas CS. Síndromes hemorrágicas pulmonares. J Bras Pneumol. 2005;31(Supl 1):S36-43.
- Miller WT Jr, Mickus TJ, Barbosa E Jr, Mullin C, Van Deerlin VM, Shiley KT. CT of viral lower respiratory tract infections in adults: comparison among viral organisms and between viral and bacterial infections. AJR Am J Roentgenol. 2011;197(5):1088-95.
- 13. Franquet T. Imaging of pulmonary viral pneumonia. Radiology. 2011;260(1):18-39.
- Kim EA, Lee KS, Primack SL, Yoon HK, Byun HS, Kim TS, et al. Viral pneumonias in adults: radiologic and pathologic findings. Radiographics. 2002;22(Spec No):S137-49. Review.
- Kishaba T. Community-acquired pneumonia caused by Mycoplasma pneumoniae: How physical and radiological examination contribute to successful diagnosis. Front Med (Lausanne). 2016;3:28. Review.
- Reittner P, Müller NL, Heyneman L, Johkoh T, Park JS, Lee KS, et al. Mycoplasma pneumoniae pneumonia: radiographic and high-resolution CT features in 28 patients. AJR Am J Roentgenol. 2000;174(1):37-41.
- Han D, Lee KS, Franquet T, Müller NL, Kim TS, Kim H, et al. Thrombotic and nonthrombotic pulmonary arterial embolism: spectrum of imaging findings. Radiographics. 2003;23(6):1521-39. Review.
- Wittram C, Maher MM, Yoo AJ, Kalra MK, Shepard JA, McLoud TC. CT angiography of pulmonary embolism: diagnostic criteria and causes of misdiagnosis. Radiographics. 2004;24(5):1219-38. Review.
- Kaewlai R, Avery LL, Asrani AV, Novelline RA. Multidetector CT of blunt thoracic trauma. Radiographics. 2008;28(6):1555-70. Review.
- Marchiori E, Zanetti G, Escuissato DL, Souza Jr AS, Araújo Neto C, Nobre LF, et al. Lipoid pneumonia in adults: findings on high-resolution computed tomography. Radiol Bras. 2007;40(5):315-9.
- Kanne JP, Yandow DR, Meyer CA. Pneumocystis jiroveci pneumonia: highresolution CT findings in patients with and without HIV infection. AJR Am J Roentgenol. 2012;198(6):W555-61. Review.
- Henry TS, Kligerman SJ, Raptis CA, Mann H, Sechristi JW, Kanne JP. Imaging findings of vaping-associated lung injury. AJR Am J Roentgenol. 2020;214(3):498-505. Review.
- 23. Faria IM, Zanetti G, Barreto MM, Rodrigues RS, Araujo-Neto CA, Silva JL, et al. Organizing pneumonia: chest HRCT findings. J Bras Pneumol. 2015;41(3):231-7.