

ISSN 1516-635X Apr - Jun 2017 / v.19 / n.2 / 339-346

http://dx.doi.org/10.1590/1806-9061-2016-0275

■Author(s)

Mabelebele M^{II} Norris D^{II} Brown D^{II} Ginindza MM^{II} Ngambi JW^{II}

- ¹ University of South Africa, College of Agriculture and Environmental Science, Florida Campus, Johannesburg, South Africa
- University of Limpopo, School of Agricultural and Environmental Sciences, Department of Animal Science, Polokwane, South Africa

Mail Address

Corresponding author e-mail address Mabelebele M University of South Africa, Cnr Christiaan de Wet Rd & Pioneer Ave 1724 Florida Park, Roodepoort, Gauteng, South Africa Tel: +2711 471-3893 Email: mabelebelem@gmail.com

■Keywords

Absorption, chickens, crypt depth, digestive system, villi height.

Submitted: November/2016 Approved: February/2017 Breed and Sex Differences in the Gross Anatomy, Digesta pH and Histomorphology of the Gastrointestinal Tract of Gallus Gallus Domesticus

ABSTRACT

A study was conducted to investigate the influence of breed and sex in the gross anatomy, digesta and histology of Ross 308 broiler and Venda chickens. Chickens were slaughtered at 90 days of age and the pH of the digestive organs was measured immediately after slaughter. The digestive organ weights and lengths of Ross 308 broiler and Venda chickens were measured. Tissue samples of the duodenum, ileum and jejunal from each treatment group were collected and histologically examined. Higher (p<0.05) gizzard pH values were observed in male and female of Ross 308 broiler and Venda chickens. The jejunal and ileal pH values were lower (p<0.05) for Venda chickens than in Ross 308 broiler chickens. The absolute weights of the gastrointestinal tract, crop, proventriculus and gizzard were lighter (p<0.05) in Venda chickens than in Ross 308 broiler chickens. The relative organ weights of the GIT, proventriculus, gizzard and caeca were higher (p<0.05) in Venda chickens than in Ross 308 broiler chickens aged 90 days. Male chickens had higher (p<0.05) relative organ weights than female chickens. Interactions between breed and sex influenced (p<0.05) the absolute weights of the crop, proventriculus, caeca and large intestine. Ileum villus heights of female Venda chickens were higher (p<0.05) than those of female and male Ross 308 broiler and Venda chickens. The male and female Ross 308 broiler chickens had higher (p<0.05) ileum and duodenum crypt depths than male and female Venda chickens. The duodenum and ileum villus height/crypt depth ratios were higher (p<0.05) in male and female Venda chickens than Ross 308 broiler chickens. In overall, male broiler chicken performed better.

INTRODUCTION

The Gallus gallus species commonly known as the broiler chicken has a fast growth rate that is influenced by intestine development (Smith et al., 2004). Their small intestines grow fast in terms of weight than carcass mass, and the small intestine's relative growth peaks between 6 to 10 days of age (Mateo et al., 2004). The growth and increase of the gastrointestinal tract (GIT) stimulates the feed intake (Gracia et al., 2003) and the duodenum develops earlier than the jejunum and ileum (Uni et al., 1999). The rate of development of the GIT of Gallus domesticus (indigenous chickens) has not been extensively researched. These slow growing breeds are known to have a slow development of the gastrointestinal tract compared to the fast growing broiler chickens (Mabelebele et al., 2014). The length and weight of digestive organs of indigenous chickens are shorter and weigh less compared to those of broiler chickens (Khadhin et al., 2010; Kras, 2013). This has implications on the digestion and absorption of nutrients which in turn affect the body weight gain of indigenous chickens.



The health condition, type of nutrients consumed affects the level of alkalinity and acidity in the digestive system of the chickens (Rahmani et al., 2005). The pH level in certain parts of the GIT influences the growth of microbes, which affects feed digestion and nutrients absorption. Amount and type of fibre plays an important role on organ size and pH of the GIT of birds (Jimenez-Moreno et al., 2009). The GIT of fast growing Ross 308 broiler chickens develop and mature faster than those of the slow growing indigenous chickens (Jamroz, 2005). Ross 308 broiler chickens have been bred for high feed conversion ratio and growth rate (Krás et al., 2013). This has resulted in changes in the anatomy and function of the digestive system. The length and weight of the small intestines vary between the different species of birds (Hassouna et al., 2001). The villus height and mucosa thickness are commonly used as good indicators for evaluating and understanding the intestinal status which is linked to the absorptive functions (Incharoen, 2013) of chickens. Morphology and histology of the gastrointestinal tract of Ross 308 broiler chickens were described and studied by Hassouna (2001) and Nasrin et al. (2010). Very little research has been done on the digestive organ pH between Ross 308 broiler and indigenous Venda chickens (Mabelebele et al., 2014). However, no data was recorded on the histology of the GIT of Ross 308 broiler and indigenous Venda chickens. Therefore, the objective of this study was to determine the gross anatomy and digesta organ pH in the gastrointestinal tract of Ross 308 broiler and indigenous Venda chickens fed the same diet and raised under similar conditions.

MATERIALS AND METHODS

Study site, experimental design and treatments

A total of 120 day-old chicks, 60 Ross 308 broiler chickens (530 \pm 2 g) and 60 indigenous Venda chickens (462 \pm 10 g), in a completely randomized design each breed replicated five times were used in this study. Feed and water were provided *ad libitum*, continuous lighting schedule was used throughout the experimental period. Chickens were fed a standard commercial diet for 91 days and the experimental diet was isocaloric and isonitrogenous (Table 1).

Gross anatomy and digesta organ pH determination

After 90 days of ages, ten chickens from each breed and sex were randomly taken and killed by cervical

Table 1 –	Ingredients	and	nutrient	contents	of	starter,
grower, and	d finisher die	ts				

Ingredients (g/kg)	Starter	Grower	Finisher
Corn yellow	646.72	672.53	738.43
SBM, Arg 2400-45.2	244.50	156.21	140.97
Canola ml solvent 2000-37	32.37	50.00	10.00
Meat meal 59 UMo	44.64	87.31	79.39
Canola oil	7.50	12.75	15.43
Limestone	8.18	2.36	2.46
Dical phos 18P/21Ca	3.52	0.01	0.01
Salt	1.04	0.597	0.72
Na bicarb	1.04	1.88	8.900
Vitamin mineral premix 2 kg/mt	2.00	2.00	0.2000
Choline Cl 70%	0.74	1.28	0.1164
L-lysine HCI 78.4	4.03	4.04	0.3812
DL-methionine	1.53	1.81	0.1685
L-threonine	1.98	1.98	0.1682
Chemical composition (g/kg)			
Metabolizable energy (MJ/kg)	12.55	12.97	13.39
Crude protein	230.0	215.0	195.0
Crude fibre	25.0	24.47	22.2
Crude fat	36.0	45.5	47.9
Digestible arginine	12.3	11.1	9.84
Digestible lysine	12.5	11.5	10.2
Digestible methionine	4.5	4.7	4.3
Digestible methionine+ cysteine	7.3	7.0	6.3
Digestible leucine	17.4	9.0	7.4
Digestible tryptophan	2.3	1.7	1.5
Calcium	10.0	8.7	7.8
Available phosphorus	5.0	4.35	3.9
Potassium	8.7	2.3	6.6
Chloride	2.3	1.6	2.3
Sodium	1.6	1.6	1.6
Choline (mg/kg)	1700	1600	1500

† The active ingredients contained in the vitamin–mineral premix were as follows (per kg of diet): vitamin A – 12000 IU, vitamin D3 – 3500 IU, vitamin E – 30 mg, vitamin K3 – 2.0 mg, thiamine – 2 mg, riboflavin – 6 mg, pyridoxine – 5 mg, vitamin B12 – 0.02 mg, niacin – 50 mg, pantothenate – 12 mg, biotin 0 \pounds 01 mg, folic acid – 2 mg, Fe – 60 mg, Zn – 60 mg, Mn – 80 mg, Cu – 8 mg, Se – 0 \pounds 1 mg, Mo – 1 mg, Co – 0 \pounds 3 mg

dislocation then scalded and defeathered according to the University of Limpopo Animal Ethics Committee (TREC/12/2014:IR). The gastrointestinal tract of each chicken breed was eviscerated and immediately placed on a tray at room temperature then gently uncoiled to avoid tearing or stretching. The pH was measured with a calibrated digital pH meter (model IQ120, 2075E Corte Del Nogal, Carlsbard, CA, USA). In a sequential manner, the pH values for different segments of the gastrointestinal tract were measured by inserting a glass electrode directly in the opening made in the organs with digesta during the slaughter (Mabelebele et al., 2014). In order to evaluate organ weights and intestinal morphometrics of the male and female chickens at 90 days of age, the gizzard, proventriculus, small intestines and the large intestines, including the



caeca, were collected and weighed immediately at both 42 and 90 days. A measuring tape and RADWAG digital scale (Model PS 750/C/2) were used to measure the lengths and weights respectively. The gizzard was thus, weighed after its contents were removed and cleaned. Small and large intestines were cleaned of any contents and weighed in segments. Body weights of the chickens were taken before slaughter. Relative organ weight and length of male and female Ross 308 broiler and Venda chickens were expressed as a percentage of the live weight.

Histology analysis

Ten birds were randomly selected from each breed and sex, slaughtered by cervical dislocation to obtain tissue samples for microscopic assessment. Segments measuring approximately 3.0 cm of the duodenum (from the gizzard to pancreatic and bile duct), jejunum (from the bile duct to Meckel's diverticulum) and ileum (from the Meckel's diverticulum to ileo-caecalcolonic junction) were cut according to Samanya and Yamauchi (2002) from each chicken at 90 days of age. The samples were washed in phosphate buffer solution at 0.1 M (pH 7.4) and fixed in Bouin solution for three days. The samples were then trimmed to eliminate the torn edges, and remained for further 24 hours in the fixing solution. The samples were washed in ethanol at 70% to remove the fixing solutions, dehydrated in graded series of alcohol and cleaned in xylol. Four semi-serial sections with 7-cm thickness were placed in each slide. The method of the periodic acid of Schiff (PAS) was used to dye the slides. Villi height and crypt depths were in all the segments of the small intestines using an image capture and analysis system (Image J, 1.47r). Villus height was measured from the basal region, which starts at the higher portion of the crypt, Breed and Sex Differences in the Gross Anatomy, Digesta pH and Histomorphology of the Gastrointestinal Tract of Gallus Gallus Domesticus

until villus tip, whereas crypt depth was measure from the base up to the crypt-villi transition region (Carrijo *et al.*, 2005).

Statistical analysis

Data on organ weights and length, digesta organ pH and histology of the GIT of both the Ross 308 broiler and Venda chickens were analysed using the General Linear Model (GML) procedure of the statistical analysis of variance (SAS, 2008). The following statistical model was used for data analysis:

Where,

 $Y_{ij} \mbox{ is the observation on the 1th replication of the ith breed and jth sex.$

 $Y_{ij} = \mu + B_i + S_j + (B \times S)_{ij} + e_{ij}$

µ is the overall mean

 B_{i} is the fixed effect of ith breed (i=1,2) S_{j} is the fixed effect of jth sex (j=1,2) (B×S)_{ij} is the interaction of ith breed and jth sex e_{ii} is the random error

RESULTS

The results of the breed and sex effect on the digestive organ pH of Ross 308 broiler and Venda chickens aged 90 days are presented in Table 2. Breed and sex had no significant influence (p>0.05) on crop, proventriculus and duodenum pH values of Ross 308 broiler and Venda chickens. However, Gizzard pH values of Ross 308 broiler chickens were lower (p<0.05) than those of Venda chickens. The jejunum and ileum pH values were found to be lower (p<0.05) for Venda chickens than those observed in Ross 308 broiler chickens. Additionally, male chickens (of both genotypes) had higher (p<0.05) jejunum pH values than female chickens.

Table 2 – Breed and sex effects on the digestive organ pH of Ross 308 broiler and Venda chickens aged 90 days of ag	of age
---	--------

Crop	Proventriculus	Gizzard	Duodenun	Jejunum	lleum
4.80	4.39	3.22 ^b	5.89	6.20ª	6.64ª
4.63	4.58	3.79ª	5.86	5.44 ^b	5.78 ^b
0.086	0.071	0.085	0.019	0.038	0.107
4.54	4.54	3.51	5.87	5.76 ^b	6.23
4.88	4.43	3.50	5.88	5.89ª	6.20
0.086	0.071	0.085	0.0190	0.038	0.107
0.1734	0.0633	<.0001	0.1733	<.0001	<.0001
0.0582	0.2793	0.9803	0.5783	0.0233	0.8389
0.2691	0.5083	0.0871	0.1070	0.8538	0.3384
	4.80 4.63 0.086 4.54 4.88 0.086 0.1734 0.0582	4.80 4.39 4.63 4.58 0.086 0.071 4.54 4.54 4.88 4.43 0.086 0.071	4.80 4.39 3.22b 4.63 4.58 3.79a 0.086 0.071 0.085 4.54 4.54 3.51 4.88 4.43 3.50 0.086 0.071 0.085 0.086 0.071 0.085 0.086 0.071 0.085 0.086 0.071 0.085 0.0582 0.2793 0.9803	4.80 4.39 3.22b 5.89 4.63 4.58 3.79a 5.86 0.086 0.071 0.085 0.019 4.54 4.54 3.51 5.87 4.88 4.43 3.50 5.88 0.086 0.071 0.085 0.019 0.1734 0.0633 <.0001	4.80 4.39 3.22b 5.89 6.20a 4.63 4.58 3.79a 5.86 5.44b 0.086 0.071 0.085 0.019 0.038 4.54 4.54 3.51 5.87 5.76b 4.88 4.43 3.50 5.88 5.89a 0.086 0.071 0.085 0.0190 0.038 0.1734 0.0633 <.0001

SEM: Standard error of means

^{a,b}: Means in the same column with different superscripts are significantly different (p<0.05)



Breed and Sex Differences in the Gross Anatomy, Digesta pH and Histomorphology of the Gastrointestinal Tract of Gallus Gallus Domesticus

The live and carcass weights, absolute and relative organ weights of Ross 308 broiler and Venda chickens aged 90 days are presented in Tables 3 and 4. The live and carcass weights of Ross 308 broiler chickens were superior (p<0.05) than those of Venda chickens. The absolute weights of the GIT, crop, proventriculus, gizzard, small intestine, caeca and large intestines of Venda chickens were lighter (p<0.05) than in Ross 308 broiler chickens. Relative weights of the GIT, proventriculus, gizzard and ceca were higher (p<0.05) in Venda chickens than in Ross 308 broiler chickens aged 90 days (Table 4). No significant differences (p>0.05) were observed in Ross 308 broiler and Venda chickens' crop, small intestines, duodenum, jejunum, ileum and large intestines organ weight relative to carcass weight. Sex did not influence the absolute ileum weights of Ross 308 broiler and Venda chickens (p>0.05). However, sex influenced all relative organ weights of Ross 308 broiler and Venda chickens (p<0.05). Interactions of breed and sex influenced (p<0.05) the absolute crop, proventriculus, caeca and large intestine weights. However, breed and sex interaction did not affect the absolute weights of live and carcass weights, GIT, small intestine, duodenum, ileum and jejunum (p>0.05). Traits such as crop, proventriculus, gizzard, small intestine, duodenum and large intestine relative weights were influenced (p<0.05) by breed and sex interaction. There were no breed and sex interactions observed on the relative weights of GIT, jejunum, ileum and caeca (p>0.05).

The absolute and relative organ length of broiler and Venda chickens are presented in Tables 5 and 6. The GIT length were longer (p<0.05) for Ross 308 broiler than Venda chickens. Similarly, male chickens had longer (p<0.05) GIT than their female counterparts.

Table 3 – Live and carcass weight and absolute organ weight (g) of Ross 308 broiler and Venda male and female chickens aged 90 days

Variables	Bre	Breed		Se	ex	SEM	Probability		
	Ross308	Venda	-	Female	Male		Breed	Sex	Breed*Sex
Live weight	2861.8ª	1308.9 ^b	58.99	1903.1 ^b	2267.6ª	58.987	0.000	0.0007	0.0650
Carcassweight	2105.8ª	807.3 ^b	51.30	1306.10 ^b	1607.0ª	51.299	0.000	0.0011	0.4170
GIT	2105.8ª	807.3 ^b	3.27	80.54 ^b	176.93ª	3.2671	0.000	0.000	0.0715
Crop	16.9ª	8.2 ^b	0.94	11.117 ^b	13.915ª	0.9436	0.000	0.0512	0.0398
Proventriculus	11.4ª	7.1 ^b	0.34	8.509 ^b	10.040ª	0.3371	0.000	0.0071	0.0326
Gizzard	53.8ª	35.8 ^b	2.08	40.391 ^b	49.171ª	2.0750	0.000	0.0109	0.0900
Small intestine	78.5ª	45.0 ^b	6.07	51.482 ^b	71.976ª	6.0662	0.0018	0.0350	0.0807
Duodenum	23.8ª	10.3 ^b	4.36	13.085 ^b	20.970ª	4.3560	0.0503	0.0234	0.1287
Jejunum	25.5ª	13.9 ^b	1.77	15.790 ^b	23.584ª	1.7728	0.0004	0.0276	0.6907
lleum	26.0ª	20.3 ^b	1.50	21.089 ^b	25.232ª	1.4983	0.0189	0.0074	0.1545
Caeca†	7.4ª	10.3 ^b	0.58	8.9580 ^b	8.7723ª	0.5771	0.0036	0.0082	0.0393
Large intestine	28.9ª	13.6 ^b	1.923	17.846 ^b	24.675ª	1.9252	0.0001	0.0279	0.0009

SEM: Standard error of means

 ${}^{a,b}\!\!:$ Means in the same row with different superscripts are significantly different

[†]: An average value of each caeca pair

Variables	Bre	ed	SEM	S	ex	SEM		Probability	
	Ross308	Venda	-	Female	Male		Breed	Sex	Breed*Sex
GIT	7.598 ^b	11.380ª	0.4308	6.924 ^b	12.054ª	0.4308	0.0000	0.0000	0.7217
Crop	0.7918 ^b	1.0219ª	0.0580	0.9265ª	0.8872 ^b	0.058	0.0072	0.0068	0.0118
Proventriculus	0.5423 ^b	0.8912ª	0.0261	0.7341ª	0.6994 ^b	0.0261	0.0000	0.0372	0.0038
Gizzard	2.5455 ^b	4.4648ª	0.1189	3.5352ª	3.4751 ^b	0.1189	0.0000	0.0073	0.0465
Small intestine	3.6807 ^b	5.5923ª	0.3119	4.4698 ^b	4.8032ª	0.3119	0.0008	0.0001	0.0218
Duodenum	1.1140 ^b	1.2861ª	0.2071	1.1585 ^b	1.2416ª	0.2071	0.0057	0.0056	0.0186
Jejunum	1.2275 ^b	2.2050ª	0.1552	1.7985ª	1.6340 ^b	0.1552	0.0006	0.0042	0.3421
lleum	1.1984 ^b	1.9083ª	0.1106	1.2609 ^b	1.8458ª	0.1106	0.0005	0.0025	0.3011
Caeca†	0.3620 ^b	1.2795ª	0.0505	0.8783ª	0.7632 ^b	0.0505	0.0000	0.0007	0.9183
Large intenstine	1.3433 ^b	1.7252ª	0.1014	1.5992ª	1.4693 ^b	0.1014	0.0208	0.0059	0.3003

t: An average value of each caeca pair

SEM: Standard error of means

^{a,b}: Means in the same row with different superscripts are significantly different



Table 5 – Absolute organ length (cm) of Ross 308 broiler and Venda male and female chickens aged 90 days

Variables	Bre	Breed		Sex		SEM Probability			
	Ross308	Venda		Female	Male		Breed	Sex	Breed*Sex
GIT	208.82ª	138.78 ^b	8.0887	169.61 ^b	177.99ª	8.0867	0.0001	0.0474	0.0314
Smallintestine	179.08ª	114.25 ^b	8.1068	136.40 ^b	156.93ª	8.1068	0.0001	0.0093	0.1479
Duodenum	34.850ª	22.590 ^b	1.4884	27.380 ^b	30.060ª	1.4884	0.0001	0.0010	0.0027
Jejunum	64.610ª	39.020 ^b	2.4265	47.680 ^b	55.950ª	2.4265	0.0001	0.0284	0.0419
lleum	89.530ª	57.110 ^b	2.3902	73.670ª	72.970 ^b	2.3902	0.0001	0.0086	0.5858
Caeca†	22.880ª	17.540 ^b	0.5430	19.890 ^b	20.530ª	0.5430	0.0000	0.0114	0.0042
Large intestine	39.020ª	11.550 ^b	4.2984	26.190ª	24.350 ^b	4.2984	0.0734	0.0079	0.0582

t: An average value of each caeca pair

SEM: Standard error of means

^{a,b}: Means in the same row with different superscripts are significantly different

 Table 6 – Relative organ length (cm organ/100g Carcass weight) of male and female Ross 308 broiler and Venda chickens aged 90 days

Variables	Bre	ed	SEM	A Sex		SEM	Probability		
	Ross308	Venda	-	Female	Male	-	Breed	Sex	Breed*Sex
GIT	9.994 ^b	17.309ª	0.7862	15.063	12.241 ^b	0.7862	0.0000	0.0219	0.0435
Small intestine	45.9 ^b	37.8ª	9.4830	72.8	10.8 ^b	9.4830	0.4053	0.0001	0.7271
Duodenum	1.6685 ^b	2.8020ª	0.1202	2.4765	1.9940 ^b	0.1202	0.0000	0.0118	0.0834
Jejunum	3.0868 ^b	4.8052ª	0.1583	3.9507	3.9414 ^b	0.1583	0.0000	0.0096	0.1852
lleum	4.3277 ^b	7.0598ª	0.1696	6.2105	5.15570 ^b	0.1696	0.0000	0.0005	0.0073
Caeca†	1.1050 ^b	2.1705ª	0.0592	1.7431	1.5323 ^b	0.0592	0.0000	0.0229	0.0160
Large intestine	1.9080ª	1.4330 ^b	0.2433	1.8683	1.4727 ^b	0.2433	0.0186	0.02671	0.4443

†An average value of each caeca pair

SEM: Standard error of means

^{a,b}Means in the same row with different superscripts are significantly different

The histological parameters of the different small intestines of male and female Ross 308 broiler and Venda chickens are shown in Figures 1 A, B and C. Ileum villi height from female Venda chickens were higher (p<0.05) than those of female Ross 308 broiler, males Ross 308 broiler and Venda chickens. The male and female Ross 308 broiler chickens had higher (p<0.05) ileum and duodenum crypt depths than male and female Venda chickens. The duodenum and ileum villi height/ crypt depth ratio were higher (p<0.05) in male and female Venda chickens than Ross 308 broiler chickens. Breed and sex interactions influenced (51.491±0.0001; 69.020±0.0005) the ileum villus heights. Ileum villi height to crypt depth ratio were higher (p<0.05) in Venda chickens than Ross 308 Venda chickens. Male and females of Venda chickens had higher (p<0.05) ileum villi height to crypt depth ratio than in male and female of Ross 308 broiler chickens. Breed and sex interactions (p>0.05) were observed in duodenum and jejunum crypt depth and villus height/crypt depth ratio.

DISCUSSION

In the current study, gizzard pH was more acidic in male and female of Ross 308 broiler than in male and female of Venda chickens. The above findings

are contrary to those reported by Mabelebele et al. (2014) that Venda chickens had lower gizzard pH values than Ross 308 broiler chickens at 90 days of age. Low pH in the gut of the chickens is usually correlated with increased mineral salt solubility, and this may promote pepsin activity and improve the digestion and absorption of minerals in the upper part of the gastrointestinal tract (Incharoen, 2013). Male and female Venda chickens in the current study were reported to have lower pH values in the jejunum and ileum than values reported in Ross 308 broiler chickens. Indigenous chickens have an ability to support acidic conditions in their intestines. This may have been an adaptive approach to utilizing diets low in nutrient content. Absolute organ weights and lengths were observed to be higher in Ross 308 broiler than Venda chickens. These results were supported by Khadhin et al. (2010) who observed that broiler chickens had higher absolute organ weights than those in Malaysian village fowl. The absolute weights of the intestinal segments (duodenum, jejunum and ileum) were heavier for Ross 308 broiler than in Venda chickens. Perhaps these differences can be due to the obvious differences in carcass weight, growth rate and feed intake between the fast and slow growing chickens (Khadhin et al., 2010).



Breed and Sex Differences in the Gross Anatomy, Digesta pH and Histomorphology of the Gastrointestinal Tract of Gallus Gallus Domesticus

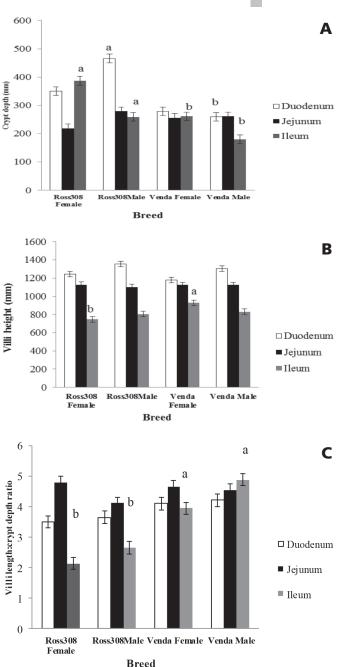

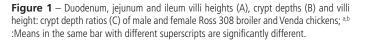

These authors went further to elaborate that the selection process done for the broiler chicken for feed efficiency affects the total size and development of the whole GIT. The organ weight relative to carcass weight of the entire GIT, proventriculus, gizzard and caeca were higher for Venda chickens than broiler chickens. The above findings were similar to those observed by Santos *et al.* (2005). The relative gizzard weight was higher for Venda chickens than broiler chickens, with female having higher relative weight than males. This is contrary to the finding of Figuiredo *et al.* (2002) who

reported that males of four strains had higher relative gizzard weights whereas Santos et al. (2006) indicated that no differences in relative gizzard weight were observed between sexes. The absolute and relative organ weights of broiler chickens were reported to be heavier than in Venda chickens. Male chickens exhibited longer absolute and relative organ length than female chickens. The above findings are supported by Khadhin et al. (2010) who reported that light breed chickens have lighter and shorter intestines than the heavy breeds. However, the duodenum absolute and relative length was affected by neither sex nor breed. The results of the dimorphic comparison of the organ weights and length of the two breeds clearly indicated that they were superior for males than females in the current study and also related studies by Mobini et al. (2011) for broiler chickens, Ankney & Afton (1988) in Shoveler Anas clyeata, Miller (1974) in Mallard Anas platyhynchos and Pullianen (1976) in Willow Grouse Lagopus lagopus. These authors also elaborated that the morphometric results show a strong dependency of intestinal growth (all parameters) on carcass weight. It was also suggested that the fact that females have lighter and shorter digestive organs may better adjust them to changing in feeding conditions than those of males. Longer intestines which were observed in males and females of broiler chickens are associated with ability to digest feed efficiently and provide greater surface area for nutrient absorption. This in turn assists in faster growth rate that is observed in these breeds than slow growing breeds.

Ileum villus heights of female Venda chickens were higher than those of female Ross 308 broiler and males Ross 308 broiler and Venda chickens. These findings are contrary to those reported by Khadhin et al. (2010) who indicated that villus height for all the intestinal segments were higher for broiler chickens than Malaysian village fowl. The current findings also debunk the hypothesis that differences between the histological parameters of fast and slow growing chickens are supported by metabolic carcass weight, and therefore, absorptive surfaces of the small intestines are directly related to metabolic requirements (Mayhew and Middleton, 1985). Furthermore, contrary to the current findings, James et al. (1988); Smith et al. (1990) and Khadhin et al. (2010) reported that the presentation of nutrients within the small intestine constitutes one of the most potent ways to modify villus structures for different groups of chickens selected for higher growth rate. Numerically, the duodenum had the highest villi height followed by jejunum and the lowest heights were observed for the ileum in the current study in



both breeds and sexes, which is in agreement with the findings of Khadhin *et al.* (2010), Yamauchi (2002) and Lidia *et al.* (1998). The male and female Ross 308 broiler chickens had higher ileum and duodenum crypt depths than male and female Venda chickens. The duodenum and ileum villus height/ crypt depth ratios were higher in male and female Venda chickens than in Ross 308 broiler chickens, this may also be an adaptive feature that enables indigenous chickens to effectively utilize diets with low nutrient content.

CONCLUSION

Results of the present study indicate that breed and sex differences exist. It was evidenced that the slow growing indigenous Venda chickens have a lower carcass weight than Ross 308 broiler chickens. Sex differences were also found. Male chickens are heavier than females regardless of the breed. Digestive organs of Ross 308 chickens had higher weights and the GIT were longer than in Venda chickens. This gives the GIT of Ross 308 chickens a higher capacity for digestion and absorption of nutrients, thus, they attain higher carcass weights. Ileal villi length was higher in indigenous Venda chickens, however, this did not translate to better growth performance than the Ross 308 chickens. The effect of genotype tends to limit the performance of indigenous Venda chickens, crossbreeding could be a way to improve the productive performance and be further investigated. It is inferred that phylogeny and not diet may be the main factor influencing anatomy of the digestive system, digesta pH and histomorphology as both chicken breeds were fed a similar diet.

REFERENCES

- Aitken RNC. A histochemical study of the stomach and intestine of the chicken. Journal of Anatomy 1958;453-466.
- Ankney CD, Afton AD. Bioenergetics of breeding Northern Shovelers:diet, nutrient reserves, clutch size, and incubation. Condor 1988;90:459-472.
- Calhoun ML. Microscopic anatomy of the digestive system of the chicken. Ames: Iowa State Colleage Press;1954.
- Carrijo AS, Wood LA, Sartori J, Pezzato AC, Gill JC, Cruz VC, et al. Garlic powder in the alternative feeding broilers. Brazilian Agricultural Research 2005;40:673-679.
- Figueiredo EPA, Rosa OS, Omm ER, Boff Já, Bassi L. Peso e tamanho dos órgãos de diferentes linhagens de frangos de corte. Revista Brasileira Ciência Avícola 2002;4:95.
- Gracia MI, Araníbar MJ, Lázaro R, Medel P, Mateos GG. α–Amylase supplementation of broiler diets based on corn. Poultry Science Journal 2003;82:436-442.

Breed and Sex Differences in the Gross Anatomy, Digesta pH and Histomorphology of the Gastrointestinal Tract of Gallus Gallus Domesticus

- Hassouna, EMA. Some anatomical and morphometrical studies on the intestinal tract of chicken, duck, goose, turkey, pigeon, dove, quail, sparrow, heron, jackdaw, hoopoe, kestrel and owl. Assiut Veterinary Medical Journal 2001;44:47-78.
- Incharoen T, Maneechote P. The effects of dietary whole rice hull as insoluble fiber on the flock uniformity of pullets and on the egg performance and intestinal mucosa of laying hens. American Journal of Agricultural and Biological Sciences 2013;8:323-329.
- James PS, Smith MW, Tivey DR. Single villus analysis of disaccharidase expression by different regions of the mouse intestine. Journal of Physiology 1988;401:533-545.
- Jamroz D. Comparative characteristics of gastrointestinal tract development and digestibility of nutrients in young chickens, ducks and geese. Proceedings of the 15th European Symposium on Poultry Nutrition; 2005 Sept 25-29; Balatonfured. Hungary. P.74-85.
- Jimenez-Moreno E, Gonzalez-Alvarado JM, Lazaro R, Mateos GG. Effects of type of cereal, heat processing of the cereal and fiber inclusion in the diet on gizzard pH and nutrient utilization in broilers at different stages. Poultry Science 2009;88:1925-1933
- Kadhim KK, Zuki ABZ, Noordin MM, Babjee SA, Khamas W. Growth evaluation of selected digestive organs from day one to four months post-hatch in two breeds of chicken known to differ greatly in growth rate. Journal of Animal and Veternary Advances 2010;9:995-1004.
- Khadim KK, Zuki ABZ, Noordin MM, Babjee SMA, Zamri-Saad M. Morphological study of pancreatic duct in red jungle fowl. African Journal of Biotechnoly 2010;9:7209-7215.
- Krás RV, Kessler AM, Ribeiro AML, Henn JD, Bockor L, Sbrissia AF. Effect of dietary fibre, genetic strain and age on the digestive metabolism of broiler chickens. Brazilian Journal of Poultry Science 2013:15:83-90.
- Lidia O, Rudiger W, Oswald R, Walter H, Eckhard W. Intestinal dimensions of mice divergently selected for carcass weight. Anatomical Record 1998;25:292-299
- Mabelebele M, Alabi OJ, Ng'ambi JW, Norris D, Ginindza MM. Comparison of gastrointestinal tracts and pH values of digestive organs of Ross 308 broiler and indigenous Venda chickens fed the same diet. Asian Journal of Animal and Veterinary Advances 2014;9:71-76.
- Mateo R, Castells G, Green AJ, Godboy C, Cristofol C. Determination of porphyrins and biliverdin in bile and excreta of birds by a single liquid chromatography-ultraviolet detection analysis. Journal of Chromatography 2004;810:305-311
- Mayhew TM, Middleton C. Crypts, villi and microvilli in the small intestine of the rat. A stereological study of their variability within and between animals. Journal of Anatomy 141:1-17.
- Miller MR. Digestive capabilities, gut morphology, and caecal fermentation in wild waterfowl fed various diets [thesis]. Davis (CA): University of California; 1974. p.87.
- Mobini B. Age-dependent morphometric changes of different parts of small and large intestines in the Ross broilers. International Journal for Agro Veterinary and Medical Sciences 1985;5:456-463.
- Pulliainen E. Small intestine and caeca lengths in the willow grouse in Finnish Lapland. Annales Zoologici Fennici 1976;13:195–199.
- Rahmani HR, Speer W, Modirsanei M. The effect of intestinal pH on broiler performance and immunity. International Journal of Poultry Science 2005;4:713-717.
- Samanya M, Yamauchi KE. Histological alterations of intestinal villi in chickens fed dried Bacillus subtilis var.natto. Comparative Biochemistry and Physiology Part A: Molecular and Integrative Physiology 2002;33:95-104.



- Santos AL, Sakomura NK, Freitas ER, Fortes CMS, Corilho ENVM. Comparison of free-range broiler chickens raise in confined or semiconfined systems, Brazilian Journal of Poultry Science 2005;7:85-92.
- SAS. Statistical analysis system. User's guide:statistics. 11th ed. Raleigh: SAS Institute; 2008.
- Smith MW, Mithcell MA, Peacock MA. Effects of genetic selection on growth rate and intestinal structure in the domestic fowl (Gallus domesticus). Comparative Biochemistry Physiology, 1990;97:57-63.
- Uni Z, Ganot S, Sklan D. Posthatch development of mucosal function in the broiler small intestine. Poultry Science 1999;77:75-82.
- Yamauchi K. Review on chicken intestinal villus histological alterations related with intestinal function. Journal of Poultry Science 2002;39:229-242.