RELATO DE CASO

PULMONARY SCHISTOSOMIASIS: BRONCHOPNEUMONITIS PROBABLY DUE TO SCHISTOSOMULAE

Ênio Roberto Pietra Pedroso, José Roberto Lambertucci, Manoel Otávio da Costa Rocha, Dirceu Bartolomeu Greco, Cid Sérgio Ferreira, Davidson Pires de Lima and Pedro Raso.

A clinical and radiological picture of bronchopneumonia was observed in a patient between the second and third weeks post-infection with cercariae of S. mansoni.

There was a spontaneous recovery without sequelae in 20 days and the clinical and radiological alterations were interpreted as associated with the passage of schistosomulae through the lungs.

Key words: Pulmonary schistosomiasis, Bronchopneumonitis and schistosomulae. Pre-postural schistosomiasis. Lung and schistosomulae.

In Brazil various pulmonary changes associated with Schistosoma mansoni infection have been reported ^{8 9 10 11}. These pulmonary abnormalities were mainly secondary to the presence of the eggs deviated from the portal system or to the adult parasites and their metabolic products.

This paper reports the changes visualized in the radiological study of the thorax, observed between the second and third week after the probable infecting bathe in a *S. mansoni* endemic area, of a patient who developed an acute non toxemic form of schistosomiasis.

CASE REPORT

VPR, a 17 year-old non-caucasian male, born and living in the city of Belo Horizonte, Brazil, bathed for the first time in stream water in the surroundings of his home town. During the bath and immediately afterwards he complained of disseminated cutaneous pruritus which faded spontaneously in a few hours. A week later a mild and sporadic cough developed, without expectoration or malaise. Examined in an outpatient service a chest x-ray was read as normal (Figure 1) and aspirin was prescribed. He stayed asymptomatic for another week when coughing started again, this time more intense with mucous sputum in small amounts, mild dyspnoea, asthenia and sweating. He then started to have diarrhea, five to eight times a day, with tenesmus, without pus, blood or anal pruritus. Admitted to the hospital a chest x-ray disclosed

Núcleo de Estudos sobre Esquistossomose. Faculdade de Medicina. UFMG. Departamento de Clínica Médica da Faculdade de Medicina da Universidade Federal de Minas Gerais. Av. Alfredo Balena, 190, Belo Horizonte, 30.000, Minas Gerais, Brasil.

Recebido para publicação em 9/4/1984.

bilateral micronodules especially on the right side (Figure 2). He appeared toxemic, emaciated, the axillary temperature was 38°C, pulse was 98, respiratory rate 30 and blood pressure 120/80 mmHg. Sparse bilateral crepitating and subcrepitating rales were present. Cardiac auscultation disclosed physiological S2 splitting. The abdomen was flat with increased peristalsis. The liver was tender, palpable at 12 cm from the inferior costal magin at the right hemiclavicular line. The spleen was enlarged and tender (Boyd type II). The blood count was 4,500,000 erythrocytes per mm³, haemoglobin 14,5 hematocrit 42%, leukocytes 16,000 per mm³ (2% bands, 50% segs, 23% eosinophils, 0% basophils, 20% lvmphocytes, 3% monocytes), ESR 35 mm in one hour and the prothrombin time 80% of normal. The levels of transaminases (SGOT, SGPT), LDH, alkaline phosphatase, urinalysis, fasting glycemia and urea were normal. Several sputum analyses for acid fast bacilli and bacterioscopy showed only isolated gram positive cocci. To assist in the diagnosis of the prepostural acute phase of schistosomiasis a needle liver biopsy was done. It showed hepatitis in small systematised foci, with an exudate of neutrophils, lymphocytes and rare eosinophils. A few hepatocytes were necrosed. Loss of basophilia was seen and hydropic degeneration in other hepatocytes. The sinusoids were narrowed in the areas of degeneration and swollen in some other areas. The Kupffer cells were hypertrophic but not hyperplastic. These findings suggest the pre-postural acute phase of the disease¹. Six stools analyses were negative for eggs or larvae of parasites. The patient was kept in the hospital on symptomatic medication for 20 days and during this period the respiratory complaints disappeared and evacuation and consistency of the stools became normal. A control y-ray 40 days Pedroso ERP, Lambertucci JR, Rocha MOC, Greco DB, Ferreira CS, Lima DP, Raso P. Pulmonary schistosomiasis: broncopneumonitis probably due to schistosomulae. Revista da Sociedade Brasileira de Medicina Tropical 17:213-215, Out-Dez, 1984

after the probable infecting bathe was the same as Figure 1; the patient had no symptoms at this time. On physical examination liver and spleen remained unchanged. Total leukocyte count was 10000 per mm³ with 15% eosinophils, ESR 38 mm in one hour and the stools examination disclosed viable eggs of *S. mansoni* (Kato's method).

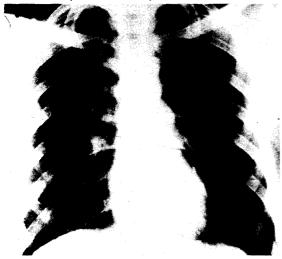

Figure 1: Chest x-ray. One week after the infecting bathe. The same appearance was observed 6 weeks after the infecting bathe.

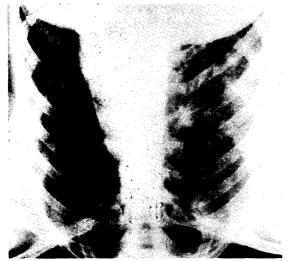

Figure 2: Chest x-ray. Three weeks after the infecting bathe.

DISCUSSION

Pulmonary involvement in schistosomiasis mansoni has been reported both in animal infections and in man. Pulmonary migration is a critical phase for the parasite. The schistosomules during migration in

experimental animals can be found in the lungs around 22 hours after the cercarial penetration reaching their maximum number by the sixth day. They can stay in the lungs from three to 21 days¹⁷ and during this period the parasite does not seem to develop. Since Lampe's work² it is known that the lesions in the respiratory system due to the schistosomules are inconstant and usually mild, being mainly arteriolitis, arteritis, endoarteritis and foci of necrosis 45613. Congestion and rupture of alveolar capillaries, with small foci of hemorrhage inside the alveolus may also occur¹⁷. Lichtenberg et al³ have recently observed minimal focal reaction around the schistosomules in lungs of infected mice. Sami 14 and Sami et al^{15} attributed the phenomenon of small airway obstruction to the larvae passing through the lungs, probably due to hypersensitivity reactions and/or local destruction of the schistosomulae¹².

The anatomical changes secondary to the presence of schistosomules in the human lungs are not fully understood since most knowledge stems from animal work. It is known that during this period in human infection transient or persistent respiratory symptoms may occur. Systemic manifestations like tiredness, vertigo, mucosanguineous diarrhea, diffuse lymphadenopathy, and splenomegaly may also occur, a prodrome of a toxic-infectious process⁷.

The present case is of a person who immediately after contact with stream water had a disseminated cutaneous pruritus, and two weeks later developed a clinical picture of bronchopneumonia, fever, diarrhea, acute hepatosplenomegaly and blood eosinophilia. The parasitological analysis of the feces, negative at first, became positive with eggs of S. mansoni and the liver biopsy showed non specific hepatitis. The initial symptoms predicted a serious clinical outcome that in fact did not occur, the clinical course was benign with spontaneous recovery. This prodromal phase of acute schistosomiais mansoni has been previously reported⁷; however, in our patient we were able to witness radiologically the pulmonary changes in the pre-postural phase of the disease due to the passage through the lungs of the schistosomules. This is different to the case reported by Santiago and Ratton¹⁶ secondary to the eggs. The x-ray resembles a bacterial or viral infection. The clinical findings of eosinophilia, diarrhea and the appearance of S. mansoni eggs in the stools and the liver biopsy pattern confirmed the diagnosis of lung involvement secondary to schistosomiasis. We still have no way of explaining the predominantly right side involvement of the lung but it may be due to the pattern

Pedroso ERP, Lambertucci JR, Rocha MOC, Greco DB, Ferreira CS, Lima DP, Raso P. Pulmonary schistosomiasis: broncopneumonitis probably due to schistosomulae. Revista da Sociedade Brasileira de Medicina Tropical 17:213-215, Out-Dez. 1984

of migration of the schistosomulae from the lungs to the liver¹. The clinical evolution excluded other parasitic infections.

In this case the schistosome infection behaved clinically like a bronchopneumonitis and radiologically as a diffuse non migratory micronodular condensation with spontaneous and complete recovery in 20 days.

It must be emphasized that: 1. the exuberance of the prodromal period is not always followed by a serious clinical course; 2. the pulmonary changes secondary to the schistosomules may be intense enough to be expressed as respiratory symptoms; 3. the radiological picture may be that of a bronchopneumonitis; 4. local and systemic hypersensitivity phenomena could be responsible for the clinical and radiological manifestations.

RESUMO

Relata-se o caso de um paciente que após 2 a 3 semanas de contato infectante com cercárias desenvolveu quadro clínico e radiológico de broncopneumonite. O paciente não possuía infecção esquistossomótica anterior. Houve recuperação espontânea, sem seqüela em 20 dias e as alterações clínicoradiológicas foram interpretadas em associação à passagem de esquistossômulos pelos pulmões.

Palavras chaves: Esquistossomose pulmonar. Broncopneumonite por esquistossômulo. Esquistossomose pré-postural. Pulmão e esquistossômulo.

REFERENCES

- Bogliolo L, Neves J. Ocorrência de hepatite na forma aguda ou toxêmica da esquistossomose mansoni, antes da manutenção dos vermes e da postura dos ovos com algumas considerações sobre a forma aguda ou toxêmica da esquistossomose. Anais da Faculdade de Medicina da Universidade Federal de Minas Gerais 22: 47-74, 1965.
- Lampe PHJ. Bilharziosis in Surinam. Geneeskund zydschrift voor wederlandsch. Indie Bandoeng 65: 546-560, 1925.
- Lichtenberg FV, Sher A, McIntyre SA. A lung model of schistosome immunity in mice. American Journal of Pathology 87: 105-124, 1977.
- Magalhães Filho A. Pulmonary lesions in mice experimentally infected with S. mansoni. American Journal of Tropical Medicine and Hygiene 8: 527-535, 1977.
- Marques RJ. Esquistossomose mansônica, aspectos semiológicos da chamada f rma cardiopulmonar. Jornal Brasileiro de Medicina 8: 325-333, 1964.

- Meira JA. Estudo clínico das formas pulmonares da esquistossomose mansônica (Doença de Manson-Pirajá da Silva). Arquivo de Círurgia e Clínica Experimental 6: 3-136, 1942.
- 7. Neves J, Lobo-Martins NRL, Tonelli E. Forma toxèmica da esquistossomose mansoni. Considerações diagnósticas em torno de 50 casos identificados em Belo Horizonte. Hospital 70: 143-163, 1966.
- Neves J, Pedroso ERP, Greco D, Souza DWC, Rocha MOC, Raso P. Esquistossomose pulmonar I. Forma crônica extensa sem hipertensão pulmonar e na ausência de hipertensão portal. Revista da Sociedade Brasileira de Medicina Tropical 13: 25-34, 1979/80.
- Neves J, Pedroso ERP, Souza DWC, Greco D, Rocha MOC, Raso P. Esquistossomose pulmonar II. Forma crônica reativada com hipertensão e cor pulmonale. Revista da Sociedade Brasileira de Medicina Tropical 13: 35-44, 1979/80.
- 10. Neves J. Pedroso ERP, Oréfice F, Souza DWC, Greco D, Rocha MOC, Raso P. Esquistossomose pulmonar III. Forma crônica extensa com hipertensão pulmonar e na vigência de hipertensão portal associada a provável coroidite e retinite esquistossomótica. Revista da Sociedade Brasileira de Medicina Tropical 13: 45-53, 1979/80.
- 11. Pedroso ERP, Neves J, Marinho RP, Lambertucci JR, Souza DWC, Rocha MOC. Esquistossomose pulmonar crônica IV. Alterações pulmonares pós-tratamento com oxamniquine. XIV Congresso da Sociedade Brasileira de Medicina Tropical, João Pessoa. Resumos dos temas livres, p. 112, 1978.
- Raso P, Bogliolo L. Patologia. In: Cunha AS (ed) Esquistossomose mansoni. USP, São Paulo, Cap. 5, p. 77-130, 1970.
- Ritchie LS, Berrios-Duran LA. A simple procedure for recovering schistosome eggs in mass from tissues. Journal of Parasitology 47: 363-365, 1961.
- Sami AA. Pulmonary manifestations of schistosomiasis.
 Diseases of the Chest 19: 698-705, 1951.
- Sami AA, Gomes T, El-Alami M. Parenchymatous, bronchopulmonary, manifestations of pulmonary bilharziais. Diseases of the Chest 38: 528-532, 1960.
- Santiago JM, Ratton JL. Quadro clínico das formas pulmonares. In: Cunha AS (ed) Esquistossomose mansoni, USP, São Paulo, Cap. 6, p. 179-183, 1970.
- Wilks NE. Lung-to-liver migration of schistosomes in the laboratory mouse. American Journal of Tropical Medicine and Hygiene 16: 599-605, 1967.