



Comparative Analysis Between Isolated Posterior and Anteroposterior Approaches for Severe Scoliosis Treatment

Análise comparativa entre as abordagens cirúrgicas por via posterior isolada e por via anteroposterior para tratamento de escoliose severa

Saulo Rabelo Lima Verde¹ Emílio Crisóstomo Lima-Verde² Cláudio Paula Pessoa Dias Junior³ Gisele Façanha Diógenes Teixeira¹ Cláudio Sousa Prado Filho¹ Caio Lúcio Alencar De Andrade¹

Rev Bras Ortop 2023;58(5):e712-e718.

Address for correspondence Gisele Façanha Diogenes Teixeira, MD, Rua Pereira de Miranda, 575, apto 132, torre 6, Papicu, 60175045, Fortaleza, CE, Brasil (e-mail: giselefacanha@yahoo.com.br).

Abstract

Objective To comparatively analyze isolated posterior and double surgical approaches for the treatment of severe scoliosis.

Methods We retrospectively analyzed medical records of 32 patients with scoliosis angular value > 70° submitted to surgical treatment in a tertiary hospital between 2009 and 2019. These patients were divided into two groups: PV group with 17 patients submitted to arthrodesis by isolated posterior route (PV) and APV group with 15 patients approached anteriorly and posteriorly (APV). In the PV group, there were 16 female patients and 1 male, with a mean age of 16.86 years old. In the APV group, there were 10 female patients and 5 males, with a mean age of 17.71 years old. Cobb angles were measured by a single spinal surgeon manually on panoramic radiographs, orthostasis before and after surgery. Weight, pre- and postoperative height, and duration of the procedure were also evaluated.

Keywords

- ► escoliosis
- ► thoracotomy
- vertebral arthrodesis

Results In the PV group, preoperative and postoperative Cobb angles, verified in the main curve, were $96.06 \pm 8.45^{\circ}$ and $52.27 \pm 15.18^{\circ}$, with an average correction rate of 0.54 ± 0.16 , respectively. In the APV group, these values were $83.12\pm11.60^\circ$ for preoperative Cobb angle, and $48.53 \pm 10.76^{\circ}$ postoperatively, with correction rate of the main curve of 0.58 ± 0.11 .

Work developed in the Department of Orthopedics of Hospital Geral de Fortaleza, Fortaleza, CE, Brazil.

received August 21, 2022 accepted October 18, 2022 DOI https://doi.org/ 10.1055/s-0043-1768622. ISSN 0102-3616.

© 2023. Sociedade Brasileira de Ortopedia e Traumatologia. All rights reserved.

This is an open access article published by Thieme under the terms of the Creative Commons Attribution-NonDerivative-NonCommercial-License, permitting copying and reproduction so long as the original work is given appropriate credit. Contents may not be used for commercial purposes, or adapted, remixed, transformed or built upon. (https://creativecommons.org/ licenses/by-nc-nd/4.0/)

Thieme Revinter Publicações Ltda., Rua do Matoso 170, Rio de Janeiro, RJ, CEP 20270-135, Brazil

¹Orthopedist and traumatologist, Department of Orthopedics, Fortaleza General Hospital, Fortaleza, CE, Brazil

²Orthopedic surgeon, Articular Clinics, Fortaleza, CE, Brazil

³Orthopedic surgeon, Cohen Institute, São Paulo, SP, Brazil

Conclusion The two forms of surgical approach for the treatment of severe scoliosis were astowed as to the rate of correction of the deformity. Therefore, isolated posterior access has an advantage over the double approach, based on shorter surgical time, shorter hospital stay, and less risk of complications

Resumo

Objetivo Analisar comparativamente as abordagens cirúrgicas por via posterior isolada e dupla abordagem para tratamento da escoliose severa.

Métodos Analisou-se retrospectivamente prontuários de 32 pacientes com escoliose de valor angular > 70° submetidos a tratamento cirúrgico em hospital terciário entre 2009 e 2019. Dividiu-se estes pacientes em dois grupos: Grupo VP com 17 pacientes submetidos a artrodese por via posterior isolada (VP) e Grupo VAP com 15 pacientes abordados por via anterior e posterior (VAP). O Grupo VP apresentou 16 pacientes do sexo feminino e 1 do masculino, com idade média de 16,86 anos. No grupo VAP, 10 pacientes do sexo feminino e 5 do masculino, com idade média de 17,71 anos. Os ângulos de Cobb foram mensurados por único cirurgião de coluna, manualmente, em radiografias panorâmicas, em ortostase no pré- e pós-operatório. Foram avaliados também peso, altura pré- e pós-operatória e duração do procedimento.

Resultados No Grupo VP, o ânqulo de Cobb pré-operatório e pós-operatório, verificados na curva principal, foram respectivamente $96,06^{\circ} \pm 8,45^{\circ}$ e $52,27 \pm 15,18^{\circ}$, apresentando taxa média de correção de 0.54 ± 0.16 . No grupo VAP, esses valores foram de $83,12^{\circ} \pm 11,60^{\circ}$ para o ângulo de Cobb pré-operatório, $48,53 \pm 10,76$, pós-operatório, com a taxa de correção da curva principal de 0.58 ± 0.11 .

Conclusão As duas formas de abordagem cirúrgica para tratamento de escoliose severa se equiparam quanto à taxa de correção da deformidade. Portanto, o acesso posterior isolado apresenta vantagem em relação a dupla via, baseado no menor tempo cirúrgico, menor tempo de internação e menos risco de complicações

Palavras-chave

- escoliose
- ► toracotomia
- ► artrodese vertebral

Introduction

Scoliosis is defined as a three-dimensional deformity of the spine with an angulation > 10° in the coronal plane, with idiopathic scoliosis of the adolescent as its most common type.1

The surgical access historically indicated to treat severe scoliotic deformities in patients with skeletal maturity is the double approach route, in which both anterior and posterior access (APV) is made.^{1,2}

In some countries, APV is the recommended access for surgical approach to scoliosis of neuromuscular etiology, with rigid curvatures and that do not correct to < 60° on radiographs with inclination.^{1,2}

The previous approach was proposed with the objective of providing better rates of deformity correction.²⁻⁴ However, due to the need for chest and abdomen invasion in some cases, anterior access has been pointed out as a cause of significant complications and morbidities in adult patients.⁵

The posterior access route (PV) for thoracic and lumbar spine arthrodesis with instrumentation through pedicular screws is the gold standard for the treatment of progressive idiopathic scoliosis.³

The surgical technique of posterior vertebral fusion is in constant actualization. The use of segmental instrumentation has been improved, at first with Luque wires, and later, with multiple hooks and hybrid instrumentation.⁶

Recently, sublaminar bands were created, with action similar to that of sublaminar wires, and, in selected cases, they add to the correction of scoliosis, associated with pedicular screws.³

The current constructions use pedicular screws in the lumbar and thoracic spine, becoming great allies in the correction of deformities. In the treatment of severe progressive idiopathic scoliosis, they present good corrective rates for severe defects angulation, with a small number of complications. In this context, the relevance of the anterior pathway has been questioned, even in severe scoliosis.³

Performing comparative analysis between surgical approaches by isolated posterior route and anterior-posterior approach for treatment of severe scoliosis

Materials and Methods

The present study was approved by the ethics and research committee of our institution under CAAE number: 46852321.7.0000.5040 and Opinion 4,732,781

We retrospectively analyzed the clinical and radiographic records of 32 patients with scoliosis with curvature $\geq 70^{\circ}$ followed in an orthopedics service in a tertiary hospital.

The selection of patients submitted to anterior and posterior or only posterior approach was performed randomly and alternately, being approached by the same surgeon, with his team, from 2009 to 2019, in said service. All patients had preoperative planning, surgical procedure, and postoperative follow-up of at least 2 years in the orthopedic outpatient clinic.

Patients were divided into 2 groups. The group of patients operated by PV comprised 17 individuals (PV group) and there were 15 patients in the group approached by APV (APV Group). All patients operated by double approach underwent the procedure in two surgical times, with an average interval of 15 days between the procedures.

Anterior surgery was performed by thoracotomy or thoracofrenolumbotomy performed in the hemithorax corresponding to the convexity of the curve, associated with discectomy of 3 to 5 levels at the apex of the deformity and anterior arthrodesis with the use of rib bone graft removed in the surgical route.

The posterior pathway was performed through median longitudinal incision and instrumentation with bilateral pedicled screws in all possible segments, associated with reduction and fixation maneuver with two longitudinal rods and autologous bone graft of the blades and spinous processes.

The patients were submitted to anthropometric evaluation and radiographic examinations of the total spine with posteroanterior incidences and orthostasis profile, and lateral inclinations in supine position.

Radiographs were performed to evaluate the deformities: calculation of Cobb angles, determination of structured curves, and for surgical planning. Anthropometric parameters were weight, and height before and after surgery.

Surgical time, weight, height, duration of surgery and Cobb angle value were evaluated.

Intraoperative neurophysiological monitoring was used in all patients. The use of Cell-saver to prevent blood loss was randomly performed due to another ongoing study. All patients were supported by postoperative ICU and were able to walk before the 3rd postoperative day.

Inclusion and Exclusion Criteria

Patients with congenital or neuromuscular scoliosis and those with major curves $< 70^{\circ}$ were excluded from the study. The inclusion criteria used were structured and rigid curves scoliosis with Cobb angle $\geq 70^{\circ}$.

Data Analysis

The data were expressed as mean and standard deviation, submitted to the Kolmogorov-Smirnov normality test, and analyzed using the Student t test (intergroup analysis) and paired t test (intragroup analysis) (parametric data). All analyses were performed adopting a 95% confidence in the software IBM SPSS Statistics for Windows, version 20.0 (IBM Corp., Armonk, NY, USA).

Results

In the PV approach group, the mean preoperative Cobb angle (main curve) was 96.00°. After surgery, the mean Cobb angle was 43.08°, with a mean variation of 52.27°. The mean correction rate was 54% (**-Table 1**).

In the APV approach group, the mean preoperative Cobb angle (main curve) was 83.2°. After surgery, the mean Cobb

Table 1 Comparative analysis between the posterior and double approaches

Access routes			
	PV Group	APV Group	p-value
Age (years old)	16.86 ± 7.82	17.71 ± 4.59	0.710 ^a
Weight	43.17 ± 8.76	50.34 ± 7.73	0.036 ^a
Gender (M/F)	5/10	1/16	0.76 ^b
Height			·
Preoperative	1.50 ± 0.12	1.54 ± 0.09	0.226ª
Postoperative	1.58 ± 0.08	1.61 ± 0.08	0.324 ^a
p-value	< 0.001 ^c	< 0.001°	
Duration	228.64 ± 95.50	367.94 ± 83.76	< 0.001 ^{to}
PV Segments	12.82 ± 1.99	12.12 ± 1.83	0.348 ^a
Coronal Cobb angle			·
Preoperative	96.06 ± 8.45	83.12 ± 11.60	0.001 ^a
Postoperative	43.80 ± 17.36	34.59 ± 9.37	0.067 ^{to}
p-value	< 0.001 ^c	< 0.001°	
Cobb angle variation	52.27 ± 15.18	48.53 ± 10.76	0.424 ^a
Correction rate	54 ± 16%	58 ± 11%	0.443 ^B

Abbreviations: APV, anteroposterior approach; F, female; M, male; PV, posterior approach.

^a– Student's t-test (mean \pm standard deviation); ^b - Fisher exact test (n, %); ^c - Paired t-test.

angle was 34.59°, with an average variation of 48.53°. The mean correction rate was 58% (►Table 1).

There was no statistical significance in the variation of the correction rate between the double-approach group (anterior and posterior) compared with the single (posterior) approach group (►Table 1).

Discussion

Spinal fusion with instrumentation is indicated in adolescents with scoliosis, with immature skeleton, when the Cobb angle of the primary curve exceeds 45°. 11 However, choosing single versus double approach for rigid and severe scoliosis is still

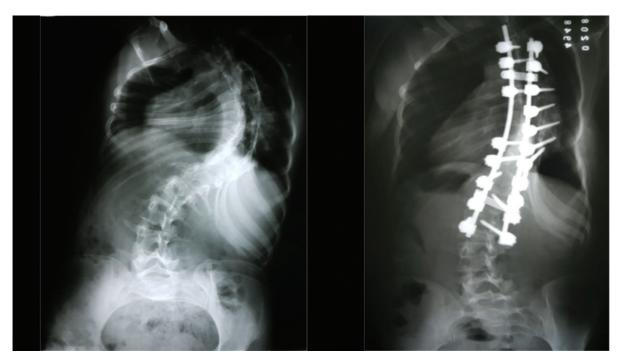

Fig. 1 Pre- and postoperative moments of severe scoliosis $> 70^{\circ}$ with double approach.

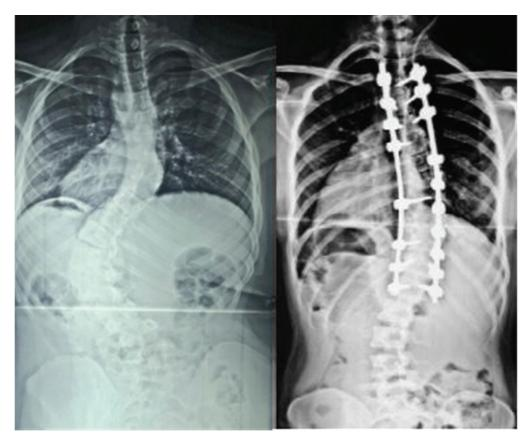

Fig. 2 Pre- and postoperative moments of severe scoliosis > 70° with single approach.

716

controversial. Bullman et al. ¹² and Shao et al. ⁹ consider that the combined approach is safe, effective, and leads to a good three-dimensional correction of severe curves with fewer neuro-muscular complications, infection and pseudoarthrosis.

Yamin et al.¹³ concluded that anterior release and halopelvic traction followed by posterior instrumentation and arthrodesis was a safe and effective way to treat rigid scoliosis. Sucato et al.¹⁴ revealed that the correction of the

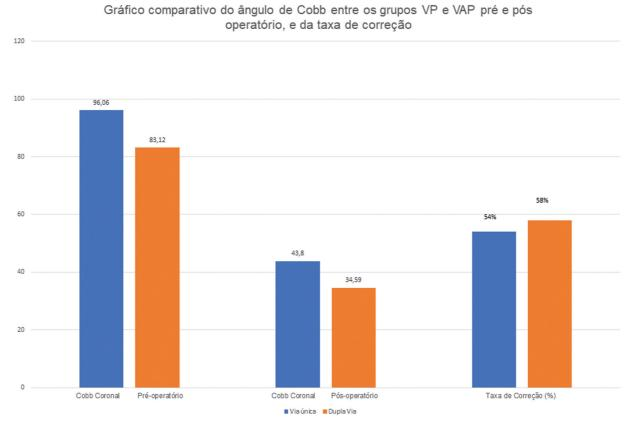

Fig. 3 Comparative graph of the Cobb angle between the PV and APV groups before and after surgery, and the correction rate.

Gráfico comparativo de tempo cirúrgico entre os grupos VP e VAP

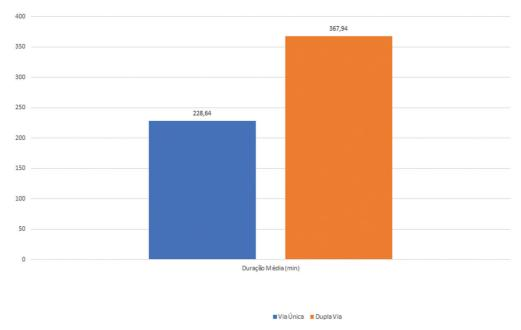

Fig. 4 Comparative graph of surgical time between the PV and APV groups.

coronal plane was lower in the single approach group compared with the double-route group. The anterior release procedure via thoracoscopy did not affect pulmonary function and was recommended in the treatment of idiopathic scoliosis. Meanwhile, Good et al. 15 and Lin et al. 8 suggested that single-way access is effective for correcting moderate and severe curves, avoiding the side effects of the double approach. In the present study, double route and isolated posterior route were performed with good corrections in both, as shown in **Figs. 1** and **2**.

In the present study, it was evidenced that the single posterior access can achieve similar results of angular correction compared with the double-approach treatment (►Fig. 3).

Many studies have concluded that the technique of correction only by posterior route can reduce blood loss, surgery time, hospitalization time, and hospital expenses.7,16-20 These findings corroborate the results of the present study, in which the surgery time is significantly longer in the double-approach technique, increasing the risks related to major surgeries (►Fig. 4).

According to Chen et al.,²¹ the Cobb angle is a very important parameter for judging the effectiveness of surgery in high-grade scoliosis; in its meta-analysis, there was no statistical relevance in the difference between the double and single approach groups, regardless of how severe the curves were evaluated.

Conclusion

In our study, there was no statistically significant difference between the mean correction rates of the main curves between the two studied groups. In fact, the posterior single pathway presented a better mean cobb angle variation.

It is noteworthy that the posterior single approach technique has a lower rate of surgical complications, blood loss, surgical time, hospital stay, and hospital expenses, according to several literary studies. 12,18-21

In conclusion, posterior single access, performed by experienced surgeons, seems to be effective and safe in the treatment of severe scoliosis, and there is no statistically proven benefit of the combined pathway in relation to the postoperative correction rate.

Contributions of the Authors

Each author contributed individually and significantly to the development of this article: Verde S. R. L., Verde E. C. L., JAAO, and Dias Júnior C. P. P. elaborated the study; Dias Júnior C. P. P., GFDT, Prado Filho C. S,. and Andrade C. L. A wrote the article; Verde S. R. L. had the primary responsibility for the final content. All authors read and approved the final content of the article.

Financial Support

The present study received no financial support from either public, commercial, or not-for-profit sources.

Conflict of Interests

The authors have no conflict of interests to declare.

References

- 1 Hoashi JS, Cahill PJ, Bennett JT, Samdani AF. Adolescent scoliosis classification and treatment. Neurosurg Clin N Am 2013;24(02): 173-183
- 2 Bradford DS, Tay BK, Hu SS. Adult scoliosis: surgical indications, operative management, complications, and outcomes. Spine 1999;24(24):2617-2629
- 3 Byrd JA III, Scoles PV, Winter RB, Bradford DS, Lonstein JE, Moe JH. Adult idiopathic scoliosis treated by anterior and posterior spinal fusion. J Bone Joint Surg Am 1987;69(06):843-850
- 4 Dick J, Boachie-Adjei O, Wilson M. One-stage versus two-stage anterior and posterior spinal reconstruction in adults. Comparison of outcomes including nutritional status, complications rates, hospital costs, and other factors. Spine 1992;17(8, Suppl)S310-S316
- 5 Horton WC, Bridwell KH, Glassman SD, et al. The morbidity of anterior exposure for spinal deformity in adults: an analysis of patient-based out- comes and complications in 112 consecutive cases. Paper Presented at: Scoliosis Research Society 40th Annual Meeting; October, 2005; Miami, FL. Paper 32.
- 6 Lenke LG, Kuklo TR, Ondra S, Polly DW Jr. Rationale behind the current state-of-the-art treatment of scoliosis (in the pedicle screw era). Spine 2008;33(10):1051-1054
- 7 Chen L, Sun Z, He J, et al. Effectiveness and safety of surgical interventions for treating adolescent idiopathic scoliosis: a Bayesian meta-analysis. BMC Musculoskelet Disord 2020;21(01):427
- 8 Lin Y, Chen W, Chen A, Li F, Xiong W. Anterior versus posterior selective fusion in treating adolescent idiopathic scoliosis: a systematic review and meta-analysis of radiologic parameters. World Neurosurg 2018;111:e830-e844
- 9 Shao ZX, Fang X, Lv QB, et al. Comparison of combined anteriorposterior approach versus posterior-only approach in neuromuscular scoliosis: a systematic review and meta-analysis. Eur Spine J 2018;27(09):2213-2222
- 10 Jia F, Wang G, Sun J, Liu X. Combined Anterior-Posterior Versus Posterior-only Spinal Fusion in Treating Dystrophic Neurofibromatosis Scoliosis With Modern Instrumentation: A Systematic Review and Meta-analysis. Clin Spine Surg 2021;34(04):132-142
- Newton PO. Adolescent Idiopathic Scholiosis Monograph Series. Rosemont: American Academy of Orthopaedic Surgeons; 2004
- 12 Bullmann V, Halm HF, Schulte T, Lerner T, Weber TP, Liljenqvist UR. Combined anterior and posterior instrumentation in severe and rigid idiopathic scoliosis. Eur Spine J 2006;15(04):440-448
- Yamin S, Li L, Xing W, Tianjun G, Yupeng Z. Staged surgical treatment for severe and rigid scoliosis. J Orthop Surg Res 2008;3:26
- 14 Sucato DJ, Erken YH, Davis S, Gist T, McClung A, Rathjen KE. Prone thoracoscopic release does not adversely affect pulmonary function when added to a posterior spinal fusion for severe spine deformity. Spine 2009;34(08):771-778
- 15 Good CR, Lenke LG, Bridwell KH, et al. Can posterior-only surgery provide similar radiographic and clinical results as combined anterior (thoracotomy/thoracoabdominal)/posterior approaches for adult scoliosis? Spine 2010;35(02):210-218
- 16 Zhang Q, Li M, Gu SX, Zhu XD, Wu DJ. Posterior pedicle screw technique alone versus anterior-posterior spinal fusion for severe adolescent idiopathic thoracic scoliosis. J Clin Rehabil Tissue Eng Res 2009;13(26):5056-5061
- 17 Pourfeizi HH, Sales JG, Tabrizi A, Borran G, Alavi S. Comparison of the combined anterior-posterior approach versus posterior-only approach in scoliosis treatment. Asian Spine J 2014;8(01):8-12
- Zhang HQ, Gao QL, Ge L, et al. Strong halo-femoral traction with wide posterior spinal release and three dimensional spinal cor $rection for the \, treatment \, of \, severe \, adolescent \, idiopathic \, scolios is.$ Chin Med J (Engl) 2012;125(07):1297-1302

- 19 Qiu Y, Wang WJ, Zhu F, Zhu ZZ, Wang B, Yu Y. [Anterior endoscopic release/posterior spinal instrumentation for severe and rigid thoracic adolescent idiopathic scoliosis]. Zhonghua Wai Ke Za Zhi 2011;49(12):1071–1075
- 20 Zhang HQ, Wang YX, Guo CF, et al. Posterior-only surgery with strong halo-femoral traction for the treatment of adolescent
- idiopathic scoliotic curves more than 100° . Int Orthop 2011;35 (07):1037–1042
- 21 Chen Z, Rong L. Comparison of combined anterior-posterior approach versus posterior-only approach in treating adolescent idiopathic scoliosis: a meta-analysis. Eur Spine J 2016;25(02): 363–371