

# Posterior fossa choroidplexus papilloma in the pediatric population: case series and literature review

# Papiloma de plexo coroide na fossa posterior na população pediátrica: série de casos e revisão da literatura

Rodrigo Inácio Pongeluppi<sup>1</sup> Matheus Fernando Manzolli Ballestero<sup>1,2</sup> Marcelo Volpon Santos<sup>1</sup> Ricardo Santos de Oliveira<sup>1</sup>

Arq. Neuropsiquiatr. 2023;81(9):825–834.

Address for correspondence Rodrigo Inácio Pongeluppi (email: rodrigopongeluppi@qmai.com)

# **Abstract**

Choroid plexus papillomas (CPPs) are rare benign neoplasms which are particularly uncommon in the posterior fossa in children. We herein present a case series of five patients treated at a tertiary care hospital. A comprehensive literature review was also carried out. The patients treated at the tertiary care hospital were aged between 4 and 16 years. Gross total resection (GTR) was initially achieved in two patients. All patients showed clinical improvement. Moreover, 27 articles published between 1975 and 2021 were selected for the literature review, totaling 46 patients; with the 5 patients previously described, the total sample was composed of 51 cases, With a mean age was 8.2 years. The lesions were located either in the fourth ventricle (65.3%) or the cerebellopontine angle (34.7%). Hydrocephalus was present preoperatively in 66.7% of the patients, and a permanent shunt was required in 31.6% of the cases. The GTR procedure was feasible in 64.5%, and 93.8% showed clinical improvement. For CPPs, GTR is the gold standard treatment and should be attempted whenever feasible, especially because the role of the adjuvant treatment remains controversial. Neuromonitoring is a valuable tool to achieve maximal safe resection. Hydrocephalus is common and must be recognized and promptly treated. Most patients will need a permanent shunt. Though there is still controversy on its efficacy, endoscopic third ventriculostomy is a safe procedure, and was the authors' first choice to treat hydrocephalus.

# Keywords

- Papilloma, Choroid Plexus
- Pediatrics
- ► Posterior Cranial Fossa

<sup>&</sup>lt;sup>1</sup> Universidade de São Paulo, Faculdade de Medicina de Ribeirão Preto, Hospital das Clínicas, Divisão de Neurocirurgia, Ribeirão Preto SP, Brazil.

<sup>&</sup>lt;sup>2</sup> Universidade Federal de São Carlos, Departamento de Medicina, São Carlos SP, Brazil.

#### Resumo

Os papilomas do plexo coroide (PPCs) são neoplasias benignas raras e, na população pediátrica, são particularmente incomuns na fossa posterior. Apresentamos uma série de casos de cinco pacientes atendidos em um hospital terciário. Além disso, foi realizada uma ampla revisão da literatura. Os pacientes atendidos no hospital terciário tinham entre 4 e 16 anos. Ressecção macroscópica total (RMT) foi inicialmente realizada em dois pacientes. Todos os pacientes apresentaram melhora clínica. Além disso, 27 artigos publicados entre 1975 e 2021 foram selecionados para a revisão da literatura, totalizando 46 pacientes. Somados à série de casos atuais, encontramos 51 pacientes, com média de idade de 8,2 anos. As lesões localizavam-se no quarto ventrículo (65,3%) ou no ânqulo pontocerebelar (34,7%). Hidrocefalia estava presente no pré-operatório em 66,7% dos pacientes, e derivação ventricular permanente foi necessária em 31,6% dos casos. A RMT foi possível em 64,5%, e 93,8% tiveram melhora clínica. Para os CPPs, a RMT é o tratamento padrão-ouro e deve ser tentado sempre que possível, especialmente porque ainda existem controvérsias quanto ao papel do tratamento adjuvante. A neuromonitorização é uma ferramenta importante para se atingir a máxima ressecção segura. A hidrocefalia é comumente vista nesses pacientes e deve ser identificada e tratada. A maioria dos pacientes irá precisar de uma derivação permanente. Apesar de persistirem controvérsias sobre sua eficácia, a terceiroventriculostomia endoscópica foi a primeira escolha para tratar a hidrocefalia na experiência dos autores e é uma opção segura.

# **Palavras-chave**

- Papiloma do Plexo Coroide
- ► Pediatria
- Fossa CranianaPosterior

#### INTRODUCTION

Choroid plexus papillomas (CPPs) are rare neuroectodermal tumors that correspond to 0.4% to 0.6% of all neoplasms of the central nervous system. Its cause is still unknown; the role of some viruses in its pathogenesis has been hypothesized.<sup>1</sup>

They are usually described as cauliflower-like neoplasms that are reddish and slow-growing.<sup>2</sup> The World Health Organization (WHO) classifies these tumors as CPP (grade 1) or atypical CPP (grade 2).<sup>3</sup> These tumors typically manifest with hydrocephalus, along with symptoms of raised intracranial pressure.<sup>4</sup> Surgical resection is the mainstay of treatment and adjuvant therapy is still controversial.<sup>5</sup>

Most lesions are supratentorial and occur in the lateral ventricles, <sup>6,7</sup> usually in children within the first five years of life. Posterior fossa lesions predominantly affect adults. <sup>6</sup>

Hitherto, few cases of posterior fossa CCP have been described in the literature, and even fewer in the pediatric population. The most frequent clinical manifestations, optimal treatment, and clinical results are still poorly established for this population.

Thus, the aim of the present study is to describe the authors' experience with 5 cases of posterior fossa CPP in patients under 18 years of age. A comprehensive review of the current medical literature in English has also been carried out.

### **METHODS**

The present is a retrospective study of patients treated at a tertiary care hospital between 2007 and 2020. Data was

extracted from the patients' electronic medical records and their confidentiality was preserved.

# Literature review

A literature review was undertaken to further characterize this rare pathology in the pediatric population. Thence, a MEDLINE/PubMed search was carried out in March 2021 using the following medical subject headings (MeSH) terms: choroid plexus papilloma and cerebellum or posterior fossa or brainstem or cerebellopontine angle.

We only included articles that described cases of grade-1 or grade-2 CPP in patients under 18 years of age at the time of diagnosis. Case series involving both adult and pediatric subjects, in which it was not possible to discriminate the age of the patients individually or to obtain the number of patients in the age group of interest, were excluded. The reference lists of the papers included were also searched to identify additional data sources.

# RESULTS

# Authors' experience

A total of 5 CPP patients were treated between 2007 and 2020 at our neurosurgical service, 2 male and 3 female subjects aged between 4 and 16 (mean: 8.2) years at the time of diagnosis. Four lesions were located in the fourth ventricle (FV) and one, in the left cerebellopontine angle (CPA).

The most common clinical symptoms were gait ataxia, headache, and seizures. Although epilepsy is not a common manifestation of posterior fossa lesions, 1 patient (#49) had a frontotemporal arachnoid cyst. This was most likely the

cause of the epilepsy, which was posteriorly well controlled with medication alone. The other patient (#50) did not present any supratentorial lesions or other epileptic foci and improved after tumor resection. Moreover, he underwent video-electroencephalography (VEEG) monitoring, which did not demonstrate any focal epileptic activity.

At the initial presentation, the magnetic resonance imaging (MRI) scans of all patients showed lobulated lesions either in the FV (#47, #48, #49 and #50) or the CPA (#51), without any obvious infiltration of the adjacent cerebellum or brainstem. Marked contrast enhancement and variable "flow void" were found in all patients. Only 1 patient had gross calcifications (#48).

In total, 2 patients (#47 and #50) had preoperative hydrocephalus, which was treated with endoscopic third ventriculostomy (ETV). One of them (#50) showed clinical evidence of ETV failure secondary to postoperative ventriculitis and required ventriculoperitoneal shunting (VPS). The other patient (#47) had hydrocephalus in the postoperative period, requiring temporary external ventricular drainage, which, after 1 week, was successfully weaned off.

Suboccipital craniotomy and the telovelar approach were chosen for all FV lesions, except for patient #50, in whom the lesion was extruding through the cerebellar parenchyma. The cerebellopontine lesion of patient #51 was operated through a retromastoid craniotomy.

Gross total resection (GTR) was initially feasible in 2 patients (#49 and #51). In both cases, no infiltration to adjacent tissues was found. In patient #51, the tumor was closely attached to the brainstem; however, it did not preclude GTR. In another patient (#48), second-look surgery for a residual lesion was required and GTR was performed; the lesion was also described as encapsulated. Patients #47 and #50 presented with infiltrative/adhesive lesions and subtotal resection (STR) was performed. Interestingly, infiltrative and encapsulated lesions were found macroscopically regardless of the WHO grade. Neuromonitoring aided resection and intraoperative decisions in all cases.

Significant blood loss, requiring transfusion, was not observed. The surgical complications included transient neurological deficits, ventriculitis and cerebrospinal fluid (CSF) leaks. However, all of these complications were transient and managed accordingly, thus not affecting the overall clinical outcome.

In 2 cases (patients #47 and #48), histopathology confirmed atypical CPP (WHO grade 2), and 1 (patient #47) underwent postoperative radiotherapy (RT). In our institution, RT is usually prescribed for patients with WHO grade 2 and residual lesions.

The mean follow-up was of 86.8 (range: 12 to 151) months, and all patients showed clinical improvement. To date, no patients submitted to GTR without clear residual lesions on MRI presented tumor recurrence. These results are summarized, along with other literature data, in ►Table 1.

# Illustrative case

A 16-year-old boy (patient #47) presented with a history of gait ataxia, dysmetria and dysdiadochokinesia in the previous month. Preoperative scans showed a heterogeneous FV lesion, contrast-enhancing, extending into the foramen of Luschka, and with supratentorial hydrocephalus ( > Figure 1).

The patient underwent ETV and surgical resection of the lesion was performed five days later, via a suboccipital craniotomy and telovelar approach. Part of the tumor was infiltrating the brainstem and therefore was not removed, resulting in STR. This patient had no history of Li-Fraumeni syndrome, and since the residual lesion was small, conservative management was the initial choice of the multidisciplinary team.

However, this residual lesion grew progressively in the subsequent four years of follow-up, and reoperation was indicated. A retromastoid approach was then performed, and significant reduction of the residual tumor was achieved (►Figure 2).

Histopathology confirmed an atypical CPP (WHO grade 2). As previously mentioned, RT is indicated for residual lesions in this scenario. Thus, intensity modulated radiotherapy (iMRT) was performed postoperatively at a dose of 50.4 Gy. After 151 months of follow-up, the patient reported hearing loss on the left side, without any other neurological deficits, and a good cognitive outcome. The residual lesion has since remained stable (►Figure 2).

#### Literature review

The literature review on MEDLINE/PubMed initially yielded 138 titles, 91 of which were actually on CPPs in children. This number was reduced to 20 after all abstracts were reviewed, but it increased again due to the addition of references not previously found. One of the published papers<sup>8</sup> was excluded because it was about one of the patients treated at our hospital and included in the present study. We ultimately selected 27 articles published between 1975 and 2021, comprising 46 single patients; including the ones herein reported, the total of patients was of 51.

The mean age of the patients was of 8.18 years, ranging from 4 days to 17 years; 32/49 (65.3%) lesions were located in the FV, and 17/49 (34.7%), in the CPA. The most frequent clinical manifestations were signs of cerebellar dysfunction (17/32), headache (13/32), cranial nerve palsy (7/32), and nausea or vomiting (7/32). Spinal drop metastases were documented in 2 patients (3.9%).

Hydrocephalus was present preoperatively in 22/33 (66.7%) patients, postoperatively in 3/33 (9.1%), and absent in 8/33 (24.2%) patients. Hydrocephalus requiring surgical treatment was observed in 18 cases. External ventricular drains (EVDs) were used in 10/19 (52.6%) patients, and permanent VPS was necessary in 6/19 (31.6%) patients. The ETV procedure was performed in 3/19 (15.8%) patients, 2 of them in the present series.

Among the patients whose surgical treatment was described, GTR was possible in 20/31 (64.5%), and RT was performed in 2 cases. In 27/51 cases, the clinical outcomes were reported; most of them (30/32) improved clinically, with only 1 death (1.9%). Moreover, in the medical literature, complications were only reported in 3 cases (5.8%): permanent cranial nerve palsy, ventriculitis, and transient hoarseness.

Table 1 Detailed information on the cases reported in the literature and on the present case series

Author, year	Case	Age	Sex	Location	Symptoms	н/с	H/C treatment	Tumor treatment	Outcome	Notes
Raimodi and Gutierrez, 1975 <sup>9</sup>	1	N/A	N/A	FV	N/A	N/A	N/A	N/A	N/A	3 histologically-
	7	N/A	N/A	FV	N/A	N/A	N/A	N/A	N/A	proven cases were described.
	3	N/A	N/A	FV	N/A	N/A	N/A	N/A	N/A	but no further details were provided
Hammock et al., 1976 <sup>10</sup>	4	8 yo	ш	CPA	CNP, C/S	Postop	VPS	STR	Improv	
Laurence, 1979 <sup>11</sup>	5	18 то	Ь	FV	N/A	Preop	N/A	N/A	N/A	
	9	7 yo	Ь	CPA	N/A	Preop	N/A	N/A	N/A	
	2	15 yo	ഥ	FV	N/A	Preop	N/A	N/A	N/A	
Guidetti and Spallone, 1981 <sup>12</sup>	∞	13 yo	Σ	F	N/A	N/A	N/A	N/A	Improv	
	6	3 yo	ഥ	FV	N/A	N/A	N/A	N/A	Improv	
	10	7 yo	Ь	FV	N/A	N/A	N/A	N/A	Improv	
Masuzawa et al., 1981 <sup>13</sup>	11	7 yo	N/A	FV	H/A, N/V, CNP	N/A	N/A	STR + RT	N/A	Spinal drop metastasis
Zhang, 1982 <sup>14</sup>	12	6 yo	N/A	N/A	N/A	N/A	N/A	N/A	N/A	No details
Piguet and de Tribolet, 1984 <sup>15</sup>	13	5 yo	Σ	CPA	H/A, N/V, CNP	N/A	N/A	GTR	Improv	SAH upon presentation
Maria et al., 1986 <sup>16</sup>	14	4 yo	Σ	FV	N/A	N/A	N/A	N/A	N/A	Full text unavailable
Lippa et al., 1989 <sup>17</sup>	15	1 day	L	2	Tense fontanelle	Preop	VPS	STR	Death	Congenital lesion
Shin et al., 2001 <sup>18</sup>	16	14 yo	ட	CPA	N/A	Preop	N/A	N/A	N/A	
Rostasy et al., 2003 <sup>19</sup>	17	18 то	ഥ	FV	N/V	Absent	Absent	STR	Improv	
Doglietto et al., 2005 <sup>20</sup>	18	16 yo	M	CPA	H/A, CNP	Absent	Absent	N/S	Improv	Bilateral lesion
Stafrace and Molloy, 2008 <sup>21</sup>	19	4 days	N/A	CPA	Increasing head circumference	Рор	N/A	N/A	N/A	
Larysz et al., 2010 <sup>22</sup>	70	N/A	N/A	N/A	N/A	N/A	N/A	N/A	N/A	No details
Ogiwara et al., 2012 <sup>24</sup>	21	6 yo	M	FV	H/A	Preop	EVD	STR	N/A	
	77	4 yo	Ь	FV	C/S, CNP	Preop	EVD	STR	N/A	
Crawford et al., 2013 <sup>23</sup>	23	23 mo	Σ	FV	N/V and sleepiness	Postop	VPS	GTR	N/A	
Xiao et al., 2013 <sup>25</sup>	24	10 yo	Σ	CPA	H/A, N/V	Absent	Absent	PR	Improv	

Table 1 (Continued)

Author, year	Case	Age	Sex	Location	Symptoms	н/с	H/C treatment	Tumor treatment	Outcome	Notes
Koh et al., 2014 <sup>26</sup>	25	N/A	N/A	FV	N/A	N/A	N/A	N/A	N/A	4 histologically-
	56	N/A	N/A	FV	N/A	N/A	N/A	N/A	N/A	proven cases
	27	N/A	N/A	CPA	N/A	N/A	N/A	N/A	N/A	but no further
	28	N/A	N/A	CPA	N/A	N/A	N/A	N/A	N/A	details were provided
Prasad et al., 2014 <sup>27</sup>	29	8 yo	Σ	CPA	C/S, CNP	Preop	N/A	GTR	V/A	Also described by Prasad and Mahapatra (2015) <sup>28</sup>
Prasad and Mahapatra, 2015 <sup>28</sup>	30	5 yo	Σ	FV	H/A, C/S	Absent	Absent	STR	Improv	
Cai et al., 2015 <sup>29</sup>	31	7 yo	ъ	FV	H/A, N/V	N/A	N/A	GTR	Improv	
Luo et al., 2016 <sup>30</sup>	32	7 yo	Σ	CPA	Mental retardation, C/S	Preop	N/A	GTR	N/A	
	33	14 yo	ъ	CPA	C/S, N/V	Preop	VPS	GTR	N/A	
Morshed et al., 2017 <sup>31</sup>	34	14 yo	M	ŀΛ	H/A, C/S, N/V	Preop	EVD	GTR	Improv	Spinal drop metastasis
Muñoz Montoya et al., 2019 <sup>32</sup>	35	13 yo	ъ	FV	H/A	Postop	VPS	N/A	Improv	
Trybula et al., 2020 <sup>33</sup>	36	24 mo	M	FV	Incidental finding	Preop	EVD	GTR	Improv	
	37	17 yo	F	FV	H/A, C/S, dizziness	Preop	EVD	GTR	Improv	
	38	17 yo	F	FV	Incidental finding	Absent	Absent	GTR	Improv	
	39	23 то	F	FV	c/s	Preop	EVD	GTR	Improv	
	40	5 yo	F	FV	C/S	Preop	EVD	GTR	Improv	
	41	17 yo	F	FV	Backache and blurred vision	Preop	EVD	STR	Improv	
	42	5 yo	F	FV	H/A, C/S, N/V	Preop	EVD + ETV	STR	Facial and ocular palsy	
	43	5 yo	M	CPA	Incidental finding	Absent	Absent	GTR	Improv	
Gaddi et al., 2020 <sup>34</sup>	44	11 yo	Σ	CPA	H/A, C/S	Preop	Absent	GTR	Improv	
Adib et al., 2021 <sup>2</sup>	45	17 yo	M	CPA	N/A	N/A	N/A	GTR	N/A	
	46	11 yo	M	KPA	N/A	N/A	W/A	GTR	N/A	
										(Continued)

Table 1 (Continued)

Author, year	Case	Age	Sex	Location	Symptoms	н/с	H/C treatment	Tumor treatment	Outcome	Notes
Present case series	47	16 yo	≥	FV	Gait ataxia and C/S	Preop	ETV	STR+RT	Improv	Reoperation 4 years after the first surgery (residual lesion)
	48	7 yo	L	A	Headache	Postop	EVD	GTR in a second look surgery (STR in the first procedure)	CSF fistula; overall improv	Reoperation 2 years after the first surgery (residual lesion)
	49	7 yo	×	FV	Seizures	None	Absent	GTR	Improv	Frontotemporal arachnoid cyst (probable cause of epilepsy)
	20	4 yo	F	FV	Seizures and gait ataxia	Preop	ETV + VPS	STR	Ventriculitis; overall improv	
	51	7 yo	ш	CPA	Tremor in hands	None	Absent	GTR	Transient hoarseness	

Abbreviations: C/S, cerebellar signs; CNP, cranial nerve palsy; CPA, cerebellopontine angle; ETV, endoscopic third ventriculostomy; EVD, external ventricular drain; F, female; FV, fourth ventricle; GTR, gross total resection; H/A, headache; H/C, hydrocephalus; Improv, clinical improvement; M, male; mo, months old; N/A, not available; N/S, surgical treatment not specified; N/V, nausea and vomiting; Postop, preoperative; RT, radiotherapy; SAH, subarachnoid hemorrhage; STR, subtotal resection; VPS, ventriculoperitoneal shunt; yo, years old.

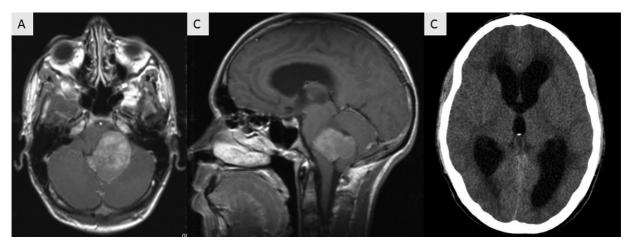

Figure 1 Preoperative magnetic resonance imaging (MRI) scans; axial (A) and sagittal images; (B) T1-weighted image (T1 WI) after contrast. Computed tomography (CT) scan showing supratentorial hydrocephalus (C).

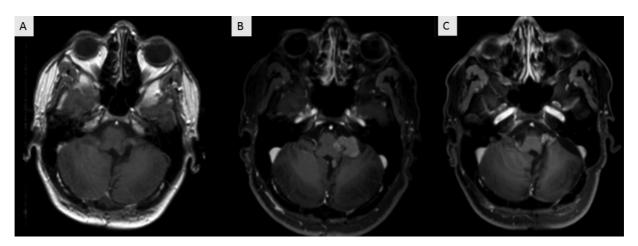

Figure 2 Postoperative T1 WI axial MRI scan one month (A) and four years (B) after the initial surgery. Tumor progression in the left cerebellopontine angle (CPA) is shown. Follow-up MRI showing a residual lesion in the left CPA (C).

The results of the literature review are detailed in **Table 1**, along with those of the present case series. <sup>2,9–34</sup>

# **DISCUSSION**

Choroid plexus papillomas are extraordinarily uncommon in the posterior fossa.<sup>28</sup> Similar to previous reports,<sup>4</sup> headache, cerebellar signs, and cranial nerve palsy were the most common clinical manifestations in the pediatric population, as found in 53.1%, 40.6%, and 21.8% of our total sample respectively.

Notably, in the case series, 2 patients (40%) presented preoperatively with seizures, only 1 patient (20%), with headache, and no patients, with cranial nerve palsy. It is also noteworthy that in 1 case (20%) epilepsy was attributable to another intracranial lesion, reinforcing the fact that seizure is an uncommon presentation of posterior fossa lesions.

Metastatic tumor implants have already been described for both grade-1 and grade-2 CPPs. Most cases occurred in lesions of the posterior fossa and in adults. In the pediatric

population, only 2 cases (3.9%) have been reported, both due to FV lesions.<sup>2,31</sup>

The general appearance of CPPs on MRI scans is usually that of papillary or lobulated lesions with clear boundaries and moderate or strong gadolinium enhancement. Grade-1 and grade-2 CPPs cannot be distinguished based on the signal characteristics and enhancement patterns.<sup>35</sup> Peritumoral signal voids and calcifications have also been described.<sup>18</sup> All these typical radiological findings were observed in the present case series, albeit gross calcifications were found in only 1 (20%) patient.

Hydrocephalus is one of the hallmarks of choroid plexus tumors. Most patients present hydrocephalus at the time of diagnosis,<sup>24</sup> and that was also observed in the case series described in the present study. Some authors<sup>5</sup> have described an increase of 100% to 150% in the daily production of CSF; however, other mechanisms, such as obstruction of CSF pathways and arachnoid granulations, may justify shunt dependence in certain cases, even after GTR.

For obstructive hydrocephalus, ETV is known to yield superior results as compared to VPS, with equivalent successful outcomes and lower morbidity and mortality rates. <sup>36,37</sup> In pediatric posterior fossa lesions, higher failure rates are found in the first six months after ETV, but the complications of VPS outweigh those of ETV in the long term. <sup>38,39</sup> Currently, there are no specific recommendations for CPP patients, as it is a rare disease. Nonetheless, in the authors' opinion, as in the case of other posterior fossa tumors, ETV should be attempted, whenever feasible, to reduce VPS-related complications. In the literature, however, ETV has rarely been performed. We hypothesized that this may be also due to the low availability of ventricular endoscopy, especially for cases treated many years ago.

The need for permanent shunting after surgery ranges from 27.5 to 90%.<sup>24</sup> Moreover, children with FV lesions are more likely to require permanent VPS.<sup>40</sup> Overall, in the pediatric population, we found a lower rate than previously described, of 47.4%. However, it is worth mentioning that in 15 studies, which comprised 62.7% of patients, there was no information available regarding hydrocephalus treatment.

The gold standard treatment is GTR, which should be attempted whenever feasible. In a study published in 2002, <sup>41</sup> the overall 10-year survival rate was of 85% for GTR patients and of 56% for patients with partial resections. However, GTR was only feasible in 64.8% of all described cases. In the present case series, only 1 (20%) patient remained with a residual lesion; therefore, we endorse attempting maximal safe resection. Cranial nerve and brainstem adhesion may influence the decision to remove all of the visible tumor, as its manipulation may result in permanent deficits. In the authors' experience, neuromonitoring is very helpful for intraoperative decision making and to reduce complications.

The most widely used surgical routes in FV lesions are the transvermian and telovelar approaches;<sup>40</sup> the complication rates are similar for both,<sup>42</sup> but the latter is the choice of the authors of the present study. Exposure of the FV in the telovelar approach is satisfactory in most patients, and its floor can often be visualized early and protected. Deep rostral tumor attachment is the main limitation to this approach.<sup>43</sup>

Benign CPP recurrence is even rarer, but this risk is estimated to be significantly higher in atypical CPP.<sup>44</sup> Yet, in the present series, no recurrence was observed in patients who underwent GTR. Similarly, other authors<sup>24</sup> found no recurrence in pediatric patients after a median follow-up of 78 months.

There is still controversy about the role of the adjuvant treatment. Though some authors<sup>2</sup> recommend adjuvant RT in cases of atypia or incomplete resection, others<sup>45,46</sup> advocate RT only for recurrent atypical lesions. Even when this treatment modality is indicated, the timing, dose, and extent of the field remains to be determined.<sup>47</sup> Radiosurgery has also been described as an option for small deep-seated lesions.<sup>48</sup> Chemotherapy has a limited role. Bevacizumab can be an option for disseminated and progressive disease.<sup>49</sup> In total, 1 (20%) patient in the current series and 1 case in the literature, both grade 2, underwent postoperative RT, with clinical improvement. Chemotherapy and radiosurgery have not been employed in pediatric CPP patients.

The clinical outcomes reported in the literature showed improvement in 93.8% of the patients. However, in 14

articles, comprising 47.1% of the patients, there was no description of the postoperative status, and good results may have been overestimated due to publication bias.

The overall complication rates for posterior fossa surgery has been reported<sup>50</sup> to be of 31.1%. This risk can be higher in children, especially in those with oncologic comorbidities, and infection rates of up to 25% have been reported.<sup>51</sup> We only observed 1 case (1.9%) of postoperative infection. Another frequent complication was CSF leak, observed in 7.1% of the patients<sup>52,53</sup> (1 case in the present series). Cerebellar mutism has been reported<sup>52</sup> in almost 30% of posterior fossa craniotomies in children, but it was not observed in the reported CPP cases. Permanent cranial nerve palsy has rarely been reported and was found in only 2 patients (3.9%) in the literature. Only 1 patient (1.9%) died in the sample herein analyzed.

In conclusion, posterior fossa CPPs are very rare in children. The present article aimed at reporting the relative heterogeneity of data availability and the diversity in the management of hydrocephalus, along with indications for adjuvant therapy and overall outcomes.

As expected in rare pathologies, clinical decisions must be individualized and/or extrapolated from the knowledge about similar diseases that are more common. Hydrocephalus must be recognized and promptly treated. The primary choice of most pediatric neurosurgeons is ETV, which should be attempted whenever feasible.

Surgical resection certainly remains the best therapeutic option for these neoplasms, and the goal should always be GTR, but surgical nuances, such as brainstem and fourth ventricle adhesion/infiltration, have to be appreciated. In our experience, neuromonitoring surely helps achieve maximal safe resection.

We can also conclude that the medical literature on this subject is still scarce, making individual experience very important when dealing with such pathologies. We believe that our experience together with the literature review herein presented can contribute to the decision-making process of clinicians who deal with this pathology.

# **Authors' Contributions**

RIP: conceptualization and design of the study, data acquisition, collection and interpretation, literature review, drafting of the article and approval of the final version; MFMB: conceptualization and design of the study, data interpretation, literature review, critical reviews of the article and approval of the final version; MVS, RSO: supervision, conceptualization, and design of the study, data interpretation, literature review, critical review of the article critically and approval of the final version.

#### **Conflict of Interest**

The authors have no conflict of interest to declare.

# References

1 Brassesco MS, Valera ET, Neder L, et al. Polyploidy in atypical grade II choroid plexus papilloma of the posterior fossa. Neuropathology 2009;29(03):293–298. Doi: 10.1111/j.1440-1789.2008. 00949.x

- 2 Adib SD, Hempel JM, Kandilaris K, Grimm F, Evangelista Zamora R, Tatagiba M. Surgical management of choroid plexus papilloma of the cerebellopontine and cerebellomedullary angle: classification and strategy. Neurosurg Rev 2021;44(06):3387-3397
- 3 Louis DN, Perry A, Wesseling P, et al. The 2021 WHO Classification of Tumors of the Central Nervous System: a summary. Neurooncol 2021;23(08):1231-1251. Doi: 10.1093/neuonc/noab106
- 4 Sethi D, Arora R, Garg K, Tanwar P. Choroid plexus papilloma. Asian J Neurosurg 2017;12(01):139-141
- 5 Bettegowda C, Adogwa O, Mehta V, et al. Treatment of choroid plexus tumors: a 20-year single institutional experience. J Neurosurg Pediatr 2012;10(05):398-405
- 6 Shi YZ, Chen MZ, Huang W, et al. Atypical choroid plexus papilloma: clinicopathological and neuroradiological features. Acta Radiol 2017;58(08):983-990. Doi: 10.1177/0284185116676651
- 7 Menon G, Nair SN, Baldawa SS, Rao RB, Krishnakumar KP, Gopalakrishnan CV. Choroid plexus tumors: an institutional series of 25 patients. Neurol India 2010;58(03):429-435
- 8 Brassesco MS, Valera ET, Becker AP, et al. Grade II atypical choroid plexus papilloma with normal karyotype. Childs Nerv Syst 2009; 25(12):1623–1626. Doi: 10.1007/s00381-009-0938-z
- 9 Raimondi AJ, Gutierrez FA. Diagnosis and surgical treatment of choroid plexus papillomas. Childs Brain 1975;1(2-3):81-115. Doi: 10.1159/000119558
- 10 Hammock MK, Milhorat TH, Breckbill DL. Primary choroid plexus papilloma of the cerebellopontine angle presenting as brain stem tumor in child. Childs Brain 1976;2(02):132-142. Doi: 10.1159/000119608
- 11 Laurence KM. The biology of choroid plexus papilloma in infancy and childhood. Acta Neurochir (Wien) 1979;50(1-2):79-90. Doi: 10.1007/BF01813553
- 12 Guidetti B, Spallone A. The surgical treatment of choroid plexus papillomas: the results of 27 years experience. Neurosurg Rev 1981;4(03):129-137. Doi: 10.1007/BF01743638
- 13 Masuzawa T, Shimabukuro H, Yoshimizu N, Sato F. Ultrastructure of disseminated choroid plexus papilloma. Acta Neuropathol 1981;54(04):321-324. Doi: 10.1007/BF00697007
- 14 Zhang W. Choroid plexus papilloma of the cerebellopontine angle, with special reference to vertebral angiographic study. Surg Neurol 1982;18(05):367-371. Doi: 10.1016/0090-3019(82)90154-9
- 15 Piguet V, de Tribolet N. Choroid plexus papilloma of the cerebellopontine angle presenting as a subarachnoid hemorrhage: case report. Neurosurgery 1984;15(01):114–116. 10.1227/00006123-198407000-00023
- 16 Maria BL, Strauss LC, Wharam MD. Two primary brain tumors in one child. Neurology 1986;36(01):71-73. Doi: 10.1212/wnl.36.1.71
- 17 Lippa C, Abroms IF, Davidson R, DeGirolami U. Congenital choroid plexus papilloma of the fourth ventricle. J Child Neurol 1989;4 (02):127-130. Doi: 10.1177/088307388900400211
- 18 Shin JH, Lee HK, Jeong AK, Park SH, Choi CG, Suh DC. Choroid plexus papilloma in the posterior cranial fossa: MR, CT, and angiographic findings. Clin Imaging 2001;25(03):154-162. Doi: 10.1016/s0899-7071(01)00284-4
- 19 Rostasy KM, Sponholz S, Bahn E, Ludwig HC, Hanefeld F. Unusual localization of a choroid plexus papilloma in a 4-year-old female. Pediatr Neurol 2003;28(01):66-68. Doi: 10.1016/s0887-8994 (02)00470-8
- 20 Doglietto F, Lauretti L, Tartaglione T, Gessi M, Fernandez E, Maira G. Diffuse craniospinal choroid plexus papilloma with involvement of both cerebellopontine angles. Neurology 2005;65(06): 842. Doi: 10.1212/01.wnl.0000167136.64675.9e
- 21 Stafrace S, Molloy J. Extraventricular choroid plexus papilloma in a neonate. Pediatr Radiol 2008;38(05):593. Doi: 10.1007/s00247-007-0737-1
- 22 Larysz D, Blamek S, Larysz P, Pietras K, Mandera M. Posterior fossa brain tissue injury: developmental, neuropsychological, and neurological consequences of brain tumors in children. Acta Neurochir

- Suppl (Wien) 2010;106;271–274. Doi: 10.1007/978-3-211-98811-
- 23 Crawford JR, Newbury RO, Levy ML. An unusual posterior fossa tumour in a young child. BMJ Case Rep 2013;2013: bcr2013010158. Doi: 10.1136/bcr-2013-010158
- 24 Ogiwara H, Dipatri AJ Jr, Alden TD, Bowman RM, Tomita T. Choroid plexus tumors in pediatric patients. Br J Neurosurg 2012;26(01): 32-37. Doi: 10.3109/02688697.2011.601820
- 25 Xiao A, Xu J, He X, You C. Extraventricular choroid plexus papilloma in the brainstem. J Neurosurg Pediatr 2013;12(03): 247-250. Doi: 10.3171/2013.6.PEDS137
- 26 Koh EJ, Wang KC, Phi JH, et al. Clinical outcome of pediatric choroid plexus tumors: retrospective analysis from a single institute. Childs Nerv Syst 2014;30(02):217–225. Doi: 10.1007/ s00381-013-2223-4
- 27 Prasad GL, Kumar R, Suri V. Primary cerebellopontine angle choroid plexus papilloma in a child: a rare occurrence. Neurol India 2014;62(04):438-439. Doi: 10.4103/0028-3886.141226
- 28 Prasad GL, Mahapatra AK. Case series of choroid plexus papilloma in children at uncommon locations and review of the literature. Surg Neurol Int 2015;6:151. Doi: 10.4103/2152-7806.166167
- 29 Cai C, Stephens BH, Leonard JR, Dahiya S. Posterior fossa tumor with distinct choroid plexus papilloma and ependymoma components. Clin Neuropathol 2015;34(03):132-135. Doi: 10.5414/ NP300816
- 30 Luo W, Liu H, Li J, Yang J, Xu Y. Choroid Plexus Papillomas of the Cerebellopontine Angle. World Neurosurg 2016;95:117–125. Doi: 10.1016/j.wneu.2016.07.094
- 31 Morshed RA, Lau D, Sun PP, Ostling LR. Spinal drop metastasis from a benign fourth ventricular choroid plexus papilloma in a pediatric patient: case report. J Neurosurg Pediatr 2017;20(05): 471-479. Doi: 10.3171/2017.5.PEDS17130
- 32 Muñoz Montoya JE, Maldonado Moran MA, Santamaria Rodriguez P, Toro Lopez S, Perez Cataño CS, Luque Suarez JC. Choroid Plexus Papilloma of the Fourth Ventricle: A Pediatric Patient. Asian I Neurosurg 2019;14(02):585–588. Doi: 10.4103/ajns.AJNS\_301\_18
- Trybula SJ, Karras C, Bowman RM, Alden TD, DiPatri AJ, Tomita T. Infratentorial choroid plexus tumors in children. Childs Nerv Syst 2020;36(08):1761-1766. Doi: 10.1007/s00381-020-04532-7
- 34 Gaddi MJS, Lappay JI, Chan KIP, Pascual JSG, Salonga AEM. Pediatric choroid plexus papilloma arising from the cerebellopontine angle: systematic review with illustrative case. Childs Nerv Syst 2021;37(03):799-807. Doi: 10.1007/s00381-020-04896-w
- 35 Chen Y, Zhao R, Shi W, Li H. Pediatric atypical choroid plexus papilloma: Clinical features and diagnosis. Clin Neurol Neurosurg 2021;200:106345. Doi: 10.1016/j.clineuro.2020.106345
- 36 Lu L, Chen H, Weng S, Xu Y. Endoscopic Third Ventriculostomy versus Ventriculoperitoneal Shunt in Patients with Obstructive Hydrocephalus: Meta-Analysis of Randomized Controlled Trials. World Neurosurg 2019;129:334-340. Doi: 10.1016/j.wneu. 2019.04.255
- 37 Uche EO, Okorie C, Iloabachie I, Amuta DS, Uche NJ. Endoscopic third ventriculostomy (ETV) and ventriculoperitoneal shunt (VPS) in non-communicating hydrocephalus (NCH): comparison of outcome profiles in Nigerian children. Childs Nerv Syst 2018;34 (09):1683-1689. Doi: 10.1007/s00381-018-3848-0
- 38 Dewan MC, Lim J, Shannon CN, Wellons JC III. The durability of endoscopic third ventriculostomy and ventriculoperitoneal shunts in children with hydrocephalus following posterior fossa tumor resection: a systematic review and time-to-failure analysis. J Neurosurg Pediatr 2017;19(05):578–584. Doi: 10.3171/2017.1.PEDS16536
- 39 Gholampour S, Bahmani M, Shariati A. Comparing the Efficiency of Two Treatment Methods of Hydrocephalus: Shunt Implantation and Endoscopic Third Ventriculostomy. Basic Clin Neurosci 2019; 10(03):185-198. Doi: 10.32598/bcn.9.10.285

- 40 Ferguson SD, Levine NB, Suki D, et al. The surgical treatment of tumors of the fourth ventricle: a single-institution experience. J Neurosurg 2018;128(02):339–351. Doi: 10.3171/2016.11. JNS161167
- 41 Wolff JE, Sajedi M, Brant R, Coppes MJ, Egeler RM. Choroid plexus tumours. Br J Cancer 2002;87(10):1086–1091. Doi: 10.1038/sj. bjc.6600609
- 42 Toescu SM, Samarth G, Layard Horsfall H, et al. Fourth ventricle tumors in children: complications and influence of surgical approach. J Neurosurg Pediatr 2020;27(01):52–61 cited 26Jan2022. Doi: 10.3171/2020.6.PEDS2089
- 43 Tomasello F, Conti A, Cardali S, La Torre D, Angileri FF. Telovelar Approach to Fourth Ventricle Tumors: Highlights and Limitations. World Neurosurg 2015;83(06):1141–1147. Doi: 10.1016/j. wneu.2015.01.039
- 44 Palmer C, Kalsi P, Scoones D, Bradey N, Strachan R. Recurrence of fourth ventricular choroid plexus papilloma with late occurrence of a spinal drop metastasis. Br J Neurosurg 2010;24(04):482–484. Doi: 10.3109/02688697.2010.487135
- 45 Safaee M, Oh MC, Bloch O, et al. Choroid plexus papillomas: advances in molecular biology and understanding of tumorigenesis. Neuro-oncol 2013;15(03):255–267. Doi: 10.1093/neuonc/-nos289
- 46 Browne-Farmer C, Hazrati LN, Mamatjan Y, et al. Paediatric atypical choroid plexus papilloma: is adjuvant therapy necessary? J Neurooncol 2021;155(01):63–70. Doi: 10.1007/s11060-021-03843-2

- 47 Hosmann A, Hinker F, Dorfer C, et al. Management of choroid plexus tumors-an institutional experience. Acta Neurochir (Wien) 2019;161(04):745–754. Doi: 10.1007/s00701-019-03832-5
- 48 Kim IY, Niranjan A, Kondziolka D, Flickinger JC, Lunsford LD. Gamma knife radiosurgery for treatment resistant choroid plexus papillomas. J Neurooncol 2008;90(01):105–110. Doi: 10.1007/s11060-008-9639-9
- 49 Colò F, Larrouquere L, Rivoirard R, et al. Bevacizumab in progressive disseminated atypical choroid plexus papilloma in adults. Neuro-oncol 2020;22(07):1046–1047. Doi: 10.1093/neuonc/noaa073
- 50 Dubey A, Sung WS, Shaya M, et al. Complications of posterior cranial fossa surgery—an institutional experience of 500 patients. Surg Neurol 2009;72(04):369–375. Doi: 10.1016/j.surneu.2009. 04.001
- 51 Sáenz A, Badaloni E, Grijalba M, Villalonga JF, Argañaraz R, Mantese B. Risk factors for surgical site infection in pediatric posterior fossa tumors. Childs Nerv Syst 2021;37(10):3049–3056. Doi: 10.1007/s00381-021-05256-y
- 52 Ghali MGZ. Telovelar surgical approach. Neurosurg Rev 2021;44 (01):61–76. Doi: 10.1007/s10143-019-01190-5
- 53 Santamarta D, Blázquez JA, Maillo A, Muñoz A, Caballero M, Morales F. [Analysis of cerebrospinal fluid related complications (hydrocephalus, fistula, pseudomeningocele and infection) following surgery for posterior fossa tumors]. Neurocirugia (Astur) 2003;14(02):117–126. Doi: 10.1016/s1130-1473(03)70548-x