

## Differential diagnosis of ulcers throughout the colon

## Morakod Deesomsak<sup>[1]</sup>, Wattana Sukeepaisarnjaroen<sup>[2]</sup> and Kittisak Sawanyawisuth<sup>[2],[3]</sup>

[1]. Samitivej Hospital, Bangkok, Thailand. [2]. Department of Medicine, Faculty of Medicine, Khon Kaen University, Khon Kaen, Thailand. [3]. Researches and Diagnostic Center for Emerging Infectious Diseases, Faculty of Medicine, Khon Kaen University, Khon Kaen, Thailand.

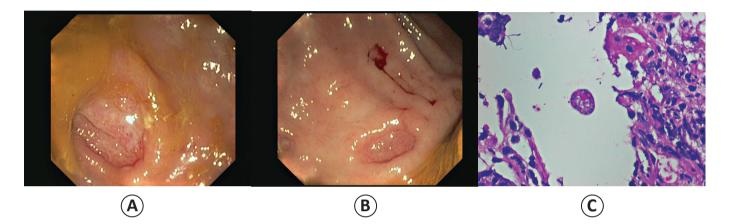

A 61-year-old Bristish woman, had history of visiting Far East for years, presented with abdominal cramping pain and bloody mucous diarrhea for 3 weeks. Examination of her stool showed that it contained white and red blood cells more than 100 cells/mm<sup>3</sup> and that her stool culture was negative for enteropathogenic organisms. A colonoscopy was performed to exclude malignancy, ulcerative colitis, or infectious colitis. The colonoscopy revealed the presence of numerous wellcircumscribed, oval shaped ulcers, size 0.2-1.0cm spanning the area from her cecum (**Figure A**) to her rectum (**Figure B**). Tissue pathology revealed the presence of amebic trophozoites containing digested red blood cells (**Figure C**). The patient was successfully treated with metronidazole. Diffuse colonic ulcers (**Figures A** and **B**) may result from several different causes, such as amebiasis, tuberculous colitis, ulcerative colitis, or malignancy. These conditions can be differentiated by performing colonosopic and pathological studies.

## REFERENCES

- Patel AS, DeRidder PH. Amebic colitis masquerading as acute inflammatory bowel disease: the role of serology in its diagnosis. J Clin Gastroenterol 1989; 11:407-410.
- Aca Ida S, Kobayashi S, Carvalho Júnior LB, Tateno S, Takeuchi T. Prevalence and pathogenicity of *Entamoeba histolytica* in three different regions of Pernambuco, northeast Brazil. Rev Inst Med Trop Sao Paulo 1994; 36:519-524.
- Madanagopalan N, Vedachalam SP, Subramaniam R, Murugesan RG. Rectal and colonic mucosal biopsy findings and faeces, sigmoidoscopy, and histopathological correlation in amoebiasis and other colitis. Gut 1968; 9:106-110.

*Address to:* Dr. Kittisak Sawanyawisuth. Department of Medicine/FM/Khon Kaen University. Khon Kaen, 40002, Thailand. **Phone:** 66 43363664; **Fax:** 66 43348399 **e-mail:** kittisak@kku.ac.th **Received** 22 February 2014

Accepted 14 May 2014