# Revista da Sociedade Brasileira de Medicina Tropical

Journal of the Brazilian Society of Tropical Medicine Vol.:54:(e0500-2020): 2021



https://doi.org/10.1590/0037-8682-0500-2020

## **Images in Infectious Diseases**

### Giant hydatid cysts in pregnancy: A rare presentation

### Bahar Yılmaz Çankaya<sup>[1]</sup> and Mustafa Yeşilyurt<sup>[1]</sup>

[1]. Atatürk University, Department of Radiology, Erzurum, Turkey.

A 23-year-old, 30-week pregnant woman was admitted to our hospital complaining of abdominal pain. Routine laboratory tests were within normal limits. Magnetic resonance imaging (MRI) revealed two unilocular cystic lesions in the VI-VIII and IV segments of the liver of  $13 \times 14 \times 17$  cm and  $13 \times 15 \times 16$  cm sizes, respectively (Figure 1). The cyst located in the right lobe created pressure on the uterus and fetal sac. The MRI did not detect any other findings that could cause abdominal pain. The patient was followed up for five weeks. Cystectomy and cesarean section were performed under general anesthesia at the 35th week of gestation.

The incidence of hydatid disease in pregnancy is 1 in 20,000-300001. Cyst rupture is one of the complications of hydatid cyst during pregnancy2 that can lead to the death of both the mother and fetus due to anaphylaxis. Pregnant women with hydatid cysts should be closely monitored for such complications. Surgery is the preferred method of treatment in cases diagnosed during pregnancy.

The local ethics committee approval was obtained.

#### **AUTHORS' CONTRIBUTIONS**

BYC: Drafting of manuscript, Figure, language editing; MY: Figure, Drafting of manuscript.

#### **FINANCIAL SUPPORT**

The authors received no financial support for the research and/ or authorship of this article.

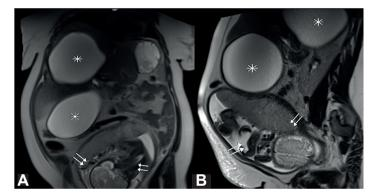

FIGURE 1: MRI of the abdomen T2-weighted (A) coronal and (B) sagittal images show hyperintense giant cysts (asterisk) in the liver that compress the uterus and fetus (arrows).

#### **CONFLICT OF INTEREST**

The authors declare that they have no conflict of interest to the publication of this article.

#### **REFERENCES**

- 1. Junghanss T, da Silva AM, Horton J, Chiodini PL, Brunetti E. Clinical management of cystic echinococcosis: state of the art, problems, and perspectives. Am J Trop Med Hyg. 2008;79(3):301-11.
- Dede S, Dede H, Caliskan E, Demir B. Recurrent pelvic hydatid cyst obstructing labor, with a concomitant hepatic primary. A case report. J Reprod Med. 2002;47(2):164-6.

Corresponding author: Bahar Yılmaz Çankaya. e-mail: dr.bycankaya@gmail.com https://orcid.org/0000-0001-5395-3276

Received 3 August 2020

Accepted 25 September 2020

