Revista da Sociedade Brasileira de Medicina Tropical Journal of the Brazilian Society of Tropical Medicine

Vol.:54 | (e0452-2021) | 2021



https://doi.org/10.1590/0037-8682-0452-2021

Images in Infectious Diseases

Granulomatous Mastitis

Fatma Kesmez Can^[1], Fadime Güven^[2] and Erdem Karadeniz^[3]

[1]. Ataturk University, Medical Faculty, Department of Infectious Diseases and Clinical Microbiology, Erzurum, Turkey.
[2]. Ataturk University, Medical Faculty, Department of Radiology, Erzurum, Turkey.
[3]. Ataturk University, Medical Faculty, Department of General Surgery, Erzurum, Turkey.

A 22-year-old woman with no history of pregnancy or comorbidities was admitted to the Infectious Diseases Clinic at Atatürk University Medical Faculty Hospital with a 2-month history of swelling, pain, and purulence in the left breast. Her readings were as follows: leukocyte count, 7300; neutrophil value, 63%; platelet count, 232,000; C-reactive protein, 3; sedimentation rate, 5; aspartate aminotransferase, 26; alanine aminotransferase 24, PPD, 25 mm; and Quantiferon was positive. The patient was diagnosed with pulmonary tuberculosis. Ultrasonography revealed a dense lesion in the lower left breast. Lymphadenopathy (18×7 mm) was observed in the left axillary region. Despite 2 weeks of antibiotic therapy, the magnetic resonance imaging (MRI) of the breast revealed a fistulized, thick-walled abscess formation on the skin, accompanied by skin thickening in the lower inner quadrant of the left breast (Figure 1). Biopsy results indicated granulomatous mastitis. Tuberculosis-related mastitis was suspected. Anti-tuberculosis quadruple therapy (isoniazid, rifampicin, ethambutol, and pyrazinamide) was administered for 2 months, while isoniazid and rifampicin were administered for 7 months^{2,3}. Post-treatment MRI showed no abscess or fistula tract formation (Figure 2). The 6-month follow-up revealed no new findings, demonstrating a complete response to tuberculosis mastitis treatment. It is important for tuberculosis to be considered in cases of mastitis, particularly when differentiating from widely seen idiopathic granulomatous mastitis.

ACKNOWLEDGMENTS

We offer our deepest thanks to the Atatürk University Faculty of Medicine that provided technical support for the development and implementation of this study.

Corresponding author: Fatma Kesmez Can. e-mail: dr.fatmakesmezcan@yahoo.com.tr https://orcid.org/0000-0001-8085-7589
Received 6 August 2021
Accepted 8 September 2021

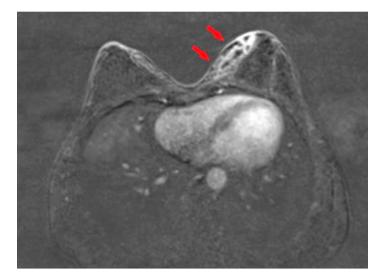

FIGURE 1: Axial T1 weighted MRI image: Pre-treatment image shows fistulized thick-walled abscess formation with thickening of the skin in the lower inner quadrant of the left breast (arrows).

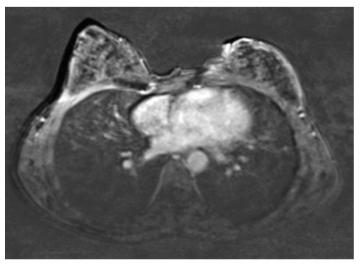

FIGURE 2: Axial T1 weighted MRI image: Post-treatment axial contrast-enhanced image shows no inflammation and/or abscess at the left breast.



AUTHORS' CONTRIBUTION

FKC: Conceptualization, Data curation, Resources, Software, Supervision, Validation, Writing-orginal draft, Writing-review&editing; FG: Conceptualization, Visualization, Writing-reviewing&editing; EK: Conceptualization, Visualization, Writing-reviewing&editing.

CONFLICT OF INTEREST

The authors declare that there is no conflict of interest.

FINANCIAL SUPPORT

No financial support was used in this study.

ORCID

Fatma Kesmez Can: 0000-0001-8085-7589

Fadime Güven: 0000-0002-9598-8458 Erdem Karadeniz: 0000-0001-6319-1754

REFERENCES

- Freeman CM, Xia BT, Wilson GC, Lewis JD, Khan S, Lee SJ, et al. Idiopathic granulomatous mastitis: A diagnostic and therapeutic challenge. Am J Surg. 2017;214(4):701–6. Available from: https://doi. org/10.1016/j.amjsurg.2017.07.002
- Farouk O, Abdelkhalek M, Abdallah A, Shata A, Senbel A, Attia E, et al. Rifampicin for Idiopathic Granulomatous Lobular Mastitis: A Promising Alternative for Treatment. World J Surg. 2017;41:1313–21. Available from: https://doi.org/10.1007/s00268-016-3857-7
- Thimmappa D, Mallikarjuna MN, Vijayakumar A. Breast Tuberculosis. Indian J Surg. 2015;77(Suppl 3):1378-84. Available from: https://doi. org/10.1007/s12262-015-1272-1