

Case Report

Lymphadenitis caused by infection with an isoniazid- and rifampin-resistant strain of *Mycobacterium bovis* BCG in an infant with IFN- γ /IL-12 pathway defect*

Linfadenite por *Mycobacterium bovis* BCG resistente a isoniazida e rifampicina em lactente com defeito no eixo IFN- γ /IL-12

Lilian Martins Oliveira Diniz, Tiago Guimarães,
Maria das Graças Rodrigues de Oliveira, Jorge Andrade Pinto,
Silvana Spindola de Miranda

Abstract

We report a rare case in a female infant (age, 3.5 months) with primary immunodeficiency (IFN- γ /IL-12 pathway defect) who presented with suppurative lymphadenitis after *Mycobacterium bovis* BCG vaccination. The strain of *M. bovis* BCG identified was found to be resistant to isoniazid and rifampin. The patient was treated with a special pharmacological regimen involving isoniazid (in a limited, strategic manner), ethambutol, streptomycin, and IFN- γ , after which there was complete resolution of the lesions.

Keywords: BCG vaccine; Interferon-gamma; Tuberculosis, multidrug-resistant.

Resumo

Relatamos um caso raro em uma lactente com três meses e meio de idade, portadora de imunodeficiência primária (defeito no eixo IFN- γ /IL-12), que apresentou linfadenite supurativa após a vacinação por *Mycobacterium bovis* BCG, cepa essa resistente a isoniazida e rifampicina. Após o tratamento com um esquema medicamentoso especial com isoniazida (de forma estratégica e limitada), etambutol, estreptomicina e IFN- γ , houve a cura completa das lesões.

Descritores: Vacina BCG; Interferon gama; Tuberculose resistente a múltiplos medicamentos.

Introduction

BCG is an attenuated strain of *Mycobacterium bovis* that is present in the tuberculosis vaccine, which was first used in humans in 1922.⁽¹⁾ The vaccine produces an artificial primary infection with non-virulent bacilli in order to increase resistance to a future infection with virulent bacilli.⁽¹⁾

The World Health Organization recommends vaccination with the BCG vaccine for all newborns in areas with a high prevalence of tuberculosis as a means to prevent the disease.⁽²⁾ In Brazil, the use of the BCG vaccine for many years has demonstrated the effectiveness of vaccination, with minimal adverse reactions, and with severe complications occurring only rarely.⁽¹⁾

During the natural course of the vaccination lesion, nonsuppurative axillary, supra-axillary, or infraclavicular lymph node swelling can be seen. However, severer lesions caused by *M. bovis* BCG strains can be found in patients with immunodeficiency, who should be treated with a combination regimen of drugs, such as isoniazid, rifampin, ethambutol, and ciprofloxacin.^(1,3-5)

The treatment of disease caused by BCG can be complicated by resistance to pyrazinamide, which is inherent to all strains of *M. bovis*, as well as by intermediate resistance of some strains to isoniazid and by the emergence of acquired resistance during inappropriate therapy.^(5,6)

*Study carried out at the Federal University of Minas Gerais, Belo Horizonte, Brazil.

Correspondence to: Silvana Spindola de Miranda. Departamento de Clínica Médica, Faculdade de Medicina-UFMG, Avenida Alfredo Balena, 190, 2 andar, Santa Efigênia, CEP 30130-100, Belo Horizonte, MG, Brasil.

Tel. 55 31 3248-9599. E-mail: spindola@medicina.ufmg.br

Financial support: This study received financial support from the *Fundação de Amparo à Pesquisa do Estado de Minas Gerais* (FAPEMIG, Foundation for the Support of Research in the state of Minas Gerais).

Submitted: 25 April 2013. Accepted, after review: 27 May 2013.

The authors report a case of an infant with primary immunodeficiency who had suppurative lymphadenitis after *M. bovis* BCG vaccination. The strain of *M. bovis* BCG identified was found to be resistant to isoniazid and rifampin.

Case report

A female infant (age, 3.5 months) was brought by her mother to the Department of Pediatric Infectious Diseases of the Federal University of Minas Gerais *Hospital das Clínicas* because of “inflammation” at the BCG vaccination site. It was reported that there was a family history of two cousins who had experienced the same adverse event after BCG vaccination and had died with suspected primary immunodeficiency in the first year of life. The physician who treated the infant noted the presence of a granulomatous lesion (not suggestive of secondary infection) at the vaccination site, as well as ipsilateral suppurative lymphadenitis (Figure 1), and the patient was started on isoniazid therapy (10 mg/kg daily for 45 days). The lymphadenitis resolved during treatment. However, after discontinuation of the drug, the lesion reappeared. The patient was prescribed isoniazid for two additional months. The lesion resolved, but, at the end of drug treatment, it returned.

The infant was referred to the Immunodeficiency Outpatient Clinic of the Federal University of Minas Gerais *Hospital das Clínicas* with suspected primary immunodeficiency. Initial immunological assessment showed that serum immunoglobulin levels and lymphocyte subpopulation levels were within the normal range. Because the initial immunological profile



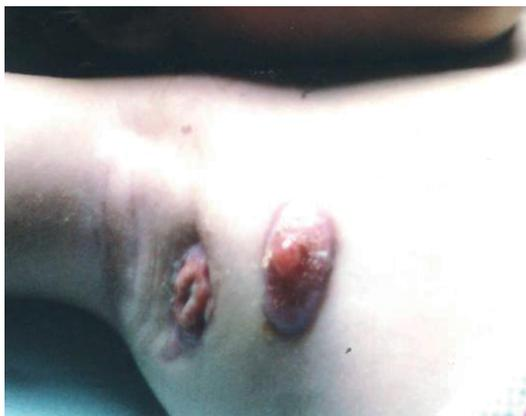

Figure 1 – Suppurative right axillary and infra-axillary lesions after BCG vaccination.

was normal and the clinical course was relatively benign, we hypothesized that the patient had an IFN- γ /IL-12 pathway defect. Serology for HIV was negative.

At that same time, we chose to biopsy the affected lymph node. Smear microscopy and mycobacterial culture of these clinical specimens were requested. Because of the isoniazid-induced reactivation of the lesion and the family history of primary immunodeficiency, the patient was started on a combination regimen of isoniazid (10 mg/kg daily), rifampin (10 mg/kg daily), and ethambutol (25 mg/kg daily). Ethambutol was introduced after a literature review, which showed that this drug is introduced in severer forms of infection with *M. bovis* BCG.^(1,3-5) The infant was also referred to the department of ophthalmology for evaluation because of the risk of ethambutol-induced optic neuritis. In the second month of treatment, there was optic disc blurring bilaterally. At that same time, the results of smear microscopy and culture of the lymph node biopsy specimen were positive for the *M. tuberculosis* complex, and susceptibility testing showed resistance to isoniazid. In view of the partial resolution of lymphadenitis and the possibility of drug-induced optic neuritis, ethambutol was discontinued, and rifampin and isoniazid were continued despite resistance to isoniazid.

In the eighth month of treatment, the infant was hospitalized with secondary infection at the biopsy site. A chest CT performed during hospitalization showed diffuse coalescent axillary lymphadenopathy on the right, with necrotic and fistulized lymph nodes, which indicated lesion activity. A second lymph node biopsy was performed, and the specimen was sent to the Professor Hélio Fraga Referral Center, located in the city of Rio de Janeiro, Brazil, for mycobacterial and molecular analysis of the strain. The laboratory test results showed that it was the *M. bovis* BCG strain. The identification tests used were basic biochemical tests and polymerase chain reaction restriction analysis of the *hsp65* gene. Susceptibility testing was performed in BACTEC Mycobacteria Growth Indicator Tube (MGIT) 960 (Becton Dickinson, Sparks, MD, USA), the result of which showed resistance to isoniazid and also to rifampin. Sequencing of the *rpoB* gene detected the D516V mutation, and sequencing of the *katG* gene detected the S315T mutation.

Given the results, we chose to continue treatment with isoniazid, restart ethambutol, and have the patient have ophthalmic follow-up weekly, as well as to add 30 doses of streptomycin (25 mg/kg daily) on alternate days for six months and discontinue rifampin. The ophthalmic lesion remained stable throughout the treatment period. Given the difficulty of the case, streptomycin was used because it is bactericidal and it is a first-line drug, as well as because there is a lack of knowledge about the true *in vivo* response to isoniazid.

The hypothesis of IFN- γ /IL-12 pathway defect was confirmed by molecular tests that detected a homozygous mutation in IL-12 receptor β_1 , thus excluding probable severe combined immunodeficiency (SCID). Therefore, subcutaneous IFN- γ three times weekly was added to the treatment regimen.

After six months of treatment, the axillary lesion had completely resolved (Figure 2). At this writing, three years after the onset of the condition, the patient remained free of lymphadenitis, and the ocular lesion remained stable, with no impact on vision.

Discussion

Adverse reactions to the BCG vaccine vary according to the type of strain, bacterial load, administration of the vaccine, and host characteristics. Nonsuppurative reactive lymphadenitis can occur in children in the first months after administration of the vaccine and is mostly due to incorrect technique of administration. In Brazil, isoniazid has been used in the treatment of suppurative lymphadenopathy



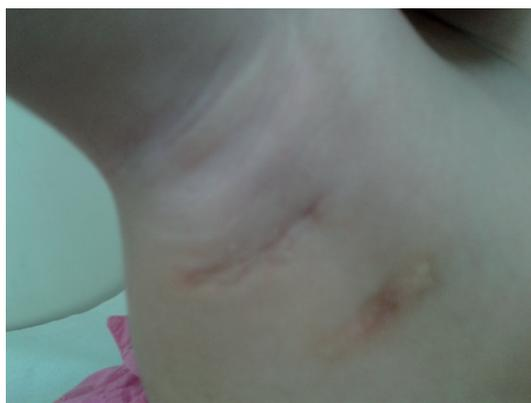

Figure 2 - Healed lesions in the right axillary and infra-axillary regions after treatment.

secondary to the vaccine in immunocompetent patients. This recommendation is based on the fact that the Brazilian strain of BCG is usually sensitive to this drug in *in vitro* tests.⁽⁷⁾ However, in the present case, the BCG strain proved to be resistant to isoniazid and rifampin, showing probable *in vivo* response to the combination of these drugs with other drugs.

Nevertheless, the vaccine can cause complications that are more severe and, in most cases, occur in patients with immunosuppression. The incidence of disseminated *M. bovis* BCG disease in European countries is estimated to be two cases per million children vaccinated, and the disease occurs only occasionally in immunocompetent children.⁽⁸⁾ In their study, Talbot et al. reported a rate of immune defects of 86% in children diagnosed with disseminated disease.⁽⁹⁾ In the literature, there have been reports of complications in HIV-infected patients and in patients with primary immunodeficiency.^(4,7) Hesseling et al. described a series of 25 patients diagnosed with severe *M. bovis* BCG infection associated with primary immunodeficiency.⁽¹⁰⁾ Santos et al. described the cases of three patients with vaccine-induced infection, one of whom had IFN- γ /IL-12 pathway deficiency.⁽³⁾ An IFN- γ /IL-12 pathway defect is an immunodeficiency disorder in which there is increased susceptibility to infections with microorganisms of the genera *Mycobacterium* and *Salmonella*.^(11,12) It is classified as a congenital defect of phagocyte number, function, or both. Host defenses against these bacteria strongly depend on the functional integrity of mononuclear phagocytes and their interaction with T lymphocytes. T lymphocytes and natural killer cells of affected patients express a defective IL-12 receptor on their cell surfaces, leading to low production of IFN- γ , which is the major factor responsible for mycobacterial death.⁽¹³⁾ The diagnosis of IFN- γ /IL-12 pathway defects requires a tiered approach and laboratory support.⁽¹⁴⁾ In patients with severe disseminated mycobacterial infection, other immunodeficiency disorders, such as severe combined immunodeficiency, should be excluded first. In some cases, the treatment of IFN- γ /IL-12 pathway defects requires aggressive use of drugs against the mycobacterium and subcutaneous IFN- γ replacement therapy as a treatment option.⁽¹¹⁾ In the present case report, ancillary tests confirmed this deficiency, which favored the development of lesions due to *M. bovis* BCG.

A system for classification of *M. bovis* BCG disease in immunocompromised patients was developed by Talbot et al. and subsequently revised by Hesselting et al.^(9,10) Infection is classified on the basis of its presentation as local, regional, distant, or disseminated disease. Regional disease is defined as that in which there is a lesion at the vaccination site and ipsilateral regional lymph node involvement, with lymphadenopathy and fistula formation and/or suppuration, as in the case described here.^(9,10)

We report the course of *M. bovis* BCG infection in an infant with primary immunodeficiency who presented with a regional lesion located ipsilateral to the vaccination site. The lesion was unresponsive to the recommended treatment with isoniazid, and the strain identified was found to be resistant to two drugs (rifampin and isoniazid). Although susceptibility testing showed resistance to isoniazid, we chose to continue treatment with this drug, since testing using a critical concentration does not quantify the level of resistance (low, moderate, or high), which is determined using a minimum inhibitory concentration (MIC).⁽¹⁵⁾ The level of *in vitro* resistance to isoniazid was not quantified, since an MIC was not performed, as well as not reflecting the *in vivo* reality, and the mutation found (the *katG* S315T mutation) may be related to moderate resistance to isoniazid. Since ethambutol was withdrawn from the regimen because of suspected optic neuritis, there may have been strain selection, with acquisition of resistance to rifampin. Rifampin was discontinued, given that the mutation found in the *rpoB* region (the D516V mutation) is in most cases related to a high level of resistance.⁽¹⁵⁾ There have been studies of mutations and MIC associated with clinical response for *M. tuberculosis*, but there have been no reports regarding *M. bovis* BCG.

Ethambutol-induced optic neuritis was ruled out, since the alteration in the optic disk remained stable throughout the follow-up period. The favorable outcome was possible, despite resistance to isoniazid, because of the combination of streptomycin and ethambutol, as well as because of the inclusion of the immunomodulator, resulting in resolution of the lesions.

References

1. Ministério da Saúde. Secretaria de Vigilância em Saúde. Departamento de Vigilância Epidemiológica. Manual de vigilância epidemiológica dos eventos adversos pós-vacinação. 2nd Ed., Brasília: Ministério da Saúde; 1998.

2. World Health Organization. BCG vaccine: WHO position paper. Wkly Epidemiol Rec. 2004;79(4):27-38. PMID:14768305
3. Santos A, Dias A, Cordeiro A, Cordinhã C, Lemos S, Rocha G et al. Severe axillary lymphadenitis after BCG vaccination: alert for primary immunodeficiencies. J Microbiol Immunol Infect. 2010;43(6):530-7. [http://dx.doi.org/10.1016/S1684-1182\(10\)60082-5](http://dx.doi.org/10.1016/S1684-1182(10)60082-5)
4. Casanova JL, Blanche S, Emile JF, Jouanguy E, Lamhamedi S, Altare F, et al. Idiopathic disseminated bacillus Calmette-Guérin infection: a French national retrospective study. Pediatrics. 1996;98(4 Pt 1):774-8. PMID:8885960
5. Hesselting AC, Schaaf HS, Victor T, Beyers N, Marais BJ, Cotton MF, et al. Resistant *Mycobacterium bovis* bacillus Calmette-Guérin disease: implications for management of bacillus Calmette-Guérin Disease in human immunodeficiency virus-infected children. Pediatr Infect Dis J. 2004;23(5):476-9. <http://dx.doi.org/10.1097/01.inf.0000126593.21006.ac>
6. Sicevic S. Generalized BCG tuberculosis with fatal course in two sisters. Acta Paediatr Scand. 1972;61(2):178-84. <http://dx.doi.org/10.1111/j.1651-2227.1972.tb15922.x>
7. Fine PE, Carneiro IA, Milstien JB, Clements CJ. Issues relating to the use of BCG immunization programmes. A discussion document. Geneva: World Health Organization; 1999.
8. Sadeghi-Shanbestari M, Ansarin K, Maljaei SH, Rafeey M, Pezeshki Z, Kousha A et al. Immunologic aspects of patients with disseminated bacilli Calmette-Guerin disease in north-west of Iran. Ital J Pediatr. 2009;35:42. <http://dx.doi.org/10.1186/1824-7288-35-42>
9. Talbot EA, Perkins MD, Silva SF, Forthingham R. Disseminated bacille Calmette-Guérin disease after vaccination: case report and review. Clin Infect Dis. 1997;24(6):1139-46. <http://dx.doi.org/10.1086/513642>
10. Hesselting AC, Rabie H, Marais J, Manders M, Lips M, Schaaf HS et al. Bacille Calmette-Guérin vaccine-induced disease in HIV-infected and HIV-uninfected children. Clin Infect Dis. 2006;42(4):548-58. <http://dx.doi.org/10.1086/499953>
11. Costa-Carvalho BT, Lazzetti AV, Ferrarini MA, Campos SO, Lazzetti MA, Carlasse FA. Salmonella septicemia associated with interleukin 12 receptor b1 (IL-12 Rb1) deficiency [Article in Portuguese]. J Pediatr (Rio J). 2003;79(3): 273-6. <http://dx.doi.org/10.2223/JPED.1031>
12. Al-Herz W, Bousfiha A, Casanova JL, Chapel H, Conley ME, Cunningham-Rundles C, et al. Primary immunodeficiency diseases: an update on the classification from the international union of immunological societies expert committee for primary immunodeficiency. Front Immunol. 2011;2:54. PMID:22566844 PMID:PMC3342372
13. de Beaucoudrey L, Samarina A, Bustamante J, Cobat A, Boisson-Dupuis S, Feinberg J, et al. Revisiting human IL-12R β 1 deficiency: a survey of 141 patients from 30 countries. Medicine (Baltimore). 2010;89(6):381-402. <http://dx.doi.org/10.1097/MD.0b013e3181fdd832>
14. Rosenzweig SD, Holland SM. Defects in the interferon-gamma and interleukin-12 pathways. Immunol Rev. 2005; 203:38-47. <http://dx.doi.org/10.1111/j.0105-2896.2005.00227.x>
15. Böttger EC. Drug resistance in Mycobacterium tuberculosis: molecular mechanisms and laboratory susceptibility testing. In: Donald PR, van Helden PD, editors. Antituberculosis chemotherapy. Basel: Karger Medical and Scientific; 2011. p. 128-44. <http://dx.doi.org/10.1159/000324630>

About the authors

Lilian Martins Oliveira Diniz

Adjunct Professor. Federal University of Minas Gerais School of Medicine, Belo Horizonte, Brazil.

Tiago Guimarães

Physician. Federal University of Minas Gerais School of Medicine Hospital das Clínicas, Belo Horizonte, Brazil.

Maria das Graças Rodrigues de Oliveira

Pediatrician. Federal University of Minas Gerais School of Medicine *Hospital das Clínicas*, Belo Horizonte, Brazil.

Jorge Andrade Pinto

Full Professor. Federal University of Minas Gerais School of Medicine, Belo Horizonte, Brazil.

Silvana Spindola de Miranda

Adjunct Professor. Federal University of Minas Gerais School of Medicine, Belo Horizonte, Brazil.