

Calcified metastases of teratoma

Luciana Volpon Soares Souza¹, Arthur Soares Souza Jr^{1,2}, Edson Marchiori³

A 37-year-old male patient was admitted for oncological follow-up. He had undergone right orchiectomy via the scrotal pouch two years prior for the resection of a tumor mass; the histopathological diagnosis was a combination of germ cell tumor, teratoma components, and areas of malignant degeneration. At that time, he had venous vascular invasion with metastases in the abdominal lymph nodes and the lungs (Figures 1A and 1B). The lung metastases were noncalcified. He underwent palliative treatment with chemotherapy, which resulted in stabilization of the tumor. A recent CT showed masses and nodules in both lungs, predominating in the right base, containing foci of calcification (Figures 1C and 1D). Biopsy of a pulmonary nodule was compatible with a postpubertal metastatic teratoma with adenocarcinomatous

transformation. At presentation, the patient was stable and receiving a new chemotherapy regimen.

Malignant transformation of teratomas is rare, occurring in only 3-6% of testicular germ cell tumors. The most common types of malignant transformation include sarcoma, carcinoma, and primitive neuroectodermal tumor. Teratomas with malignant transformation are usually metastatic at presentation, have a high recurrence rate, and are more aggressive than are teratomas without malignant transformation. The most common sites of metastasis are the lymph nodes, liver, and lungs. The treatment of teratomas with malignant transformation remains challenging. The standard treatment is radical orchiectomy, with or without chemotherapy and/or radiotherapy.(1,2)

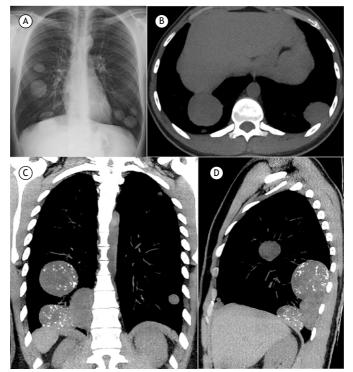

Figure 1. A chest radiograph (in A) and a chest CT scan (in B) obtained in October of 2017 showing multiple noncalcified nodules and masses in both lungs, predominantly in the lower regions. A chest CT performed two years later in the coronal (in C) and sagittal (in D) planes demonstrated growth of the nodules and masses, which contained calcification foci.

REFERENCES

- 1. Ibrahim DY, Sun H. Somatic Malignant Transformation of a Testicular Teratoma: A Case Report and an Unusual Presentation. Case Rep Pathol. 2019;2019:5273607. https://doi.org/10.1155/2019/5273607
- 2. Cabral FC, Krajewski KM, Rosenthal MH, Hirsch MS, Howard SA. Teratoma with malignant transformation: report of three cases and review of the literature. Clin Imaging. 2014;38(5):589-593. https://doi. org/10.1016/j.clinimag.2014.04.011

- 1. Ultra X, São José do Rio Preto (SP) Brasil
- 2. Faculdade de Medicina de Rio Preto, SP, Brazil. São José do Rio Preto (SP) Brasil.
- 3. Universidade Federal do Rio de Janeiro, Rio de Janeiro (RJ) Brasil.