

## Acute exacerbation of post-COVID-19 pulmonary fibrosis: air travel as a potential trigger

Alexandre Franco Amaral<sup>1</sup>, João Marcos Salge<sup>1</sup>, Roberto Kalil Filho<sup>2,3</sup>, Ozeas Galeno da Rocha Neto<sup>3</sup>, Carlos Roberto Ribeiro Carvalho<sup>1</sup>, Bruno Guedes Baldi<sup>1</sup>

## TO THE EDITOR,

Pneumonia secondary to coronavirus disease 19 (COVID-19) has been the leading cause of hospitalization and death in affected patients during the ongoing pandemic, mainly due to acute hypoxemic respiratory failure. However, to date, long-term follow-up data from the increasing number of recovered patients, especially those with severe disease and mechanical ventilation requirements, remain scarce.<sup>(1)</sup> Persistent physiological impairment<sup>(2)</sup> and even late response to corticosteroid treatment for post-COVID-19 interstitial lung disease (ILD) have been described, particularly in the context suggestive of the presence of organizing pneumonia (OP).<sup>(1,3)</sup>

Acute exacerbation (AE) of ILD was initially reported for idiopathic pulmonary fibrosis (IPF) and is currently best defined as an acute worsening or development of dyspnea, associated with new bilateral ground-glass opacities (GGO) and/or consolidations superimposed in a pattern consistent with usual interstitial pneumonia (UIP), not fully explained by cardiac failure or fluid overload, in patients with a previous or concurrent diagnosis of IPF.<sup>(4)</sup> AE has been described in ILDs other than IPF and is often associated with a poor prognosis.<sup>(5)</sup>

Herein, we describe the case of a 68-year-old male admitted to our hospital due to COVID-19 (confirmed by RT-PCR from nasal swab), who presented dyspnea and became hypoxemic twelve days after the onset of symptoms. His comorbidities included mild hypertension, dyslipidemia, and coronary artery disease. He had no history of respiratory disease, and a CT scan of the chest performed a few days after symptom onset revealed only sparse GGO, with no sign of chronic lung disease (Figures 1A and 1D).

The patient required progressively increasing respiratory support, initially through a nasal cannula, then high-flow oxygen cannula (HFNC) and non-invasive ventilation, and, finally, invasive mechanical ventilation (MV). The lungprotective ventilation strategy was assured throughout treatment, a cycle of prone positioning was needed, and estimated respiratory system static compliance was 20 mL/cmH<sub>2</sub>O. After eight days, the patient was completely weaned from MV and successfully extubated but still required oxygen treatment with HFNC for 11 days due to persistent hypoxemia. Motor rehabilitation was initiated for critical illness polyneuropathy and resting hypoxemia, with the need for low-flow nasal cannula support; a persistence of accentuated exercise-induced desaturation was observed. Oxygen requirements slowly and progressively decreased, and around one month after extubation, he remained on room air at rest, with mild desaturation during exercise.

A CT scan of the chest, performed two months after symptom onset, showed persistent GGO with predominantly peripheral distribution in the upper lobes, in addition to reticulation, GGO, traction bronchiectasis, and areas of architectural distortion in the lower lobes, suggesting the presence of post-COVID-19 pulmonary fibrosis (Figures 1B and 1E). Corticosteroid treatment was used throughout hospitalization, with a slow taper regimen, due to persistent physiological impairment and a presumed benefit from extended regimens.<sup>(6)</sup> At discharge, approximately 75 days after hospitalization, the patient seemed better, tolerating exercises in the rehabilitation center with small oxygen requirements and a peripheral oxyhemoglobin saturation of 93% on room air. The patient traveled by plane back to his hometown, with instructions for supplemental oxygen usage during the flight.

The flight lasted two hours and was otherwise uneventful, except for increasing oxygen requirements. Upon arrival, increasing dyspnea and oxygen requirements at rest were noted. Twelve hours after arrival, the patient was readmitted to the hospital due to worsening dyspnea and hypoxemia. Laboratory tests demonstrated only a mild elevation of serum C-Reactive Protein and leukocytes. Pulmonary embolism and cardiac fluid overload were ruled out. A CT scan of the chest showed new diffuse GGO and consolidations (Figures 1C and 1F). A molecular panel of respiratory viruses was negative, except for persistent SARS-CoV-2 RNA detection. Blood and sputum cultures were negative. Empirical broad-spectrum antibiotics and high-dose corticosteroid treatment (approximately 2 mg/ kg) were initiated, and the patient was again placed on HFNC oxygen support. Symptoms and hypoxemia resolved around three weeks later, and the patient was discharged with a recommendation of avoiding immediate air travel.

Post-COVID-19 ILD remains poorly understood, and the time of follow-up to determine the presence of irreversible changes without lung sampling has not yet been established. Nonetheless, many patients will present persistent CT abnormalities at 6-months of follow-up, and gas exchange impairment seems to be the most common

3. Hospital Sírio-Libanês, São Paulo (SP), Brasil,

<sup>1.</sup> Divisão de Pneumologia, Instituto do Coração - InCor - Hospital das Clinicas, Faculdade de Medicina, Universidade de São Paulo, São Paulo (SP), Brasil. 2. Divisão de Cardiologia, Instituto do Coração - InCor - Hospital das Clinicas, Faculdade de Medicina, Universidade de São Paulo, São Paulo (SP), Brasil.



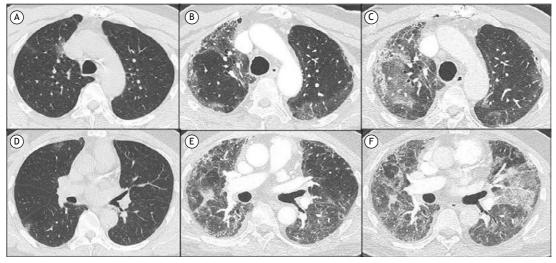

**Figure 1.** Chest CT scans demonstrating mild ground-glass opacities (GGO) and otherwise preserved lung parenchyma a few days after symptom onset (A and D); persistent peripheral GGO in the upper lobes and GGO, reticulation, and traction bronchiectasis in the lower lobes two months after symptom onset (B and E); new GGO and consolidations superimposed to the previous pattern on readmission (C and F).

physiological outcome; both may be related to initial disease severity.<sup>(1)</sup> Age, gender, the need for high-flow oxygen support and mechanical ventilation, and the extent and severity of lung involvement increase our patient's risk of developing pulmonary fibrosis as a long-term sequela of COVID-19.

AE-IPF and ARDS share many common pathophysiological features, including the overexpression of proinflammatory cytokines and histological patterns of diffuse alveolar damage, with clearly overlapping clinicalradiological criteria.<sup>(7)</sup> The AE of ILD was extensively reported and is currently classified as triggered by specific events, including infection, drug toxicity, and aspiration, or idiopathic, when no identifiable cause is present.<sup>(4,5)</sup> However, therapeutic interventions for AE have not been completely defined.

To our knowledge, AE in patients with post-COVID-19 ILD had not been previously reported, according to a review performed on May 13, 2021, searching the MEDLINE and Web of Science databases. Although the possibility of reinfection by COVID-19 cannot be completely ruled out as the etiology, we consider such a hypothesis unlikely based on the very short time from symptom onset to respiratory deterioration.

Migratory pulmonary infiltrates characterizing OP have been described in COVID-19 patients,<sup>(8)</sup> including delayed presentations,<sup>(9)</sup> particularly associated with hematologic malignancies.<sup>(8,9)</sup> However, lung infiltrates were acutely superimposed to persistent changes (seen throughout disease progression), rather than migratory, in our patient.

Additionally, air travel has been anecdotally reported as a potential trigger for AE-IPF, with presumed mechanisms of hypobaric-hypoxia inflammation and the recurrent mechanical stretching of the lungs.<sup>(10)</sup> Our patient received supplemental oxygen during the whole flight, although oxygen requirements increased during travel. Air travel for patients with lung diseases is generally deemed safe, although mild to moderate symptoms, including worsening dyspnea, seem to be very common,<sup>(11)</sup> and these patients are usually not followed up once they reach their destiny.

The number of patients with post-COVID-19 fibrosis will probably increase in the upcoming years, as COVID-19 has affected a large population around the world and is still ongoing. Further studies are warranted to answer two major questions raised by this report: 1- may post-COVID-19 fibrosis be marked by acute respiratory worsening, characterizing AE, similar to other fibrosing ILDs? 2- could air travel be a potential trigger of AE in ILDs?

## **AUTHOR CONTRIBUTIONS**

AFA: study design, data collection, and writing and reviewing the manuscript. JMS: writing and reviewing the manuscript. RKF: writing and reviewing the manuscript. OGRN: data collection and writing and reviewing the manuscript. CRRC: writing and reviewing the manuscript. BGB: study design, data collection, and writing and reviewing the manuscript.

## REFERENCES

 Tanni SE, Fabro AT, Albuquerque A, Ferreira EVM, Verrastro CGY, Sawamura MVY et al. Pulmonary fibrosis secondary to COVID-19 : a narrative review. Expert Rev Respir Med. Jun 2021; 15(6):791-803. https://doi.org/10.1080/17476348.2021.1916472.



- Wu X, Liu X, Zhou Y, Yu H, Li R, Zhan Q et al. 3-month, 6-month, 9-month, and 12-month respiratory outcomes in patients following COVID-19-related hospitalisation: a prospective study. Lancet Respir Med. Jul 2021; 9(7):747-754. https://doi.org/10.1016/s2213-2600(21)00174-0.
- Myall KJ, Mukherjee B, Castanheira AM, Lam JL, Benedetti G, Mak SM et al. Persistent post–COVID-19 interstitial lung disease: An observational study of corticosteroid treatment. Ann Am Thorac Soc. May 2021; 18(5):799–806. https://doi.org/10.1513/annalsats.202008-1002oc.
- Collard HR, Ryerson CJ, Corte TJ, Jenkins G, Kondoh Y, Lederer DJ et al. Acute exacerbation of idiopathic pulmonary fibrosis. An international working group report. Am J Respir Crit Care Med. 1 Aug 2016;194(3):265–275. https://doi.org/10.1164/rccm.201604-0801ci.
- Park I-N, Kim DS, Shim TS, Lim C-M, Lee S Do, Koh Y et al. Acute exacerbation of interstitial pneumonia other than idiopathic pulmonary fibrosis. Chest. Jul 2007; 132(1):214–220. https://doi. org/10.1378/chest.07-0323.
- Chaudhuri D, Sasaki K, Karkar A, Sharif S, Lewis K, Mammen MJ et al. Corticosteroids in COVID-19 and non-COVID-19 ARDS: a

systematic review and meta-analysis. Intensive Care Med. May 2021; 47(5):521–537. https://doi.org/10.1007/s00134-021-06394-2.

- Marchioni A, Tonelli R, Ball L, Fantini R, Castaniere I, Cerri S et al. Acute exacerbation of idiopathic pulmonary fibrosis: Lessons learned from acute respiratory distress syndrome? Crit Care. 23 Mar 2018; 22(1):80. https://doi.org/10.1186/s13054-018-2002-4.
- John TM, Malek AE, Mulanovich VE, Adachi JA, Raad II, Hamilton AR et al. Migratory Pulmonary Infiltrates in a Patient With COVID-19 Infection and the Role of Corticosteroids. Mayo Clin Proc. Sep 2020; 95(9):2038-2040. https://doi.org/10.1016/j.mayocp.2020.06.023.
- Santana ANC, Melo FX, Xavier FD, Amado VM. Migratory pulmonary infiltrates in a patient with COVID-19 and lymphoma. J Bras Pneumol. 8 Feb 2021; 47(1):e20200528. https://doi.org/10.36416/1806-3756/ e20200528.
- Navarro-Esteva J, Juliá-Serdá G. Air Travel and Acceleration of Lung Injury. Open Respir Arch. Sep 2020; 2(3):207–208. https://doi. org/10.1016/j.opresp.2020.06.007.
- Coker RK, Shiner RJ, Partridge MR. Is air travel safe for those with lung disease? Eur Respir J. Dec 2007; 30(6):1057–1063. https://doi. org/10.1183/09031936.00024707.