Joubert syndrome

Large clinical variability and a unique neuroimaging aspect

Emília Katiane Embiruçu Leão¹, Marcília Martyn Lima¹, Otacílio de Oliveira Maia Júnior², Juliana Parizotto³, Fernando Kok¹

ABSTRACT

Joubert syndrome (JS) is an autosomal recessive inherited disorder characterized by hypotonia, cerebellar vermis hypoplasia, ocular abnormalities (e.g., pigmentary retinopathy, oculomotor apraxia and nystagmus), renal cysts and hepatic fibrosis. Respiratory abnormalities, as apnea and hyperpnea, may be present, as well as mental retardation. At least seven JS loci have been determined and five genes identified. Herein, we report five children, belonging to independent families, with JS: they shared the same typical MRI abnormality, known as *molar tooth sign*, but had an otherwise quite variable phenotype, regarding mostly their cognitive performance, visual abilities and extra-neurological compromise. **Key words:** Joubert syndrome, molar tooth sign, cerebellar malformation.

Síndrome de Joubert: grande variabilidade clínica e uma neuroimagem característica

RESUMO

A síndrome de Joubert (SJ) é uma doença hereditária, autossômica recessiva, caracterizada por hipotonia, hipoplasia do *vermis* cerebelar, anormalidades oculares (p.ex., retinite pigmentar, apraxia oculomotora e nistagmo), cistos renais e fibrose hepática. Anormalidades respiratórias tais como apnéia e hiperpnéia podem estar presentes, assim como deficiência mental. Pelo menos sete *loci* e cinco genes diferentes associados à SJ já foram identificados. Este artigo relata cinco crianças com SJ, pertencentes a diferentes famílias. Todos os pacientes compartilham a mesma anormalidade típica da RM, conhecida como *sinal do dente molar*, e apresentam ampla variabilidade clínica em relação ao desempenho cognitivo, comprometimento visual e alterações extra-neurológicas. **Palavras-chave:** síndrome de Joubert, sinal do dente molar, malformação de cerebelo.

Joubert syndrome (JS) is a rare genetically heterogeneous inherited disorder with an estimated prevalence in the United States of 1 in 100,000¹. JS is characterized by congenital ataxia, hypotonia, developmental delay, and at least one of the following features: neonatal respiratory disturbances and abnormal eye movements, including nystagmus and oculomotor apraxia². In some cases, Leber congenital amaurosis, pigmentary retinopathy, renal and hepatic abnormalities can also be found¹.3,⁴. The presence of a characteristic neuroimaging finding, known as *molar tooth sign*, is highly suggestive of JS diag-

nosis². A combination of midline cerebellar vermis hypoplasia, deepened interpeduncular fossa, and thick, elongated superior cerebellar peduncles gives to the axial view of the midbrain an appearance of a molar tooth (Figure)^{1,2}. Recently, Valente, Brancati and Dallapiccola³ proposed a clinical classification of JS in which *molar tooth sign* was considered an obligatory criterion and hypotonia, developmental delay, ataxia, and abnormal eye movements were pointed as primary criteria. They were able to recognize six subgroups of JS:

- 1) Pure JS: only primary criteria;
- 2) JS plus retinopathy: primary crite-

Correspondence

Emília Katiane Embiruçu Leão
Serviço de Neurologia Infantil
do Hospital das Clínicas
Faculdade de Medicina da USP
Av. Dr. Enéas de C. Aguiar 255 / S 5011
05403-000 São Paulo SP - Brasil
E-mail: ekeleao@yahoo.com.br

Received 29 April 2009 Received in final form 27 November 2009 Accepted 10 December 2009

Departments of Child Neurology and Ophthalmology, Clinical Hospital, University of São Paulo, São Paulo SP, Brazil: 1MD, PhD, Child Neurologist, University of São Paulo; 2MD, PhD, Ophthalmologist, University of São Paulo; 3MD, Child Neurologist.

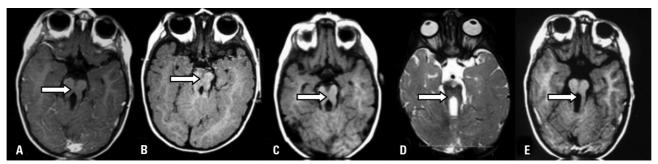

Figure. Brain axial MRI of patients 1 [A], 2 [B], 3 [C], 4 [D] and 5 [E], showing molar tooth sign (arrows).

Table 1. Joubert syndrome identified loci, genes and their products.

Locus	Location	Gene	Protein	Reference
JBTS1	9q34.3	Not known	Not known	Saar et al., 1999⁵
JBTS2	11p12-q13.3	Not known	Not known	Keeler et al., 2003 ⁶
JBTS3	6q23.3	AHI1	Jouberin	Ferland et al., 2004 ⁷ Dixon-Salazar et al., 2004 ⁸
JBTS4	2q13	NPHP1	Nephrocystin-1	Parisi et al., 2004 ⁹
JBTS5	12q21.34	CEP290 (NPHP6)	Nephrocystin-6	Sayer et al., 2006 ¹⁰
JBTS6	8q21.1-q22.1	TMEM67	Meckelin	Baala et al., 2007 ¹¹
JBTS7	16q12.2	RPGRIP1L	Protein phantom	Delous et al. ¹² , Arts et al. ¹³ , 2007

ria and retinal abnormality (congenital Leber amaurosis, pigmentary retinopathy or unspecific retinitis);

- 3) JS plus renal disease: primary criteria and kidney involvement (nephronophthisis, abnormal kidney ultrasound and/or urinary concentration defect);
- 4) CORS (cerebello-oculo-renal syndrome) or Senior-Loken syndrome: primary criteria, retinal abnormality and kidney involvement;
- 5) COACH (cerebellar vermis hypoplasia/aplasia, oligophrenia, ataxia, ocular coloboma, and hepatic fibrosis): primary criteria, mental retardation, liver disorder (fibrosis or histological abnormalities), optic nerve or chorioretinal coloboma. Nephronophthisis might be present;
- 6) Oro-facio-digital syndrome VI: primary criteria plus orofacial abnormality (cleft lip/palate, notched upper lip, tongue tumors, multiple frenula, etc.) plus mesaxial or pre-axial polydactylia.

JS is genetically heterogeneous, and seven loci have been so far assigned, with five of their associated genes identified (Table 1). It is believed that other loci and genes will be recognized in the future. There is no clear correlation between genetic and clinical classification in JS. Nevertheless, *AHII* mutations are usually associated with pure JS (subgroup 1) and approximately half of individuals with cerebello-oculo-renal syndrome (subgroup 4) have *CEP290* mutations³. In large series of patients with

JS, mutations in *AHI1* are found in 10 to 15% of cases and of *CEP290* in 10%¹.

Herein, we present a series of five patients affected by JS, which are representative of the remarkable clinical variability observed in this condition.

METHOD

Patients fulfilling criteria for JS performed a complete clinical, neurological and ophthalmological evaluation, brain MRI, total abdominal ultrasound and biochemical analysis to evaluate kidney and liver function.

The Institutional Review Board approved this study and children's legal guardians gave their informed consent to participate.

RESULTS

Table 2 presents a summary of the clinical findings.

Parents of case 1 were first cousin; consanguinity was denied in the remaining families. In all patients, it was present hypotonia, ataxia and developmental delay of variable intensity. Mental retardation varied from profound to mild, and no respiratory abnormality was reported. Abnormal eye movements reported at early age in cases 1, 2, and 5, improved with time. Severe behavior disturbance, with autistic features, was seen in a two individuals (cases 4 and 5). Facial distinctive features as broad

Parenquimatous Parenquimatous Laboratory & nephropathy nephropathy Elevated liver Elevated liver Ultrasound Renal cysts enzimes enzimes Normal Normal retardation autistic features Y, with eatures Mental Y, mild Y, with autistic Y, mild Not done Not done Extinct Extint Extint ERG Ophthalmological evaluation Fundoscopy dystrophy congenital amaurosis dystrophy, coloboma Normal Retinal Leber Retinal Normal abnormalities Disconjugate Oculomotor Erractic eye Erractic eye movements Erractic eye movements novements novements strabismus Ocular apraxia, eye Independent Y, ataxic Y, ataxic walk Z Dysarthric Speech Dyslalic solated Absent Absent words Narrow forehead arge nasal base Large forehead arched eyebrow, Large forehead, Hypertelorism, deep set eyes **Fent shaped** upper lip Face consanguinity Y, first cousin Parental Z Z Z Z **Fable 2.** Diagnostic features of Joubert syndrome. ascertainment Age at 3 9 4 Age at diagnosis 3 4 4 \sim Gender ≥ \geq ш ш Patient \sim \sim 4 2

nasal base and thick eyebrow were seen in three patients. Tent-shaped upper lip was observed in the younger patients (cases 3 and 4).

MRI disclosed the typical molar tooth sign in all patients (Figure). Electroretinogram was performed in three patients and its response was extinct. In patients 4 and 5, abdominal ultrasound disclosed increased renal echogenicity, suggestive of parenquimatous nephropathy. In patient 4, kidney cysts were also detected. At 11 years of age, patient 5 had a moderate elevation of ALT [221U/L; reference value (RV)<31 U/L], AST (145 U/L; RV<31 U/L). These results were normal at age of 3 years.

DISCUSSION

Of the five studied cases in this series, two (patients 1 and 2) might be assigned, according to Valente et al.³, as pure JS (subgroup 1): their clinical phenotype are milder and no extra-neurological abnormalities were detected. Neurological compromise was more severe in the three remaining cases: presence of associated retinopathy in patient 3 is characteristic of subgroup 2; in patient 4, the more severely affected, association with Leber congenital amaurosis and kidney cysts are diagnostic of CORS (subgroup 4); and presence of optic coloboma and hepatic abnormalities in patient 5 allow us to make the diagnosis of COACH (subgroup 5).

Abnormal visual function, caused by optic coloboma or retinitis, was present in three of the five studied patients. In all them, vision was severely affected. Interestingly, in two of these patients abnormal behavior with autistic features were also present. Abnormal eye movements, without visual impairment, were seen in a single patient.

Respiratory abnormalities, as hyperpnea and apnea, one of primary diagnostic criteria^{1,2}, were not seen in our series. Periodic clinical reevaluation is highly recommended; for instance, liver abnormal laboratorial tests in patient 5 were detected only after the first decade of life. JS prognosis at an early age is difficult to be determined.

Recognition of molar tooth sign at brain MRI is an essential cue for the diagnosis of JS. Early signs, as abnormal eye movements and respiratory abnormalities might suggest this possibility, but in most of cases, clinical features are non-specific. Once diagnosis of JS is made, it is recommended to perform a comprehensive functional and morphological evaluation of liver, kidney and visual function. Clinical variability in JS is explained not only by its genetic heterogeneity but also by the remarkable phenotype diversity seen with different mutations in the same gene. Clinical features may vary in each family and even between affected siblings.

REFERENCES

ERG: electroretinogram; N: no; Y: yes; yr: year.

Parisi MA, Doherty D, Chance PF, Glass IA. Joubert syndrome (and related disorders) (OMIM213300). Eur J Hum Genet 2007;15:511-521.

- Maria BL, Boltshauser E, Palmer SC, Tran TX. Clinical features and revised diagnostic criteria in Joubert syndrome. J Child Neurol 1999;14:583-590.
- 3. Valente EM, Brancati F, Dallapiccola B. Genotypes and phenotypes of Joubert syndrome and related disorders. Eur J Med Genet 2008;51:1-23.
- Zaki MS, Abdel-Aleem A, Abdel-Salam G, et al. The molar tooth sign. A new Joubert syndrome and related cerebellar disorders classification system tested in Egyptian families. Neurology 2008;70:556-565.
- Saar K, Al-Gazali L, Sztriha L, et al. Homozygosity mapping in families with Joubert syndrome identifies a locus on chromosome 9q34.3 and evidence for genetic heterogeneity. Am J Hum Genet 1999;65:1666-1671.
- Keeler LC, Marsh SE, Leeflang EP, et al. Linkage analysis in families with Joubert syndrome plus oculo-renal involvement identifies the CORS2 Locus on Chromosome 11p12-13.3. Am J Hum Genet 2003;73:656-662.
- Ferland RJ, Eyaid W, Collura RV, et al. Abnormal cerebellar development and axonal decussation due to mutations in AHI1 in Joubert syndrome. Nature Genet 2004; 36:1008-1013.
- 8. Dixon-Salazar T, Silhavy JL, Marsh SE, et al. Mutations in the AHI1 gene, en-

- coding Jouberin, cause Joubert syndrome with cortical polymicrogyria. Am J Hum Genet 2004;75:979-987.
- 9. Parisi MA, Bennett CL, Eckert ML, et al. The NPHP1 gene deletion associated with juvenile nephronophthisis is present in a subset of individuals with Joubert syndrome. Am J Hum Genet 2004;75:82-91.
- Sayer JA, Otto EA, Toole JF, et al. The centrosomal protein nephocystin-6 is mutated in Joubert syndrome and activates transcription factor ATF4. Nature Genet 2006: 38:674-681.
- Baala L, Romano S, Khaddour R, et al. The Meckel-Gruber syndrome gene, MKS3, is mutated in Joubert syndrome. Am J Hum Genet 2007;80: 186-194
- 12. Delous M, Baala L, Salomon R, et al. The ciliary gene RPGRIP1L is mutated in cerebello-oculo-renal syndrome (Joubert syndrome type B) and Meckel syndrome. Nature Genet 2007;39:875-881.
- 13. Arts HH, Doherty D, van Beersum SEC, et al. Mutations in the gene encoding the basal body protein RPGRIP1L, a nephrocystin-4 interactor, causes Joubert syndrome. Nature Genet 2007;39:882-888.