Lhermitte-Duclos disease

Doença de Lhermitte-Duclos

Saygı Uygur^{1,2}, Marina Coelho de Andrade¹, Carolina de Almeida Ito Brum³, Andrea Lima Cruz Monerat³, José Alberto Landeiro¹, Marcus André Acioly¹

Lhermitte-Duclos disease (dysplastic gangliocytoma of the cerebellum) is a rare benign cerebellar mass of unknown etiology which is characterized by enlargement of the cerebellar folia^{1,2}. Despite the controversy regarding its

A B

Figure 1. Typical MRI findings of Lhermitte-Duclos disease. T1-weighted axial imaging shows a non-enhancing hypointense cerebellar mass on the left hemisphere (A, B). T2-weighted axial and coronal imaging reveals a well circumscribed hyperintense mass with lamellar areas of isointensity which occurs as a result of enlargement of cerebellar folia and compressed sulci (C, D). This striated pattern is referred to as "tiger striping" sign.

pathogenesis, imaging and histopathological findings are rather typical 1,2,3,4 .

A 17-year-old female presented with a 2-year history of progressive headaches and gait imbalance. Cranial CT revealed a cerebellar expanding mass and hydrocephalus. The patient underwent shunt insertion and was referred to our department for treatment. MRI demonstrated a non-enhancing left hemisphere cerebellar tumor (Figure 1) which was subtotally resected during surgical procedure. Figure 2 shows the histological findings. Postoperative course was uneventful.

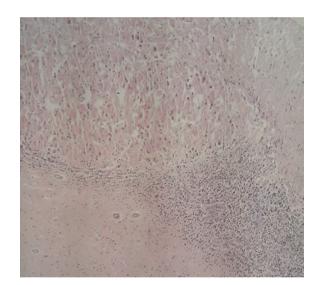

Figure 2. Typical histological features of Lhermitte-Duclos disease (H&E stain, original magnification x100). Photomicrograph reveals loss of normal cerebellar cortex architecture due to enlargement of the internal granular layer (lower right) and molecular layer (lower left), which are filled with dysplastic ganglion cells (upper left).

¹Divisão de Neurocirurgia, Hospital Universitário Antonio Pedro, Universidade Federal Fluminense, Niterói RJ, Brazil;

²Çukurova University, Balcalı Hospital, Adana, Turkey;

³Departamento de patologia, Hospital Universitário Antonio Pedro, Universidade Federal Fluminense, Niterói RJ, Brazil.

Correspondence: Marcus André Acioly; Divisão de Neurocirurgia, Hospital Universitário Antonio Pedro, Universidade Federal Fluminense; Rua Marquês do Paraná, 303; 24033-900 Niterói RJ, Brasil. E-mail: marcusacioly@yahoo.com.br

Received 16 December 2013; Accepted 14 January 2014.

References

- Eberhart CG, Wiestler OD, Eng C. Cowden disease and dysplastic gangliocytoma of the cerebellum/ Lhermitte-Duclos disease. In: Louis DN, Ohgaki H, Wiestler OD, Cavenee WK (eds). WHO Classification of Tumours of the Central Nervous System. 4th edition. Lyon: IARC, 2007:226-228.
- Nowak DA, Trost HA. Lhermitte-Duclos disease (dysplastic cerebellar gangliocytoma): A malformation, hamartoma or neoplasm? Acta Neurol Scand 2002;105:137-145.
- Nowak DA, Trost HA, Porr A, Stolzle A, Lumenta CB. Lhermitte-Duclos disease (Dysplastic gangliocytoma of the cerebellum). Clin Neurol Neurosurg 2001;103:105-110.
- Hashimoto H, Iida J, Masui K, Nishi N, Sakaki T. Recurrent Lhermitte-Duclos disease: Case report. Neurol Med Chir [Tokyo] 1997;37:692-696.