Clinical profile of tuberous sclerosis complex patients with and without epilepsy: a need for awareness for early diagnosis

Perfil clínico de pacientes com complexo de esclerose tuberosa com e sem epilepsia: uma necessidade de conscientização para o diagnóstico precoce

Conceição Campanario da Silva Pereira¹ Felipe Diego Gomes Dantas² Maria Luiza Giraldes de Manreza¹

 ¹ Universidade de São Paulo, Hospital das Clinicas de São Paulo, Departamento de Neurologia Infantil, São Paulo SP, Brazil.
 ² Universidade de São Paulo, Hospital das Clínicas de São Paulo,

Departamento de Neurorradiologia, São Paulo SP, Brazil.

Arq. Neuropsiquiatr. 2022;80(10):1004-1010.

Abstract

Background Tuberous sclerosis complex (TSC) is a multisystemic disorder. Its clinical features manifest differently in several organs, prompting the need for better knowledge. **Objective** The goal of the present study is to evaluate the neurological findings of TSC, such as cerebral lesions and epilepsy, and to raise awareness of non-neurological findings that could contribute to an earlier diagnosis and treatment.

(e-mail: concamp06@gmail.com).

Address for correspondence Conceição Campanario da Silva Pereira

Methods This was a natural history study of patients with a definitive diagnosis of TSC who were referred to a specialized outpatient clinic and followed-up for 2 years with clinical and radiological exams.

Results A total of 130 TSC patients (59 males [45.4%], mean age 20.4 years old [1 to 56 years old]); 107 patients (82.3%) were diagnosed with epilepsy. Seizures predominantly began at < 1 year old (72.8%); focal seizures predominated (86.9%); epileptic spasms occurred in 34.5% of patients, and refractory epilepsy was present in 55.1%. Neuropsychiatric disorders, cortical tubers and cerebellar tubers were significantly more frequent in the epilepsy group. Moreover, rhabdomyomas were significantly more frequent in the epilepsy group (p = 0.044), while lymphangioleiomyomatosis was significantly less frequent in the epilepsy group (p = 0.009). Other non-neurological findings did not differ significantly between the groups with and without epilepsy.

Keywords ► Tuberous Sclerosis

- Epilepsy
- Early DiagnosisNeurologic
- Manifestations
- Neuropsychiatry

Conclusions The present study of TSC patients demonstrated the predominantly neurological involvement and significantly higher proportion of TSC-associated neuropsychiatric disorders in the epilepsy group. Higher proportions of cortical and cerebellar tubers may be a risk factor for epilepsy and neurodevelopmental disorders.

received July 6, 2021 accepted after revision January 18, 2022 DOI https://doi.org/ 10.1055/s-0042-1758456. ISSN 0004-282X. © 2022. Academia Brasileira de Neurologia. All rights reserved. This is an open access article published by Thieme under the terms of the Creative Commons Attribution 4.0 International License, permitting copying and reproduction so long as the original work is given appropriate credit (https://creativecommons.org/licenses/by/4.0/). Thieme Pavinter Publicacões Ltda, Pua do Matoso 170, Pio de

Thieme Revinter Publicações Ltda., Rua do Matoso 170, Rio de Janeiro, RJ, CEP 20270-135, Brazil



Resumo

Antecedentes O Complexo da esclerose tuberosa (CET) é uma doença multissistêmica. As apresentações clínicas em diferentes órgãos são diversas, necessitando um maior conhecimento da doença.

Objetivo O objetivo do presente estudo foi avaliar na CET o envolvimento neurológico, como lesões cerebrais e epilepsia, e chamar a atenção para achados não neurológicos que contribuiriam para o diagnóstico e tratamento precoces.

Métodos Estudo de história natural do CET em pacientes com critérios diagnósticos definidos encaminhados aleatoriamente para serviço especializado e que foram acompanhados, durante 2 anos, com exames clínicos e radiológicos.

Resultados O total de 130 pacientes (59 do sexo masculino [45.4%]), idade média de 20,4 anos [1 a 56 anos]) foram avaliados; 107 pacientes (82.3%) foram diagnosticados com epilepsia. As crises epilépticas se iniciaram especialmente em pacientes < 1 ano de idade (72,8%); predomínio de crise focal (86,9%); ocorrência de espasmos infantis em 34,5% deles e de epilepsia refratária em 55,1%. A frequência de distúrbios neuropsiquiátricos, túberes corticais e túberes cerebelares foi significativamente mais frequente no grupo com epilepsia. Além disso, rabdomioma foi significativamente mais frequente no grupo com epilepsia (p = 0,044), enquanto a linfoangioleiomiomatose foi significativamente menos frequente (p = 0,009). Outros comprometimentos não neurológicos, como os oftalmológicos e os nefrológicos, não diferiram significativamente nos grupos com e sem epilepsia.

Palavras-chave

- Esclerose Tuberosa
- Epilepsia
- Diagnóstico Precoce
- Manifestações
 Neurológicas
- Neuropsychiatry

Conclusões O presente estudo com pacientes com CET com e sem epilepsia pode demonstrar uma maior proporção significativa de transtornos neuropsiquiátricos associados ao CET no grupo com epilepsia. A maior proporção de túberes corticais e cerebelares parecem ser um fator de risco para epilepsia e para o comprometimento do neurodesenvolvimento.

INTRODUCTION

Tuberous sclerosis complex (TSC) is a rare genetic disease characterized by the involvement of several systems that affects ~ 1 million people worldwide.¹ It has a prevalence of approximately 1 in 6,000 newborns² and an incidence of 1/6,000-10,000 live births annually.³

It is an autosomal dominant disorder which its neuropathological findings were first described by Bourneville in 1880, when he observed masses in both kidneys in a child with epilepsy.⁴

With the advance of molecular techniques, *TSC1* and *TSC2* were cloned in the 1990s, and genotype-phenotype correlations were made possible.¹ Tuberous sclerosis complex is caused by mutations in *TSC1*⁵ at 9q34, which produces hamartin,⁶ and mutations in TSC2 at 16p13,⁷ which produces tuberin.⁸ Both proteins act as tumor suppressors.⁹

The *TSC1* mutations are more common in familial cases, while mutations in *TSC2* are more likely to be germline mutations and are associated with greater disease severity. Despite the high penetrance of these mutations, their expressivity is variable, which means that every patient with the mutation will have the disease, although its presentation will vary. In ~ 60 to 70% of affected patients, TSC occurs *de novo* as the result of a spontaneous germline mutation.¹⁰

Among the most severe cases, the proportion of patients with a *de novo TSC2* pathogenic variant is higher than the

proportion with *TSC1* mutations. In contrast, in familial cases, the proportions of pathogenic variants of *TSC2* and *TSC1* are almost equal.¹¹

Patients harboring pathogenic *TSC* variants should undergo individual screening for potentially affected organs, as there is no such thing as an asymptomatic carrier of TSC.¹²

The clinical characteristics of the disease include skin, brain, kidney, heart, and lung abnormalities. Central nervous system (CNS) lesions are the leading source of morbidity and mortality, followed by renal diseases.¹³ Among neurological symptoms, epilepsy has the greatest impact on quality of life. Early detection of patients at higher risk of seizures as well as their specific seizure types may lead to a better therapeutic response. Moreover, it may be possible to provide preventive epilepsy intervention to TSC patients.¹⁴ Knowledge of the pathophysiology of TSC has informed targeted intervention strategies.^{14,15}

Tuberous sclerosis complex is associated with neuropsychiatric manifestations at various levels, also known as tuberous sclerosis-associated neuropsychiatric disorders (TAND), which may encompass autism, intellectual disability, attention deficit with or without hyperactivity, depressive disorders, and anxiety.¹⁶

These neuropsychiatric manifestations may have little, moderate, or severe impact on the lives of patients. Additionally, TAND can vary along the life span of the patient and may be minimal or absent in younger patients.¹⁷

Clinicians should be aware of the clinical spectrum of TSC,^{18,19} particularly given that an early diagnosis may ensure better outcomes. Thus, studies increasing TSC awareness,²⁰ such as studies addressing the wide range of TSC-related manifestations and natural history studies, are notably valuable.

The goal of the present study is to raise awareness of neurological and non-neurological TSC manifestations that could help with earlier diagnosis and appropriate treatment. Comparison between groups of TSC patients with and without epilepsy are also provided, improving our understanding of each specific group.

METHODS

This was a natural history study conducted at the ambulatory clinic for TSC at the Hospital das Clínicas de São Paulo, São Paulo, state of São Paulo, Brazil, from January 2019 to December 2020.

Patients with a definite diagnosis of TSC underwent clinical and radiological exams and were assessed by different specialties, including neurology, nephrology, ophthalmology, dermatology, and psychiatry.

Tuberous sclerosis complex was diagnosed according to established diagnostic criteria.²¹ Information about TAND was collected using a standardized checklist.¹⁶

These patients were seen periodically twice yearly and followed-up for 2 years as part of the study. Ancillary tests were performed according to our internal surveillance protocol, and according to the individual needs of each patient. For the present study, we included retrospective relevant test results and prospective data from tests performed during the follow-up period.

Seizures were classified according to the Classification of Seizure Types by the International League Against Epilepsy (ILAE) based on clinical semiology with electroencephalographic support.²²

The study was approved by the Ethical Committee for the Analysis of Research Projects of the Hospital das Clínicas da Universidade de São Paulo (number 3.648.849).

The Fisher exact test was used to compare clinical and complementary data between the groups with and without epilepsy.

All statistical analyses were conducted using Stata SE 15.1 (StataCorp LLC, College Station, TX, USA), and a significance level of 5% was adopted.

RESULTS

General findings

A total of 130 patients were assessed, and their age ranged from 1 to 56 years old (mean age 20; 59 (45.4%) were male and 71(54.6%) were female.

Neurological findings

Epilepsy profile and TAND

Epilepsy was present in 107 (82.3%) of the 130 TSC patients.

The distribution of the different patient groups according to the age at the onset of seizures is presented in **Figure 1**.

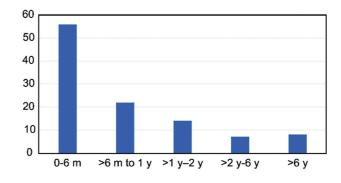

Figure 1 Age of seizure onset.

The seizures began before the age of 6 months in 52.3% patients, at between 6 months and 1 year old in 20.5%, and at between 1 and 2 years old in 13%. The proportion of patients with an onset of seizures before 2 years old was 85.9% (**Figure 1**).

The predominant type of seizure was focal seizures, reported in 93 (86.9%) patients. The focal seizures occurred in isolation, associated with generalized, or following epileptic spasms. Epileptic spasms were described as the primary type of seizure type in 37 (34.5%) patients (**– Figure 2**). Refractory epilepsy was observed in 59 (50.9%) TSC patients.

The prevalence of TAND was significantly higher, nearly 2-fold increased, in epilepsy patients when compared with the non-epilepsy group (p < 0.001) (**- Table 1**), The symptoms of TAND included autism, intellectual deficits, anxiety disorder, and learning problems.

Brain magnetic resonance imaging

The magnetic resonance imaging (MRI) findings related to TSC are described in **- Table 2**. Five patients were evaluated

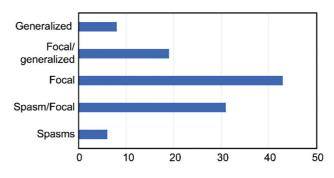

Figure 2 Seizures types.

Table 1 Distribution of TSC-associated neuropsychiatricdisorders in TSC patients

| Finding | Epilepsy | p-value | |
|---------|-------------|------------|----------|
| | Present | Absent | |
| TAND | 101 (94.4%) | 11 (47.8%) | < 0.001* |
| Normal | 6 (5.6%) | 12 (52.2%) | |

Abbreviation: TAND, TSC-associated neuropsychiatric disorders. *statistical significance p < 0.05.

| Finding | Epilepsy | p-value | |
|---------|---------------------------|-------------------------|---------|
| | Present (<i>n</i> = 107) | Absent (<i>n</i> = 23) | |
| SEN | 104 (97.2%) | 20 (87.0%) | 0.068 |
| СТ | 103 (96.2%) | 18 (78.3%) | 0.009* |
| CERT | 18 (16.8%) | 0 (0.0%) | 0.042* |
| RML | 36 (33.6%) | 8 (34.8%) | > 0.999 |
| SEGA | 21 (19.6%) | 2 (8.7%) | 0.365 |
| NP | 3 (2.8%) | 2 (8.7%) | 0.214 |

Table 2 Neuroimaging findings in TSC patients with and without epilepsy

Abbreviations: CERT, cerebellar tubers; CT, cortical tubers; NP, not performed; RML, radial migration lines; SEGA, subependymal giant cell astrocytoma; SEN, subependymal nodules. *statistical significance p < 0.05.

with brain CT scan, but not with MRI. While most MRI abnormalities (e.g., radial migration lines, subependymal nodules, subependymal giant cell astrocytoma [SEGA]) did not significantly differ in epilepsy versus non-epilepsy patients.

Cortical tubers and cerebellar tubers were significantly more frequent in the epilepsy group, with p = 0.009 and 0.042, respectively.

In patients with epilepsy, the neuroimaging studies showed other unusual findings, including previous cerebellar ischemic lesion, cerebellar hypoplasia, hemimegaloencephaly, and hemicortical atrophy.

Non-neurological manifestations

Typical dermatologic lesions of TSC were present in all patients, with different degrees of appearance and different sizes.

The manifestations of TSC in different systems are described in **- Table 3**.

Rhabdomyoma was significantly more frequent in the epilepsy group (p = 0.025), while pulmonary manifestations were significantly less frequent in the epilepsy group (p = 0.002).

The frequency of ophthalmological and nephrological findings did not differ significantly between the groups with and without epilepsy.

Other rare findings included two patients with pancreatic neuroendocrine tumors, one patient with peritoneal mesothelioma, one with adrenal angiomyolipoma, and one with multiplex cutaneous angiomyolipomas.

DISCUSSION

Epilepsy and TAND

In the present study of Brazilian TSC patients, epilepsy was present in 82.3% of the cohort, which is similar to previous literature data (83.6%).²³ In our patients, seizures typically began before 2 years old (85.9% of cases), once again in line with other relevant TSC studies.^{23,24}

The seizures were predominantly focal (86.9%) and occurred in association with other types of seizures

| Table 3 As | sessment of | TSC | patients | in | different system | S |
|------------|-------------|-----|----------|----|------------------|---|
|------------|-------------|-----|----------|----|------------------|---|

| Findings | Epilepsy | p-value | |
|--|-----------|-----------|---------|
| | Present | Absent | |
| Ophthalmologi- cal evaluation | (n = 85) | (n = 18) | > 0.999 |
| Retinal hamartoma | 18 (21.2) | 3 (16.7) | |
| No lesion | 67 (78.8) | 15 (83.3) | |
| Distribution of Pulmonary evaluation | (n = 66) | (n = 14) | 0.002* |
| MMPH | 5 (7.6) | 1 (7.1) | |
| LAM | 7 (10.6) | 7 (50.0) | |
| No lesion | 54 (81.8) | 6 (42.9) | |
| Distribution of Cardiological evaluation | (n = 104) | (n = 22) | 0.025* |
| Rhabdomyoma disappeared | 13 (12.5) | 4 (18.2) | |
| Rhabdomyoma present | 38 (36.5) | 2 (9.1) | |
| No lesion | 53 (51.0) | 16 (72.7) | |
| Distribution of Renal evaluation | (n = 106) | (n = 23) | 0.838 |
| Renal Cysts | 8 (7.6) | 3 (13.0) | |
| AML | 58 (54.7) | 12 (52.2) | |
| Renal cysts/AML | 10 (9.4) | 2 (8.7) | |
| No lesion | 30 (28.3) | 6 (29.1) | |

Abbreviations: AML, angiomyolipoma; LAM, lymphangioleiomyomatosis; MMPH, multifocal micronodular pneumocyte hyperplasia; NP, not performed.

*statistical significance p< 0.05.

(**Figure 2**). The proportion of predominance of focal seizures is higher than the 67.5% reported in the literature.²³ Epileptic spasms occurred in 37 (34.5%) patients, which is comparable to other reports.^{23,24} In another study, among the 76% of TSC patients with epilepsy, 55% had focal seizures, and 57% had epileptic spasms.²⁵

Refractory epilepsy, as defined by the International League against epilepsy (ILAE),²⁶ was identified in 59 patients (55.1%). This frequency is somewhat expected as the majority of the patients had an onset of seizures before 2 years old, and it is known that early seizure onset contributes to an increased risk of refractoriness.^{27,28}

The frequency of refractory epilepsy (for all type of seizures) in the literature for TSC is 62.5%²⁴, slightly higher than what was observed in our patients. On the other hand, in a large of cohort of 1,852 patients, lower frequency of refractory epilepsy (38%for focal seizures of and 15.5% for epileptic spasms) was attributed to an early diagnosis in a higher number of young patients enrolled, and both diagnosis and management were made in specialized reference centers.²³ Our hospital, as a tertiary hospital, has high complexity cases from throughout Brazil, and some with a late diagnosis of epilepsy, which may impact the number of cases of refractory epilepsy.

Given that TAND symptoms were significantly more prevalent in the epilepsy group (94.4 versus 47.8% in the group without epilepsy), our data reinforce the impression that epilepsy may play a key role for the development of neuropsychiatric manifestations in TSC. In addition, in the group without epilepsy, 52.1% of the patients had no neuropsychiatric manifestations. Moreover, TAND-related symptoms, when present, were sometimes reported as mild and including only learning difficulties and mild anxiety. Thus, interventions to control seizures may improve developmental outcomes and prevent the development of neuropsychiatric symptoms.²⁸

The timing of seizure onset, as well as the frequency of seizures and the presence of infantile spasms, are predictive factors for future development.^{29,30} In our series, 85.9% had onset of seizures before 2 years old, and 72.8% mainly before 1 year old, some of them without a preventive or early treatment, as they were initially followed-up in other services around Brazil. Preventive treatment strategies prior to the onset of epilepsy have increased in recent years. Treatment is recommended at the earliest sign of epileptogenesis, demonstrated by abnormal eletroencephalography.^{29,30} Studies have demonstrated the role of preventive treatment in reducing the frequency of intellectual deficits.^{31,32} In the EPISTOP Study, 101 infants were screened, and it was demonstrated that among patients who received preventive treatment, only 33% presented developmental delays at 2 years old, compared with 50% of those who received conventional treatment. This difference suggests that this preventive strategy may change the natural history of epilepsy.33

Lesions on brain MRI

In the group with epilepsy, subependymal and cortical tubers were present in 97.2 and 96.2%, respectively, compared with previous rates of \sim 90%.³⁴

Cerebellar tubers were significantly more frequent in the epilepsy group (**-Table 2**). Higher numbers of cortical tubers have been related to refractory epilepsy and more severe developmental delay.^{35–39}

Cortical tubers, with their imbalance of excitation and inhibition, are considered the substrate that may contribute to epileptogenicity.⁴⁰ An analysis demonstrated that, in cortical tubers, there is increased expression of glutamate receptors,⁴¹ in different cell types (giant cells and dysplastic neurons),⁴² and diminished levels of alpha-aminobutyric acid (GABA) receptors.⁴¹

Cerebellar tubers were present in 18 patients (16.8%). Literature reports indicate that they are present in nearly one-third of TSC patients.⁴³ As described in previous reports, *TSC2* mutations have been linked to cerebellar tubers as the predominant genotype.^{44,45} Cerebellar lesions have been described in TSC patients with more severe neurological involvement (56%), including refractory epilepsy, intellectual disability, and autism disorder, and with a higher cortical tuber count on MRI.⁴⁵ In addition, cerebellar atrophy has also been described in 17.1% of TSC patients with cerebellar tubers.⁴⁶ One of our patients had had an ischemic cerebellar lesion that was not related to TSC.

The radial migration lines were observed in 33.6% of patients in this series (**>Table 2**). These thin bands of abnormal signal that are radially extended from the juxtaventricular or ventricular white matter lesions are considered histopathologically similar to tubers.^{47,48} Radial migration lines may occur in > 90% of TSC patients.⁴⁸ They are thin bands of abnormal signal that are radially extended from the juxtaventricular or ventricular white matter, along with cerebral white matter towards the cortical tuber surface or normal cortex.⁴⁸ It is possible that a portion of radial migration lines may have been missed as our study included a number of MRI studies performed elsewhere, which may not offer the same resolution and quality as our in our center.

The prevalence of SEGA in the epilepsy group (19.6%) was similar to that found in the literature, which ranges from 5 to 15%.³⁴ As 45 out of 86 patients without SEGA (53.3%) are < 9 years old, it is possible that some SEGA may still appear in this group given its preponderance in childhood and adolescence, with a median age at diagnosis of 8 years old.⁴⁹

Hemimegaloencephaly, present in one patient with epilepsy, is a rare association with TSC as there are 19 cases reported since the first case report in 1961⁵⁰. The common denominator of hemimegaloencephaly and TSC may be activation of the mTOR pathway.⁵⁰

Non-neurological manifestations

The occurrence of ophthalmological and nephrological findings was not significantly different in the groups with and without epilepsy (**-Table 3**). Retinal abnormalities (hamartomas) were present in 21.2% of the ophthalmological examinations performed in the epilepsy group (n = 85) and 16.7% of the ophthalmological examinations (n = 18) performed in the group without epilepsy (n = 18); in comparison, the rate of retinal lesions described in the literature ranges from 30 to 50%.¹³ The fact that > 20% of our entire cohort did not undergo ophthalmologic examinations may contribute to this low rate of retinal hamartomas.

In the group with epilepsy, angiomyolipomas (AMLs) were present in 64.1% of the renal ultrasounds performed (n = 106), and renal cysts were present in only 10 (9.4%) of the renal ultrasounds performed. In addition to these findings, one patient underwent renal transplant, one underwent partial nephrectomy, and one was recently diagnosed with renal cancer.

In the group without epilepsy, 14 (60.8%) patients had AML, 3 had renal cysts, 1 (4%) had renal carcinoma, and 5 (21,7%) underwent nephrectomy. In this series, nearly one-third of the patients were < 11 years old, suggesting the possibility that they may still develop angiomyolipomas over time. According to Ewalt et al., ~ 80% of patients with TSC will develop AML, which may be identifiable at ~ 10 years old.⁵¹ Renal cell carcinoma is reported in < 3%, which is quite similar to our finding.⁵²

The frequency of pulmonary manifestations was significantly lower in the group with epilepsy. This finding may arise from the fact that the patients in the group without epilepsy had no neurological symptoms but pulmonary and nephrological ones as they were referred by the lung and kidney ambulatory clinic for further investigation in the neurology outpatient group.

Another reason may be related to the age range of the epilepsy group, which included 58 patients from 17 to 45 years old and 45 patients from 1 to 16 years old. It can be assumed that the patients may present with pulmonary lesions such as lymphangioleiomyomatosis (LAM), or multifocal micronodular pneumocyte hyperplasia (MMPH) as they age. In the literature, LAM is described in \sim 30 to 40% of female patients with TSC and in 10 to 12% of male patients.¹³

Rhabdomyomas were found at birth in 51 (48.1%) of the examinations performed in the group with epilepsy (n = 106), 38 (36.5%) of which were still present at the time of the present study. This finding is very similar to the rate of \sim 47 to 67% described in the literature.¹³ Rhabdomyomas occurred significantly more frequently in the group with epilepsy than in the group without epilepsy, which might be linked to some underlying common genetic mechanisms yet to be explored. According to the literature, the frequency of rhabdomyoma is estimated at $\sim 60\%^{53-55}$ in children with TSC, compared with 18% of adult patients.⁵³ The age at which rapid regression of cardiac rhabdomyomas occurred has been reported as prior to 6 years old.⁵⁶ In the group without epilepsy, rhabdomyomas were still present in 2 out of the 6 patients. These two patients who still presented with rhabdomyoma were 42 and 12 years old, which might suggest that these lesions might not disappear spontaneously.

Our results illustrate the multisystemic impairment at different levels in TSC patients regardless the presence or absence of epilepsy. The degree of organ impairment may depend on the age of the patient, as previously discussed.

In conclusion, the present prospective natural history study of patients with and without epilepsy could demonstrates the following:

- Epilepsy, especially before 12 months old, is related to a greater impact of the disease on neurodevelopment.
- Patients with epilepsy had predominant significant higher proportion of neuropsychiatric associated disorders.
- A higher frequency of cortical tubers and cerebellar tubers may impact neurodevelopment.
- Cortical tubers identified on MRI may be considered biomarkers for epilepsy and neurodevelopmental symptoms.
- Cerebellar tubers may play a role for the severity of epilepsy and increased risk of TAND.
- Although the number of patients without epilepsy in the present study was small, it was possible to observe a reduced frequency of TAND symptoms in this group.

Given the possibility of early seizure control improving the neurodevelopment outcomes in TSC, it is necessary to be aware of all potential clinical manifestations in these patients, which eventually may allow clinicians to offer an accurate diagnosis and appropriate treatments.

Authors' Contributions

CCSP, MLGM: contributed to conceptualization, data curation, formal analysis, investigation, methodology, and project administration (equal); FDGD: formal analysis, investigation, methodology.

Conflict of Interest

The authors have no conflict of interest to declare.

References

- 1 Peron A, Northrup H. Tuberous sclerosis complex. Am J Med Genet C Semin Med Genet 2018;178(03):274–277
- 2 Sybert VP, Hall JG. Inheritance of tuberous sclerosis. Lancet 1979;1 (8119):783
- 3 Leung AKC, Robson WLM. Tuberous sclerosis complex: a review. J Pediatr Health Care 2007;21(02):108–114
- 4 Roach ES. Applying the lessons of Tuberous Sclerosis: The 2015 Hower Award Lecture. Pediatric Neurology 2016;63:6–22
- 5 Fryer AE, Chalmers A, Connor JM, et al. Evidence that the gene for tuberous sclerosis is on chromosome 9. Lancet 1987;1(8534): 659–661
- 6 van Slegtenhorst M, de Hoogt R, Hermans C, et al. Identification of the tuberous sclerosis gene TSC1 on chromosome 9q34. Science 1997;277(5327):805–808
- 7 European Chromosome 16 Tuberous Sclerosis Consortium. Identification and characterization of the tuberous sclerosis gene on chromosome 16. Cell 1993;75(07):1305–1315
- 8 Wiernecke R, Konig A, Declue JE. Identification of tuberin, the tuberous sclerosis-2 product. J Biol Chem 1995;270:16409--16414.1305-15
- 9 Baskin HJ Jr. The pathogenesis and imaging of the tuberous sclerosis complex. Pediatr Radiol 2008;38(09):936–952
- 10 McEneaney LJ, Tee AR. Finding a cure for tuberous sclerosis complex: From genetics through to targeted drug therapies. Adv Genet 2019;103:91–118
- 11 Au KS, Williams AT, Roach ES, et al. Genotype/phenotype correlation in 325 individuals referred for a diagnosis of tuberous sclerosis complex in the United States. Genet Med 2007;9(02): 88–100
- 12 Hasbani DM, Crino PB. Tuberous sclerosis complex. Handb Clin Neurol 2018;148:813–822
- 13 Northrup H, Koenig MK, Pearson DA, Au KS. Tuberous Sclerosis Complex. 1999 Jul 13 [updated 2020 Apr 16]. In: Adam MP, Ardinger HH, Pagon RA, Wallace SE, Bean LJH, Mirzaa G, Amemiya A, editors. GeneReviews® [Internet]. Seattle (WA): University of Washington Seattle; 1993–2021. PMID: 20301399
- 14 Nabbout R, Kuchenbuch M, Chiron C, Curatolo P. Pharmacotherapy for Seizures in Tuberous Sclerosis Complex. CNS Drugs 2021;35 (09):965–983
- 15 Schubert-Bast S, Strzelczyk A. Review of the treatment options for epilepsy in tuberous sclerosis complex: towards precision medicine. Ther Adv Neurol Disord 2021;14:1–22
- 16 de Vries PJ, Whittemore VH, Leclezio L, et al. Tuberous sclerosis associated neuropsychiatric disorders (TAND) and the TAND Checklist. Pediatr Neurol 2015;52(01):25–35
- 17 Roach ES, Sparagana SP. Diagnosis of tuberous sclerosis complex. J Child Neurol 2004;19(09):643–649
- 18 Notaro K, Pierce B. Tuberous sclerosis complex: A multisystem disorder. JAAPA 2021;34(03):28–33
- 19 Islam MP. Tuberous Sclerosis Complex. Semin Pediatr Neurol 2021;37:100875

- 20 Kingswood JC, d'Augères GB, Belousova E, et al; TOSCA consortium and TOSCA investigators. TuberOus SClerosis registry to increase disease Awareness (TOSCA) - baseline data on 2093 patients. Orphanet J Rare Dis 2017;12(01):1–3
- 21 Northrup H, Aronow ME, Bebin EM, et al; International Tuberous Sclerosis Complex Consensus Group. Updated International Tuberous Sclerosis Complex Diagnostic Criteria and Surveillance and Management Recommendations. Pediatr Neurol 2021; 123:50–66
- 22 Fisher RS, Cross JH, French JA, et al. Operational classification of seizure types by the International League Against Epilepsy: Position Paper of the ILAE Commission for Classification and Terminology. Epilepsia 2017;58(04):522–530
- 23 Nabbout R, Belousova E, Benedik MP, et al; TOSCA Consortium and TOSCA Investigators. Epilepsy in tuberous sclerosis complex: Findings from the TOSCA Study. Epilepsia Open 2018;4(01): 73–84
- 24 Chu-Shore CJ, Major P, Camposano S, Muzykewicz D, Thiele EA. The natural history of epilepsy in tuberous sclerosis complex. Epilepsia 2010;51(07):1236–1241
- 25 Davis PE, Filip-Dhima R, Sideridis G, et al; Tuberous Sclerosis Complex Autism Center of Excellence Research Network. Presentation and Diagnosis of Tuberous Sclerosis Complex in Infants. Pediatrics 2017;140(06):e20164040
- 26 Kwan P, Arzimanoglou A, Berg AT, et al. Definition of drug resistant epilepsy: consensus proposal by the ad hoc Task Force of the ILAE Commission on Therapeutic Strategies. Epilepsia 2010;51(06): 1069–1077
- 27 Jeong A, Nakagawa JA, Wong M. Predictors of Drug-Resistant Epilepsy in Tuberous Sclerosis Complex. J Child Neurol 2017;32 (14):1092–1098
- 28 Capal JK, Bernardino-Cuesta B, Horn PS, Murray D, Byars AW, Bing NM, et al.TACERN Study Group. Influence of seizures on early development in tuberous sclerosis complex. Epilepsy Behav 2017 May;70(Pt A):245–52
- 29 Curatolo P, Jóźwiak S, Nabbout RTSC Consensus Meeting for SEGA and Epilepsy Management. Management of epilepsy associated with tuberous sclerosis complex (TSC): clinical recommendations. Eur J Paediatr Neurol 2012;16(06):582–586
- 30 Wu JY, Peters JM, Goyal M, et al. Clinical electroencephalographic biomarker for impending epilepsy in asymptomatic tuberous sclerosis complex infants. Pediatr Neurol 2016;54:29–34
- 31 Cusmai R, Moavero R, Bombardieri R, Vigevano F, Curatolo P. Longterm neurological outcome in children with early-onset epilepsy associated with tuberous sclerosis. Epilepsy Behav 2011;22(04): 735–739
- 32 Jóźwiak S, Kotulska K, Domańska-Pakieła D, et al. Antiepileptic treatment before the onset of seizures reduces epilepsy severity and risk of mental retardation in infants with tuberous sclerosis complex. Eur J Paediatr Neurol 2011;15(05):424–431
- 33 Kotulska K, Kwiatkowski DJ, Curatolo P, et al; EPISTOP Investigators. Prevention of Epilepsy in Infants with Tuberous Sclerosis Complex in the EPISTOP Trial. Ann Neurol 2021;89 (02):304–314
- 34 Northrup H, Krueger DAInternational Tuberous Sclerosis Complex Consensus Group. Tuberous sclerosis complex diagnostic criteria update: recommendations of the 2012 linternational Tuberous Sclerosis Complex Consensus Conference. Pediatr Neurol 2013;49 (04):243–254
- 35 Roach ES, Williams DP, Laster DW. Magnetic resonance imaging in tuberous sclerosis. Arch Neurol 1987;44(03):301–303
- 36 Shepherd CW, Houser OW, Gomez MR. MR findings in tuberous sclerosis complex and correlation with seizure development and mental impairment. AJNR Am J Neuroradiol 1995;16(01): 149–155

- 37 Menor F, Martí-Bonmatí L, Mulas F, Poyatos C, Cortina H. Neuroimaging in tuberous sclerosis: a clinicoradiological evaluation in pediatric patients. Pediatr Radiol 1992;22(07):485–489
- 38 Inoue Y, Nakajima S, Fukuda T, et al. Magnetic resonance images of tuberous sclerosis. Further observations and clinical correlations. Neuroradiology 1988;30(05):379–384
- 39 Jambaqué I, Cusmai R, Curatolo P, Cortesi F, Perrot C, Dulac O. Neuropsychological aspects of tuberous sclerosis in relation to epilepsy and MRI findings. Dev Med Child Neurol 1991;33(08): 698–705
- 40 Curatolo P, Moavero R, van Scheppingen J, Aronica E. mTOR dysregulation and tuberous sclerosis-related epilepsy. Expert Rev Neurother 2018;18(03):185–201
- 41 Talos DM, Kwiatkowski DJ, Cordero K, Black PM, Jensen FE. Cellspecific alterations of glutamate receptor expression in tuberous sclerosis complex cortical tubers. Ann Neurol 2008;63(04):454–465
- 42 White R, Hua Y, Scheithauer B, Lynch DR, Henske EP, Crino PB. Selective alterations in glutamate and GABA receptor subunit mRNA expression in dysplastic neurons and giant cells of cortical tubers. Ann Neurol 2001;49(01):67–78
- 43 Daghistani R, Rutka J, Widjaja E. MRI characteristics of cerebellar tubers and their longitudinal changes in children with tuberous sclerosis complex. Childs Nerv Syst 2015;31(01):109–113
- 44 Boronat S, Thiele EA, Caruso P. Cerebellar lesions are associated with TSC2 mutations in tuberous sclerosis complex: a retrospective record review study. Dev Med Child Neurol 2017;59(10): 1071–1076
- 45 Toldo I, Bugin S, Perissinotto E, et al. Cerebellar lesions as potential predictors of neurobehavioural phenotype in tuberous sclerosis complex. Dev Med Child Neurol 2019;61(10):1221–1228
- 46 Vaughn J, Hagiwara M, Katz J, et al. MRI characterization and longitudinal study of focal cerebellar lesions in a young tuberous sclerosis cohort. AJNR Am J Neuroradiol 2013;34(03):655–659
- 47 Lu DS, Karas PJ, Krueger DA, Weiner HL. Central nervous system manifestations of tuberous sclerosis complex. Am J Med Genet C Semin Med Genet 2018;178(03):291–298
- 48 Braffman BH, Bilaniuk LT, Naidich TP, et al. MR imaging of tuberous sclerosis: pathogenesis of this phakomatosis, use of gadopentetate dimeglumine, and literature review. Radiology 1992;183(01):227–238
- 49 Jansen AC, Belousova E, Benedik MP, et al. Clinical Characteristics of Subependymal Giant Cell Astrocytoma in Tuberous Sclerosis Complex. Front Neurol 2019;10:705
- 50 Sidira C, Vargiami E, Dragoumi P, Zafeiriou DI. Hemimegalencephaly and tuberous sclerosis complex: A rare yet challenging association. Eur J Paediatr Neurol 2021;30:58–65
- 51 Ewalt DH, Sheffield E, Sparagana SP, Delgado MR, Roach ES. Renal lesion growth in children with tuberous sclerosis complex. J Urol 1998;160(01):141–145
- 52 Patel U, Simpson E, Kingswood JC, Saggar-Malik AK. Tuberose sclerosis complex: analysis of growth rates aids differentiation of renal cell carcinoma from atypical or minimal-fat-containing angiomyolipoma. Clin Radiol 2005;60(06):665–673, discussion 663–664
- 53 Smith HC, Watson GH, Patel RG, Super M. Cardiac rhabdomyomata in tuberous sclerosis: their course and diagnostic value. Arch Dis Child 1989;64(02):196–200
- 54 Wallace G, Smith HC, Watson GH, Rimmer S, D'Souza SW. Tuberous sclerosis presenting with fetal and neonatal cardiac tumours. Arch Dis Child 1990;65(4 Spec No):377–379
- 55 Webb DW, Thomas RD, Osborne JP. Cardiac rhabdomyomas and their association with tuberous sclerosis. Arch Dis Child 1993;68 (03):367–370
- 56 DiMario FJ Jr, Diana D, Leopold H, Chameides L. Evolution of cardiac rhabdomyoma in tuberous sclerosis complex. Clin Pediatr (Phila) 1996;35(12):615–619