

 $\bigcirc \bigcirc \bigcirc$

Progressive encephalopathy due to chronic exposure to lead

Encefalopatia progressiva por exposição crônica ao chumbo

Bárbara Cristina Vieira de Aquino¹ Agábio Diógenes Pessoa Neto¹ Agábio Diógenes Pessoa Neto¹ Agábio Diógenes Pessoa Neto¹ Mariana Galvão de Lima Martins Freire² Emanuela Coriolano Fidelix¹ Paulo Santiago de Morais Brito¹ Manuel Moreira Neto² Rodrigo Alencar e Silva¹ Clécio de Oliveira Godeiro Junior¹

¹Hospital Universitário Onofre Lopes, Departamento de Neurologia, Natal RN, Brazil.

² Hospital Universitário Onofre Lopes, Departamento de Radiologia, Natal RN, Brazil.

Arq. Neuropsiquiatr. 2022;80(10):1079-1080.

A 70-year-old man reported a 2-year history of progressive gait imbalance and cognitive decline (memory, executive functions, and language impairment). A physical examination revealed spastic ataxia without peripheral involvement. The patient worked with car battery solutions for 40 years, until 13 years ago.¹ He had several hospitalizations due to acute lead poisoning, with levels of lead in the blood and urinary delta-aminolevulinic acid of 162,8 g/dl and 20 mg/U (normal: up to 40 g/dl and 4,5 mg/U) respectively). Recent brain neuroimages showed typical findings of saturnism (**-Figure 1**),² with normal bone profile blood tests. Therefore, chronic lead poisoning should be remembered as an environmental cause of leukoencephalopathy.^{2–5}

Authors' Contributions

Address for correspondence Bárbara C. V. de Aquino

(e-mail: barbaracvdeaquino@gmail.com).

BCVA, MGLMF: conception and organization of the research project, writing of the first draft; ADPN, ECF: execution of the research project, writing of the first draft; PSMB: conception of the research project, review, and critique; MMN: organization of the research project, review, and critique; RAS, COGJ: conception and organization of the research project, review, and critique.

Conflict of Interest

The authors have no conflict of interests to declare.

received January 27, 2022 accepted May 1, 2022 DOI https://doi.org/ 10.1055/s-0042-1758393. ISSN 0004-282X. © 2022. Academia Brasileira de Neurologia. All rights reserved. This is an open access article published by Thieme under the terms of the Creative Commons Attribution 4.0 International License, permitting copying and reproduction so long as the original work is given appropriate credit (https://creativecommons.org/licenses/by/4.0/). Thieme Revinter Publicações Ltda., Rua do Matoso 170, Rio de Janeiro, RJ, CEP 20270-135, Brazil

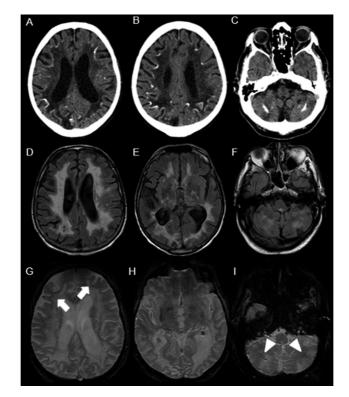

Figure 1 Axial non-contrast computed tomography (CT) scan of the brain showing diffuse hypodensity in the deep white matter of both cerebral hemispheres with cerebellar and cerebral subcortical calcifications (A-C). Axial T2/fluid-attenuated inversion recovery (FLAIR) magnetic resonance imaging (MRI) scan showing confluent hypersignal in the periventricular, subcortical, and deep white matter of both cerebral hemispheres (D), the thalamus (E), and the cerebellar hemispheres (F), with hypointense areas involving the basal ganglia (E). Axial gradient echo (GRE) T2-weighted magnetic resonance imaging (MRI) scan showing subcortical white matter (G: arrows) with either microbleeds or mineralization in the basal ganglia (H) and cerebellar hemispheres (I: arrowheads).

References

- 1 Landrigan PJ, Todd AC. Lead poisoning. West J Med 1994;161(02): 153–159
- 2 Reyes PF, Gonzalez CF, Zalewska MK, Besarab A. Intracranial calcification in adults with chronic lead exposure. AJR Am J Roentgenol 1986;146(02):267–270
- ³ Mani J, Chaudhary N, Kanjalkar M, Shah PU. Cerebellar ataxia due to lead encephalopathy in an adult. J Neurol Neurosurg Psychiatry 1998;65(05):797–798
- 4 Manto M. Toxic agents causing cerebellar ataxias. Handb Clin Neurol 2012;103:201–213
- 5 Shih RA, Glass TA, Bandeen-Roche K, et al. Environmental lead exposure and cognitive function in community-dwelling older adults. Neurology 2006;67(09):1556–1562