

Intracavitary Right Coronary Artery: An Incidental Finding with Potential Implications for Invasive Cardiac Procedures

Sara Cristina da Silva Borges,¹[©] Catarina Isabel Ribeiro Carvalho,¹ Miguel Eduardo Teixeira Moz Gonçalves,¹ Ana Isabel Santos Baptista,¹ José Ilídio Moreira^{1®}

Departamento de Cardiologia, Centro Hospitalar de Trás os Montes e Alto Douro,¹ Vila Real – Portugal

A 66-year-old man with a history of palpitations suggestive of paroxysmal supraventricular tachycardia was referred for CT angiography (CTA) for exertional dyspnea etiology investigation. ECG-gated cardiac CT was performed using the 64-slices dual-source Somatom Go Scanner.

CTA showed the normal origin of the right and left main coronary arteries, and there was no evidence of obstructive coronary artery disease. The proximal right coronary artery (RCA) had a normal epicardial course, but mid-RCA was noted to penetrate the right atrial wall for a 30 mm course within the right atrium, exiting to its usual course in the posterior atrioventricular groove, as demonstrated via the multiplanar reconstruction CT images at maximum intensity projection (Figure 1) as well as 3-dimensional reconstructions (Figure 2).

Coronary artery anomalies (CAAs) are defined as a group of congenital disorders characterized by an abnormal origin or course of one of the main coronary arteries, with an incidence ranging from 1% to 5.6%.¹ Known variants of a coronary artery trajectory can be broadly classified in intramural, intracavitary and aerial courses.

Myocardial bridging is a presence of an intramural course and is most commonly recognized in the middle segment of the left anterior descending (LAD). The most recent studies based on CTA data report a prevalence as high as 30%. On the other hand, the Intracavitary coronary artery is a rare isolated anatomic variation with two described variants – an intracavitary course within the distal left anterior descending artery into the right ventricle and an intracavitary course in mid to distal RCA into the right atrium. The latter is more common, with an estimated prevalence of 0.36%,² and is increasingly recognized given the widespread use of advanced cardiac imaging. CTA is well recognized as the gold standard technique for the evaluation of congenital coronary anomalies as it provides

Keywords

Cardiovascular Abnormalities; Coronary Vessel Anomalies; Coronary Angiography/methods; Tomography X-Ray Computed/methods; Anomalous Intracaitary /diagnosis.

Mailing Address: Sara Cristina da Silva Borges • Departamento de Cardiologia, Centro Hospitalar de Trás os Montes e Alto Douro – Avenida da Noruega, 5000-508, Vila Real – Portugal E-mail: saracs.borges@gmail.com Manuscript received September 23, 2021, revised manuscript December 01, 2021, accepted January 26, 2022

DOI: https://doi.org/10.36660/abc.20210819

the benefits of non-invasive high-quality imaging, low dose radiation exposure and offers a detailed anatomic characterization of origin and course of coronary arteries and its relationship with the surrounding structures.²

While usually clinically benign and probably unrelated to our patient's symptoms, this variant may result in a higher risk of RCA inadvertent damage during catheter manipulation in the right atrium.²⁻⁴

In conclusion, identifying and describing this anomaly provides crucial information to the interventional cardiologist or surgeon and should be promptly highlighted in order to prevent complications.⁵

Author Contributions

Conception and design of the research: Borges SCS, Carvalho CIR, Gonçalves METM, Baptista AIS; Acquisition of data and Analysis and interpretation of the data: Borges SCS, Gonçalves METM, Baptista AIS; Writing of the manuscript: Borges SCS, Carvalho CIR; Critical revision of the manuscript for intellectual contente: Gonçalves METM, Baptista AIS, Moreira JI.

Potential Conflict of Interest

No potential conflict of interest relevant to this article was reported.

Sources of Funding

There were no external funding sources for this study.

Study Association

This study is not associated with any thesis or dissertation work.

Image

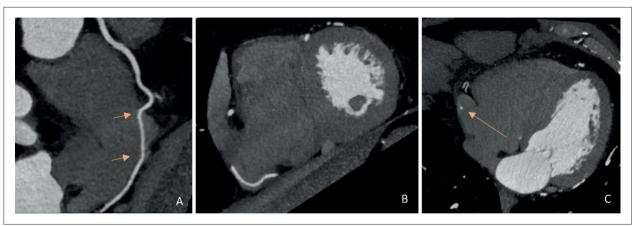

Figure 1 – Panel A) Curved multiplanar image showing the intra-atrial course of right coronary artery (RCA) (arrow); Panel B) maximum intensity projection image showing the intra-atrial location of the RCA; Panel C) Axial CT image of the intra-atrial course of RCA (arrow).

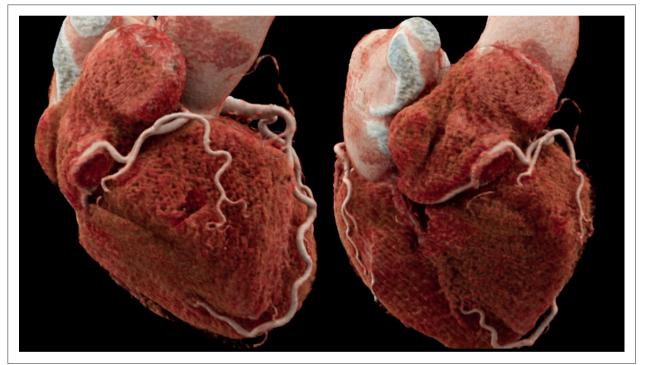

Figure 2 - CT coronary angiography 3D image shows the proximal RCA's normal epicardial course and its entry through the right atrial wall.

References

- Konen E, Goitein O, Sternik L, Eshet Y, Shemesh J, Di Segni E. The prevalence and anatomical patterns of intramuscular coronary arteries. J Am Coll Cardiol 2007;49:587–93. doi: 10.1016/j.jacc.2006.09.039
- 2. Buckley CM, Rosamond T, Hegde SR, Wetzel L. The intracavitary coronary artery: a rare anomaly with implications for invasive cardiac procedures demonstration by coronary computed tomography angiography. J Am Coll Cardiol. 2017; 69(Supplement 11):1437.
- Sherif Gouda, Jane Caldwell, Thanjavur Bragadeesh, Anomalous intraatrial right coronary artery and atrial flutter ablation, EP Europace, 2021;23(12):2019. Doi: 10.1093/europace/euab151
- Krishnan B, Cross C, Dykoski R, Benditt DG, Mbai M, McFalls E, et al. Intra-Atrial Right Coronary Artery and its Ablation Implications. JACC Clin Electrophysiol. 2017 Sep;3(9):1037-45. DOI: 10.1016/j. jacep.2017.02.025.
- Zalamea RM, Entrikin DW, Wannenburg T, Carr JJ. Anomalous intracavitary right coronary artery shown by cardiac CT: a potential hazard to be aware of before various interventions. J Cardiovasc Comput Tomogr. 2009 Jan-Feb;3(1):57-61. doi: 10.1016/j.jcct.2008.11.001



This is an open-access article distributed under the terms of the Creative Commons Attribution License