

Value of ¹⁸F-FDG PET/CT in the Diagnosis and Assessment of Response to Treatment of Lupus Myocarditis

Alvaro M. Perazzo, 1,2,3,4,5 Larissa G. F. Andrade, 3,4 Leonardo G. A. Venancio, 3,4 Pedro Alves da Cruz Gouveia,^{2,6} Mariana Feitosa Ramalho Galvão,^{2,6} Esdras M. Lins,^{3,4,7} Fernando Moraes Neto,^{3,4,5} Simone Cristina Soares Brandão^{3,4,8}

Divisão de Cirurgia Cardiovascular do Pronto-Socorro Cardiológico de Pernambuco - PROCAPE, 1 Recife, PE – Brazil Universidade de Pernambuco - UPE,2 Recife, PE - Brazil

Departamento de Cirurgia - Universidade Federal de Pernambuco - UFPE,3 Recife, PE - Brazil

Programa de Pós-Graduação em Cirurgia da Universidade Federal de Pernambuco - UFPE, 4 Recife, PE - Brazil

Disciplina de Cirurgia Cardio-Torácica, Universidade Federal de Pernambuco - UFPE,5 Recife, PE – Brazil

Departamento de Clínica Médica do Hospital Universitário Oswaldo Cruz, 6 Recife, PE - Brazil

Departamento de Cirurgia Vascular, Universidade Federal de Pernambuco - UFPE,7 Recife, PE – Brazil

Departamento de Medicina Nuclear, Universidade Federal de Pernambuco - UFPE,8 Recife, PE – Brazil

Systemic Lupus Erythematosus (SLE) is an autoimmune disease with a wide spectrum of clinical manifestations. The cardiovascular system has relevant clinical importance among the affected organs because it is associated with higher mortality in these patients. The heart can be affected in any structure, and lupus myocarditis is a major diagnostic challenge in clinical practice.1

Non-invasive tests such as electrocardiograms and echocardiograms are not sensitive or specific enough for this diagnosis. Cardiac magnetic resonance imaging (CMR) is the preferred imaging modality for diagnosing myocarditis, but it has contraindications, such as patients with metallic implants or using gadolinium in chronic kidney disease.

Despite being considered the gold standard, myocardial biopsy has the great disadvantage of being an invasive procedure with inherent risks.² Thus, diagnostic alternatives with greater sensitivity, specificity, and less risk to the patient have been studied. The use of positron emission tomography associated with computed tomography with fluorodeoxyglucose (18F-FDG PET/CT) emerges as a new imaging method for evaluating inflammatory processes in rheumatologic diseases, including SLE.3,4 18F-FDG PET/ CT combines the technique of nuclear medicine with computed tomography imaging.

Although the myocardium can capture glucose as an energy substrate, in the investigation of cardiac

Keywords

Lupus Erythematosus, Systemic/complications; Lupus Myocarditis; Diagnostic, Imaging; Tomography Computed Emission Positrons Tomography/methods; Immunosupressive Agents/therapeutic use.

Simone Cristina Soares Brandão •

Programa de Pós-Graduação em Cirurgia da Universidade Federal de Pernambuco, UFPE - Av. Prof. Moraes Rego, S/N, Cidade Universitaria, Recife, PE- Brazil

E-mail: simone.brandao@ufpe.br

Manuscript received June 13, 2021, revised manuscript October 10, 2021, accepted December 08, 2021

DOI: https://doi.org/10.36660/abc.20210523

inflammatory processes, the preparation with fasting of at least 12 hours, a low-carbohydrate diet, fat and use of heparin 15 minutes before injection of ¹⁸F-FDG suppresses physiological glucose uptake by cardiomyocytes. Thus, if we visualize cardiac uptake of 18F-FDG, uptake by inflammatory cells is inferred since they do not suffer interference in glucose uptake with this preparation.5 Few studies associate ¹⁸F-FDG PET/CT with the diagnosis and follow-up of lupus myocarditis.3,4 The image of this case is of a female patient, 16 years old, hospitalized with persistent fever, significant weight loss, cough, edema, and menstrual delay. She initiated research for several infectious diseases, including tuberculous pericarditis and autoimmune diseases. Among the tests performed, the transthoracic echocardiogram showed a biventricular deficit, pulmonary arterial hypertension, and severe mitral regurgitation. It was decided to perform 18F-FDG PET/CT during the diagnostic investigation due to renal dysfunction. After performing this examination, which showed a marked and diffuse cardiac hyperuptake of FDG (Figure 1), the possibility of lupus myocarditis was raised, which was later confirmed by serological tests, given the entire clinical context. The patient was treated with immunosuppressants (Methylprednisolone and mycophenolate mofetil), and after 2 months, the exam was repeated, showing complete regression of myocardial uptake (Figure 2). Considering the clinical case in question and a literature review, it is suggested that the use of 18F-FDG PET/CT may be useful and promising in the diagnosis and follow-up of patients with lupus myocarditis.

Author Contributions

Conception and design of the research: Perazzo AM, Andrade LGF, Venancio LGA; Acquisition of data: Perazzo AM, Venancio LGA, Brandão SCS, Gouveia PAC, Galvão MFR; Analysis and interpretation of the data: Perazzo AM, Andrade LGF, Lins EM, Brandão SCS, Neto FM; Writing of the manuscript: Perazzo AM, Andrade LGF, Venancio LGA, Brandão SCS; Critical revision of the manuscript for intellectual contente:Perazzo AM, Andrade LGF, Venancio LGA, Lins EM, Brandão SCS, Neto FM, Gouveia PAC, Galvão MFR.

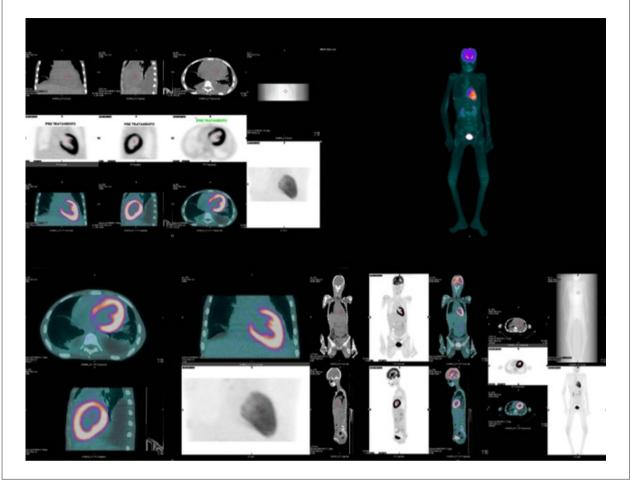

Figure 1 - 18F-FDG PET/CT in pre-treatment lupus myocarditis: There is intense diffuse uptake of 18F-FDG in the left ventricle, suggesting myocarditis.

Potential Conflict of Interest

No potential conflict of interest relevant to this article was reported.

Sources of Funding

There were no external funding sources for this study.

Study Association

This study is not associated with any thesis or dissertation

Ethics approval and consent to participate

This article does not contain any studies with human participants or animals performed by any of the authors.

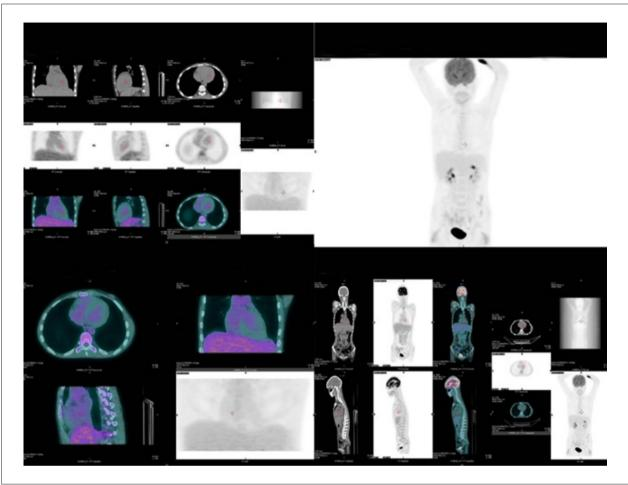

Figure 2 – 18F-FDG PET-CT in post-treatment lupus myocarditis: Complete regression of uptake is observed after 2 months of immunosuppressant treatment.

References

- 1. Doria A, Laccarino L, Sarzi-Puttini P, Atzeni F, Turriel M, Petri M. Cardiac involvement in systemic lupus erythematosus. Lupus. 2005;14(9):683-6. doi: 10.1191/0961203305lu2200oa.
- Cooper LT. Myocarditis. N Engl J Med. 2009;360(15):1526-38. doi: 10.1056/NEJMra0800028.
- 3. Alchammas J, Al-Faham Z, Roumayah Y, Wong OCY. The evaluation of lupus myocarditis with 13N-Ammonia and 18F-FDG PET. J Nucl Med Technol. 2016;44(3):210-1. doi: 10.2967/jnmt.115.165639.
- Perel-Winkler A, Bokhari S, Perez-Recio T, Zartoshti A, Askanase A, Geraldino-Pardilla A. Myocarditis in systemic lupus erythematosus diagnosed by 18 F-fluorodeoxyglucose positron emission tomography. Lupus Sci Med. 2018; 5(1):e000265. doi: 10.1136/lupus-2018-000265.
- $Al\mbox{-}Fahan\,Z, Jole palem\,P, Wong\,CO.\, The\,evaluation\, of\, cardiac\, sarcoidos is\, with$ 18F-FDG PET scan. J Nucl Med Technol. 2016; 44(2):92-3. DOI: 10.2967/ jnmt.115.158857



This is an open-access article distributed under the terms of the Creative Commons Attribution License