An unusual cause of new-onset ascites and apparent severe acute kidney injury

Uma causa incomum de ascite de início recente e lesão renal aguda grave aparente

Dear Editor.

We present the case of a 77-year-old man admitted to the emergency department with acute abdominal pain. He had a medical history of metabolic syndrome, diabetes mellitus, generalized atherosclerotic disease, stage 2 chronic kidney disease (eGFR CKD-EPI 61 mL/min/1.73 m², Cr 1.4 mg/dL), and a past medical history of high-grade non-invasive papillary urothelial cancer submitted to transurethral resection two years ago and local chemotherapy with mitomycin C. He was on surveillance with regular cystoscopies without evidence of relapse. He had a bladder with normal capacity and focal areas of fibrosis.

Four days earlier, he suffered an acute pain in the low abdomen without a precipitating event. Since then, he had been feeling unwell and complaining of decreased urinary output. On admission, he had discomfort in the low abdomen with no other signs or symptoms including evidence of hepatic or cardiac disease. His physical examination was normal aside from mild increase in abdominal girth with diffuse discomfort but without evidence of peritoneal irritation. Lab work was positive for elevated serum creatinine of 7.8 mg/dL and serum urea of 165 mg/dL. Surprisingly, he had a serum cystatin C of 1.41 mg/dL, potassium of 5.2 mEq/L, and bicarbonate HCO₂ of 22 mM. His hepatic profile and pro-BNP level were normal. Abdominal ultrasound and non-contrast CT scan (Figure 1) showed moderate amount of free ascites and no evidence of hepatic abnormalities. Renal ultrasound excluded hydrone-

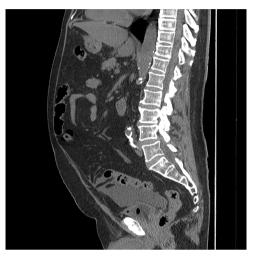

Figure 1. Non-contrast CT-scan with intraperitoneal fluid compatible with ascites.

phrosis. His bladder was moderately full. Paracentesis was performed and a transparent pale yellow fluid with elevated creatinine (ascites to serum ratio of 2:1) and potassium values (ascites to serum ratio of 4:1) were diagnostic of urinoma (Table 1 - analytical workup and evolution).

Urinomas are urinary collections, usually related to trauma or surgical complications. Patients with bladder fragility are also at increased risk. The pathophysiology behind the analytical alterations in this case relates to the peritoneal capacity for absorption of creatinine and urea and for metabolization of cystatin C by the kidney tubules (which explains why increased serum creatinine and normal cystatin C levels were observed). Cystatin C is a low molecular weight protein produced by all nucleated cells and filtered but not reabsorbed by the glomerulus. However, it is metabolized in the tubules. It is usually used as an alternative marker of kidney function as it is believed to have a relatively constant rate of production and is not affected

۲

Authors

João Oliveira¹ Miquel Costa² Joana Freitas¹ Inês Sala¹ Sofia Santos¹ António Cabrita¹

¹Universitário do Porto, Centro Hospitalar, Departamento de Nefrologia, Porto, Portugal. ²Unidade Local Saúde Alto Minho, Departamento de Medicina Interna, Viana do Castelo, Portugal.

Submitted on: 01/22/2022. Approved on: 05/02/2022. Published on: 06/27/2022.

Correspondence to:

João Oliveira. E-mail: joaooliveira.nefrologia@chporto. min-saude.pt

DOI: https://doi.org/10.1590/2175-8239-JBN-2022-0011en

TABLE 1 ANALYTICAL WORKUP AND EVOLUTION AT BASELINE, ADMISSION, 1 WEEK EVOLUTION, AND POST-NEPHRECTOMY, URETER AND PARTIAL BLADDER EXCISION

URETER AN	ND PARTIAL BLADDER						
			Admission	At 24h	At	1 week	After
		prior			48h	later	surgery
Hematology	4 00 44 00 40 40 4		10.0				
WBC	4.00 - 11.00 x10^3/µL		10.3				
Hemoglobin	13 - 17 g/dL		12.6				
Platelets	150 - 400 x10^3/µL		400				
Blood Chemistry	07 10	1 4	70	4.55	0.00	1.00	0
Creatinine	0.7 - 1.2 mg/dL	1.4	7.8	4.55	2.03	1.36	2
Urea	10 - 50 mg/dL	46	165	134	78	49	43
Cystatin C	0.62 – 1.11 mg/L	1.33	1.41				
Glomerular filtration (Larsson)	> 90 mL/min	54	50				
Total bilirubin	0.20 - 1.00 mg/dL		0.24				
Aspartate aminotransferase Alanine aminotransferase	10 - 34 U/L a 37°		19 18				
			51				
Alkaline phosphatase	40 - 129 U/L a 37°						
Gama-glutamil transferase			63				
Lactate dehydrogenase	135 - 225 U/L a 37°		132				
Pro-BNP	0 - 125 pg/mL		46.5				
Albumin	3.4 - 4.8 g/dL		4.32				
Bicarbonate	22 - 26 mmol/L		21.8	107	4.40	21.4	100
Sodium	135 - 145 mmol/L		136	137	140	133	138
Potassium	3.50 - 5.00 mmol/L		5.27	5.01	4.73	4.3	4.23
Chloride	95 - 105 mmol/L		104	105	106	103	101
Reactive C protein	0.0 - 5.0 mg/L		14.72				
Urine							
Color	Yellow		Yellow				
Appearance	Clear		Clear				
рН	4.8 - 7.4		5				
Relative density	1.015 - 1.025		1.019				
Leukocyte esterase	Leu/µL		25				
Protein	mg/dL	30	15				
Nitrites	Negative		Negative				
Glucose	0 - 15 mg/dL		0				
Bilirubin	0.0 - 0.2 mg/dL		0				
Hemoglobin	0.00 - 0.01 mg/dL		0.06				
Urine sediment							
WBC	0 - 2/HPF		10 to 25				
RBC	0 - 2/HPF		2 to 5				
Squamous cells	0 - 5/Field 100 X		5 to 10				
Casts	0 - 0/Field 100 X		0 to 2				
Protein-to-creatinine ratio	0.015 - 0.068 g/g crea	0.171	0.015				
Urine microbiology	Sterile		Sterile				
Peritoneal fluid							
рН	6.8 - 7.6			8			
Density	1.010 - 1.030			1.013			
Lactate dehydrogenase	U/L			53			
Glucose	mg/dL			94			
Protein	0.30 - 4.10 g/dL			1.57			
Albumin	g/dL			1.16			
Creatinine	mg/dL			9.49			
Potassium	mmol/L			20.07			
Cytology							
RBC	0 - 100000 cell/µL			200			
WBC	0 - 500 cell/µL			290 (mononuclear predominance)			
Other cells	Cell/µL			85			
Peritoneal microbiology	Sterile			Sterile			

by changes in diet, gender, age, or muscle mass¹⁻⁵. If the patient had presented to the emergency department on the first day of symptoms, the ascites to serum creatinine and potassium ratios would have been much higher (diluting effect). If the patient really had severe acute kidney injury with oliguria for four days, alterations in acid-base and serum electrolytes would be expected. In this case, the kidneys were functioning properly, but urine was being diverted into the abdomen. The risk associated with urinoma formation is the development of chemical peritonitis. The definite diagnosis is established by bladder CT scan (with urethral contrast), cystoscopy or intraoperative evaluation. Initial priorities include removal of renal/bladder obstruction (if present), antibiotic prophylaxis, and stopping urine leakage. The approach to repairing a bladder injury depends on the site, type, and extent of the injury⁶. Although rare, similar cases have been reported¹⁻⁴.

The patient presented a gradual improvement of kidney function with conservative management and was discharged with a bladder catheter (Table 1).

At consultation, urinary cytology was unremarkable, and cystoscopy did not detect a bladder leak. A CT-scan with systemic contrast identified a left kidney nodule with contrast uptake suggestive of advanced urothelial cancer. He was submitted to laparoscopic nephrectomy, urethrectomy, and partial bladder excision. At that moment, a bladder leak was identified and corrected. The patient had a bladder with fibrotic changes (scarring) and focal loss of elasticity, secondary to bladder cancer and respective treatment. We believe this was the cause of the urinoma.

AUTHORS' CONTRIBUTION

JO, MC, JF and IS were involved in the care and treatment of the patient. JO was also responsible for writing and submitting the manuscript. SS and AC were responsible for supervision of care and submission of manuscript.

CONFLICT OF INTEREST

The authors report no conflict of interests.

REFERENCES

- Schreuder MF, Swinkels DW, Kortmann BB, Cornelissen EA, Bökenkamp A. Discrepant results of serum creatinine and cystatin C as a clue to urine leakage after renal transplantation. Transplantation. 2009 Aug;88(4):596-7. DOI: https://doi. org/10.1097/TP.0b013e3181b15c84
- Delaney MP, Stevens PE, Al Hasani M, Stowe HJ, Judge C, Lamb EJ. Relationship of serum cystatin C to peritoneal and renal clearance measures in peritoneal dialysis: a cross-sectional study. Am J Kidney Dis. 2008 Feb;51(2):278-84. DOI: https:// doi.org/10.1053/j.ajkd.2007.08.018
- Van Roij KG, Van der Horst HJ, Hubeek I, Van Wijk JA, Bökenkamp A. Discrepant results of serum creatinine and cystatin C in a urological patient. Clin Chem. 2017 Apr;63(4):812-4. DOI: https://doi.org/10.1373/clinchem.2016.261925
- Saro-Nunez L, Aufderheide A, Baskharoun S, Perlman A. Utility of cystatin C in the setting of urinoma. Ann Clin Lab Sci. 2018 Jul;48(4):496-500.
- Knight EL, Verhave JC, Spiegelman D, Hillege HL, Zeeuw D, Curhan GC, et al. Factors influencing serum cystatin C levels other than renal function and the impact on renal function measurement. Kidney Int. 2004 Apr;65(4):1416-21. DOI: https://doi.org/10.1111/j.1523-1755.2004.00517.x
- Corriere Junior JN, Sandler CM. Management of the ruptured bladder: seven years of experience with 111 cases. J Trauma. 1986 Sep;26(9):830-3. DOI: https://doi.org/10.1097/00005373-198609000-00009