RAPID COMMUNICATIONS

https://doi.org/10.1590/1806-9282.67.01.20210223

First case of extracorporeal membrane oxygenation in cardiorespiratory arrest in an emergency room in Brasil: a possible reality?

Alexandre Soeiro¹* ^(b), Tatiana Leal¹ ^(b), Leonardo de Paula¹ ^(b), Rony Lage¹ ^(b), Priscila Goldstein¹ ^(b), Thiago Scudeler¹ ^(b), Gustavo Boros¹ ^(b), Fábio Pedreira¹ ^(b), Thiago Pereira¹ ^(b), Thatiane Polastri¹ ^(b), Armando Furtado¹ ^(b), Pedro Santana¹ ^(b), Davi Tenório¹ ^(b), Cristiano Dantas¹ ^(b), Filomena Galas¹ ^(b), Samuel Steffen¹ ^(b), Carlos Carvalho¹ ^(b), Roberto Kalil Filho¹ ^(b), Paulo Soares¹ ^(b)

SUMMARY

The extracorporeal membrane oxygenation (ECMO) is a procedure that has been used for a long time in reference centers worldwide. Its fundamental precept is to serve as a bridge to a definitive treatment in patients with severe, but potentially reversible, clinical conditions. Despite this, its use in cardiopulmonary arrest (ECPR) is still a matter of debate, especially when indicated in the emergency department. There is not yet a sufficient level of evidence to support its routine use. In Brasil, the procedure stopped being considered an experimental technique by the Federal Council of Medicine only in 2017. The objective of the present case is to share the pioneering spirit of a Brazilian reference center with ECPR in the emergency room and to discuss the future challenges of the ECMO technique. KEYWORDS: Extracorporeal Membrane Oxygenation. Death, sudden. Emergencies.

INTRODUCTION

Extracorporeal membrane oxygenation (ECMO) is a procedure that has been used for a long time in reference centers worldwide. Its fundamental precept is to serve as a bridge for definitive treatment in patients with severe, but potentially reversible, clinical conditions¹. Despite this, its use in cardiorespiratory arrest (ECPR) is still a matter of debate, especially when indicated in the emergency department. There is no sufficient level of evidence to support its routine use yet². In Brasil, the procedure became no longer considered an experimental technique by the Federal Council of Medicine only in 2017³.

ECMO indications are basically restricted to four situations:

- 1. refractory hypoxemic respiratory failure;
- 2. refractory hypercapnic respiratory failure;
- 3. cardiogenic shock and;
- 4. cardiorespiratory arrest³.

The latter, as it is the most urgent situation, is the one that needs well established protocols and a well trained team the most.

The main determinants of the success of cardiopulmonary bypass in cases of cardiopulmonary arrest are the technical quality and the time to start cardiopulmonary resuscitation maneuvers, which should not exceed five minutes. Outside of these conditions, so far, there is no data to prove the benefit of the technique⁴.

The objective of the present text is to share the pioneering spirit of a Brazilian reference center with ECPR in the emergency room and to discuss the future challenges of this technique.

CASE REPORT

A 47 year old man was brought to the emergency unit by co-workers, reporting severe chest pain and tightness, radiated to his left arm for one hour. Upon admission, he was taken immediately

¹Instituto do Coração, Faculdade de Medicina da Universidade de São Paulo – São Paulo (SP), Brasil. *Corresponding author: alexandre.soeiro@bol.com.br

Conflicts of interest: the authors declare there is no conflicts of interest. Funding: none. Received on March 11, 2021. Accepted on March 14, 2021. to the emergency room. He was confused, agitated, his blood pressure was 70x40 mmHg, heart rate of 68 bpm, with thin pulses, poorly perfused, capillary filling time of 7 seconds, respiratory rate of 30 irpm and saturation of 78% in room air, with presence of pulmonary rales to the apex bilaterally. An electrocardiogram was performed, and it showed ST segment elevation of the extensive anterior wall (Figure 1). The patient progressed rapidly, with worsening of the breathing pattern and decreased level of consciousness, with orotracheal intubation and initiation of intravenous vasoactive drugs (dobutamine and norepinephrine) indicated. However, about 10 minutes later, he evolved to cardiorespiratory arrest in pulseless electrical activity. Cardiopulmonary resuscitation (CPR) was started immediately. After 15 minutes of resuscitation, with no return to spontaneous circulation, it was decided to indicate venoarterial ECMO. The surgical team was called and attended the emergency room. During chest compressions, antisepsis was performed and sterile fields were placed in the right femoral region, followed by incision in the inguinal region and exposure of the femoral vessels, heparinization, puncture under direct vision and progression of arterial and venous cannulas using the open Seldinger technique (Figure 2). Afterwards, the cannulas were fixed and connected to the circuit, and ECMO was started, with a total time of 50 minutes of CPR.

At that moment, chest compressions were interrupted and the patient was referred to hemodynamics for cardiac catheterization. Incoming laboratory tests showed arterial lactate of 212 mg/dL and troponin greater than 25000 mg/dL. Cineangiocoronariography did not identify obstructive lesions, showing only slowed flow in all arteries. Bedside echocardiogram showed significant ventricular dysfunction (ejection fraction of 30%), with diffuse hypokinesia, more pronounced in the apical region, in addition to moderate right ventricular dysfunction. Also in the hemodynamics room, an intra-aortic balloon was passed through the left femoral artery, maintained in 1:1 programming. In order to prevent lower limb ischemia, a perfusor was placed in the right posterior tibial artery (Figure 3) and, for the left ventricular decompression strategy, a pulmonary artery catheter was also implanted. The patient evolved with the need for increasing doses of vasoactive drugs, with adrenaline and methylene blue associated with refractory cardiogenic shock, evolving to death approximately 24 hours after admission.

AUTHORS' CONTRIBUTION

AS: Data Curation, Writing – Original Draft. TL: Data Curation.
LP: Data Curation. RL: Data Curation. PG: Data Curation,
Investigation. TS: Data Curation. GB: Conceptualization. FP:
Investigation. TP: Data Curation. TP: Visualization. AF: Data
Curation. PS: Data Curation. DT: Investigation. CD: Data
Curation. FG: Investigation, Validation. SS: Supervision. CC:
Supervision. RKF: Supervision. PRS: Writing – Original Draft.

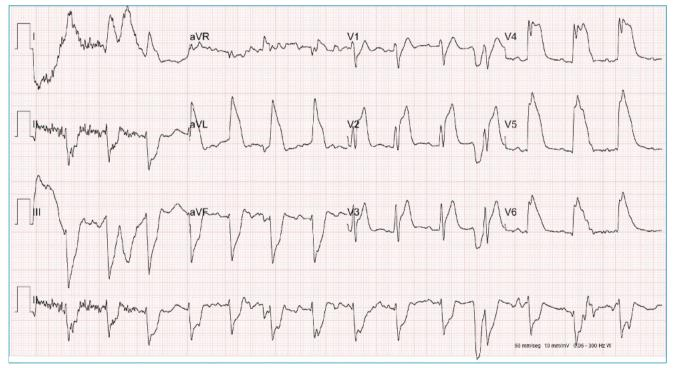

Figure 1. Electrocardiogram of admission showing ST segment elevation in V2-V6.

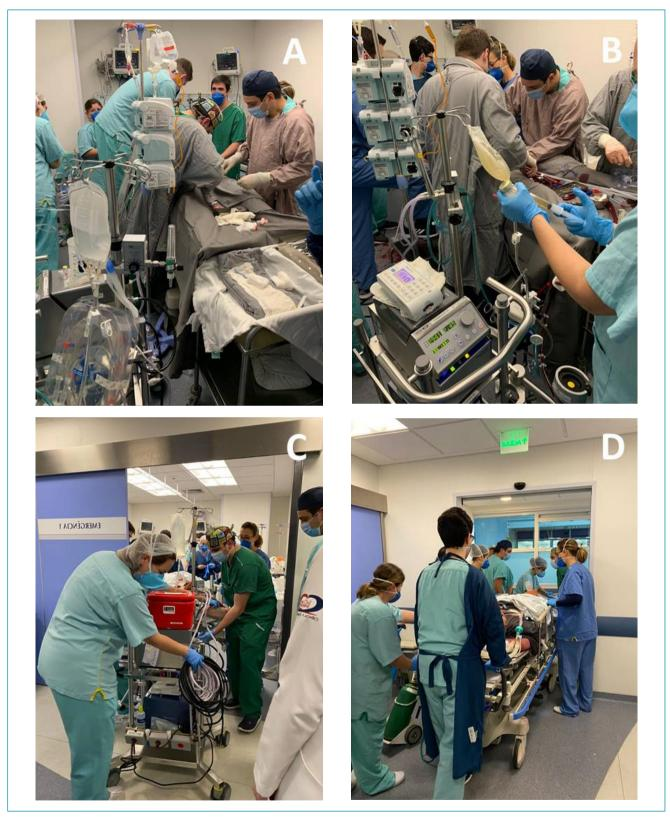

Figure 2. (A) Medical team performing cardiopulmonary resuscitation during femoral dissection and cannulation of venoarterial extracorporeal membrane oxygenation under direct view inside the emergency room; (B) End of cannulation, interruption of chest compressions and cannula fixation; (C) Preparation of the patient in extracorporeal membrane oxygenation for transport to the hemodynamics sector; (D) Patient being effectively taken for cardiac catheterization using venoarterial extracorporeal membrane oxygenation.

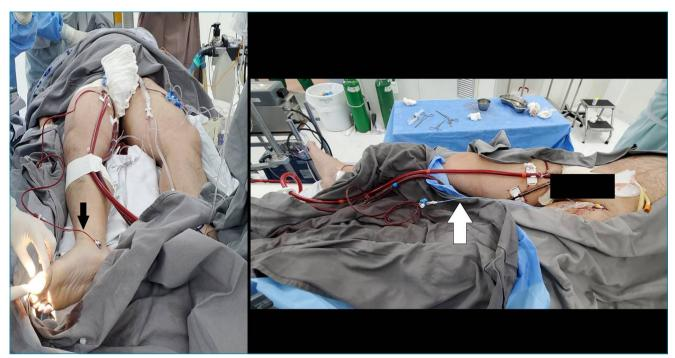

Figure 3. Perfusor (black arrow) connecting extracorporeal membrane oxygenation arterial cannula outlet to posterior tibial artery and pulmonary artery catheter (white arrow) connected to extracorporeal membrane oxygenation circuit.

REFERENCES

- Guglin M, Zucker MJ, Bazan VM, Bozkurt B, El Banayosy A, Estep JD, et al. Venoarterial ECMO for adults: JACC scientific expert panel. J Am Coll Cardiol. 2019;73(6):698-716. https:// doi.org/10.1016/j.jacc.2018.11.038
- Panchal AR, Berg KM, Hirsch KG, Kudenchuk PJ, Rios MD, Cabañas JG, et al2019 American Heart Association Focused Update on Advanced Cardiovascular Life Support: Use of Advanced Airways, Vasopressors, and Extracorporeal Cardiopulmonary Resuscitation During Cardiac Arrest: An Update to the American Heart Association Guidelines for Cardiopulmonary Resuscitation and Emergency Cardiovascular Care. Circulation. 2019;140(24):e881-94. https://doi.org/10.1161/CIR.00000000000732
- Chaves RCF, Rabello Filho R, Timenetsky KT, Moreira FT, Vilanova LCDS, Bravim BA, et al. Extracorporeal membrane oxygenation: a literature review. Rev Bras Ter Intensiva. 2019;31(3):410-24. https://doi.org/10.5935/0103-507X.20190063
- Rajan S, Wissenberg M, Folke F, Hansen SM, Gerds TA, Kragholm K, et al. Association of bystander cardiopulmonary resuscitation and survival according to ambulance response times after out-of-hospital cardiac arrest. Circulation 2016;134(25):2095-104. https://doi.org/10.1161/ CIRCULATIONAHA.116.024400

