An ancient examination in the face of a modern pandemic: systematic review of major clinicopathological autopsy findings

Miguel Augusto Martins Pereira^{1*}, Lucas Natã Lessa e Silva², Matheus Pires de Almeida Lessa², Jéssica Cunha², Ana Caroline Siquara de Souza³, Luciana Pantaleão³

INTRODUCTION

Autopsy consists of the examination of a corpse to determine the time and cause of death, as well as to evaluate any disease or injury that may have been present. Initially, autopsies functioned primarily as an anatomical analysis, but in the eighteenth century, they have taken on an investigative function through the study of pathological findings¹.

Due to new imaging methods, the reluctance of families, and new regulations, the performance of autopsy examinations started to decline in the 1980's. However, autopsies still play an important role in learning and reducing the rate of diagnostic errors². Autopsies are fundamental to modern medicine, as in the evaluation of clinical procedures and medical education. Furthermore, in view of the recent circumstances of the coronavirus disease 2019 (COVID-19) pandemic, they are gaining more prominence for the purposes of studying this disease responsible for great socioeconomic and world health damage, whose pathophysiology is still poorly understood³.

Thus, the purpose of this review was to clarify the role of autopsy in the context of the COVID-19 pandemic, as well as to present the main findings in autopsy examination of patients diagnosed with COVID-19.

METHODS

This review was conducted by two independent researchers, using the SciELO, PubMed, LiLacs, and Scopus databases. The following descriptors were chosen: "Coronavirus," "SARS-CoV-2," and "Autopsy." The filters used were as follows: Language English; article type: Classical Article, Clinical Study, Journal Article, Multicenter Study; within the past 1 year; and in English or Portuguese. Inclusion criteria were as follows: articles containing information on findings in autopsy examination of patients with a confirmed diagnosis of COVID-19. Exclusion criteria were as follows: articles not published in English or Portuguese; review articles, case report studies, and case series.

The selection occurred in three stages (Figure 1). First, studies were identified from the PubMed search string ((((Covid-19[Title/Abstract])) OR (Sars-Cov-2[Title/Abstract])) AND (Autopsy[Title/Abstract])) AND (English[Language])); and in Scopus, -(-TITLE-ABS-KEY-(-covid-19) -OR -TITLE-ABS-KEY (sars-cov-2) AND TITLE-ABS-KEY (autopsy)) -AND.- DOCTYPE (-ar -) -AND. PUBYEAR. -> 2018. -AND. -(-LIMIT-TO- (-LANGUAGE -, - "English"-) -). In the second stage, articles were excluded according to the type of study and language. In the last stage, the titles and abstracts of the remaining studies were read and those with nonconsistent themes were excluded. Finally, the remaining studies were included in this review (Figure 2).

DISCUSSION

Autopsy in the history of medicine

In prehistoric times, Inuit and Australian Aborigines studied mammalian anatomy by hunting large animals. However, it was noted in Greece history that autopsy was initiated to be applied in the medical sciences. This legacy was almost lost during the Middle Ages due to positions contrary to autopsies¹.

*Corresponding author: mappereira@icloud.com

Conflicts of interest: the authors declare there is no conflicts of interest. Funding: none.

¹Universidade Federal Fluminense, Fundação de Amparo à Pesquisa do Estado do Rio de Janeiro - Niterói (RJ), Brazil.

²Universidade Federal Fluminense - Niterói (RJ), Brazil.

³Universidade Federal Fluminense, Departamento de Patologia - Niterói (RJ), Brazil.

Received on March 15, 2021. Accepted on April 27, 2021.

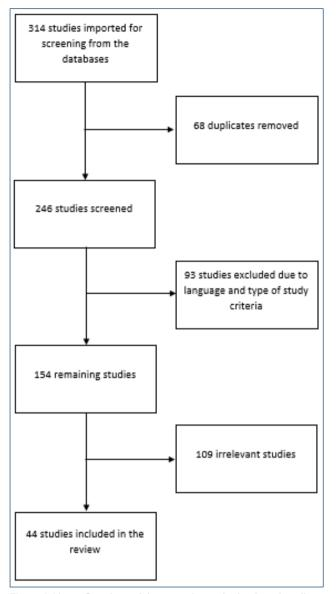

Figure 1. Linear flowchart of the screening and selection of studies.

The educational and scientific changes that occurred with the industrial revolution led to the appearance of dissecting rooms in most large hospitals, where anatomopathology was introduced as the basis for diagnosis and nosology. The performance of autopsies increased considerably when Cabot proved that they could detect misdiagnoses and the Flexner Report criticized the state of medical education in the United States. However, the occurrence of autopsies decreased again from the 1980's^{1.2}.

In contemporary times, many medical specialties are related to autopsy, such as forensic medicine and cardiology. In addition, autopsy has developed into several specialties, such as radiological, microbiological, and molecular autopsy².

The role of autopsy in COVID-19

Respiratory changes

Severe acute respiratory syndrome coronavirus 2 (SARS-CoV-2) infection in the respiratory tract is caused by the surface protein S, which binds to angiotensin-converting enzyme 2 (ACE2), expressed in cells of the nasal epithelium and in large quantities in type 2 pneumocytes in the lower respiratory tract. Through immunohistochemical examination, the presence of ACE2 was confirmed in alveolar cells damaged by SARS-CoV-2 infection⁴.

At the macroscopic level, several studies have described congested and heavy lungs, with their surface exhibiting pleuritis and a distinctive irregular mosaic pattern of pale areas alternating with purplish and dark hypercapillary areas, which are slightly protuberant, such that the pattern is visible on the cut surfaces^{3,5-9}. In addition, the lung tissue is both firm and friable.

Microscopy frequently indicates the presence of diffuse alveolar damage, both exudative and proliferative, which is a nonspecific finding. There is also alveolar inflammation, with the presence of hyaline membranes, hyperplasia of type 2 pneumocytes, microvascular thromboembolism, capillary congestion, interstitial edema, intra-alveolar fibrin deposition, interstitial fibroblasts, and squamous metaplasia in the more advanced cases^{5,6}. According to Fox et al., the inflammatory infiltrate was composed of a mixture of CD4+ and CD8+ T lymphocytes, located predominantly in the interstitium and around the bronchioles and blood vessels⁹.

Borczuk et al. verified the presence of focal white spots on the mucosa of the upper and middle airways, hyperemic pharyngeal mucosa, and mixed inflammatory infiltrate, predominantly lymphocytic, with the presence of fibrin and ulcerations. However, they highlighted that there was no significant evidence correlating these findings with intubation and bacterial or fungal pneumonia⁵.

Cardiovascular alterations

In some autopsies, the presence of elevated cardiac enzymes (troponin T and/or B-type natriuretic propeptide amino terminal fraction) was observed. The increase in troponin three days before the death of some patients corroborates a possible association between troponin elevation and mortality. This increase may have several causes, such as thrombosis of the microvasculature and cardiac veins⁹⁻¹¹.

A significant finding was right ventricular dilatation from elevated brain natriuretic peptide, resulting from pulmonary hypertension due to damage generated in the pulmonary vessels by the disease^{9,10}.

Figure 2. Main Systemic findings of autopsy studies.

Amendments	Microscopic Findings	Macroscopic Findings	Authors
Respiratory/lungs	Histopathology: Diffuse alveolar damage, with hyaline membranes; necrosis of alveolar lining cells; pulmonary fibrosis from diffuse alveolar damage; interstitial fibrosis; desquamation of alveolar cells; microvascular thromboembolism; thrombosis of pulmonary vessels with microangiopathy; severe endothelial injury; capillary congestion; interstitial edema; extensive granulocytic infiltrates with lymphocytes, macrophages, and monocytes; hyperplasia of type 2 pneumocytes with cytomegaly and large nuclei; bacterial pneumonia associated with SARS-CoV-2 infection Immunohistochemistry: Lymphocytic mononuclear infiltrates with predominance of CD4 ⁺ over CD8 ⁺ cells; presence of ECA2 and TMPRSS2 in the affected alveolar cells; increased expression of Ki-67; CD68+ macrophages mainly in the pulmonary interstitium; CD60+ giant cells	Pneumonia; pulmonary congestion and enlarged, heavy lungs; firm parenchymal edema; pleuritis; venous thrombosis; pulmonary embolism; superficial pleuritis; hemorrhagic foci; pulmonary hemorrhage	Witchamann et al. (5) Fox et al. (13) Schaefer et al. (36) Borczuk et al. (9) Kommoss et al. (16) Rapikiewicz (17) Lax et al. (28) Bösmüller et al. (23) Hanley et. al (31) Youd et al. (14) Elsoukkary et al. (24) Grosse et al. (18) Skok et al. (33) Valdivia-Mazeyra et al. (26) Wang et al. (21) Li et al. (35) Damiani et al. (7) Remmelink et al. (19) Nunes-Duarte-Neto et al. (32) Tian et al. (20) Yang et al. (34) Ackermann et al. (10) Edler et al. (11)
Respiratory/trachea and bronchial source	Histopathology: mucosal ulcers with mixed inflammatory infiltrate of neutrophils and fibrin	Mucosa with whitish areas	Borczuk et al. (9)
Cardiovascular	Hypertrophy of cardiomyocytes; interstitial fibrosis; coronary thrombosis; thrombosis of small myocardial vessels; myocarditis; pericarditis	Venous thrombosis; myocardial fibrosis; myocardial hypertrophy; cardiomegaly; coronary artery arteriosclerosis; cardiac amyloidosis	Fox et al. (13) Rapikiewicz (17) Lax et al. (28) Hanley et al. (31) Elsoukkary et al. (24) Grosse et al. (18) Wang et al. (21) Basso et al. (38) Nunes-Duarte-Neto et al. (32)
Hematological	Deep vein thrombosis; medullary hypercellularity with increased number of megakaryocytes; systemic thrombosis; splenic and lymph node autolysis; bone marrow embolism; lymphadenitis; splenic lymphoid hypoplasia; splenic pulp atrophy	Deep venous thrombosis of lower extremities; splenitis	Schaefer et al. (36) Rapikiewicz (17) Valdivia-Mazeyra et al. (26) Elsoukkary et al. (24) Grosse et al. (18) Wang et al. (21) Nunes-Duarte-Neto et al. (32) Roncati et al. (27) Brook et al. (29)
Renal	Virions in proximal tubule cells; acute tubular necrosis; benign nephrosclerosis; dilatation of peritubular capillaries; renal arteriosclerosis; interstitial inflammation; microthrombi in glomeruli		Rapikiewicz (17) Lax et al. (28) Santoriello et al. (37) Hanley et al. (31) Elsoukkary et al. (24) Grosse et al. (18) Nunes-Duarte-Neto et al. (32) Su et al. (40)
Reproductive	Thrombosis in testicles; orchitis	Prostatic vein thrombosis	Witchamann et al. (5) Nunes-Duarte-Neto et al. (32)
Hepatic	Macrovesicular steatosis; microthrombosis of sinusoidal capillaries; lymphocytic lobular infiltrates; platelet aggregates in portal veins; signs of hemophagocytosis by activation of macrophages; lobular hepatitis; hepatic fibrosis; abnormal periportal vessels; hepatomegaly	Cirrhosis; chronic passive congestion	Rapikiewicz (17) Lax et al. (28) Bösmüller et al. (23) Elsoukkary et al. (24) Wang et al. (21) Sonzogni et al. (39) Remmelink et al. (19)
Endocrinological	Pancreatitis; areas of adrenocortical necrosis; adrenal microinfarction	Pancreatitis	Hanley et al. (31)
Nervous	Cerebral hemorrhage; focal ischemic necrosis; cerebral edema and/or vascular congestion	Acute cerebral infarction; cerebral atrophy	Grosse et al. (18) Remmelink et al. (19)

Tian et al. and Grosse et al. found important cardiovascular changes, such as myocardial hypertrophy, acute myocardial infarction, focal myocardial fibrosis, and coronary atherosclerosis, which may be related to preexisting diseases. Also, we observed lymphocytic inflammatory infiltrate, although not significant, associated with damage to cardiomyocytes, with no evidence of viral myocarditis and no characteristics of viral cytopathic effect observed. These changes, therefore, may be secondary or related to underlying diseases⁹⁻¹³.

As the polymerase chain reaction only detects the residual viral genome, it is unknown whether viral particles in the cardiac cells correspond to active viral replication or a previous infection without clinical relevance¹². In contrast, there are other potential mechanisms of myocardial injury, such as severe respiratory infection with hypoxia, sepsis, systemic inflammation, pulmonary thrombosis and thromboembolism, cardiac adrenergic hyperstimulation during cytokine release syndrome, and myocarditis^{11,13}.

A numerically significant finding of COVID-19-positive individuals was massive cardiac amyloidosis, assuming that these patients died from cardiac decompensation¹⁴.

There are indications that fulminant myocarditis can occur in SARS-CoV-2 infection, likely contributing to the morbidity of COVID-19. However, there are cases of "acute cardiac injury" in patients that do not necessarily translate into myocarditis or acute myocardial ischemia and no significant lymphocytic inflammatory infiltrates were found, highlighting the need for further studies on the cardiac impacts of SARS-CoV-2. These cardiomyopathies were also associated with metabolic disorders, such as severe metabolic and respiratory acidosis, recurrent in patients with COVID-19, which is another variable that should be analyzed in their pathogenesis⁹⁻¹³.

Megakaryocytes were also found, with higher levels in the thrombi and vascular beds, cardiac tissue, and bone marrow. The morphology of these cells suggests active platelet production. This could contribute significantly to thrombosis, which is related to multiple organ failure, severe hypoxia, and death in COVID-19 patients⁹.

Hematological alterations

Hematological alterations are closely related to the pathogenesis of COVID-19. There is evidence that the presence of microthrombi is associated with lesions present in several organs besides the lungs. Studies point out that under certain inflammatory conditions, there is an attempt to contain pathogens through the aggregation of platelets, neutrophils, and the coagulation cascade, a process called immunothrombosis. Nicolai et al. confirmed the presence of neutrophils embedded in fibrin clots in the microthrombi formed in this process, in addition to the existence of an increased number of thrombi containing granulocytes in autopsies of COVID-19 patients when compared with the lungs of patients who died of nonpulmonary diseases¹⁵. Elevation in fibrin degradation product (D-dimer) corroborates the association between a procoagulant state and disease severity, as does the histopathological evidence of microvascular thrombosis in the affected organs^{3,15,16}.

Several studies have demonstrated the presence of platelet-rich thrombi in the pulmonary, renal, cardiac, and hepatic microvasculature, which was also observed in the presence of megakaryocytes, bone marrow, microvasculature of the heart, and glomeruli, which was higher than usual in the lungs^{3,10,17,18}. This elevation is possibly due to the state of hypercoagulability caused by severe cases of the disease¹⁷. Thrombosis has been found in several organs at different stages of the disease course, even with complete anticoagulation treatment, suggesting its great relevance in the disease process^{10,15}.

In macroscopic analysis of the lymph nodes, an increase in their structure was noted, with lymphocyte depletion and the absence of germinal centers²⁰. The splenic white pulp was atrophied due to lymphocyte depletion^{20,21}. Brook et al. also observed an increase in the red pulp and the presence of irregular necrosis in the spleen or large areas of infarction, which they related to be possibly due to shock²¹.

Renal changes

SARS-CoV-2 viral RNA at high titers was detected in the kidneys of some patients who died from COVID-19³. On histopathological examination, renal signs of shock were found in most autopsies, such as diffuse acute tubular necrosis with enlarged tubular lumen, flattened tubular epithelium, and interstitial edema. In addition, small fibrin thrombi were found in the glomerular capillaries^{8,20,22}.

Similar to the pulmonary tissue, chronic inflammatory infiltrate was observed in areas with interstitial fibrosis and tubular atrophy. In transmission electron microscopy, podocytes with prominent activation containing several vesicles with virus-like particles in the cytoplasm were visualized, relating to SARS-CoV-2 replication^{8,10,22}. Acute tubular necrosis was the main renal lesion found in autopsies, since these cells express the ACE2 receptor^{10,16,20,23}. This direct infection of renal cells was proposed as a mechanism of acute renal damage, given the characteristics of acute renal lesions found, such as extensive tubular epithelial vacuolization^{10,22}.

Other changes

The studies also evidenced other alterations. In the liver tissue, the main findings were as follows: fibrosis, steatosis, centrilobular congestion, hepatomegaly, and coagulative necrosis mainly around the central veins, a condition associated with lobular hepatitis triggered by some drugs. However, these findings could be due to the patient's past pathological history, as no specific histopathological correlation has been demonstrated for direct lesions caused by SARS-CoV-2, although viral particles have been detected¹³. These events are due to mechanisms such as cytokine storm, hypoxia, hypovolemia, and aggravation of chronic lesions of preexisting conditions. Dominic et al. speculated that ischemic liver lesions may indicate the presence of hepatic vascular thrombosis^{14,16,20}.

In the central nervous system, a mild inflammatory infiltrate of T lymphocytes was observed around the vessels, and ischemic alterations were also found in neurons of the cortex and white matter. Moderate to intense activation of microglia was observed as the most prominent pathological feature^{11,14,16}.

Digestive and pancreatic alterations were rarely noted. However, mild lymphocytic inflammatory infiltrate was observed in the digestive system and hemorrhagic pancreatitis^{11,23}.

In the seminiferous tubules, especially in the Sertoli cells, vacuolization and cytoplasmic rarefaction were observed¹⁹. Another alteration found was the loss and desquamation of the intratubular cells in the lumens of the seminiferous tubules. Edema and inflammatory lymphocytic infiltrates were found in the interstitium.

REFERENCES

- Gulczyński J, Izycka-Swieszewska E, Grzybiak M. Short history of the autopsy. Part I. From prehistory to the middle of the 16th century. Pol J Pathol. 2009;60(3):109-14. PMID: 20069503
- Gulczyński J, lżycka-Świeszewska E, Grzybiak M. Short history of the autopsy: Part II. From the second half of the 16th century to contemporary times. Pol J Pathol. 2010;61(3):169-75. PMID: 21225501
- 3. Wichmann D, Sperhake J-P, Lütgehetmann M, Steurer S, Edler C, Heinemann A, et al. Autopsy findings and venous thromboembolism in patients with COVID-19: a prospective cohort study. Ann Intern Med. 2020;173(4):268-77. https://doi.org/10.7326/M20-2003
- Damiani S, Fiorentino M, De Palma A, Foschini MP, Lazzarotto T, Gabrielli L, et al. Pathological post-mortem findings in lungs infected with SARS-CoV-2. J Pathol. 2020;253(1):31-40. https:// doi.org/10.1002/path.5549
- Borczuk AC, Salvatore SP, Seshan SV, Patel SS, Bussel JB, Mostyka M, et al. COVID-19 pulmonary pathology: a multi-institutional autopsy cohort from Italy and New York City. Mod Pathol. 2020;33(11):2156-68. https://doi.org/10.1038/s41379-020-00661-1
- Ackermann M, Verleden SE, Kuehnel M, Haverich A, Welte T, Laenger F, et al. Pulmonary vascular endothelialitis, thrombosis, and angiogenesis in Covid-19. N Engl J Med. 2020;383(2):120-8. https://doi.org/10.1056/NEJMoa2015432
- Edler C, Schröder AS, Aepfelbacher M, Fitzek A, Heinemann A, Heinrich F, et al. Dying with SARS-CoV-2 infection-an autopsy study of the first consecutive 80 cases in Hamburg, Germany. Int J Legal Med. 2020;134(4):1-10. https://doi.org/10.1007/s00414-020-02317-w

CONCLUSIONS

Autopsy plays an enormous role in the study of the pathogenesis of COVID-19 and contributes to the design of therapeutic plans as well as to the prognostic definition. There are still many limitations in the existing studies, both in relation to design and sample size. Thus, this review represents a stimulus for future studies that confirm the relationship between the infection by COVID-19 and possible systemic findings. We also highlighted the association between thrombotic events evidenced in various studies and infection by SARS-CoV-2, which is consistent with the published literature.

AUTHORS' CONTRIBUTIONS

MAMP: Conceptualization, Methodology, Project administration, Supervision, Writing – original draft, Writing – review & editing. LNLS: Supervision, Investigation, Data curation, Writing – original draft, Writing – review & editing. ACSS: Supervision, Writing – review & editing. LP: Supervision, Writing – review & editing. JC: Investigation, Data curation. MPAL: Writing – original draft.

- Menter T, Haslbauer JD, Nienhold R, Savic S, Hopfer H, Deigendesch N, et al. Postmortem examination of COVID-19 patients reveals diffuse alveolar damage with severe capillary congestion and variegated findings in lungs and other organs suggesting vascular dysfunction. Histopathology. 2020;77(2):198-209. https://doi. org/10.1111/his.14134
- Fox SE, Akmatbekov A, Harbert JL, Li G, Quincy Brown J, Vander Heide RS. Pulmonary and cardiac pathology in African American patients with COVID-19: an autopsy series from New Orleans. Lancet Respir Med. 2020;8(7):681-6. https://doi.org/10.1016/ S2213-2600(20)30243-5
- Rapkiewicz AV, Mai X, Carsons SE, Pittaluga S, Kleiner DE, Berger JS, et al. Megakaryocytes and platelet-fibrin thrombi characterize multi-organ thrombosis at autopsy in COVID-19: a case series. EClinicalMedicine. 2020;24:100434. https://doi.org/10.1016/j. eclinm.2020.100434
- Grosse C, Grosse A, Salzer HJF, Dünser MW, Motz R, Langer R. Analysis of cardiopulmonary findings in COVID-19 fatalities: high incidence of pulmonary artery thrombi and acute suppurative bronchopneumonia. Cardiovasc Pathol. 2020;49:107263. https:// doi.org/10.1016/j.carpath.2020.107263
- **12.** Remmelink M, De Mendonça R, D'Haene N, De Clercq S, Verocq C, Lebrun L, et al. Unspecific post-mortem findings despite multiorgan viral spread in COVID-19 patients. Crit Care. 2020;24(1):495. https://doi.org/10.1186/s13054-020-03218-5
- **13.** Tian S, Xiong Y, Liu H, Niu L, Guo J, Liao M, et al. Pathological study of the 2019 novel coronavirus disease (COVID-19) through postmortem core biopsies. Mod Pathol. 2020;33(6):1007-14. https://doi.org/10.1038/s41379-020-0536-x

- Wang XX, Shao C, Huang XJ, Sun L, Meng LJ, Liu H, et al. Histopathological features of multiorgan percutaneous tissue core biopsy in patients with COVID-19. J Clin Pathol. 2021;74(8):522-7. https://doi. org/10.1136/jclinpath-2020-206623. Available from: https://jcp. bmj.com/content/early/2020/08/25/jclinpath-2020-206623
- **15.** Nicolai L, Leunig A, Brambs S, Kaiser R, Weinberger T, Weigand M, et al. Immunothrombotic dysregulation in COVID-19 pneumonia is associated with respiratory failure and coagulopathy. Circulation. 2020;142(12):1176-89. https://doi.org/10.1161/CIRCULATIONAHA.120.048488
- Elsoukkary SS, Mostyka M, Dillard A, Berman DR, Ma LX, Chadburn A, et al. Autopsy findings in 32 patients with COVID-19: a singleinstitution experience. Pathobiology. 2020;88(1):1-13. https:// doi.org/10.1159/000511325
- Valdivia-Mazeyra MF, Salas C, Nieves-Alonso JM, Martín-Fragueiro L, Bárcena C, Muñoz-Hernández P, et al. Increased number of pulmonary megakaryocytes in COVID-19 patients with diffuse alveolar damage: an autopsy study with clinical correlation and review of the literature. Virchows Arch. 2020;478(3):1-10. https:// doi.org/10.1007/s00428-020-02926-1
- **18.** Roncati L, Ligabue G, Nasillo V, Lusenti B, Gennari W, Fabbiani L, et al. A proof of evidence supporting abnormal immunothrombosis in severe COVID-19: naked megakaryocyte nuclei increase in the bone marrow and lungs of critically ill patients. Platelets. 2020;31(8):1085-9. https://doi.org/10.1080/09537104.2020.1810224

- 19. Nunes Duarte-Neto A, de Almeida Monteiro RA, da Silva LFF, Malheiros DMAC, de Oliveira EP, Theodoro-Filho J, et al. Pulmonary and systemic involvement of COVID-19 assessed by ultrasoundguided minimally invasive autopsy. Histopathology. 2020;77(2):186-97. https://doi.org/10.1111/his.14160
- Lax SF, Skok K, Zechner P, Kessler HH, Kaufmann N, Koelblinger C, et al. Pulmonary arterial thrombosis in COVID-19 with fatal outcome: results from a prospective, single-center, clinicopathologic case series. Ann Intern Med. 2020;173(5):350-61. https://doi. org/10.7326/M20-2566
- Brook OR, Piper KG, Mercado NB, Gebre MS, Barouch DH, Busman-Sahay K, et al. Feasibility and safety of ultrasound-guided minimally invasive autopsy in COVID-19 patients. Abdom Radiol (NY). 2020;46(3):1-9. https://doi.org/10.1007/s00261-020-02753-7
- 22. Bradley BT, Maioli H, Johnston R, Chaudhry I, Fink SL, Xu H, et al. Histopathology and ultrastructural findings of fatal COVID-19 infections in Washington State: a case series. Lancet. 2020;396(10247):320-32. https://doi.org/10.1016/S0140-6736(20)31305-2
- 23. Hanley B, Naresh KN, Roufosse C, Nicholson AG, Weir J, Cooke GS, et al. Histopathological findings and viral tropism in UK patients with severe fatal COVID-19: a post-mortem study. Lancet Microbe. 2020;1(6):e245-53. https://doi.org/10.1016/S2666-5247(20)30115-4

