Medical Journal

- Eduardo Toledo de Aguiar
- Alex Lederman
- Patrícia Matsunaga

Ring-stripping retrograde common carotid endarterectomy: case report

Hospital Sírio-Libanês and Disciplina de Cirurgia Vascular, Departamento de Cirurgia, Universidade de São Paulo, São Paulo, Brazil

ABSTRACT

CONTEXT: Total occlusion of the common carotid is rare and the indications and techniques for surgical treatment are still a matter of controversy.

OBJECTIVE: To demonstrate the feasibility of retrograde common carotid endarterectomy.

DESIGN: Retrospective case report study.

SETTING: Tertiary care private hospital.

PARTICIPANTS: Three patients underwent ring-stripping retrograde common carotid endarterectomy. Their ages were 81, 68 and 65 years. All were hypertensive with generalized atherosclerosis, two had diabetes mellitus, and one had undergone coronary artery bypass some years earlier and had non-dialytic chronic renal insufficiency. Symptoms of brain ischemia were present in two patients. All patients had total occlusion of the common carotid, extending from the origin to the bifurcation and localized in the right common carotid in two cases. In two cases the internal carotid artery was also occluded.

MAIN MEASUREMENTS: Postoperative early mortality and stroke rate, and the medium and longterm endarterectomy patency.

RESULTS: There were no deaths. One patient had a transient ischemic attack. All endarterectomies were patent after eight months, four years and seven years of follow-up.

conclusion: There is low mortality, and the procedure can be done through only one cervical incision. Tandem lesions of the carotid arteries can be treated together. It is suitable for long total occlusions of the common carotid, and longterm potency.

KEY WORDS: Carotid artery. Arteries. Endarterectomy. Atherosclerosis. Cerebrovascular disease.

Total occlusion of the common carotid artery is an important cause of brain ischemia, but it is not as frequent as carotid bifurcation stenosis. Moore et al. (1967) found it in 5% of their patients. In our own much smaller experience we have found similar rates: out of 65 patients operated on consecutively for cerebral ischemia, there were three with common carotid occlusion, representing 4.6% (Figure 1).²

Surgical treatment for occlusive disease of the supra-aortic trunk is not done very often. There is controversy about access: trans-thoracic or extra-thoracic and, in the last few decades, endovascular treatment has been preferred in certain cases.³⁻⁵

Our purpose was to report on three cases that demonstrate the feasibility of ring-stripping retrograde common carotid endarterectomy.

CASE REPORT

Case 1: G.S.S., an 81-year-old female patient who was diabetic, hypertensive and a non-smoker, presented critical ischemia of the right lower limb with gangrene of the extremity of the foot. Popliteal and distal pulses were absent from both lower limbs. The right carotid pulse was absent and a bruit was heard at the level of the left carotid bifurcation. Arteriography revealed total obstruction of the right common carotid, but the right carotid bifurcation was not adequately seen. There was 60% stenosis at the left internal carotid origin and bilateral femorotibial obstruction with only the peroneal artery as a run-off on the right limb. Exploration of the right carotid bifurcation, common carotid endarterectomy and femoral-peroneal bypass were scheduled to be done at same time. The indication for exploration of the right carotid artery bifurcation was based on the premise that, if right internal carotid artery flow could be restored, the risk of brain ischemia after femorotibial reconstruction would be lower: there were no cerebral ischemic symptoms.

On November 19, 1992, she underwent surgery. Surgical exploration of the carotid bifurcation revealed total occlusion of the internal and common carotid arteries. The endarterectomy of the external carotid origin was performed via an arteriotomy at the carotid bulb and, using the same cleavage plane, the ring-stripper was introduced back up through the common carotid artery until it reached the brachiocephalic trunk (Figure 2). At this point, resistance to the passage of the ringstripper decreased abruptly, as the core was spilled out through the arteriotomy by means of the blood flow. The ring was introduced again to deal with any debris, and the arteriotomy was sutured. The pulse was restored to the external and common carotid arteries. This operation was followed by a femoral-peroneal bypass, but the saphenous vein was not long enough and a superficial femoral endarterectomy was done in association with the superficial femoral-peroneal bypass.

This restoration occluded on the following day and thigh amputation was performed eight days later. On the second postoperative day, the patient presented a transient ischemic attack, characterized by left hemiparesis that regressed totally. The patient refused left carotid endarterectomy after recovering, and was discharged from hospital. After a seven-year

follow-up the patient is doing well and has not had any stroke or transient ischemic attack. A duplex-scan has shown some irregularities on the right common carotid artery, but without any significant stenosis.

Case 2: A.T.B., a 65-year-old male patient, was hypertensive, non-diabetic and a smoker. He was a businessman taken off his duties due to memory loss and disorientation. The physical examination revealed absence of the left temporal and common carotid pulses. All other pulses were normal. There was bruit at the level of the right carotid bifurcation. Computerized tomography of the brain revealed multiple ischemic lesions in both hemispheres and arteriography showed total occlusion of the left common carotid artery and 80% stenosis of the right internal carotid artery. The left carotid bifurcation was not adequately seen.

He was operated on November 17, 1993. Exploration of the left carotid bifurcation revealed totally occluded internal and common carotid arteries and severe stenosis of the left external carotid artery origin. As described above, the arteriotomy at the carotid bulb allowed endarterectomy of the external carotid artery to be performed, and the introduction of the ring-stripper back up through the common carotid until the resistance decreased and the core spilled out. After suturing the arteriotomy, pulsatile blood flow was restored in the left common and external carotid arteries.

One week later, right carotid bifurcation endarterectomy was done in the normal manner. The patient was discharged from hospital on the 5th postoperative day after this second operation with no complications. He was followed up for four years, until April 1997, by which time he had partially returned to his professional activities. The duplex-scan that was performed showed some irregularities on both carotid arteries, but with no significant stenosis.

Case 3: A.J.D. was a 68-year-old diabetic and hypertensive patient, who eight years earlier had undergone a coronary artery bypass. At that time, he quit his smoking habit and had manifestations of leprosy, which were cured. From that time onwards, he suffered from non-dialytic renal insufficiency. The symptoms reported were one episode of left hemiparesis that lasted for 20 minutes and disappeared completely one-and-a-half months before coming to us, and an episode of loss of consciousness that led him to a car crash 15 days before coming to us. He also complained of right-eye vision blurring. The temporal and right carotid pulses were not palpable, nor were the dorsalis pedis and posterior tibial on the right lower limb. An ischemic lesion in the right brain hemisphere was detected by computerized tomography. A duplex-scan revealed obstruction of the right common carotid, with pervious internal and external carotid arteries. Angiotomography confirmed the duplex-scan findings.

On February 25, 2001, the patient underwent retrograde common carotid endarterectomy using the ring-stripper. After exploration of the right carotid bifurcation, the internal and external carotid arteries were found to be patent. The common carotid artery was totally occluded and there was an atheroma plaque at the internal carotid artery origin. Endarterectomy of the carotid bifurcation and common carotid artery was performed as described earlier.

The patient was discharged from hospital after 24 hours with no complications. All symptoms have disappeared except for a sensation of dizziness that occurs episodically. Control duplex-scans have revealed full-length dilatation (1.5 cm) of the common carotid artery and 50% to 70% stenosis at its origin. The patient continues under observation.

DISCUSSION

Obstructive disease of the common carotid artery is not often seen. Its incidence

Figure 1. Site of common carotid obstructions. Right eqmmon carotid - 2 cases. Left common carotid - 1 case.

varies from 1% to 5%.6 Controversy still remains with regard to the indications and techniques for surgical treatment.

The symptoms of brain ischemia may be caused by two factors: hemodynamic changes and embolism. Hemodynamic factors may be dominant, with brain and eye hypoperfusion being responsible for transient ischemic attacks or infarcts in both the carotid and vertebrobasilar regions. Embolic events may occur even when there is total common carotid occlusion.

Some surgeons believe that occlusions originate at the end of thrombosed segments of common carotid artery at the carotid bifurcation or at the end of the internal carotid artery at the circle of Willis.7 Moore et al. (1967) stated that total occlusion of the common carotid artery originates from atheroma plaque located at one of the following four points: 1. the origin of the common carotid; 2. the innominate artery or aortic arch; 3. the middle segment of the common carotid (between the origin and the bifurcation); or 4. immediately before the bifurcation and origin of the internal and external carotid arteries. Moore et al. (1967) also found the most frequent lesions provoking total occlusion of the common carotid to be those located at the bifurcation, with thrombosis progressing as far as the common carotid origin at the innominate artery or aortic arch.

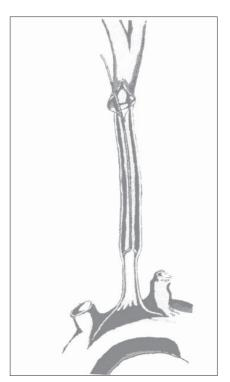

Figure 2. Ring-stripping retrograde common carotid endarterectomy technique.

Atheroma plaques located at the origin of the common carotid artery rarely progress to total occlusion.1 Frequently, the atherosclerotic lesions on supra-aortic trunks are multiple. Vogt et al. (1982) studied brachiocephalic arterial reconstruction in 97 patients and found that 57 of them had multiple stenoses greater than 50%.8 The extent and multiple locations of atheroma plaques and obstructions cause the symptoms to be varied and related both to the carotid and vertebro-basilar regions. In such patients, atherosclerotic disease is very often generalized, with coronary artery disease found in 45% and peripheral arterial obstructive disease (PAOD) in 27%. Hypertension is also present in 50% of such patients.^{2,7}

All the patients presented here were hypertensive and had diffuse atherosclerotic disease compromising the coronary and peripheral arteries. One patient had diabetes mellitus. All had atheroma plaques at the carotid bifurcation, in continuity with total occlusion of the common carotid artery. Typical symptoms of extracranial arterial obstructive disease occurred in case 3, and the ischemic brain lesion uncovered by the CT scan was ipsilateral to common carotid obstruction. The patient in case 2 presented symptoms of dementia, but the CT scan revealed multiple ischemic lesions in both brain hemispheres, and so it is possible that the symptoms were ischemic in origin, especially because of the patient's improvement after surgical therapy. In case 1, the indication was prevention of stroke in a patient undergoing major surgery: this is absolutely a doubtful indication. Restorative surgery of supra-aortic trunks has been indicated in symptomatic patients. 10-12

Vessel patency distal to arterial occlusion (runoff vessels) is important for surgical planning. Arteriography of aortic arch catheterization sometimes fails to demonstrate runoff. In earlier days, the patency of internal or external carotid arteries or both was only revealed upon surgical exploration, as happened in cases 1 and 2. More recently, colored duplex-scan and angiotomography have enabled surgeons to identify distal runoff, as happened in case 3.8

Total occlusion of the common carotid artery is frequently associated with internal

carotid occlusion, leaving only the external carotid artery patent. The importance of this artery as the origin of collateral circulation to the brain has already been emphasized. ¹³⁻¹⁵ AbuRhama et al. (1998), when studying the natural history of total occlusion of the bilateral internal carotid in a group of patients, showed that after surgical brain revascularization patients presented long-term mortality and stroke rates that were lower than for those treated conservatively. Most of them had their blood flow restored through the external carotid artery. ¹⁶

The three patients presented here illustrate this fact quite well. Two of them only had the external carotid artery as a distal runoff. Lamberth (1983) demonstrated the importance of restoring blood flow to the external carotid artery, especially when there are multiple supra-aortic trunk obstructions.¹⁷

Many techniques for surgical treatment of obstructive disease of the common carotid have been proposed. The mortality resulting from aorto-carotid bypasses done through sternotomy or thoracotomy used to be as high as 20%, but has fallen to 6% or less nowadays.3,18 Thirty-four patients were operated on consecutively for aorto-carotid and/or subclavian bypasses with no mortality, between 1985 and 1990, in the Vascular Surgery Service of the University of São Paulo Medical School's Clinical Hospital. 19 Although mortality has fallen remarkably, the transthoracic repair of supra-aortic arteries is followed by high morbidity related to thoracic drainage and the multiple cervical incisions needed to complete the procedure, which implies a long postoperative stay in hospital. Extra-thoracic reconstruction has led to lower mortality and morbidity. Its high long-term patency rate and capacity for alleviating symptoms has made subclavian-carotid bypass the treatment of choice for common carotid obstructions.^{4,20} But even with these good results, a problem still remains: the multiple incisions needed for performing this bypass. Endovascular therapy offers the opportunity to treat such patients without any incision. An early success rate of 92.3% has been reported among these patients, and there are surgeons who are combining carotid bifurcation endarterectomy with intraoperative dilation of proximal common carotid stenosis to treat these lesions in tandem. 9.21 The endovascular technique has a limitation: not infrequently, the guide wire will not cross stenosing or total occlusive lesions, especially when these are long and compromise the whole length of the common carotid, as in the cases described here.

Retrograde ring-stripping common carotid endarterectomy, as introduced by Moore, Blaisdell and Hall in 1967 and described in this paper, is an alternative for cases similar to those reported here, i.e. atherosclerotic obstruction of the full length of the common carotid artery. It is important for surgeons to practice ring endarterectomies in other regions like the abdominal aorta or the femoral or iliac arteries, so that they know exactly what resistance is offered by subintimal tissue.²²

There are few reports dealing with this technique, and we were only able to find 14 retrograde endarterectomies performed as described here by different surgeons. There were two deaths: one case in which saline endarterectomy was used to treat a long internal carotid artery occlusion in addition to a common carotid retrograde endarterectomy, and another patient who died two weeks after the operation because of congestive heart failure. 8,12,18 Some surgeons believe the risk of perforation or aortic dissection is high and that this technique should be banished. This does not seem to be the case, but stenosing residual plaques in the proximal common carotid have been reported, as happened in case 3.11 Moore et al. (1967) stated that this lesion rarely progresses to total obstruction.1 But it may be a source of emboli, although this has not often been reported in the literature.

In conclusion, with the results presented here and those from other services, it may be taken that the procedure can be done through only one cervical incision, and tandem lesions of the carotid arteries can be treated together. It is suitable for long total occlusions of the common carotid, and long-term patency is maintained. Bearing in mind the limitations imposed by the small sample size, it is thought that mortality is low.

REFERENCES

- Moore WS, Blaisdell W, Hall AD. Retrograde thrombectomy for chronic occlusion of the common carotid artery. Arch Surg 1967;95:664-73.
- Aguiar ET, Lederman A, Higutchi C, Schreen G. Early and late results of carotid endarterectomy: retrospective study of 70 operations. São Paulo Med J Med 2001;119:206-11.
- Berger R, Morasch MD, Kline RA Transthoracic repair of innominate and common carotid artery disease: immediate and long-term outcome for 100 consecutive surgical reconstructions.
 J Vasc Surg 1998;27:34-42.
- Owens LV, Tinsley Jr. EA, Criado E, Burnham SJ, Keagy BA. Extra-thoracic reconstruction of arterial occlusive disease involving the supra-aortic trunks. J Vasc Surg 1995;22:217-22.
- Pernes JM, Marjelle J, Auguste M, et al. Techniques endoluminales de traitement des lésions de troncs supraaortiques (a l'exception de la carotide interne). In: Techniques chirurgicales - chirurgie vasculaire. Encycl Méd Chir. Paris: Elsevier 1999;43-128:14p.
- Hass WK, Fields WS, North RR, Kricheff II, Chase NE, Bauer RB. Joint study of extracranial carotid occlusion. II: Arteriography techniques, sites and complications. JAMA 1968;201:961-8.
- Belkin M, Mackey WC, Pessin MS, Caplan LR, O'Donnel TF. Common carotid artery occlusion with patent internal and ex-

- ternal carotid arteries: Diagnosis and surgical management. J Vasc Surg 1993;17:1019-28.
- Vogt DP, Hertzer NR, O'Hara PJ, Beven EG. Brachiocephalic arterial reconstruction. Ann Surg 1982;196:541-52.
- Queral LA, Criado FJ. The treatment of focal aortic and branch lesions with Palmaz stents. J Vasc Surg 1996;23:368-75.
- Riles TS, Imparato AM, Posner MP, Eikelboom BC. Common carotid occlusion. Assessment of distal vessels. Ann Surg 1983;199:363-6.
- Kiefer E. Chirurgie des troncs supra-aortiques. In: Techniques chirurgicales - chirurgie vasculaire. Encycl Méd Chir. Paris: Elsevier 1987;43-120:16p.
- 12. Moore WS, Malone JM, Goldstone J. Extra-thoracic repair of branch occlusions of the aortic arch. Am J Surg 1976;132:249-57.
- Longo PH, Zaclis J. Anastomose entre artéria carótida externa e artéria vertebral em dois casos de trombose de artéria carótida interna. Arq Neuropsiq 1958;16:353-60.
- 14. Almeida GM, Longo PH. Anastomose carotidobasilar: persistência da artéria trigeminal primitiva (6 casos) e da primeira artéria segmentar cervical (1 caso). Rev Paul Med 1965;67:195-202.
- Zaclis J, Longo PH, Matosinho-França LC. Distribuição do contraste em angiografias cerebrais: I - Angiografias carotídeas com enchimento do tronco basilar. Arq Neuropsiq 1957;15:97-124.

- AbuRhama AF, Copeland SE. Bilateral internal carotid artery occlusion: natural history and surgical alternatives. Cardiovasc Surg 1998,6:579-83.
- Lamberth WC. External carotid endarterectomy: indications, operative technique and results. Surgery 1983;93:57-63.
- Crawford ES, DeBackey ME, Morris Jr. GC, Howell JF. Surgical treatment of occlusion of innominate, common carotid and subclavian arteries: a 10-year experience. Surgery 1969;65:17.
- Aguiar ET, Mariño JCS. Surgery of the brachiocephalic arteries. In: Anais IMAGO 94 Third International Congress of Angioradiology and Vascular Intervention, Miami, USA, September 11-15, 1994.
- Fry WR, Martin JD, Clagett GP, Fry WJ. Extra-thoracic carotid reconstruction: the subclavian-carotid artery bypass. J Vasc Surg 1992;15:83-9.
- Sidhu PS, Morgan MBF, Walters HL, Baskerville PA, Fraser SCA. Combined carotid bifurcation endarterectomy and intraoperative transluminal angioplasty of proximal common carotid artery stenosis: an alternative to extra-thoracic bypass. Clin Radiol 1998;53:444-7.
- Aguiar ET. Trombendarterectomia aortilíaco-femoral com anéis.
 Professorial thesis. Faculdade de Medicina da Universidade de São Paulo. 1999. 93p.

Publishing information

Eduardo Toledo de Aguiar, MD, PhD. Associate Professor of Vascular Surgery, Departamento de Cirurgia, Faculdade de Medicina, Universidade de São Paulo; Vascular Surgeon at the Hospital Sírio-Libanês, São Paulo, Brazil.

Alex Lederman, MD. Resident in Vascular Surgery, Departamento de Cirurgia, Faculdade de Medicina, Universidade de São Paulo, São Paulo, Brazil.

Patricia Matsunaga, MD. Resident in the Departamento de Cirurgia, Faculdade de Medicina, Universidade de São Paulo, São Paulo, Brazil.

Sources of funding: Not declared **Conflict of interest:** Not declared

Date of first submission: 5 December 2001

Last received: 7 March 2002 Accepted: 11 March 2002

Address for correspondence

Eduardo Toledo de Águiar Rua Padre João Manuel, 222 - conjunto 40 São Paulo/SP - Brasil — CEP 01411-000 Tel./Fax (+55-11) 853-3894 E-mail: etaguia@usp.br

COPYRIGHT©2002, Associação Paulista de Medicina

CONTEXTO: Obstruções da carótida comum nos três casos, localizadas na car

são pouco frequentes, e as indicações e técnicas de tratamento cirúrgico são motivo de controvérsia.

OBJETIVO: Apresentar a aplicabilidade da endarterectomia retrógrada da carótida comum com anel.

TIPO DE ESTUDO: Estudo retrospectivo de relato de casos.

LOCAL: Hospital de cuidados terciários privado da cidade de São Paulo.

PARTICIPANTES: Três doentes operados para endarterectomia retrógrada da carótida comum com anel. As idades foram 81, 68 e 65 anos, todos hipertensos com aterosclerose generalizada, dois diabéticos, um com antecedentes de revascularização do miocárdio e insuficiência renal não-dialítica. Dois apresentavam sintomas compatíveis com isquemia cerebral. As obstruções arteriais se estendiam da origem à bifurcação da carótida comum

nos três casos, localizadas na carótida direita em dois casos e acompanhadas de obstrução total da carótida interna em dois casos.

RESUMO

VARIÁVEIS ESTUDADAS: Mortalidade imediata, número de acidentes vasculares cerebrais isquêmicos imediatos e função da restauração arterial a médio e longo prazos.

RESULTADOS: Não houve óbitos, um doente apresentou ataque isquêmico transitório no período pós-operatório imediato e todas as restaurações arteriais estão pérvias após segmentos de oito meses, quatro anos e sete anos.

CONCLUSÃO: Mortalidade é baixa, pode ser feito por meio de apenas uma incisão cervical, obstruções concomitantes da bifurcação e da carótida comum podem ser tratadas simultaneamente, pode ser empregada em oclusões totais longas da carótida comum e a durabilidade é longa.

PALAVRAS-CHAVE: Artéria carótida. Artérias. Aterosclerose. Endarterectomia. Doença cérebro-vascular.