EXPERIMENTAL ENVENOMATION WITH Crotalus durissus terrificus VENOM IN DOGS TREATED WITH ANTIOPHIDIC SERUM – PART II: LABORATORY ASPECTS, ELECTROCARDIOGRAM AND HISTOPATHOLOGY

NOGUEIRA R. M. B. (1), SAKATE M. (2), SANGIORGIO F. (1), LAPOSY C. B. (3), TOSTES R. A. (4)

(1) Department of Small Animals, Medical Clinic, University of Western São Paulo, UNOESTE, Presidente Prudente, São Paulo State, Brazil; (2) Department of Small Animals, Medical Clinic, School of Veterinary Medicine and Animal Husbandry, São Paulo State University, UNESP, Botucatu, São Paulo State, Brazil; (3) Department of Clinical Pathology, UNOESTE, Presidente Prudente, São Paulo State, Brazil; (4) Department of Pathological Anatomy, UNOESTE, Presidente Prudente, São Paulo State, Brazil; (4) State, Brazil.

ABSTRACT: The present work shows laboratory aspects, electrocardiogram and histopathology results during experimental envenomation by Crotalus durissus terrificus in dogs treated with antiophidic serum. Twenty-one dogs were divided into three groups of seven animals each. Group I received 1mg/kg venom (sc); Group II received 1mg/kg venom (sc), 50mg antiophidic serum (iv) and fluid therapy including 0.9% NaCl solution (iv); and Group III received 1mg/kg venom (sc), 50mg antiophidic serum (iv) and fluid therapy including 0.9% NaCl solution containing sodium bicarbonate diluted to the dose of 4mEq/kg. Urinalysis showed brown urine, proteinuria, occult blood and myoglobinuria. Respiratory acidosis and hypotension were also observed. At the venom inoculation site, there was discreet edema, popliteal lymph node response, musculature presenting whitish areas and necrotic mvositis with myoregenerative activity. There not evidence of was electrocardiographical and biochemical alterations.

KEY WORDS: Crotalus durissus terrificus, dog, laboratory aspects, histopathology.

CONFLICTS OF INTEREST: There is no conflict.

CORRESPONDENCE TO:

ROSA MARIA BARILLI NOGUEIRA, Rua Santo Brugnoli, 249, 19025-160, Presidente Prudente, São Paulo, Brasil. Email: <u>noballi@ig.com.br.</u>

INTRODUCTION

Accidents by snakes of the genus *Crotalus* constitute the second most frequently reported accidents in Brazil, which usually show high severity (7, 8, 15). Crotalic venom is composed of the fractions crotoxin (50%), crotamine, giroxin and convulxin (6, 22, 25). It produces neurotoxic, myotoxic, nephrotoxic and hemolytic effects (2, 3, 9, 26). The neurotoxic activity of *C. durissus terrificus* venom is mainly attributed to crotoxin, the major component of this venom (10). Recently, crotoxin has been proved to cause systemic skeletal muscle injury in mice, being selective for types I and IIa fibers (11, 27). The thrombin-like enzyme is responsible for the venom coagulant activity (23).

Ophidic accidents can be classified as light, moderate and severe, and the only effective treatment to neutralize the action of crotalic venom is intravenous administration of antiophidic serum. Acute renal failure with tubular necrosis can be the main complication of a crotalic accident (18, 26).

MATERIALS AND METHODS

This experiment was approved by the Ethics Committee of University of Western São Paulo, UNOESTE, Presidente Prudente, Brazil.

Twenty-one dogs (1–4 years old, no defined breed, and 4–15kg) from the Central Kennel of UNOESTE were used in the study. Based on complete physical examination and laboratory tests, animals showing normal values were selected (17). Dogs were kept in individual stalls at the kennel of the Veterinary Hospital at UNOESTE. They received water and food *ad libitum*.

Animals were divided into three groups of seven animals each, Group I: animals inoculated with crotalic venom (1mg/kg); Group II: animals inoculated with crotalic venom (1mg/kg) and treated with antiophidic serum (50mg) and fluid therapy including 0.9% NaCl solution 6h after venom inoculation (AV); Group III: animals inoculated with crotalic venom (1mg/kg) and treated with antiophidic serum (50mg) and fluid therapy and fluid therapy including 0.9% NaCl solution containing sodium bicarbonate diluted to the dose of 4mEq/kg 6h AV.

Antiophidic serum (bothropic-crotalic) was from Vencofarma Laboratory (serum sample 001/03); each flask of 10ml serum neutralizes 10mg crotalic venom.

Lyophilized crotalic venom supplied by the Center for the Study of Venoms and Venomous Animals, CEVAP, UNESP, Brazil, was reconstituted in sterile saline solution and subcutaneously inoculated, at the dose of 1mg/kg body weight, into the lateral surface of the animals thigh; antiophidic serum was intravenously administered 6h after venom inoculation (AV).

Laboratory studies included biochemical tests for urea and creatinine, (blood samples were collected by jugular vein puncture using a 30X08mm hypodermic needle and a 10ml syringe), blood gas analysis (blood samples were collected by femoral artery puncture using a 20X5.5mm hypodermic needle and a 1ml syringe containing heparin), urinalysis (urine was collected by cystocentesis using a 25X07mm hypodermic needle and a 10ml syringe), systolic blood pressure (Doppler), histopathology and electrocardiogram.

	MO	M1	M2	M3	M4	M5
Urinalysis	Control	6h AV	24h AV	48h AV	72h AV	144h AV
Electrocardiogram	Control	6h AV	24h AB	48h AV	72h AV	144h AV
Biochemistry	Control	6h AV	48h AV	144h AV	-	-
Blood gas analysis	Control	6h AV	48h AV	144h AV	-	-
Systolic blood	Control	2h AV	6h AV	9h AV	-	-
pressure						
Histopathology	-	-	-	-	-	euthanasia
						after 144h

Table 1. Moments (M) of laboratory tests – urinalysis, electrocardiogram, serum biochemistry, blood gas analysis, systolic blood pressure and histopathology.

AV: after venom inoculation; Antiophidic serum was administered 6h after venom inoculation.

Statistical analysis

Each variable was studied by analysis of repeated measures or profiles (19) of differences between each evaluation moment and the control moment in Groups I, II and III throughout the experiment.

For variables whose results were given by scores, groups were compared at every moment using Kruskal-Wallis non-parametric test, and the effect of moments on each group was compared using Friedman non-parametric test (19, 29). A significance level of p<0.05 was adopted.

RESULTS AND DISCUSSION

Urinalysis

Animals of Group III presented increased urine pH due to the alkalization process of the used urine.

Brown color and positive myoglobin were observed at M1 in all three groups, at M2 in Groups I and II and at M3 in Group I (Figure 1A).

Alteration in the urine color is due to the venom systemic myotoxic activity, denominated rhabdomyolysis and characterized by myoglobinuria (1-5, 12, 18).

Proteinuria was also observed (500mg/dl) in Groups II and III at M1 and M2, and in Group I at M1, M2, M3 and M4.

Occult blood was observed at every moment starting from M1 in all groups.

According to Rosenfeld *et al.* (26), occult blood in the urine is due to the hemolytic action of the crotalic venom. Nogueira and Sakate (20) and Collicchio *et al.* (12) also reported occult blood in the urine.

Biochemistry and blood gas analysis

Urea and creatinine levels were within normal values for the studied species at every moment for all three groups.

Respiratory acidosis was observed, with increased pCO₂ and decreased blood pH values at M1 in all groups, which kept up to M2 for animals of Group I (28).

Systolic blood pressure and electrocardiogram

Systolic blood pressure significantly decreased (p<0.05) in animals of Groups I and III at M2, relative to the control moment, and in animals of all three groups at M3. Other authors have reported hypotension and shock in an accident involving humans (24).

Differences in the electrocardiogram were not observed among groups for each moment and among moments for each group. Sousa and Silva *et al.* (30) did not observe electrocardiogram alterations in an experimental study with dogs.

Histopathology

At the inoculation site, discreet edema, as well as delimited focal and multifocal areas of whitish coloration, was observed due to degeneration and necrosis (Figure 1B).

Alterations in biceps femoris and semitendinous muscles were characterized by moderate to severe necrotic myositis. In the adjacent musculature, there was no alteration (Figure 1C) and the complete muscle, including form, color and texture, was different from those reported by other authors such as Azevedo-Marques *et al.* (2) and Koscinczuk *et al.* (16). The absence of alterations in other muscles might be attributed to the evaluation moments and the inoculated venom dose.

Inflammatory process, varying from focal to diffuse and multifocal, was noticed in animals of all three groups. With regard to fiber hyalinization, Group I showed diffuse hyalinization accompanied by necrotic areas; Group II presented marked hyalinization and Group III showed one animal with rare fiber hyalinization, another animal with marked hyalinization and a third animal with diffuse hyalinization.

In Group I, diffuse fiber necrosis prevailed, whereas in Groups II and III, focal fiber necrosis and multifocal necrosis were observed (Figure 1D).

Groups I and III showed edema and marked hemorrhage and Group II presented edema and light hemorrhage (Figures 1E and 1F).

Myoregenerative activity was discreet and noticeable in animals of all three groups.

In 50% animals of Groups I and II, popliteal lymph nodes response was observed. The present histological findings agree with those described by Dal Pai & Neto (13) and Salvini *et al.* (27).

According to Ownby & Colberg (21), muscle lesions within the first hours after the accident are related to the components present in the venom. In a later stage, necrosis is common and, in a final stage, partial or complete regeneration of the muscle cells occur (27).

The venom fraction showing phospholipase A_2 activity damages the muscle, promoting rupture of intracellular organelles allowing the opening of calcium channels and release of creatine-kinase (14).

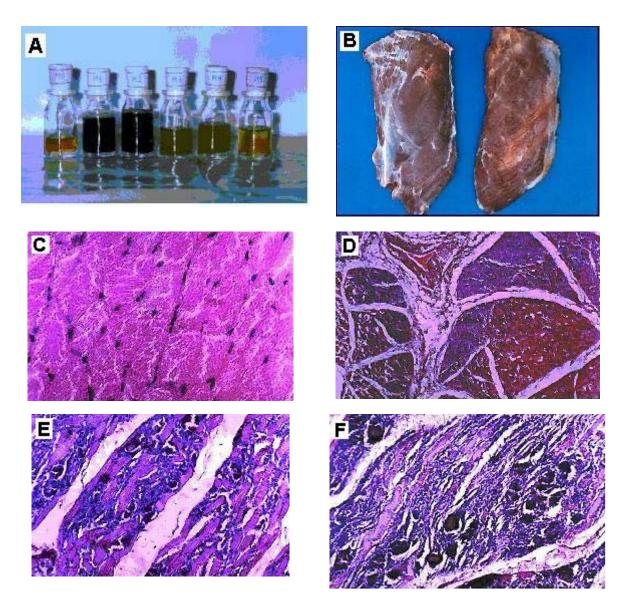

Figure 1. A. Urine color in Group II at control moment, 6h after venom administration (AV), 24h AV, 48h AV, 72h AV, 144h AV. B. Musculature of an animal of a control group showing normal coloration, and musculature of an animal of Group I showing focal whitish areas. C. Transversal section showing integrity of the muscle fiber (HE, 400X). D. Transition between the intact musculature and an extensive area of myonecrosis in the biceps femoris muscle (HE, 50X). E. Longitudinal section of muscle fiber showing necrosis and edema between fibers (HE, 100X). F. Longitudinal section of muscle fiber showing necrosis and debris.

CONCLUSION

Urinalysis showed brown urine, proteinuria, occult blood and myoglobinuria six hours after the venom administration. Alteration in the urine color is due to the venom myotoxic activity (rhabdomyolysis) caused by the components crotoxin and crotamine which induce myonecrosis. The levels of urea and creatinine were within normality for the studied species at all moments for all three groups. The findings show that there was not renal compromising because of the employed venom dose.

Respiratory acidosis in blood gas analysis and dyspnea were observed six hours after venom inoculation in all three groups, which kept only up to 48h after envenomation in animals of Group I. Systolic blood pressure decreased at M3 (9h AV) in animals of all three groups. These effects are attributed to the neurotoxic action of this venom and to the shock developed.

No alterations were observed in the electrocardiogram for all three groups.

At the inoculation site there was discreet edema besides well-marked focal and multifocal areas of whitish coloration due to degeneration and necrosis, popliteal lymph node response and discreet myoregenerative activity. These effects are due to the venom myotoxic action and rhabdomyolysis.

The employed antiophidic serum dose was effective in neutralizing the venom, all animals survived and recovered after one week.

ACKNOWLEDGEMENTS

The authors are grateful to Master's Program of UNOESTE, for financial support; Master's Program of FMVZ-UNESP, Botucatu, for the assistance; Center for the Study of Venoms and Venomous Animals, CEVAP, UNESP, Botucatu; Clinical Laboratory and Pathological Anatomy Laboratory, Veterinary Hospital, UNOESTE; and Dr. Luzia Trinca, for statistical analysis.

REFERENCES

1 AZEVEDO-MARQUES MM., CUPO P., AMARAL CFS., HERING SE. Rattlesnake bites. Clinical features and complementary tests. *Mem. Inst. Butantan*, 1990, 52 (Supl.), 27-30.

2 AZEVEDO-MARQUES MM., CUPO P., COIMBRA TM., HERING SE., ROSSI MA., LAURE CJ. Myonecrosis, myoglobinuria and acute renal failure induced by South American rattlesnake (*Crotalus durissus terrificus*) envenomation in Brazil. *Toxicon*, 1985, 23, 631-6.

3 AZEVEDO-MARQUES MM., CUPO P., COIMBRA TM., HERING SE., ROSSI MA., OLIVEIRA JÁ. Mionecrose e insuficiência renal aguda mioglobinúrica após acidente crotálico. In: *CONGRESSO DA SOCIEDADE BRASILEIRA DE MEDICINA TROPICAL*, 18, Ribeirão Preto, 1982. Anais... Ribeirão Preto, 1982: 12.

4 AZEVEDO-MARQUES MM., HERING SE., CUPO P. Evidence that *Crotalus durissus terrificus* (South American rattlesnake) envenomation in humans causes myolysis rather than hemolysis. *Toxicon*, 1987, 11, 1163-8.

5 BARRAVIERA B., COELHO KYR., CUPI PR., MEIRA DA. Liver dysfunction in patients bitten by *Crotalus durissus terrificus* (Laurenti, 1768) snakes in Botucatu (State of São Paulos-Brazil). *Rev. Inst. Med. Trop. São Paulo*, 1995, 37, 63-70.

6 BARRIO A. Gyroxin, a new neurotoxin of *Crotalus durissus terrificus* venom. *Acta Physiol. Lat. Am.*, 1961, 11, 224.

7 BELLUOMINI HE. Conhecimentos sobre as serpentes brasileiras e medidas de prevenção de acidentes. *Rev. Bras. Saúde Ocup.,* 1984, 12, 82-96.

8 BRASIL. Ministério da Saúde. Fundação Nacional de Saúde. *Manual de diagnósticos e tratamento de acidentes por animais peçonhentos*. 2.ed. Brasilia: Fundação Nacional de Saúde, 2001. 131p.

9 BRAZIL OV., FARINA R., YOSHIDA L., OLIVEIRA VA. Pharmacology of crystalline crotoxin. 3. Cardiovascular and respiratory effects of crotoxin and *Crotalus durissus terrificus* venom. *Mem. Inst. Butantan*, 1966, 33, 993-1000.

10 BREITHRUPT H. Enzymatic characteristics of *Crotalus* phospholipase A2 and the crotoxin complex. *Toxicon*, 1976, 14, 221-33.

11 CARDOSO DF., LOPES-FERREIRA M., FAQUIM-MAURO EL., MACEDO MS., FARSKY SH. Role of crotoxin, a phospholipase A2 isolated from *Crotalus durissus terrificus* snake venom, on inflammatory and immune reactions. *Mediators Inflamm.*, 2001, 10, 3, 125-133.

12 COLLICCHIO RC., SAKATE M., BALARIN MRS., HATAKA A., KLEIN RP., VIANA L., NOGUEIRA FS. Relato de caso: Alterações clínicas e laboratoriais conseqüentes à picada de cascavel (*Crotalus durissus terrificus*) em uma cadela gestante. *Clín. Vet.,* São Paulo, 2002, 40, 45-8.

13 DAL PAI V., NETO HS. Ação dos venenos sobre os tecidos animais. In: BARRAVIERA B. Venenos animais: uma visão integrada. Rio de Janeiro: EPUB, 1994: 97-105.

14 HUDELSON S., HUDELSON P. Pathophysiology of snake envenomization and evaluation of treatments-part 2. *Comp. Cont. Educ. Pract. Vet.*, 1995, 17, 1035-40.

15 JORGE MT., RIBEIRO LA. Epidemiologia e quadro clínico do acidente por cascavel sul-americana (*Crotalus durissus terrificus*). *Rev. Inst. Med. Trop. São Paulo*, 1992, 34, 347-54.

16 KOSCINCZUK P., ACOSTA DE PÉREZ O., TEIBLER P., MARUÑAK S., ROSCIANI AS. American rattlesnake (*Crotalus durissus terrificus*) bite accidents in dogs in Argentina. *Arq. Bras. Med. Vet. Zootec.*, 2000, 52, 125-9.

17 MCCURNIN DM., POOFFENBARGER EM. Small animal physical diagnosis and clinical procedures. Phyladelphia: Saunders, 1991. 222p.

18 MAGALHAES RA., RIBEIRO MMF., REZENDE, NA., AMARAL CFS. Rabdomiólise secundária a acidente crotálico (*Crotalus durissus terrificus*). *Rev. Inst. Med. Trop. São Paulo*, 1986, 28, 228-33.

19 MORRISON DF. *Multivariate statistical methods.* New York: McGraw-Hill, 1990. 450p.

20 NOGUEIRA RMB., SAKATE M. Clinical and hematological alterations in dogs during experimental envenomation with *Crotalus durissus terrificus* venom and treated with antiophidic serum. *J. Venom. Anim. Toxins incl. Trop. Dis.*, 2006, 12, 285-96.

21 OWNBY CL., COLBERG TR. Classification of myonecrosis induced by snake venoms: venoms from the prairie rattlesnake (*Crotalus viridid viridid*), western diamondback rattlesnake (*Crotalus atrox*) and the Indian cobra (*Naja naja naja*). *Toxicon*, 1988, 26, 459-74.

22 PRADO-FRANCESCHI J., BRAZIL OV. Convulxin, a new toxin from the venom of the South American rattlesnake *Crotalus durissus terrificus*. *Toxicon*, 1981, 19, 875-87.

23 RAW I., ROCGA ME., ESTEVES MI. Isolation and characterization of a thrombinlike enzyme from the venom of *Crotalus durissus terrificus*. *Braz. J. Med. Biol. Res.*, 1986, 19, 333-8.

24 RIBEIRO LA., ALBUQUERQUE MJ., PIRES DE CAMPOS VAF., KATZ G., TAKAOKA NY., LEBRÃO ML. Óbitos por serpentes peçonhentas no Estado de São Paulo: Avaliação de 43 casos, 1988/93. *Rev. Assoc. Med. Bras. São Paulo*, 1998, 44, 312-8.

25 ROODT AR., DOLAB JA., SEGRE L. Fisiopatologia y diagnóstico del ataque por serpientes venenosas: una breve actualización. *Rev. Med. Vet.*,1996, 77, 64-71.

26 ROSENFELD G., KELEN EMA., NUDEL F. Hemolytic activity of animal venoms. I. Classification in different types and activities. *Mem. Inst. Butantan.*, 1960-62, 30, 103-16.

27 SALVINI TF., AMARAL AC., MIYABARA EH., TURRY JA., DANELLA PM., SELISTRE DE ARAÚJO HL. Systemic skeletal muscle necrosis induced by crotoxin. *Toxicon*, 2001, 39, 1141-9.

28 SENIOR DF. Fluidoterapia, eletrólitos e controle ácido-básico. In: ETTINGER SJ., FELDMAN EC. Eds. *Tratado de Medicina Interna Veterinária*. São Paulo: Manole, 1997: 420-45.

29 SIEGEL S. *Estatística não paramétrica para as ciências do comportamento*. São Paulo: McGraw-Hill, 1975. 350p.

30 SOUSA-E-SILVA MCC., TOMY SC., TAVARES FL., NAVAJAS LC., LARSSON MHMA., LUCAS SRR., KOGIKA MM., SANO-MARTINS IS. Hematological, hemostatic and clinical chemistry disturbances induced by *Crotalus durissus terrificus* snake venom in dogs. *Human Exp. Toxicol.*, 2003, 22, 491-500.