

Mosaic attenuation in a patient with **COVID-19** pneumonia

Bruno Hochhegger¹, Juliane Mattos¹, Edson Marchiori²

An 80-year-old woman with no history of smoking, asthma, or other lung diseases presented to the emergency department with fever, nausea, and intense tiredness. She was diagnosed with COVID-19 by RT-PCR. Her SpO₂ was 85% on room air. She continued to experience dyspnea on moderate and severe exertion two and a half months after discharge. Her cardiac evaluation was normal. A CT scan of the chest was requested, showing a pattern of mosaic attenuation (Figures 1A, 1B, and 1C). Expiratory CT scans showed air trapping (Figures 1D and 1E). A chest CT scan performed ten months earlier (in November of 2019) showed normal lung parenchyma (Figure 1F).

Mosaic attenuation is a CT pattern that is defined as heterogeneous areas of differing lung attenuation. It can be seen in patients with vascular disease, small airway disease, or parenchymal lung disease. In the case of our patient, CT findings of air trapping and normal pulmonary vasculature led to a diagnosis of small airway disease. Bronchiolitis, hypersensitivity pneumonitis, and bronchial asthma are some of the diseases of the small airways that are most commonly associated with mosaic attenuation.(1) Air trapping has been described in patients recovering from COVID-19, and histopathological studies have shown acute bronchiolitis and necrotizing bronchiolitis.(2)

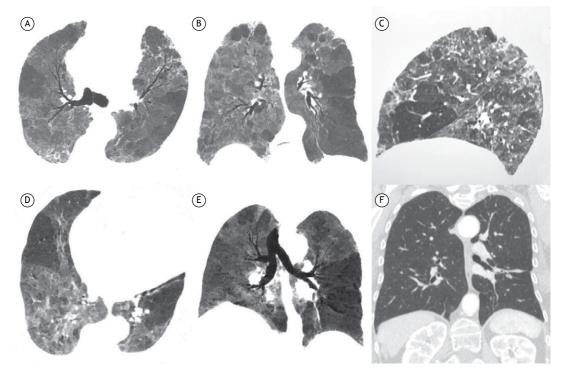

Figure 1. Axial, coronal, and sagittal chest CT reconstructions (in A, B, and C, respectively) showing areas of varying attenuation within the lung parenchyma. In D and E, expiratory CT scans showing air trapping. In F, chest CT scan performed ten months earlier and showing normal lung parenchyma, the exception being a small band-like opacity in the middle third of the left lung.

REFERENCES

- Marchiori E, Hochhegger B, Zanetti G. Mosaic attenuation. J Bras Pneumol. 2019;45(6):e20190343. https://doi.org/10.1590/1806-3713/ e20190343
- Dai H, Zhang X, Xia J, Zhang T, Shang Y, Huang R, et al. High-resolution Chest CT Features and Clinical Characteristics of Patients Infected with COVID-19 in Jiangsu, China. Int J Infect Dis. 2020;95:106-112. https:// doi.org/10.1016/j.ijid.2020.04.003
- 1. Universidade Federal de Ciências da Saúde de Porto Alegre, Porto Alegre (RS) Brasil.
- 2. Universidade Federal do Rio de Janeiro, Rio de Janeiro (RJ) Brasil.