MINIMALLY INVASIVE SURGERY

RELATIONSHIP BETWEEN VERTEBRAL VESSELS AND CORTICAL PATH SCREWS IN CORTICAL TRANSFIXATION

RELAÇÃO DOS VASOS VERTEBRAIS COM PARAFUSO DE TRAJETO CORTICAL COM TRANSFIXAÇÃO DA CORTICAL

RELACIÓN DE LOS VASOS VERTEBRALES CON TORNILLO DE TRAYECTORIA CORTICAL CON TRANSFIJACIÓN CORTICAL

Renato de Mello Guimarães¹ (D), Rogério Lúcio Chaves de Resende² (D), Jefferson Soares Leal² (D), Luiz Claudio de Moura França¹ (D),

Guilherme Ribeiro Almeida³ 🕕

1. Rede Mater Dei, Department of Orthopedics, Belo Horizonte, Minas Gerais, Brazil.

- 2. Hospital das Clínicas da Universidade Federal de Minas Gerais (HC-UFMG), Department of Orthopedics, Belo Horizonte, MG, Brazil. 2. Rode Mater Dei Department of Padiology, Belo Horizonte, Minas Gerais, Brazil
- 3. Rede Mater Dei, Department of Radiology, Belo Horizonte, Minas Gerais, Brazil.

RESUMEN

Introduction: This study aims to evaluate the safety of using the cortical path screw with transfixation of the second cortical bone in relation to the vascular structures. Methods: This retrospective observational study (level of evidence: III, study of non-consecutive patients) analyzed data from the medical records of patients who underwent computed angiotomography scans of the abdomen at Hospital Mater Dei, measuring, in millimeters, the distance between the point of the lumbar vertebra considered the anatomical reference for the transfixation of the second cortical bone and the vascular structures adjacent to the spine (abdominal aorta, inferior vena cava, iliac vessels, segmental lumbar arteries). Results: Forty-eight patients were evaluated, with a mean age of 60 years (±8 years, 41-75), of whom 52% were male and 48% female. The measurements obtained between the pre-vertebral vessels and the possible screw exit points did not demonstrate contact in any of the vertebrae studied. Conclusions: The measurements obtained suggest the safety of using the cortical path screw transfixing the second cortical bone. Knowing the position of the vessels is essential to reduce intra- and postoperative complications related to spinal instrumentation. *Level of evidence III; Study of non-consecutive patients.*

Keywords: Cortical bone; Spinal fusion; Manipulation, lumbar; Spinal fractures.

RESUMO

Introdução: Este trabalho objetiva avaliar a segurança do uso do parafuso de trajeto cortical com transfixação da segunda cortical óssea com relação às estruturas vasculares. Métodos: Estudo observacional retrospectivo (nível de evidência: III, estudo de pacientes não consecutivos) analisou dados de prontuários de pacientes submetidos ao exame de angiotomografia computadorizada do abdome no Hospital Mater Dei, realizando a medida, em milímetros, entre o ponto da vértebra lombar considerado a referência anatômica para a transfixação da segunda cortical óssea e as estruturas vasculares adjacentes à coluna (aorta abdominal, veia cava inferior, vasos ilíacos, artérias lombares segmentares). Resultados: Foram avaliados 48 pacientes, com média de idade de 60 anos (±8 anos, 41-75), sendo 52% do sexo masculino e 48% do feminino. As medidas obtidas entre os vasos pré-vertebrais e os pontos possíveis de saída do parafuso não demonstraram contato, em todas as vértebras estudadas. Conclusões: As medidas obtidas sugerem a segurança do uso do parafuso de trajeto cortical transfixando a segunda cortical óssea. Conhecer a posição dos vasos é essencial para reduzir as complicações intra e pós-operatórias relacionadas à instrumentação da coluna vertebral. **Nível de evidência III; Estudo de pacientes não consecutivos.**

Descritores: Osso cortical; Fusão vertebral; Manipulação da coluna lombar; Fraturas da coluna vertebral.

ABSTRACT

Introducción: Este estudio tiene como objetivo evaluar la seguridad del uso del tornillo de trayectoria cortical con transfijación de la segunda cortical ósea con respecto a las estructuras vasculares. Métodos: Estudio observacional retrospectivo (nivel de evidencia: III, estudio de pacientes no consecutivos) que analizó datos de registros médicos de pacientes sometidos a examen de angiografía por tomografía computarizada de abdomen en el Hospital Mater Dei, realizando la medición, en milímetros, entre el punto de la vértebra lumbar considerado la referencia anatómica para la transfijación de la segunda cortical ósea y las estructuras vasculares adyacentes a la columna (aorta abdominal, vena cava inferior, vasos ilíacos, arterias lumbares segmentarias). Resultados: Se evaluaron 48 pacientes, con una edad promedio de 60 años (±8 años, 41-75); 52% eran hombres y 48% mujeres. Las medidas obtenidas entre los vasos prevertebrales y los posibles puntos de salida del tornillo no demostraron contacto en todas las vértebras estudiadas. Conclusiones: Las medidas obtenidas sugieren la seguridad de utilizar el tornillo de trayectoria cortical transfijando la segunda cortical ósea. Conocer la posición de los vasos es fundamental para reducir las complicaciones intra y postoperatorias relacionadas con la instrumentación espinal. **Nivel de evidencia III; Estudio de pacientes no consecutivos.**

Descriptores: Hueso cortical; Fusión vertebral; Manipulación lumbar; Fracturas de la columna vertebral.

Study conducted at the Rede Mater Dei, Department of Orthopedics, Belo Horizonte, Minas Gerais, Brazil. Correspondencia: Renato de Mello Guimarães. Rua João Pinheiro, número 923, apartamento 301, Bairro Santa Tereza II, Barbacena, Minas Gerais, Brasil. 36.201-066. ortoprenato@gmail.com



INTRODUCTION

Years after the introduction of vertebral instrumentation (1962), posterior instrumentation techniques were developed and Eduardo Luque (1973) proposed segmental vertebral instrumentation with arthrodesis, a technique with the advantages of speed, efficiency, and no need for an external brace.¹⁻³ Despite this, in follow-up studies it has been associated with postoperative complications, such as pseudarthrosis, local instability, synthesis material failure, and injuries of the nerve structures.⁴⁻⁷

At around the same time, Raymond Roy Camille (1964/1977) proposed spinal deformity correction using pedicle screw fixation.⁸⁻⁹ This is the gold standard technique when it comes to instrumentation for the treatment of thoracolumbar spine injuries.¹⁰ Although the biomechanical performance is superior to the older methods, failures are still possible, especially in osteoporotic bones.¹¹⁻¹³

In search of a spine fixation system with fewer complications, Santoni described a new technique using lumbar spine screws, called cortical trajectory screws or simply cortical screws, which offered mechanical advantages, especially when applied to osteoporotic bone (Figure 1).¹⁴⁻²⁰

Subsequently, Resende described a modification of the cortical screw technique described by Santoni, proposing a bicortical application.¹⁵⁻¹⁶ Although experimental, the bicortical fixation techniques emerged as an alternative to reduce fixation failures. Pedicle screws used bicortically in the thoracolumbar spine run up against a risk of vascular injury.¹⁵

The main objective of this study is to evaluate the relationship in millimeters, in the bicortical technique described by Resende, between the exit point of the cortical screw and the lumbar blood vessels (abdominal aorta, inferior vena cava, iliac blood vessels, lumbar segmental arteries). The secondary objective is to evaluate the same relationship considering the sex of the patient.

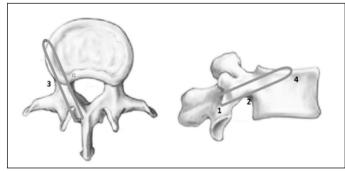

Figure 1. Trajectory of the cortical screw proposed by Santoni. (1) point of entry (3 mm medially to the lateral edge of the pars), (2) in the inferomedial wall of the pedicle, (3) in the antero-lateral wall of the pedicle, and (4) in the lateral edge of the superior endplate of the instrumented vertebra.

METHODS

This is a retrospective observational study that collected and analyzed data from the medical records of patients who had undergone spiral computed angiotomography (CTA) of the abdomen (Toshiba 160-channel Aquilion PRIME model TSX 303A – Manufacturer: Toshiba Medical System Corporation 1385, Shimoishigami Otawara-shi, Tochigi Japan), at the Hospital Mater Dei (HMD) during the period from January 2019 to June 2020. The study was approved by the Institutional Review Board (Identification: 40678720.4.0000.5128), and the Informed Consent Form was waived.

Male and female patients over 18 years of age submitted to CTA of the abdomen were included. Cases with a history of trauma, lumbar spine surgery, anatomical changes, or skeletal immaturity identified during the examination were excluded.

Simulation of the cortical screw trajectory followed Santoni's original description¹⁴ and was performed using Carestream Picture Archiving and Communication System software (PACS - version

11.4.1.1011 - Manufacturer: Carestream, Rua Pequetita, 215, Bairro Vila Olímpia, São Paulo, SP, Brazil) for image analysis.

The simulation process began with the identification of the pedicle and pars interarticularis (coronal plane) to obtain the point of entry of the screw, located at five o'clock (left pedicle) and seven o'clock (right pedicle). This was followed by the elaboration of the path, via a line inclined at 25° caudo-cranially (sagittal plane) and 10° medio-laterally (axial plane) (Figure 2).

Once the simulation of the ideal cortical screw path had been performed bilaterally for each vertebra, the exit point in the second cortical layer was obtained using the software. This point was projected in three planes: axial, sagittal, and coronal (Figure 3).

The distance between the screw exit point in the transitional region of the superior vertebral plate and the lateral wall and the vessels was measured in millimeters (mm). In the coronal plane, the distances to the lumbar segmental arteries at levels L1 to L5 on the right and left were evaluated. In the axial plane, the distance to the aorta and vena cava at levels L1 to L5, and the right and left common iliac arteries and the right and left common iliac veins, at levels L4 and L5 were measured according to the anatomical variations of each patient.

The research data were processed using statistical program R, version 3.6.3 (Manufacturer: R Development Core Team, Free Software Foundation - 51 Franklin Street, Fifth Floor, Boston, MA 02110 USA). Analysis of the confidence interval (CI) of 95% was used to evaluate the means of the clinical variables. The Kolmogorov-Smirnov test verified the assumption of normality of the sample distribution with a p-value greater than 5%. In the bivariate analysis, the parametric Student's t test was used to evaluate the differences between the sex of the patients and the clinical variables.

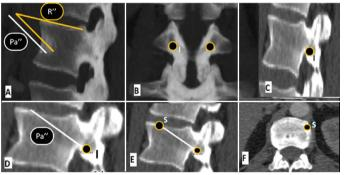

Figure 2. (A) A line drawn at 25° caudo-cranially, (B) the pedicle located in the coronal plane and the point of entry, (C) point of entry in the sagittal plane, (D) (E) trajectory of the screw in the sagittal plane, (E)(F) point of exit in the axial plane.

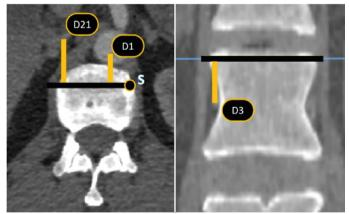

Figure 3. The exit point was identified in the axial plane and the measurements for the iliac artery (D21), the vena cava (D1), and the right and left common iliac arteries were taken. The measurements for the segmental arteries were taken in the coronal plane.

RESULTS

Forty-eight patients were included in the study, 25 (52%) of whom were male and 23 (48%) of whom were female. The mean age was 60 years (\pm 8 years, minimum age 41 years, maximum age 75 years).

The mean, maximum, and minimum distances and standard deviations from the transfixation point of the bicortical screw to the aorta (Table 1), vena cava (Table 2), right (Table 3) and left (Table 4) lateral segmental arteries, the right (Table 5) and left (Table 6) common iliac arteries, and the right and left common iliac veins (Table 7) are summarized below. For the vena cava, there was a difference between the means. For the right common iliac vein, the p-value (p<0.05) was statistically significant when compared between the sexes. The data are summarized together in Figure 4.

As for the correlation between the clinical variables and sex, an association was identified in the variables Vena Cava (L1-L4), Aorta (L2-L4) and the common iliac artery. The men had a greater distance between the screw and the vascular structure than the women. The respective distances in millimeters for men and women were 35.6 and 27.86 (Vena Cava L1 - p=0.019), 31.92 and 19.52 (Vena Cava L2 – p<0.001), 22.38 and 14.17 (Vena Cava L3 – p<0.001), 17.64 and 10.98 (Vena Cava L4 – p<0.001), 19.54 and 15.62 (Aorta L2 – p<0.001), 22.66 and 17.17 (Aorta L3 – p<0.001), 21.98 and 16.90 (Aorta L4 p<0.001), 20.73 and 14.15 (left common iliac artery - p=0.001), and 25.39 and 17.54 (right common iliac artery p<0.001). The other variables presented no differences between the sexes (Table 8).

DISCUSSION

This study was the first in the Brazilian literature to simulate and measure the distance from the screw tip to the vessel, using the technique described by Resende. In the measurements obtained, there was no contact between the prevertebral vessels and the possible screw exit points in any of the vertebrae studied.

Table 1. Measurements in relation to the aorta in millimeters.

Variable	N	Maan	60	Confidenc	e Interval	
Variable		Mean	SD	IL 95%	SL 95%	P-value
Aorta L1	48	16.48	4.69	15.16	17.81	0.310
Aorta L2	48	17.67	3.97	16.54	18.79	0.692
Aorta L3	48	20.03	5.22	18.55	21.50	0.085
Aorta L4	42	19.56	4.77	18.12	21.01	0.129
Aorta L5	6	18.56	5.78	13.93 23.19		0.657

Results identified according to a 95% confidence level, Kolmogorov-Smirnov norm Standard deviation, IL: Inferior limit, SL: Superior limit.

Table 2. Measurements in	n relation to the	e vena cava in	millimeters.
--------------------------	-------------------	----------------	--------------

Variable	N	Mean	SD	Confidence	ce Interval	P-value
variable		wean	50	IL 95%	SL 95%	P-value
Vena Cava L1	48	31.89	11.69	28.59	35.20	0.838
Vena Cava L2	46	25.72	10.54	22.67	28.76	0.278
Vena Cava L3	48	18.44	7.68	16.27	20.62	0.051
Vena Cava L4	47	14.38	5.36	12.85	15.91	0.092
Vena Cava L5	22	12.75	4.76	10.76	14.74	0.796
Results identified acco	ording to	a 95% cor	fidence leve	el, Kolmogorov-	Smirnov norma	lity test. SD:

Standard deviation, IL: Inferior limit, SL: Superior limit.

 Table 3. Measurements in relation to the right lateral segmental artery in millimeters.

Variable	N	Mean	SD	Confidence	P-value	
variable	IN	wear	30	IL 95%	SL 95%	r-value
rLsa L1	48	10.56	1.81	10.05	11.07	0.632
rLsa L2	47	11.49	2.64	10.74	12.25	0.836
rLsa L3	48	10.93	1.98	10.37	11.49	0.358
rLsa L4	46	10.62	2.44	9.92	11.33	0.763
rLsa L5	12	12.44	3.74	10.32	14.55	0.003

Results identified according to a 95% confidence level, Kolmogorov-Smirnov normality test. rLsa: Right Lateral Segmental Artery, SD: Standard deviation, IL: Inferior limit, SL: Superior limit.

Table 4.	Measurements	in	relation	to	the	left	lateral	segmental	artery in	
millimete	ers.									

Variable	N	Mean	SD	Confidence	P-value	
variable		wean	50	IL 95%	SL 95%	P-value
ILsa L1	48	10.53	2.27	9.89	11.17	0.066
ILsa L2	48	10.78	2.25	10.14	11.42	0.651
ILsa L3	48	10.22	2.24	9.58	10.85	0.521
ILsa L4	45	10.88	2.28	10.22	11.55	0.157
ILsa L5	14	10.75	3.61	8.86	12.64	0.133

Results identified according to a 95% confidence level, Kolmogorov-Smirnov normality test. ILsa: Left Lateral Segmental Artery, SD: Standard deviation, IL: Inferior limit, SL: Superior limit.

 Table 5. Measurements in relation to the right common iliac artery in millimeters.

Variable	N Mean S		N Mean SD		60	Confidenc	P-value
variable		wean	50	IL 95%	SL 95%	P-value	
rcla L4	5	22.51	7.28	16.13	28.89	0.588	
rcla L5	42	21.65	7.59	19.36	23.95	0.224	
Results identified	according	to a 95% confid	ence level,	Kolmogorov-Sm	irnov normality te	st. rcla: Right	

Common Iliac Artery, SD: Standard deviation, IL: Inferior limit, SL: Superior limit.

Table 6. Measurements in relation to the left common iliac artery in millimeters.

Variable	N Mean SD		60	Confidence	Durahua	
variable		wean	50	IL 95%	SL 95%	P-value
Icla L4	5	19.95	6.93	13.87	26.03	0.461
Icla L5	43	17.52	6.88	15.46	19.58	0.116
Results identified	according	to a 95% confid	dence leve	Kolmogorov-Sn	nirnov normality t	est Icla: Left

Common Iliac Artery, SD: Standard deviation, IL: Inferior limit, SL: Superior limit.

Table 7. Measurements related to the right and left common iliac veins in millimeters.

Variable	N	Mean	SD	Confidence	ce Interval	P-value
variable		wean	50	IL 95%	SL 95%	P-value
rclv L5	23	11.64	6.65	8.92	14.35	0.036
Iclv L5	23	15.82	6.40	13.21	18.44	0.618

Results identified according to a 95% confidence level, Kolmogorov-Smirnov normality test. rclv: Right Common Iliac Vein, Iclv: Left Common Iliac Vein, SD: Standard deviation, IL: Inferior limit, SL: Superior limit.

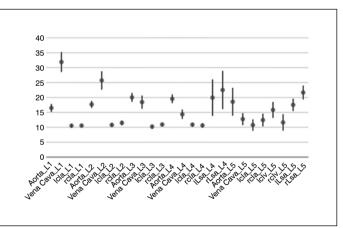

Figure 4. Measurements and confidence intervals for all the vessels.

The cortical trajectory screw can reach up to four points of contact with the cortical bone, namely, the entry point into the pars interarticularis, the inferomedial wall of the pedicle, the anterolateral wall of the pedicle, and the lateral cortex of the vertebral body, touching it, but not piercing it.²¹

The modification proposed by Resende used the insertion technique described by Santoni, combining the perforation of the second cortical bone, insertion of the screw, and transfixation. Biomechanical studies in swine vertebrae have shown a 46% increase in pullout force with the bicortical screw.^{14,16}

Table	8.	Measurements	in	relation	to	the	pre-vertebral	vessels	and
compa	ariso	on by sex in milli	me	ters.					

Variable	Female	Male	Statistic	p-value
Aorta L1	15.24	17.63	-1.81	0.076
Vena Cava L1	27.86	35.6	-2.43	0.019
ILsa L1	10.58	10.49	0.13	0.898
rLsa L1	10.96	10.20	1.48	0.146
Aorta L2	15.62	19.54	-3.93	p<0.001
Vena Cava L2	19.52	31.92	-4.91	p<0.001
ILsa L2	10.71	10.85	-0.21	0.836
rLsa L2	11.93	11.11	1.07	0.291
Aorta L3	17.17	22.66	-4.3	p<0.001
Vena Cava L3	14.17	22.38	-4.42	p<0.001
ILsa L3	9.91	10.50	-0.91	0.369
rLsa L3	10.99	10.88	0.19	0.853
Aorta L4	16.90	21.98	-4.04	p<0.001
Vena Cava L4	10.98	17.64	-5.44	p<0.001
ILsa L4	10.60	11.13	-0.79	0.436
rLsa L4	10.12	11.09	-1.38	0.175
lcla L5	14.15	20.73	-3.56	0.001
rcla L5	17.54	25.39	-3.96	p<0.001

Results were identified according to a confidence level of 95% for the t test for two independent variables. rcla: Right Common Iliac Artery, Icla: Left Common Iliac Artery, rLsa: Right Lateral Segmental Artery, Icla: Left Common Iliac Vein, Iclv: Left Common Iliac Vein.

The screw is directed towards the supero-lateral region of the vertebral body and shorter screws are used. Thus, with transfixation of the second cortical bone, the exit extremity region is in the cranial third and the posterior two thirds of the wall of the vertebral body wall. Theoretically, this region does not involve violation of the disc space or a direct risk of injury to the prevertebral vessels, corroborating the data found in the present study, which did not identify any case in which the screw make contact with the prevertebral vessels.^{15,21-23}

Also corroborating the present findings, a study reviewed 664 cases of vertebral instrumentation and identified 15 (0.22%) cases of invasion of the vascular structure, reinforcing that injury to the large vessels of the thoracolumbar spine is rare and is preceded by a screw that touched or deformed the vessel.¹⁷

As for surgical technique, one study analyzed 65 CTA images of the lumbar spine to determine the best positioning of the bicortical screw in relation to the large lumbar vessels and considered that a distance of 5 or more mm between the screw and the vessel is safe.¹⁵

Regarding the variability between patients, one author compared the path of the abdominal aorta in healthy individuals and in patients with degenerative lumbar scoliosis and concluded that the vessel follows its course without deviation or change in the distance from the spine. However, in patients with kyphosis, the distance may be increased by moving the spine away from the vessel. The author reported that the reduced elastic capacity of the tissues in elderly patients have a beneficial effect as the vessels remain in their anatomical position.²⁴

CTA was chosen for image analysis with the goal of increasing

sensitivity in the identification of small-caliber vessels, such as the lumbar segmental arteries. They arteries originate on the posterior surface of the aorta and follow a dorsolateral course in the middle third of the vertebral body.²⁵ The diameter of the segmental artery increases proportionally from L1 to L4, with its smallest diameter in L5, a fact that corroborates the technical difficulty encountered in identifying the arteries at this level, even using images captured after the administration of contrast and digitalized to facilitate it.²⁶

A study of the morphology of the vena cava reported that its distance from the anterior cortex of the vertebral bodied tends to increase as it ascends through the abdomen and that the distance tends to be smaller in females, considering the degenerative changes suffered in the lumbar spine secondary to menopause.²⁷

In our samples, aiming for the correct positioning of the cortical screw by following the Santoni technique, we observed that even after extending the screw during simulation, there was no contact with the vessels studied.¹⁶ It is important to emphasize that, despite the study cited, there is no consensus in the current literature regarding the safe distance from the screw to the vessel and several studies report that the screw in contact with the vessel can cause the formation of pseudoaneurysms.^{28,29}

A noteworthy strong point of our study is that the measurements were taken in a systematic manner, using an objective method, easily reproducible by other research centers. Among the limitations, it should be noted that the measurements were taken by a single trained researcher and with data collection at a single center, limiting the sample analyzed. Another limitation was the exclusion of patients with any deformity or previous spine surgery, given that the bicortical screw technique is more recommended in the elderly who experience a greater number of changes and a predisposition for treatment failure.

CONCLUSIONS

In the measurements obtained through analysis of CTA exams, no contact between the prevertebral vessels and any of the possible cortical screw exit points in the transfixation of the second cortical bone was observed, corroborating the authors' expectations, and demonstrating that the modification to the technique is safe in relation to the vessel surrounding the lumbar spine.

This is the first study to corroborate the safety of using this technique. Additional studies are needed to further specify safe surgical practices and the safest location for transfixation of the second cortical bone using the cortical trajectory screw technique.

ACKNOWLEDGEMENTS

Thanks to my preceptors, especially to Dr. Rogério Lúcio Chaves Resende and the Rede Mater Dei, the location where the present study was conducted.

All authors declare no potential conflict of interest related to this article.

CONTRIBUTIONS OF THE AUTHORS: Each author made significant individual contributions to this manuscript. RMG, RLCR, JSL, LCMF, and GRA: data tabulation, data analysis, literature review, writing and review of the work.

REFERENCES

- Harrington PR. Treatment of scoliosis. Correction and internal fixation by spine instrumentation. J Bone Joint Surg Am. 1962;44-A:591-610.
- Luque ER. Segmental spinal instrumentation for correction of scoliosis. Clin Orthop Relat Res. 1982;(163):192-8.
- Kostuik JP, Hall BB. Spinal fusions to the sacrum in adults with scoliosis. Spine (Phila Pa 1976). 1983;8(5):489-500.
- Boachie-Adjei O, Lonstein JE, Winter RB, Koop S, vanden Brink K, Denis F. Management of neuromuscular spinal deformities with Luque segmental instrumentation. J Bone Joint Surg Am. 1989;71(4):548-62.
- Kostuik JP, Errico TJ, Gleason TF. Techniques of internal fixation for degenerative conditions of the lumbar spine. Clin Orthop Relat Res. 1986;(203):219-31.
- Kostuik JP, Errico TJ, Gleason TF. Luque instrumentation in degenerative conditions of the lumbar spine. Spine (Phila Pa 1976). 1990;15(4):318-21.
- Broom MJ, Banta JV, Renshaw TS. Spinal fusion augmented by luque-rod segmental instrumentation for neuromuscular scoliosis. J Bone Joint Surg Am. 1989;71(1):32-44.
- Roy-Camille R, Roy-Camille M, Demeulenaere C. Osteosynthesis of dorsal, lumbar, and lumbosacral spine with metallic plates screwed into vertebral pedicles and articular apophyses. Presse Med. 1970;78(32):1447-8.
- Dubousset J. Past, present, and future in pediatric spinal surgery. Ann Transl Med. 2020;8(2):36.
- Phan K, Mobbs RJ. Systematic reviews and meta-analyses in spine surgery, neurosurgery and orthopedics: guidelines for the surgeon scientist. J Spine Surg. 2015;1(1):19-27.

- Davne SH, Myers DL. Complications of lumbar spinal fusion with transpedicular instrumentation. Spine (Phila Pa 1976). 1992;17(6 Suppl):S184-9.
- Galbusera F, Volkheimer D, Reitmaier S, Berger-Roscher N, Kienle A, Wilke HJ. Pedicle screw loosening: a clinically relevant complication? Eur Spine J. 2015;24(5):1005-16.
- Weiser L, Huber G, Sellenschloh K, Viezens L, Püschel K, Morlock MM, et al. Insufficient stability of pedicle screws in osteoporotic vertebrae: biomechanical correlation of bone mineral density and pedicle screw fixation strength. Eur Spine J. 2017;26(11):2891-7.
- Santoni BG, Hynes RA, McGilvray KC, Rodriguez-Canessa G, Lyons AS, Henson MA, et al. Cortical bone trajectory for lumbar pedicle screws. Spine J. 2009;9(5):366-73.
- Liu L, Wang H, Wang J, Wang Q, Cheng S, Li Y, et al. The methods for inserting lumbar bicortical pedicle screws from the anatomical perspective of the prevertebral great vessels. BMC Musculoskelet Disord. 2019;20(1):380.
- 16. Resende RLC. Descrição de nova técnica de fixação da coluna lombar com estudo da sua resistência ao arrancamento, comparando-a à técnica do Parafuso de trajeto cortical de Santoni [tese]. Belo Horizonte: Faculdade de Medicina da Universidade Federal de Minas Gerais; 2020.
- Parker SL, Amin AG, Santiago-Dieppa D, Liauw JA, Bydon A, Sciubba DM, et al. Incidence and clinical significance of vascular encroachment resulting from freehand placement of pedicle screws in the thoracic and lumbar spine: analysis of 6816 consecutive screws. Spine (Phila Pa 1976). 2014;39(8):683-7.
- Wittenberg RH, Shea M, Swartz DE, Lee KS, White AA 3rd, Hayes WC. Importance of bone mineral density in instrumented spine fusions. Spine (Phila Pa 1976). 1991;16(6):647-52.
- Cook SD, Salkeld SL, Stanley T, Faciane A, Miller SD. Biomechanical study of pedicle screw fixation in severely osteoporotic bone. Spine J. 2004;4(4):402-8.
- 20. Sansur CA, Caffes NM, Ibrahimi DM, Pratt NL, Lewis EM, Murgatroyd AA, et al. Biomechani-

cal fixation properties of cortical versus transpedicular screws in the osteoporotic lumbar spine: an in vitro human cadaveric model. J Neurosurg Spine. 2016;25(4):467-76.

- Mai HT, Mitchell SM, Hashmi SZ, Jenkins TJ, Patel AA, Hsu WK. Differences in bone mineral density of fixation points between lumbar cortical and traditional pedicle screws. Spine J. 2016;16(7):835-41.
- Matsukawa K, Yato Y. Lumbar pedicle screw fixation with cortical bone trajectory: A review from anatomical and biomechanical standpoints. Spine Surg Relat Res. 2017;1(4):164-73.
- Liu L, Wang H, Wang Q, Wang J, Liang Y, Li Y, et al. A Study of the Sagittal Angle of Lumbar Bicortical Pedicle Screws from the Anatomic Perspective of the Lumbar Artery. World Neurosurg. 2019;125:e435-e41.
- Liang Y, Xu S, Zhao Y, Zhu Z, Mao K, Wang Z, et al. The position of the aorta relative to the spine in patients with adult degenerative scoliosis. J Orthop Surg Res. 2020;15(1):73.
- Garfin SR, Eismont FJ, Gordon RB, Fischgrund JS, Bono CM. Rothman-Simeone and Herkowitz's The Spine. Elsevier; 2017.
- Arslan M, Comert A, Acar HI, Ozdemir M, Elhan A, Tekdemir I, et al. Surgical view of the lumbar arteries and their branches: an anatomical study. Neurosurgery. 2011;68 (1 Suppl):16-22.
- Keskinoz EN, Salbacak A, Akin D, Kabakci ADA, Yilmaz MT, Cicekcibasi AE, et al. Morphometric Analysis of the Inferior Vena Cava Related to Lumbar Vertebra and the Aortic Bifurcation on Multidetector Computed Tomography (MDCT). Int. J. Morphol. 2016;34(2):620-7.
- Pillai ST, Schoenhagen P, Subrahmanyan L, Mukherjee SK, McNamara RL, Elefteriades J, et al. Aortic dissection associated with penetration of a spinal pedicle screw: a case report and review of the literature. J Card Surg. 2014;29(3):377-81.
- Ohnishi T, Neo M, Matsushita M, Komeda M, Koyama T, Nakamura T. Delayed aortic rupture caused by an implanted anterior spinal device. Case report. J Neurosurg. 2001;95(2 Suppl):253-6.