Use of miniplates as a method for orthodontic anchorage: a case report

Fernando Gianzanti Peres¹, Luis Eduardo Marques Padovan², Leandro Eduardo Kluppel², Gustavo Calvalcanti Albuquerque³, Paulo Cesar Ulson de Souza⁴, Marcela Claudino⁵

DOI: http://dx.doi.org/10.1590/2177-6709.21.5.095-102.oar

Introduction: Temporary anchorage devices (TADs) have been developed to be used as direct adjuncts in orthodontic treatment and have facilitated treatment of more complex orthodontic cases, including patients with dental impaction. **Objectives:** This clinical case reports the applicability of TADs in the orthodontic treatment of a patient with impacted mandibular second molars. Surgical and orthodontic procedures related to the use of miniplates were also discussed in this study. **Conclusions:** The use of temporary anchorage devices, such as miniplates, can be suggested as an alternative to treat patients with impacted mandibular second molars.

Keywords: Tooth movement. Orthodontic anchorage procedures. Molar. Tooth, Impacted.

Introdução: os dispositivos de ancoragem temporária vêm sendo desenvolvidos para uso como coadjuvantes no tratamento ortodôntico. Esses dispositivos facilitam o tratamento ortodôntico de casos mais complexos, incluindo pacientes com dentes impactados. Objetivos: o presente relato de caso reporta a aplicabilidade dos dispositivos de ancoragem temporária no tratamento ortodôntico de um paciente com segundos molares inferiores impactados. Os procedimentos cirúrgicos e ortodônticos relacionados ao uso das miniplacas também são discutidos nesse estudo. Conclusões: o uso de dispositivos de ancoragem temporária, tais como as miniplacas, pode ser sugerido como uma alternativa no tratamento de pacientes com segundos molares inferiores impactados.

Palavras-chave: Movimentação dentária. Procedimentos de ancoragem ortodôntica. Dente impactado.

Submitted: October 20, 2015 - Revised and accepted: June 13, 2016

How to cite this article: Peres FG, Padovan LEM, Kluppel LE, Albuquerque GC, Souza PCU, Claudino M. Use of miniplates as a method for orthodontic anchorage: a case report. Dental Press J Orthod. 2016 Sept-Oct;21(5):95–102. DOI: http://dx.doi.org/10.1590/2177-6709.21.5.095-102.oar

Contact address: Marcela Claudino

Rua Carlos Cavalcanti 4748, Uvaranas; CEP: 84030-900 Ponta Grossa/PR Brazil E-mail: marcelaclaudino@hotmail.com

¹MSc in Implantology, Instituto Latino Americano de Pesquisa e Ensino Odontológico (ILAPEO), Curitiba, Paraná, Brazil.

²Professor of Implantology, Instituto Latino Americano de Pesquisa e Ensino Odontológico (ILAPEO), Curitiba, Paraná, Brazil.

³ Professor, Universidade do Estado do Amazonas (UEA), Department of Oral and Maxillofacial Surgery, Manaus, Amazonas, Brazil.

⁴DDS, Instituto Odontológico de Cirurgia e Prótese (IOCP), Bauru, São Paulo, Brazil.

⁵Professor, Universidade Estadual de Ponta Grossa (UEPG), Graduation Course, Ponta Grossa, Paraná, Brazil.

[»] The authors report no commercial, proprietary or financial interest in the products or companies described in this article.

[»] Patients displayed in this article previously approved the use of their facial and intraoral photographs.

INTRODUCTION

Orthodontic anchorage has been considered relevant in providing satisfactory clinical results. Initially, in conventional treatment, headgear and intraoral elastics are used to improve anchorage. However, these devices require patient's compliance, which can significantly influence treatment. In this context, temporary anchorage devices (TADs) have been developed to be used as direct adjuncts in orthodontic treatment, including conventional implants, titanium miniscrews, and bone miniplates. These devices have demonstrated favorable clinical results and have facilitated treatment of more complex orthodontic cases.²

Complex cases include patients with dental impaction. Conceptually, impacted teeth are the result of eruption impairment due to the presence of physical barriers in the tooth eruption pathway or altered position of the tooth germ. In a general context, tooth impaction affects about 20% of the population. However, when specific dental groups are assessed, prevalence rates demonstrate significant differences. For example, reduced rates of 0.08% and 0.01% are reported for impaction of mandibular first molars and second molars, respectively.³ Despite low prevalence, orthodontic treatment of these cases has a higher degree of complexity. Treatment options depend on the degree of tooth tipping, the position of third molars and the desired type of motion. Moreover, this treatment can be carried out by means of surgical or orthodontic procedures.4

As regards surgical alternatives, surgical repositioning is proposed as a therapeutic method for the treatment of impacted teeth. Although this procedure provides an immediate solution, complications, such as endodontic and periodontal impairment, have been reported.^{5,6} Orthodontic movement is also indicated for uprighting impacted molars achieved by means of fixed or removable appliances. 7,8,9 In this context, the establishment of a distal force component is difficult because of the presence of impacted third molars, mainly in adolescent patients. 10,11 In these cases, the applicability of skeletal anchorage optimizes orthodontic treatment and has advantages, such as decreased overall treatment time and effective anchorage with reduced aesthetic discomfort, when compared to extraoral anchorage. Occasionally, it allows orthodontic treatment previously thought to be impossible without surgery to be carried out. These devices also minimize the need for patient's compliance.^{1,12} However, disadvantages, such as surgical procedures for placement and removal of devices, as well as inflammation of surrounding soft tissues, have been reported.¹³

Based on the relevance of the use of TADs and the higher degree of complexity implied in treating surrounding patients with impacted mandibular second molars, the aim of this study was to present a case report regarding the applicability of temporary anchorage devices (TADs) in the orthodontic treatment of a patient with impacted mandibular second molars.

CASE REPORT

A 14 year-old boy with permanent dentition was referred for treatment after complaining of a need to correct dental position. Evaluation revealed a balanced facial growth pattern, convex profile and passive lip seal. Furthermore, the following were identified: dental alignment, Class I canine relationship and coinciding midlines (Figs 1, 2 and 3). Mandibular second molars were severely mesially tipped and semi-erupted; impacted third molars were also observed (Fig 4). Radiographic examination also revealed the presence of inflammatory cysts in the region of mandibular left second and third molars and in the region of maxillary left second and third molars. Thus, treatment planning was based on cysts enucleation and uprighting of mandibular second molars (#37 and #47) achieved by means of miniplates.

Treatment was initiated with enucleation of cysts. Subsequently, a miniplate for orthodontic anchorage was installed with an incision in the molar and premolar regions on both sides, and with raising of a mucoperiostal flap in the zygomatic bone region.

The miniplate (Neoortho, Curitiba, Brazil), 22.16 mm in lenght, 1 mm in thickness and 13.5-mm wide, was adapted on both sides of the maxilla. Fixation was performed with three screws (1.5 mm in diameter and 5 mm in length) on each side. After fixation and manual torque, the suture was performed with Monocryl 4-0 (Ethicon, São Paulo, Brazil). Mechanics was initiated after 15 days with orthodontic traction of mandibular second molars (#37 and #47).

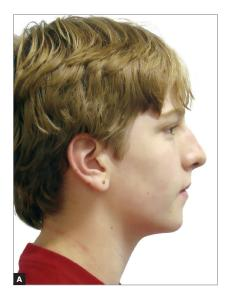



Figure 1 - Initial facial aspect: A) lateral and B) frontal.

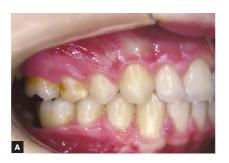

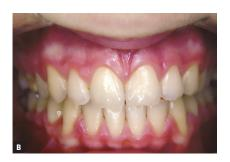

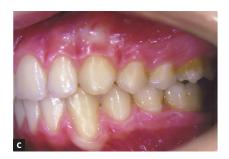

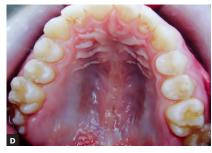

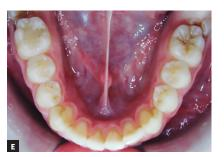

 $\label{eq:Figure 2-Initial clinical aspect: A) intraoral right side, B) intraoral frontal aspect, C) intraoral left side, D) occlusal maxillary aspect, and E) occlusal mandibular aspect.}$

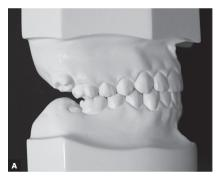

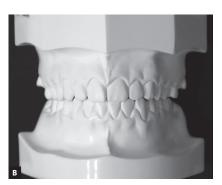

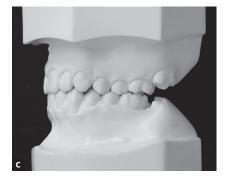

Figure 3 - Initial dental casts: A) Right side aspect, B) frontal aspect, C) left side aspect.

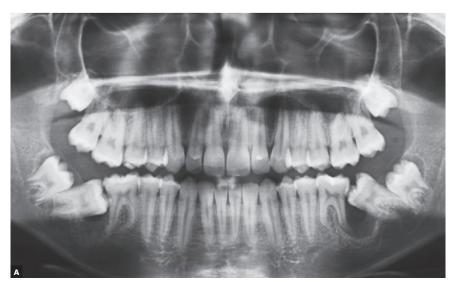

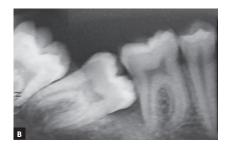

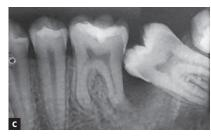

Figure 4 - Initial radiographic aspect: panoramic radiograph (A) and periapical radiographs of teeth #46 and #47 (B), and #36 and #37 (C).

Buttons were placed on the buccal surface of mandibular second molars, followed by placement of $\frac{1}{4}$ intermaxillary elastics with a force of 150 g (mouth closed) and approximately 200 g (mouth open). After five months, orthodontic miniplates were removed, since second

molars were in proper position for uprighting with cantilevers. After uprighting, mandibular third molars were extracted, totaling 37 months of treatment (Figs 5, 6, 7, 8, and 9). After orthodontic treatment completion, the patient was followed-up for two years (Fig 10).

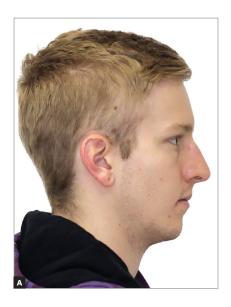



Figure 5 - Final facial aspect. A) lateral and B) frontal.

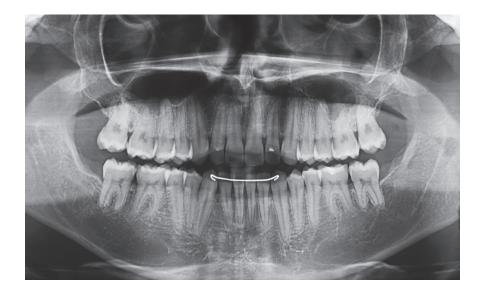

Figure 6 - Final radiographic aspect.

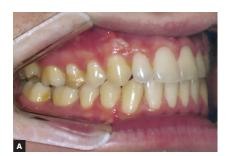

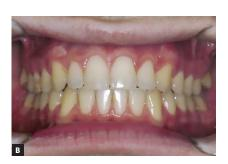

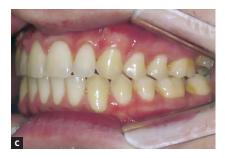

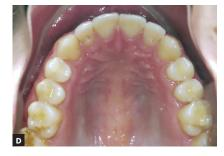

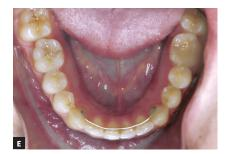

 $\label{eq:Figure 7-Final clinical aspect: A) intraoral right side, (B) intraoral frontal, C) intraoral left side, D) occlusal mandibular aspect, and E) occlusal maxillary aspect.}$

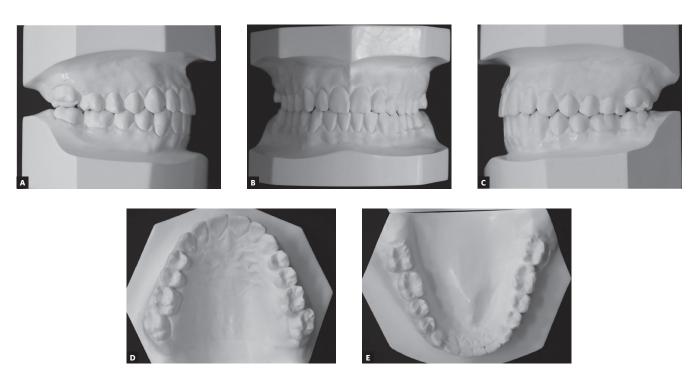

 $\textbf{Figure 8} \text{ - Final dental casts. (A) Right side aspect, (B) frontal aspect, (C) left side aspect, and (D, E) occlusal aspect. \\$

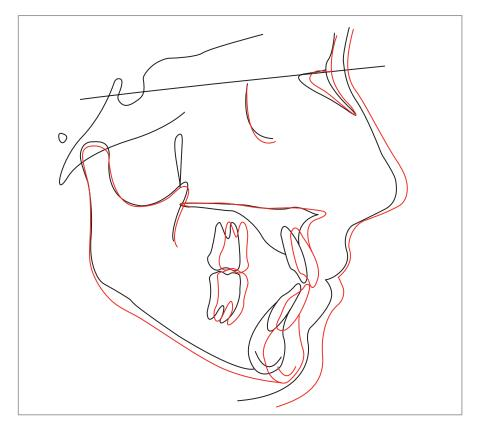

Figure 9 - Superimposition of initial (black) and final (red) cephalometric tracings.

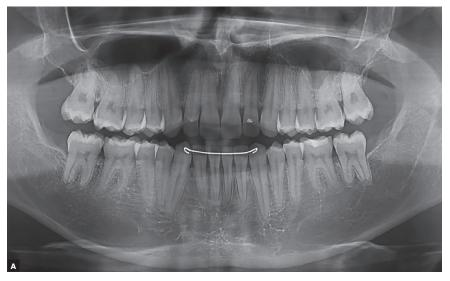

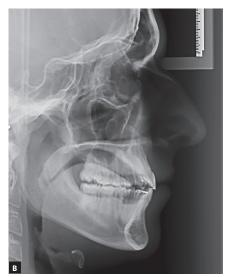

Figure 10 - Radiographic follow-up two years after orthodontic treatment completion

DISCUSSION

The case described in this study demonstrates a relatively unusual event, since the most common dental impaction is unilateral. ¹⁴ In this case, bilateral impaction was observed in the jaw in a male patient. Regardless of the treatment approach employed for impacted teeth, it is important that treatment be performed as soon as possible due to contact with adjacent teeth, which can result in root resorption, caries and periodontal diseases. ¹⁵

For molar uprighting, several options of mechanical approaches are described, namely: cantilevers, tip-back spring, NiTi wire, among others. 7,8,16 In the present case, the first approach employed for molar uprighting was the use of orthodontic elastics supported on miniplates in order to increase molar exposure in the oral cavity. As soon as possible, a cantilever was used to finish the movement. The cantilever is a segment of wire in which one end in inserted in a tube or bracket and the other end has just a point of contact. It was chosen in this case because, as a statistically determined system, 17,18 it generates a predictable force system. 16,18,19

The clinical results of the case reported herein demonstrate that the use of miniplates as anchorage devices was an efficient strategy for uprighting impacted second molars. The introduction of miniplate anchorage in Orthodontics was a great progress, since it minimizes the need for patient's compliance⁷ and allows for a more predictable orthodontic

movement. ²⁰⁻²³ Furthermore, the use of these devices enables the application of force from the distal side of the impacted molar. This application of force generates a counterclockwise moment, which allows movement control, thus promoting rapid disimpaction and crown distalization. ^{22,24} Despite yielding good treatment results, miniplates are not yet widely used, possibly due to the requirement of surgical procedures with a certain degree of complexity, as well as the need for subsequent orthodontic treatment.

In fact, the majority of case reports describe the use of screws or microscrews.²⁵⁻²⁸ However, in the present case, the use of miniplates was a precise, safe and simple method for skeletal anchorage. Moreover, it does not require complex movements and involvement of several teeth in the process.²⁷ Nevertheless, disadvantages over conventional devices are reported, including the need for surgical procedures, high cost, difficult cleaning, risk of infection and discomfort during the first days due to the size of the device²⁸. Thus, the use of these devices may be indicated for treatment of specific cases.

CONCLUSIONS

This case report demonstrates the applicability of miniplates for uprighting impacted second molars. Thus, the use of these devices may be used as an alternative to treat patients with impacted mandibular second molars.

REFERENCES

- Londa G. The anchorage quality of titanium microplates with short microscrews for orthodontic anchorage applications. J Orofac Orthop. 2005 Jan;66(1):67-77.
- Takaki T, Tamura N, Yamamoto M, Takano N, Shibahara T, Yasumura T, et al. Clinical study of temporary anchorage devices for orthodontic treatment: stability of micro/mini-screws and mini-plates: experience with 455 cases. Bull Tokyo Dent Coll. 2010;51(3):151-63.
- Valmaseda-Castellón E, De-la-Rosa-Gay C, Gay-Escoda C. Eruption disturbances of the first and second permanent molars: results of treatment in 43 cases. Am J Orthod Dentofacial Orthop. 1999 Dec:116(6):651-8.
- Mariano RC, Mariano L de C, de Melo WM. Deep impacted mandibular second molar: a case report. Quintessence Int. 2006 Nov-Dec;37(10):773-6.
- McAboy CP, Grumet JT, Siegel EB, Iacopino AM. Surgical uprighting and repositioning of severely impacted mandibular second molars. J Am Dent Assoc. 2003 Nov:134(11):1459-62
- Pogrel MA. The surgical uprighting of mandibular second molars. Am J Orthod Dentofacial Orthop. 1995 Aug;108(2):180-3.
- Aksoy AU, Aras S. Use of nickel titanium coil springs for partially impacted second molars. J Clin Orthod. 1998 Aug;32(8):479-82.
- Shapira Y, Borell G, Nahlieli O, Kuftinec MM. Uprighting mesially impacted mandibular permanent second molars. Angle Orthod. 1998 Apr;68(2):173-8.
- Sherwood KH, Burch JG, Thompson WJ. Closing anterior open bites by intruding molars with titanium miniplate anchorage. Am J Orthod Dentofacial Orthop. 2002 Dec;122(6):593-600.
- Gazit E, Lieberman M. A mesially impacted mandibular second molar. Treatment considerations and outcome: a case report. Am J Orthod Dentofacial Orthop. 1993 Apr;103(4):374-6.
- Fontenelle A. Limitations in adult Orthodontics. In: Melsen B. Current controversies in Orthodontics. Chicago: Quintessence; 1991. Cap 5, p. 147-79.
- Miyahira YI, Maltagliati LA, Siqueira DF, Romano R. Miniplates as skeletal anchorage for treating mandibular second molar impactions. Am J Orthod Dentofacial Orthop. 2008 July;134(1):145-8.
- Chen YJ, Chang HH, Lin HY, Lai EH, Hung HC, Yao CC. Stability of miniplates and miniscrews used for orthodontic anchorage: experience with 492 temporary anchorage devices. Clin Oral Implants Res. 2008 Nov;19(11):1188-96.

- Wellfelt B, Varpio M. Disturbed eruption of the permanent lower second molar: treatment and results. ASDC J Dent Child. 1988 May-Jun;55(3):183-9.
- Vedtofte H, Andreasen JO, Kjaer I. Arrested eruption of the permanent lower second molar. Eur J Orthod. 1999 Feb;21(1):31-40.
- Sakima T, Martins LP, Sakima MT, Terada HH, Kawakami RY, Ozawa TO.
 Alternativas mecânicas na verticalização de molares. Sistemas de força liberados pelos aparelhos. Rev Dental Press Ortod Ortop Facial. 1999 Jan-Feb; 4(1):79-100.
- Melsen B, Fiorelli G, Bergamini A. Uprighting of lower molars. J Clin Orthod. 1996 Nov: 30(11):640-5
- Melo AC, Duarte da Silva R, Shimizu RH, Campos D, Andrighetto AR. Lower molar uprighting with miniscrew anchorage: direct and indirect anchorage. Int J Orthod Mitwaukee. 2013 Falt;24(3):9-14.
- Romeo DA, Burstone CJ. Tip-back Mechanics. Am J Orthod. 1977 Oct:72(4):414-21
- 20. Sherwood KH, Burch J, Thompson W. Intrusion of supererupted molars with titanium miniplate anchorage. Angle Orthod. 2003 Oct;73(5):597-601.
- Sugawara J, Nishimura M. Minibone plates: the skeletal anchorage system. Semin Orthod. 2005 Aug;11(2):47-56.
- 22. Park HS, Kyung HM, Sung JH. A simple method of molar uprighting with microimplant anchorage. J Clin Orthod. 2002 Oct; 36(10):592-6.
- 23. Melsen B. Overview mini-implants: where are we? J Clin Orthod. 2005 Sept;39(9):539-47.
- Giancotti A, Arcuri C, Barlattani A. Treatment of ectopic mandibular second molar with titanium miniscrews. Am J Orthod Dentofacial Orthop. 2004 July;126(1):113-7.
- Giancotti A, Muzzi F, Santini F, Arcuri C. Miniscrew treatment of ectopic mandibular molars. J Clin Orthod. 2003 July;37(7):380-3.
- Kanomi R. Mini-implant for orthodontic anchorage. J Clin Orthod. 1997 Nov;31(11):763-7.
- Majourau A, Norton LA. Uprighting impacted second molars with segmented springs. Am J Orthod Dentofacial Orthop. 1995 Mar;107(3):235-8.
- Choi BH, Zhu SJ, Kim YH. A clinical evaluation of titanium miniplates as anchors for orthodontic treatment. Am J Orthod Dentofacial Orthop. 2005 Sept;128(3):382-4.