Original Article



# **Dermatologic Aspects of Fabry Disease**

Journal of Inborn Errors of Metabolism & Screening 2016, Volume 4: 1–7 © The Author(s) 2016 DOI: 10.1177/2326409816661353 iem.sagepub.com

\$SAGE

Paula C. Luna, MD<sup>1,2</sup>, Paula Boggio, MD<sup>2</sup>, and Margarita Larralde, MD, PhD<sup>1,2</sup>

#### **Abstract**

Isolated angiokeratomas (AKs) are common cutaneous lesions, generally deemed unworthy of further investigation. In contrast, diffuse AKs should alert the physician to a possible diagnosis of Fabry disease (FD). Angiokeratomas often do not appear until adolescence or young adulthood. The number of lesions and the extension over the body increase progressively with time, so that generalization and mucosal involvement are frequent. Although rare, FD remains an important diagnosis to consider in patients with AKs, with or without familial history. Dermatologists must have a high index of suspicion, especially when skin features are associated with other earlier symptoms such as acroparesthesia, hypohidrosis, or heat intolerance. Once the diagnosis is established, prompt screening of family members should be performed. In all cases, a multidisciplinary team is necessary for the long-term follow-up and treatment.

### **Keywords**

Fabry disease, angiokeratomas, lysosomal storage disorders

## Introduction

Fabry disease (FD, also known as Anderson-Fabry disease or angiokeratoma corporis diffusum [ACD]) is a rare X-linked disease caused by the partial or complete deficiency of a lysosomal enzyme,  $\alpha$ -galactosidase A ( $\alpha$ -Gal A), responsible for the catabolism of neutral sphingolipids. These nonmetabolized substrates accumulate in the lysosomes of different cells (predominantly in the endothelial cells) along the whole organism. It is a multisystemic and progressive disease with a great clinical heterogenicity, with classical and mild late-onset phenotypes. It is highly penetrant in males, with a variable expressivity in females. It is a rare disease with calculated incidence of 1:40.000 for the classical variant. The skin harbors 1 cardinal symptom: angiokeratomas (AKs).

# **Dermatologic Manifestation**

## Angiokeratoma Corporis Diffusum

The term AKs describes a heterogenous group of lesions characterized by the presence of vascular hyperkeratotic papules. They are mainly divided into 2 groups: localized and generalized.<sup>1</sup>

Localized AK includes AKs of Fordyce, AKs of Mibelli, solitary AK, naeviforme AK,<sup>3-5</sup> and AK of the tongue.<sup>6</sup> These lesions show a distinct clinical appearance while sharing histopathologic findings described in Table 1.

Diffuse AKs are characterized by the presence of multiple lesions that affect more than 1 area of the skin. Although any region of the skin can be affected, lesions usually localize to the bathing suit area (from the umbilicus to the upper thighs); this phenotype is known as ACD. This type of AKs, previously considered a synonym of FD, has also been described in several other lysosomal storage diseases<sup>7-11</sup>(Table 2) and exceptionally in other systemic conditions. The rare occurrence of the ACD phenotype with no underlying diseases or metabolic alterations has also been described. This type is known as idiopathic ACD or "ACD with no known underlying enzyme alteration." The occurrence of cases of idiopathic ACD with a familiar trait raises the issue that there might be an unknown underlying genetic disease. 16-19

Angiokeratomas in FD are found in a high percentage of patients: 90% of males and 75% of females.<sup>20</sup> In hemizygous patients, lesions began to appear around the age of 5 to 8 years, although at that age, they usually go unnoticed or

Received February 13, 2016, and in revised form April 14, 2016. Accepted for publication May 30, 2016.

#### **Corresponding Author:**

Paula Luna, Avenida Pueyrredón 1640, CIII8AAT Buenos Aires, Argentina. Email: paulacarolinaluna@gmail.com



Dermatology Department, Hospital Alemán, Buenos Aires, Argentina

<sup>&</sup>lt;sup>2</sup> Dermatology Department, Hospital General de Agudos J. M. Ramos Mejia, Buenos Aires, Argentina

Table I. Different Types of Angiokeratomas.

Туре	Age	Sex	Clinical Aspect	Body Site	Trigger	Hereditary	Association
Fabry	5 to 12	Both, predominantly in males	Multiple, clustered red to black papules, do not blanch with pressure. Older lesions become warty	Any part of the body, especially the bathing trunk area	No	Yes, X-linked	Acroparesthesias, heart and renal failure, stroke, cornea verticillata, etc
Mibelli	10 to 15	Both, more frequent in female	Few warty, dark red papules	Lateral aspect and dorsa of fingers and toes, hands and feet	Cold	Yes, AD	History of acrocyanosis and chilblains
Fordyce	>60	Male, rare female	Multiple warty, vascular lesions	Scrotum, rarely vulva	No	No	Local venous hypertension
Solitary papular	2nd to 4th decade	Both	Few dark red warty papules (2-10 mm)	Any part of the body, mainly in lower extremities	Trauma	No	No
Tongue	Adults	Both	Ventral tongue mainly, also dorsum	Tongue	No	No	Fabry, fucosidosis, or nonassociated to other diseases
Circumscriptum (verrucous hemangioma)	Congenital (rarely may appear later in life)	Both	Single dusky purple plaque. Tends to the zosteriform configuration	Lower legs or foot	No	No	Bleed easy when traumatized. Vascular malformations, Cobb syndrome

Abbreviation: AD, Atosomal Dominant.

misdiagnosed, mostly when they are isolated (Figure 1).<sup>21,22</sup> Lesions usually appear as minute, isolated red to black papules that do not blanch with pressure. As disease progresses, they tend to group and turn more verrucous. The most characteristic localization is the bathing trunk area (gluteal, genital and periumbilical areas, lower abdomen, and upper part of the thighs; Figures 2-4).<sup>23-25</sup> Isolated lesions might also be found over the chest, hands and feet, axillae, extensor surface of the arms, elbows (Figure 5), and along the spine (suggesting trauma might act as a trigger in some areas, the Köebner phenomenon).<sup>1</sup> There seems not to be a correlation between the severity of the disease and the extension of the AKs, the mutation, or the amount of residual enzyme.<sup>26</sup>

Female patients show a great clinical heterogeneity; some may show a full-blown disease and AKs mainly in the bathing trunk area, such as male patients, whereas others show few scattered telangiectatic lesions.<sup>27</sup> Although the literature reports a low frequency of vulvar lesions, in our experience, they are not so infrequent but they might usually be subtle and easily missed (Figures 6 and 7). There are several differential diagnosis of AKs.<sup>28-30</sup> When lesions are few with a highly verrucous component, they can be misinterpreted as viral warts. Their vascular origin of these lesions may be confused with petechiae, cherry angiomas, capillary aneurisms, pyogenic granulomas, eruptive angiomas,<sup>31</sup> or even Schonlein-Henoch

purpura.<sup>32</sup> Dermoscopy might be useful to recognize AKs, showing a well-limited red to black lesion with grouped vascular lacunae and some hyperkeratosis.<sup>33</sup> From a practical point of view when assessing patients with multiple AKs, the umbilicus should always be evaluated for lesions inside the navel, given their presence is highly evocative of FD (Figure 8). On the other hand, genitals should be completely evaluated both in males and females. Lesions over the dorsum of the penis (not only over the scrotum) might be a sign that help differentiate from the most common and benign Fordyce AK. In females, vulvar AKs might be easily unnoticed, as they are usually asymptomatic and most patient's lesions are quite subtle. Rare reports of male adults with few lesions, but with suggestive personal or family history, have been previously published,<sup>34</sup> raising the need to rule out FD even in patients with scattered cutaneous lesions in the correct clinical context. Under the light microscope, histopathologic findings are similar in all AKs, showing numerous dilated and congestive capillaries with thin walls in the papillary dermis underlying an epidermis that shows different degrees of acanthosis and orthokeratosis.<sup>35</sup> Due to technical issues, the recognition of the lysosomal deposits in these types of biopsies is very difficult. It is worth mentioning that not all the lesions show hyperkeratosis, with some biopsies only revealing vascular dilation, more similar to cherry angiomas or telangiectasias. 36 For these reasons,

Luna et al 3

Table 2. Differential diagnosis of Angiokeratoma Corporis Diffusum.

Group	Name and Gene	Enzyme Deficiency	Clinical Findings	Dermatological Findings	
Sphingolipidoses	Fabry	α-Galactosidase A	Acroparesthesias, Heart and renal failure, stroke, and cornea verticillata	Angiokeratoma corporis diffusum, telangiectasias, hypo-anhidrosis, and lymphoedema	
	GM1, gangliosidosis	β-Galactosidase Facial dysmorphism, hematologic signs. mental retardation and organomegaly		Angiokeratoma corporis diffusum	
Glycoproteinoses	Aspartylglucosaminuria	Aspartylglucosaminidase	Coarse facies, macroglosia, organomegaly, ocular findings, and cardiac valves involvement	Angiokeratoma corporis diffusur facial angiofibromas, oral fibromatosis, and leucokeratosis	
	Fucosidosis	α-Fucosidase	Mental retardation, coarse facies, growth retardation, recurrent respiratory infections, dysostosis multiplex, and visceromegaly	Angiokeratoma corporis diffusum, widespread telangiectasias, acrocyanosis, purple transversal distal nail bands, increased vasculature in hands and feet, and sweating abnormalities	
	$\beta$ -Mannosidosis	$\beta$ -Mannosidase	Mental retardation, neuropathy, hearing loss, and recurrent infections	Angiokeratoma corporis diffusum and bathing trunk area	
	Sialidosis II	Neuraminidase	Mental retardation, dysostosis multiplex, vacuolated lymphocytes, and subtle coarse facial features	Angiokeratoma corporis diffusum	
Multiple enzyme deficiency	Galactosialidosis	β-Galactosidase and neuraminidase	0 0 7		
	Kanzaki	$\begin{array}{c} \alpha\text{-}N\text{-}Acetylgalactosaminidase} \\ (\alpha\text{-}NAGA) \end{array}$	Mental retardation, coarse facial features, ocular signs, hearing loss, and neuropathy	bathing trunk area  Angiokeratoma corporis diffusum over the entire body, more dense on the bathing trunk area, axillae and breasts.  Telangiectasias on lips and oral mucosa.	
	Idiopathic		None	Angiokeratoma corporis diffusum	

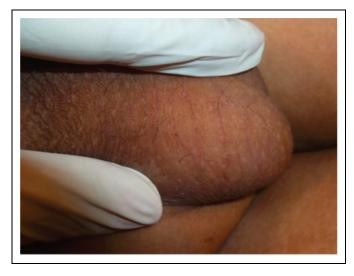

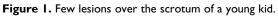

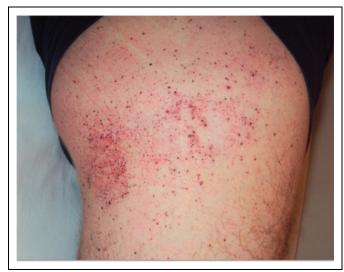

Figure 2. Lateral aspect of the thigh.

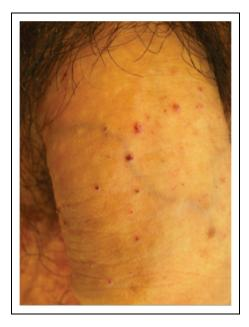

Figure 3. Few lesions over the penis of a severely affected patient.

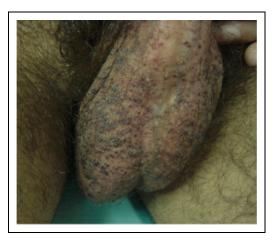

Figure 4. Widespread keratotic lesions over the scrotum.

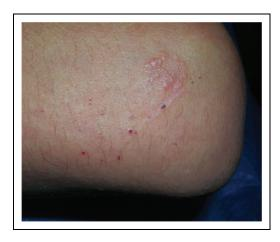

Figure 5. Lesions over the elbow (Köebner phenomenon).

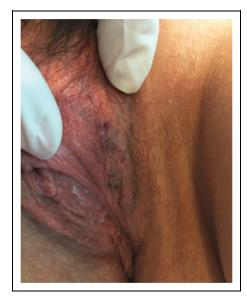

Figure 6. Multiple vulvar lesions.

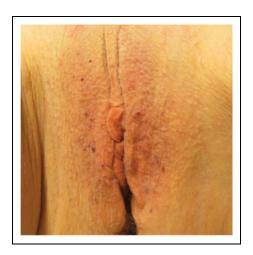

Figure 7. Few vulvar lesions.

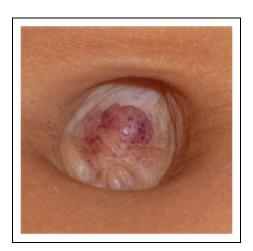

Figure 8. Umbilical papules.

Luna et al 5

further evaluation should be performed when other clinically significant signs are present. Characteristic electron-dense concentric or lamellar (zebra-like) inclusion bodies (with alternating light- and dark-staining bands) are evident under the electron microscope. These inclusion bodies can also be recognized in clinically normal skin. <sup>37,28</sup> They are especially evident in the eccrine sweat glands.

# **Other Cutaneous Findings**

## **Oral Manifestations**

More than one-third of patients develop oral lesions. Angiokeratomas and telangiectasias can be found in the lips and intraorally,<sup>38</sup> specially in the anterior buccal mucosa. The tongue might also develop glossitis, fissures, and erythematous papillae. Xerostomia is a usual complain.

## Raynaud Phenomenon

The presence of episodical color changes (pallor and cyanosis) on the acral extremities, mainly secondary to the exposure to cold and in the absence of lupus and scleroderma or antinuclear antibodies, has been recently described in up to 13% of patients with FD. Germain et al evaluated the presence of this symptom in 207 patients with FD reporting this phenomenon in 28 cases. This finding was noticed both in female and male patients and was independent of the mutation and the presence and amount of AKs, expanding the phenotype of vasculopathy observed in patients with FD.<sup>39</sup>

#### Hypohidrosis or Anhidrosis

Hypohidrosis or anhidrosis is a frequent manifestation in hemizygous adults with FD (53%-93% of patients) and not so frequent in female patients (17%-28%). 40-42 It usually starts early, during childhood or adolescence, 43 and leads to dry skin, heat intolerance, or fever of unknown origin, (due to the inability to sweat and eliminate heat transepidermically). The pathophysiology is thought to be due to the accumulation of nondegraded substances in the peripheric nerves and the endothelial deposits of the vessels surrounding the eccrine glands and the eccrine cells, as well as an abnormal autonomic nerve response.

## Lymphedema

Lymphedema of the lower legs is another cutaneous finding in some patients with FD. It is thought to be due to the direct deposit of sphingolipids in lymphatic vessels with a fragmentation of the microlymphatic net (as demonstrated by Amann-Vesti et al by fluorescence microlymphography).<sup>44</sup>

## Hair Alterations

Hypotrichosis and sparse, fine facial hair have been typically described in patients with FD. It seems to be more accentuated

in the lower legs. One report of "hard and thick scalp hair" failed to demonstrate the deposit of sphingolipids in the hair bulb, but suggested that the hair alterations could be due to the indirect effect of the microvessel disturbances and a secondary micronutrient deficiency.<sup>45</sup>

#### Facial Features

Although facial dysmorphism is usually important in most lysosomal storage disorders, facial features in patients with FD have been historically considered unrevealing. He more recent evaluation of patients has allowed the recognition of certain minor facial abnormalities such as periorbital fullness, prominent lobules of the ears, bushy eyebrows, recessed forehead, pronounced nasal angle, generous nose/bulbous nasal tip, full lips, coarse features, and prognathism, among others, in both male and female patients with FD.

## Other Skin Findings in Histopathology

The skin is a very accessible organ where to perform a biopsy if we compare it with other sites such as the kidney or heart. Repeated skin biopsies performed in patients in 1 trial performed by Thurberg et al<sup>48</sup> allowed the assessment of enzyme replacement therapy (ERT) effects (agalsidase- $\beta$  1 mg/kg every 2 weeks) in the substrate clearance of the superficial capillary endothelium, showing an excellent response.

## **Diagnosis**

A thorough discussion of the diagnostic methods of FD is beyond the scope of this article, but some points are worth mentioning. Definite diagnosis requires the demonstration of low  $\alpha$ -Gal A activity in plasma, serum or leukocytes, and in dried blood spots on the filter paper. <sup>27,49,50</sup> As female patients have variable enzymatic activities, with a great amount of patients showing normal activity, the diagnosis should be confirmed with the detection of the pathogenic mutation. <sup>51</sup>

#### **Treatment**

The many different debilitating symptoms of FD demand a multidisciplinary evaluation that involves the primary caregiver, as well as experienced nephrologists, cardiologists, dermatologists, and neurologists. 1,52-54

A specific treatment (ERT) is available for eligible patients and has shown to be safe and effective. <sup>55,56</sup> It will be discussed in-depth elsewhere in this supplement.

The nonspecific treatment of cutaneous lesions includes different types of destructive measures such as cryotherapy, electrocoagulation, or excisional surgery. However, the treatment of choice is laser therapy (neodymium YAG, pulsed dye, KTP 532 nm, copper, argon, candela V, or beam laser). <sup>1,57,58</sup> It should be taken into account that lesions may continue appearing even under specific treatment in some patients, so a palliative measure should be offered when cutaneous manifestations show an impact in the quality of life.

#### **Declaration of Conflicting Interests**

The author(s) declared no potential conflicts of interest with respect to the research, authorship, and/or publication of this article.

#### **Funding**

The author(s) received no financial support for the research, authorship, and/or publication of this article.

#### References

- Larralde M, Luna PC. Chapter 136: Fabry disease. In: Goldsmith W, Gilchrest K, Paller AS, Leffell DJ, eds. *Fitzpatrick's Dermatology in General Medicine*. 7th ed. Mc Graw Hill Medical Publishing Division; 2007:1281-1288.
- Hauser AC, Lorenz M, Sunder-Plassmann G. The expanding clinical spectrum of Anderson-Fabry disease: a challenge to diagnosis in the novel era of enzyme replacement therapy. *J Intern Med*. 2004;255(6):629-636.
- 3. Schiller PI, Itin PH. Angiokeratomas, an update. *Dermatology*. 1996;193(4):275-282.
- Mittal R, Aggarwal A, Srivastava G. Angiokeratoma circumscriptum: a case report and review of the literature. *Int J Dermatol*. 2005;44(12):1031-1034.
- 5. O'Mahony C, Franks A, Llewellyn R. Angiokeratomas—when is a few too many? *Int J STD AIDS*. 2014;25(5):378-379.
- Yaqoob N, Ahsan A, Ahmed M, et al. Angiokeratoma of tongue: a series of 14 cases. J Pak Med Assoc. 2006;56(6):285-287.
- 7. Fleming C, Rennie A, Fallowfield M, McHenry PM. Cutaneous manifestations of fucosidosis. *Br J Dermatol*. 1997;136(4): 594-597.
- Vargas-Diez E, Chabas A, Coll MJ, Sánchez-Pérez J, García-Díez A, Fernández-Herrera JM. Angiokeratoma corporis diffusum in a Spanish patient with aspartylglucosaminuria. *Br J Dermatol*. 2002;147(4):760-764.
- Kanitakis J, Allombert C, Doebelin B, et al. Fucosidosis with angioqueratoma. Inmunohistochemical and electronmicroscopic study of a new case and literature review. *J Cutan Pathol*. 2005;32(7):506-511.
- Kawachi Y, Matsu-ura K, Sakuraba H, Otsuka F. Angiokeratoma corporis diffusum associated with galactosialidosis. *Dermatology*. 1998;197(1):52-54.
- 11. Yasuike R, Nakai N, Komori S, Katoh N. Angiokeratoma corporis diffusum in the absence of metabolic disorders: a case report and mini-review of the published work. *J Dermatol*. 2013;40(8): 668-669.
- Gil-Mateo MP, Miquel FJ, Velasco AM, Pitarch A, Fortea JM, Aliaga A. Widespread angiokeratomas and tuberous sclerosis. *Br J Dermatol.* 1996;135(2):280-282.
- 13. Shannon PL, Ford MJ. Angiokeratomas in juvenile dermatomyositis. *Pediatr Dermatol*. 1999;16(6):448-451.
- 14. Sodaifi M, Aghaei S, Monabati A. Cutaneous variant of angiokeratoma corporis diffusum associated with angiokeratoma circumscriptum. *Dermatol Online J*, 2004;10(1):20.
- 15. Han F, Wang P, Li Z, et al. Angiokeratoma corporis diffusum in a patient with Hodgkin lymphoma: a new paraneoplastic skin manifestation? *Br J Dermatol*. 2013;168(6):1351-1353.

- Fimiani M, Mazzatenta C, Rubegni P, Andreassi L. Idiopathic angiokeratoma corporis diffusum. *Clin Exp Dermatol*. 1997; 22(4):205-206.
- Laxmisha C, Thappa DM, Karthikeyan K. Cutaneous variant of angiokeratoma corporis diffusum. *Dermatol Online J.* 2003;9(1): 13.
- 18. Kelly B, Kelly E. Angiokeratoma corporis diffusum in a patient with no recognizable enzyme abnormalities. *Arch Dermatol*. 2006;142(5):615-618.
- 19. Lipsker D, Kieffer C, Nojavan H, Doray B, Cribier B. Familial ACD with no recognizable enzyme abnormalities. *Arch Dermatol.* 2006;142(11):1509.
- MacDermot KD, Holmes A, Miners AH. Anderson-Fabry disease: clinical manifestations and impact of disease in a cohort of 98 hemizygous males. *J Med Genet*. 2001;38(11):750-760.
- 21. Ries M, Gupta S, Moore DF. Pediatric Fabry disease. *Pediatrics*. 2005;115(3);e344-355.
- Choudhury S, Meehan S, Shin HL. Fabry disease: an atypical presentation. *Pediatr Dermatol*. 2005;22(4):334-337.
- 23. Mohrenschlager M, Henkel V, Ring J. Fabry disease: more than angiokeratomas. *Arch Dermatol*. 2004;140(12):1526-1528.
- 24. Möhrenschlager M, Braun-Falco M, Ring J, Abeck D. Fabry disease: recognition and management of cutaneous manifestations. *Am J Clin Dermatol.* 2003;4(3):189-196.
- 25. Tokuriki A, Kiyohara T, Kumakiri M. Electron-microscopy of cherry haemangioma in the early diagnosis of Fabry disease. *Acta Derm Venereol*. 2013;93(4):471-472.
- Kim DH, Kim SY, Im M, Lee Y, Seo YJ, Lee JH. A novel frameshift mutation of galactosidase-alpha in Fabry disease restricted to dermatologic manifestations. *Ann Dermatol*. 2013;25:95-98.
- 27. Larralde M, Boggio P, Amartino H, Chamoles N. Fabry disease: a study of 6 hemizygous men and 5 heterozygous women with emphasis on dermatologic manifestations. *Arch Dermatol*. 2004; 140(12):1440-1446.
- 28. Zampetti A, Orteu CH, Antuzzi D, et al. Angiokeratoma: decision-making aid for the diagnosis of Fabry disease. *Br J Dermatol*. 2012;166(4):712-720.
- Guinovart RM, Bielsa I, Pintos-Morell G, Ferrándiz C. Fabry disease and the clinical spectrum of angiokeratomas. *Actas Der-mosifiliogr*. 2013;104(3):261-263.
- 30. Möhrenschlager M, Henkel V, Ring J, Angiokeratomas, Fabry disease and enzyme replacement therapy: still a challenge. *Br J Dermatol*. 2005;152(1):178-179.
- 31. Della Giovanna P. Del angioqueratoma a la enfermedad de Fabry. *Dermatologia Argent*. 2004;10(4):263-269.
- 32. Kim JH, Han DH, Park MY, et al. Fabry disease previously diagnosed as Henoch-Schonlein purpura. *Korean J Intern Med.* 2015; 30(6):925-927.
- 33. Zaballos P, Daufi C, Puig S, et al. Dermoscopy of solitary angiokeratomas, a morphological study. *Arch Dermatol.* 2007;143(3): 318-325.
- 34. Corry A, Feighery C, Alderdice D, Stewart F, Walsh M, Dolan OM. A family with Fabry disease diagnosed by a single angio-keratoma. *Dermatol Online J.* 2011;17(4):5.
- 35. Weedon D. Tumores de los anexos cutáneos. En Piel Patología de Weedon. *Marbán Libros*; 2002. Vol 2:735-736.

Luna et al 7

 Weidemann F, Strotmann JM, Breunig F, et al. Misleading terms in Anderson-Fabry disease. Eur J Clin Invest. 2008;38(3):191-196.

- 37. Boggio P, Luna PC, Abad ME, Larralde M. Fabry disease. *An Bras Dermatol*. 2009;84(4):367-376.
- Baccaglini L, Schiffmann R, Brennan MT, et al. Oral and craniofacial findings in Fabry's disease: a report of 13 patients. *Oral* Surg Oral Med Oral Pathol Oral Radiol Endod. 2001;92(4): 415-419.
- Germain D, Atanasiu OI, Akrout-Marouene J, Benistan K. Raynaud's phenomenon associated with Fabry disease. *J Inherit Metab Dis.* 2015;38(2):367-368.
- 40. Orteu CH, Jansen T, Lidove O, et al. Fabry disease and the skin: data from FOS, the Fabry outcome survey. *Br J Dermatol*. 2007; 157(2):331-337.
- 41. Lidove O, Jaussaud R, Aractingi S. Dermatological and soft-tissue manifestations of Fabry disease: characteristics and response to enzyme replacement therapy. In: Mehta A, Beck M, Sunder-Plassmann G, eds. Fabry Disease: Perspectives from 5 Years of FOS. Oxford, United Kingdom: Oxford PharmaGenesis; 2006;24:233-240.
- Galanos J, Nicholls K, Grigg L, Kiers L, Crawford A, Becker G. Clinical features of Fabry's disease in Australian patients. *Inter Med J.* 2002;32(12):575-584.
- 43. Jung SE, Kim YC. Hypohidrosis: an early clue in the diagnosis of Fabry disease. *Clin Exp Dermatol*. 2015;40(4):444-445.
- 44. Amann-Vesti BR, Glitzelmann G, Widmer U, Bosshard NU, Steinmann B, Koppensteiner R. Severe lymphatic microangiopathy in Fabry disease. *Lymphat Res Biol.* 2003;1(3):185-189.
- Tabata H, Yamakage A, Yamazaki S. Hair abnormality of Fabry disease. Int J Dermatol. 1996;35:576-378.
- 46. Cox-Brinkman J, Vedder A, Hollak C, et al. Three-dimensional face shape in Fabry disease. *Eur J Hum Genet*. 2007;15(5): 535-542.
- Ries M, Moore DF, Robinson CJ, et al. Quantitative dysmorphology assessment in Fabry disease. *Genet Med.* 2006;8(2):96-101.
- 48. Thurberg B, Byers R, Granter S, Phelps R, Gordon RE, O'Callaghan M. Monitoring the 3-year efficacy of enzyme replacement

- therapy in Fabry disease by repeated skin biopsies. *J Invest Dermatol*. 2004;122(4):900-908.
- Desnick RJ, Brady R, Barranger J, et al. Fabry disease, an underrecognized multisystemic disorder: expert recommendations for diagnosis, management, and enzyme replacement therapy. *Ann Intern Med.* 2003;138(4):338-346.
- Linthorst G, De Rie M, Tjiam K, Aerts J, Dingemans KP, Hollak CE. Misdiagnosis of Fabry disease: importance of biochemical confirmation of clinical or pathological suspicion. *Br J Dermatol*. 2004;150(3):575-577.
- Ries M, Schiffmann R. Fabry disease: angiokeratoma, biomarker and the effect of enzyme replacement therapy on kidney function. *Arch Dermatol.* 2005;141(7):904-905.
- Consenso de Médicos de AADELFA y GADYTEF, Neumann P, Antongiovanni N, Fainboim A, et al. Guidelines for diagnosis, monitoring and treatment of Fabry disease. *Medicina (B Aires)*. 2013;73(5):482-494.
- 53. Politei JM, Cabrera G, Amartino H, et al. Fabry disease in Argentina: an evaluation of patients enrolled in the Fabry Registry. *Int J Clin Pract*. 2013;67(1):66-72.
- Eng MC, Germain DP, Banikazemi M, et al. Fabry disease: guidelines for the evaluation and management of multi-organ system involvement. *Genet Med.* 2006;8(9):539-548.
- Banikazemi M, Bultas J, Waldek S, et al. Fabry Disease Clinical Trial Study Group. Agalsidase-beta therapy for advanced Fabry disease: a randomized trial. *Ann Intern Med.* 2007;146(2):77-86.
- Thurberg BL, Rennke H, Colvin RB, et al. Globotriaosylceramide accumulation in the Fabry kidney is cleared from multiple cell types after enzyme replacement therapy. *Kidney Int.* 2002;62(6): 1933-1946.
- 57. Morais P, Santos AL, Baudrier T, Mota AV, Oliveira JP, Azevedo F. Angiokeratomas of Fabry successfully treated with intense pulsed light. *J Cosmet Laser Ther*. 2008;10(4):218-222.
- Lapins J, Emtestam L, Marcusson JA. Angiokeratomas in Fabry's disease and Fordyce's disease: successful treatment with copper vapour laser. *Acta Derm Venereol*. 1993;73(2): 133-135.