

# HEMATOLOGY, TRANSFUSION AND CELL THERAPY

#### www.htct.com.br

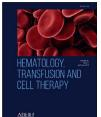

# **Case Report**

# First immediate transfusion at a prehospital environment in Latin America: A case report



Lucas Certain ( <sup>a</sup>,\*, João Vitor Cerávolo Rostirola <sup>b</sup>, Juliana Silva Pereira <sup>b</sup>, Gabriela Cerávolo Rostirola <sup>b</sup>, Barbara Canto Estevam <sup>b</sup>, Carla Caroline Aguiar Vieira <sup>b</sup>, Israel da Silva <sup>a</sup>, Jussara Aparecida Rodrigues da Silva <sup>c</sup>, Juliana de Cássia Schevenin <sup>d</sup>, Ana Barbara Regiani de Oliveira <sup>d</sup>, Amanda Bonamichi Franceli <sup>d</sup>, Camila Emanuele Camargo Lisboa <sup>d</sup>, Bruno Deltreggia Benites <sup>e</sup>

<sup>a</sup> Serviço de Atendimento Móvel de Urgência (SAMU — 192), Bragança Paulista, SP, Brazil

<sup>b</sup> Universidade São Francisco (USF), Bragança Paulista, SP, Brazil

<sup>c</sup> Hemonúcleo - Hospital Universitário São Francisco de Assis (HUSF) Bragança Paulista, SP, Brazil

<sup>d</sup> Secretaria Municipal de Saúde, Bragança Paulista, SP, Brazil

<sup>e</sup> Centro de Hematologia e Hemoterapia, Universidade Estadual de Campinas (Hemocentro Unicamp), Campinas, SP, Brazil

#### ARTICLE INFO

Article history: Received 27 June 2021 Accepted 10 August 2021 Available online 26 November 2021

#### Introduction

According to the World Health Organization, trauma from external causes remains the major cause of death and disability among people aged from 5 to 29 years old.<sup>1</sup> In order to reestablish hemodynamic stability and adequate hemostasis of these patients, without the dilutional effects of infusing large volumes of crystalloids, the concept of hemostatic resuscitation was developed.<sup>2</sup>

The purpose of this report is to discuss a case in which hemostatic resuscitation was performed quickly, resulting in a good macro-hemodynamic response of the patient at the first prehospital transfusion service in Latin America.

### **Case report**

A 49-year-old female patient and her son suffered a motorcycle-light pole collision in Bragança Paulista, a city in the inner part of the state of São Paulo, in the southeastern region of Brazil. The patient was on the back of the motorcycle and five minutes after the crash, when the Prehospital Emergency Care arrived at the scene, she was next to the light pole, on a

 <sup>\*</sup> Corresponding author at: Mobile Emergency Service (SAMU – 192), Rua Santi Joanni Baptista, 200, Hípica Jaguary, Bragança Paulista, SP Brazil, CEP: 12926-449.

E-mail address: lucas\_certain@hotmail.com (L. Certain). https://doi.org/10.1016/j.htct.2021.08.007

<sup>2531-1379/© 2021</sup> Associação Brasileira de Hematologia, Hemoterapia e Terapia Celular. Published by Elsevier España, S.L.U. This is an open access article under the CC BY-NC-ND license (http://creativecommons.org/licenses/by-nc-nd/4.0/).

left lateral decubitus. The driver was stable and had no important physical injuries, while the reported patient presented heavy sweating, clammy skin, lightheadedness and an absent radial pulse. The safety of the prehospital care providers was ensured and the Prehospital Trauma Life Support (PHTLS<sup>TM</sup>) XABCDE protocol was performed.

On physical examination, there were no signs of external bleeding. She had pervious airways and spinal motion restriction with a semi rigid cervical collar and a scoop stretcher was performed. Her oxygen saturation was 90% (in ambient air) and at examination there were vesicular breath sounds with fine crackles and fractures of several ribs in the left thoraco-abdominal transition. The patient had pale skin, sweating and cold extremities, capillary refill time was longer than two seconds, heart rate of 150 bpm and the patient's blood pressure was inaudible due to hypotension. On abdominal examination there was left hypochondrium pain but no signs of peritonitis. On pelvic examination there was no sign of instability. The patient was Glasgow Coma Scale (GCS) 14 and did not present any focal neurological signs nor upper limbs fracture, but there were signs of a closed left femur fracture. In relation to preexisting conditions, she had a past medical history of hypertension and no known allergies.

E-FAST was performed during transportation, which demonstrated intra-abdominal free fluid and the presence of a left hemothorax. 100% oxygen was offered with a non rebreather mask and two peripheral venous catheters were placed. 1 g tranexamic acid, 3 g calcium gluconate and fluid resuscitation with 1000 ml crystalloids were administered. The patient met criteria for blood transfusion at the prehospital environment due to hemodynamic instability, 3 out of 4 score on the ABC criteria for trauma and shock index above 1.0. Pre-transfusion blood samples were collected and one heated red blood cell concentrate, ABO 'O' and RhD negative, was transfused at the mobile land unit (Figure 1). The transfusion started 10 minutes after the arrival of the mobile unit at the trauma scene and, 16 minutes later, the warmed infusion was completed.

The patient was transported by ground to the São Francisco University Hospital (HUSF), a tertiary referral hospital in Bragança Paulista, in approximately 20 minutes. Upon arrival at the trauma center, the patient's blood pressure was  $100 \times 60$  mmHg and heart rate of 120 bpm, demonstrating a good macro hemodynamic response after fluid and blood resuscitation. Thoracostomy was performed at the ER and the chest tube drainage did not characterize a massive hemothorax, so there was no need for a thoracotomy. An exploratory laparotomy was performed to examine the source of the abdominal bleeding and a splenic rupture was found. The surgical team proceeded to a splenectomy (Figure 2).

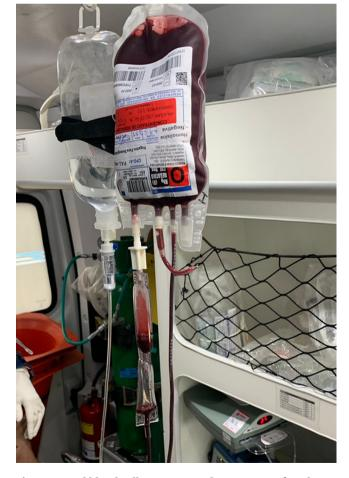

Figure 1 – Red blood cell concentrate that was transfused to the patient.

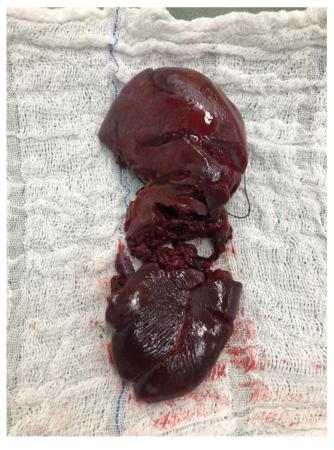

Figure 2 - Patient's splenectomy product.

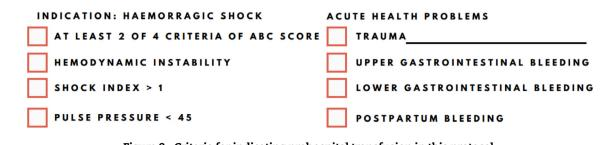

Figure 3 - Criteria for indicating prehospital transfusion in this protocol.

#### Discussion

Trauma is the main cause of death and disability in people from 1 to 44 years, both in Brazil and in other Latin American countries.<sup>3,4</sup> In 2017, the Global Burden of Diseases (GBD) estimated that death by trauma represented 8% of the global mortality, with a rate of 57,9 deaths per 100.000 inhabitants,<sup>5</sup> being bleeding and hemorrhagic shock the cause of 30 to 40% of those preventable deaths,<sup>6</sup> resulting in approximately 75 million years of life lost.<sup>7</sup> Therefore, hemorrhagic control and shock stabilization are essential for the prevention of those deaths.

Given the necessity for volume replacement in shock treatment, crystalloid administration has been done aggressively in the last 50 years. However, recent studies show that this excessive use was proven harmful, favoring the worsening of bleeding and death.<sup>6</sup> Contrariwise, new researches evidenced the potential benefits of the transfusion of PRBCs, plasma and whole blood at a prehospital environment, bringing better outcomes such as enhanced chances of survival and less need for future transfusions.<sup>8,9</sup> This strategy is aligned with the Patient Blood Management approach.

The transfusion of packed red blood cells (PRBCs) was made for the first time during the Vietnam War, in which the military received blood during transit to hospitals in protected areas.<sup>10</sup> After that, the first blood transfusion at prehospital care in civilians was registered in 1985 in the United States of America. Since then, the procedure has been implemented in ambulances and helicopters of several emergency care systems around the world.<sup>11,12</sup> In Brazil, prehospital blood transfusion was established in September 2020, at a mobile intensive care unit (SAMU 192) in Bragança Paulista, a city in the inner part of the state of São Paulo, being the first in Latin America to offer this kind of procedure.<sup>4</sup>

As far as we know, this is the first case report in Latin America related to immediate transfusion of PRBCs in prehospital care, being of extreme importance the analysis of the results obtained in the unit as a way of helping and inciting other services to adhere to the strategy. At this first moment, it was decided to provide only RBC concentrates because this blood centre does not produce and distribute units of whole blood, which would require a restructuring not yet available, considering the production and storage logistics. The perspective is that this service can be expanded to use plasma or whole blood units, according to the future availability of the blood bank.

Currently, there is no international agreement about the criteria used for the indication of blood transfusion in a

prehospital environment.<sup>13</sup> In this context, the criteria used in the service to perform the transfusion was developed by the unit itself, shown in Figure 3, in summary: traumatized adult patients (traumatic cardiorespiratory arrest, firearm injury, stab wound, piercing-cutting wound, polytrauma), or with upper or lower gastrointestinal bleeding or those with puerperal bleeding and hemorrhagic shock, who meet at least 2 out of 4 ABC Score criteria for trauma, presence of signs of hemo-dynamic instability, shock index > 1 or pulse pressure < 45.<sup>4</sup>

On the reported case, the patient suffered a blunt mechanical trauma from a motorcycle accident. On the scene, she had a heart rate of 150 bpm, inaudible systolic pressure, therefore, close to zero, and positive E-FAST for free fluid in the abdominal cavity, characterizing 3 of 4 ABC Score criteria.<sup>13</sup> Furthermore, the patient had hemodynamic instability signs, such as pale skin, heavy sweating, cold extremities and capillary refill time longer than 2 seconds. Moreover, as blood pressure was very low, the shock index was bigger than 1. Therefore, the transfusion was justified by the presence of trauma and a 3 out of 4 score on the criteria established by the service protocol.

After the transfusion of PRBCs, the patient transitioned from a hemorrhagic shock state, with a very low systolic pressure, to a normotensive one, with a rate of  $100 \times 60$  mmHg. Furthermore, her heart rate dropped significantly, going from 150 to 120 bpm, coming close to normal. Thus, the results analysis demonstrated a good macro hemodynamic response after fluid and blood resuscitation, reverting the critical initial state the patient was found in.

At the hospital, after submission to an exploratory laparotomy to find the primary cause of bleeding, a splenic rupture was found, proven to be one of the main causes of uncontrollable internal bleeding.<sup>14</sup> In fact, a study showed that, in the presence of grade III or higher injury, blood transfusion is required in 100% of cases, <sup>14</sup> corroborating even more with the importance of the procedure and less need of future transfusions.

#### Conclusion

This case report describes a patient who underwent prehospital transfusion of PRBCs performed by the mobile intensive care unit (SAMU 192) in Bragança Paulista, southeastern Brazil, after blunt mechanical trauma with splenic involvement and consequent hypovolemic shock. The patient evolved with a good response to treatment, followed by stabilization of vital signs. However, despite the success accomplished, the literature still presents great divergence in relation to the real benefits of the technique in a prehospital environment, showing the need of new studies and trials, in addition to the development of standardized procedures to be followed.

#### Study approval

This case report was approved by SAMU 192 Regional Bragança Ethics Committee.

## Funding

The charges will be paid by Biothermal Logistics Solutions, a South American Pelican Biothermal representative.

# **Conflicts of interest**

The authors report no conflicts of interests related to this work.

#### Acknowledgments

The authors would like to thank Mr. Claudio Moreno Andrade and Mr. Fabio Tadeu Teixeira Martins for their generous support and encouragement during the implementation of the project.

#### REFERENCES

 World Health Organization. Global status report on road safety 2018. https://www.who.int/publications/i/item/ 9789241565684. Published December 2008. Accessed May 10, 2021.

- Smith LM, James RH, Dretzke J, Midwinter MJ. Prehospital blood product resuscitation for Trauma. Shock. 2016 Jul;46 (1):3–16.
- Heckbert SR, Vedder NB, Hoffman WR, Winn RK, Hudson LD, Jurkovich GJ, et al. Outcome after hemorrhagic shock in trauma patients. J Trauma. 1998 Sep;45(3):545–9.
- Certain L, da Silva I, da Silva JA, Schevenin JC, de Oliveira AB, Franceli AB, et al. Implementation of a pre-hospital transfusion service in Latin America: the pioneering experience of a Brazilian centre. ISBT Sci Ser. 2021 Mar. https://doi.org/ 10.1111/voxs.12633. Accessed May 10, 2021.
- Lentsck MH, Sato AP, Mathias TA. Epidemiological overview -18 years of ICU hospitalization due to trauma in Brazil. Rev Saude Publica. 2019 Sep;53:83.
- Carreiro PR. Hipotensão permissiva no trauma. Rev. Méd. Minas Gerais. 2014;24(4):515–9.
- 7. Cannon JW. Hemorrhagic shock. N Engl J Med. 2018;378(4):370-9.
- Shackelford SA, del Junco DJ, Powell-Dunford N, Mazuchowski EL, Howard JT, Kotwal RS, et al. Association of prehospital blood product transfusion during medical evacuation of combat casualties in Afghanistan with acute and 30-day survival. JAMA. 2017 Oct;318(16):1581–91.
- **9**. Pusateri AE, Moore EE, Moore HB, Le TD, Guyette FX, Chapman MP, et al. Association of prehospital plasma transfusion with survival in trauma patients with hemorrhagic shock when transport times are longer than 20 minutes: a post hoc analysis of the PAMPer and COMBAT clinical trials. JAMA Surg. 2020 Feb;155(2):e195085.
- Cassignol A, Marmin J, Mattei P, Goffinet L, Pons S, Renard A, et al. Civilian prehospital transfusion - experiences from a French region. ISBT Sci Ser. 2020 Sep;115(8):745–55.
- Rehn M, Weaver AE, Eshelby S, Røislien J, Lockey DJ. Pre-hospital transfusion of red blood cells in civilian trauma patients. Transfus Med. 2017 Oct;28(4):277–83.
- **12.** Espinosa A, Dybvik B, Medby C, Vangberg G. Implementation of a protocol for prehospital transfusion of low-titer, leuko-cyte-depleted whole blood for civilian bleeding patients. Transfus Apher Sci. 2019 Apr;58(2):212–5.
- Nunez TC, Voskresensky IV, Dossett LA, Shinall RB, Dutton WD, Cotton BA. Early prediction of massive transfusion in trauma: simple as ABC (Assessment of Blood Consumption)? J Trauma. 2009 Feb;66(2):346–52.
- Battaglia TV, Murad I, Pereira JL, Valle RL. Manejo do choque hemorrágico no trauma esplênico. VI EPCC - Encontro Internacional de Produção Científica. 2009 Oct.