

Use of Mechanical Circulatory Support in Cases of End-Stage Acute Heart Failure

Alexandre Siciliano Colafranceschi, Andrey José de Oliveira Monteiro, Rodrigo Minati Barbosa, Denise Castro de Souza Côrtes, Celso Musa Correa, Leonardo Secchin Canale, Marcelo Ramalho Fernandes, Eduardo Botelho, Luiz Antonio de Almeida Campos

CardioSuporte-Cirurgia Cardíaca, Hospital Rio Mar, Hospital PróCardíaco – Rio de Janeiro, RJ - Brazil

Introdução

The incidence of cardiogenic shock following acute myocardial infarction (AMI) is 7.5%, with a lethality of 60% to 80%¹. Mortality among these patients remains high even when revascularization of the responsible artery is performed immediately^{1,2}. Within this context, the use of mechanical ventricular support seems to improve the surgical results and long-term survival^{2,3}.

The aim of this study is to report the initial experiences with the left ventricular assist device (VAD) EXCOR[®] (Berlin Heart).

Methods

Case reports of the first two patients who had EXCOR® VAD devices implanted in Brazil, in 2006.

Patient 1 - A male patient, 44 years of age, 80 kg, 1.79 cm, hypertensive, smoker, with a family history of coronary artery disease, suffered an anterior-wall AMI after intense recreational physical activity. Fifteen hours after the pain had begun, the patient was taken to the hemodynamics laboratory for coronary angiography which showed proximal occlusion of the anterior descending artery (LAD). Coronary angioplasty was performed and a conventional stent was implanted in the proximal LAD, but there was distal embolization with final TIMI-II flow. The patient progressed with worsening of his hemodynamic status, orotracheal intubation, intra-aortic balloon (IAB) implantation, metabolic acidosis, and rhabdomyolysis. Due to unavailability of the EXCOR® VAD device at that moment, and also due to the worsening of both pulmonary and liver function, the treatment of choice was cardiopulmonary support using a centrifugal pump and extracorporeal membrane oxygenation (ECMO) through cannulation of femoral vessels. The patient developed nosocomial pneumonia and renal failure, and required hemodialysis. On the eighth day of short-term ECMO support, the patient was taken to the operating room to have an EXCOR[®] device implanted.

Patient 2 - A male patient, 53 years of age, obese, hypertensive, with type II diabetes, smoker and with a family

Key words

Thoracic surgery; shock, cardiogenic; assisted circulation; heart transplantation.

Mailing address: Alexandre Siciliano Colafranceschi •

Rua Dona Mariana 143 S/A 12 – 22280-020 – Rio de Janeiro, RJ - Brasil E-mail: asiciliano@cardiosuporte.com.br

Manuscript received November 15, 2006; revised manuscript received March 1, 2007; accepted April 5, 2007.

history of coronary artery disease, was transferred one week after an untreated AMI presenting with cardiogenic shock and pulmonary edema, and received an IAB. The patient progressed to worsening of renal function, hepatic dysfunction, and a coagulation disorder. Coronary angiography showed occlusion of the ostium of the circumflex artery (Cx), occlusion in the distal third of the LAD, a 60% lesion in the middle third of the right coronary artery, and a 90% lesion in the ostium of the posterior ventricular artery. Angioplasty was performed with stent implantation in the LAD and Cx arteries. Multiple electrical cardioversions were required due to ventricular tachycardia and fibrillation. A femoral-femoral ECMO bypass was installed restoring the patient's hemodynamic status. The patient progressed to oliguric acute renal failure requiring hemodialysis. After clinical stabilization, the EXCOR® VAD device was implanted.

Implantation of the EXCOR® VAD device

Both patients underwent median sternotomy with cannulation of the right atrium and the ascending aorta artery to establish conventional extracorporeal circulation (ECC). In the first case, the VAD device was implanted with the heart beating (without aortic clamping), whereas in the second patient, implantation was performed under cardioplegic arrest.

Apical cannula - A small ventriculotomy was performed to allow left ventricular apex cannulation with an individual apical cannula. The cannula was attached to the ventricular wall using interrupted U-shaped Prolene 3-0 sutures with Teflon pledgets (fig. 1). After fixation, a bovine pericardial flap was fixed to the epicardium around the cannulation area (continuous Prolene 4-0 suture) to prevent bleeding.

Aortic cannula - The same principle was applied for aortic cannulation. The cannula was attached to the aortotomy using interrupted U-shaped Prolene 4-0 sutures with Teflon pledgets (fig. 2).

After passing through the aponeurosis, both cannulas exited the body through the upper abdominal wall. Following maneuvers to withdraw air from the system, the cannulas were connected to the 80 ml paracorporeal Berlin Heart EXCOR[®] assist device (figs. 3 and 4).

Results

After implantation of mechanical circulatory support, the hemodynamic parameters improved and the need for vasopressor drugs was reduced.

Brief Comments

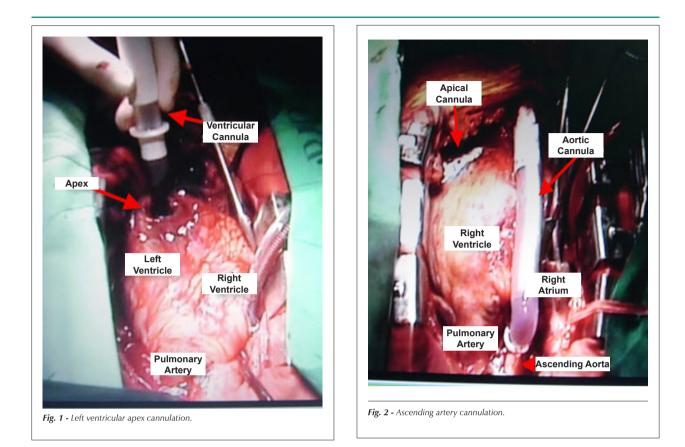

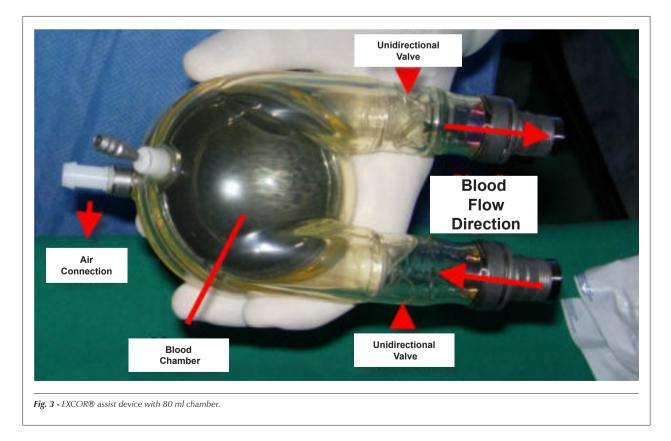

Brief Comments

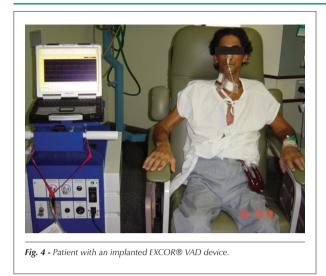

Perfusion times with ECMO were 176 hours and 89 hours, respectively, for patients 1 and 2.

The ECC times for EXCOR[®] device implantation were 90 minutes and 150 minutes, and the clamping time in the second case was 65 minutes.

The first patient partially recovered his renal function and remained under conservative treatment while awaiting cardiac transplantation which was performed almost five months after ventricular support had been instituted. The second patient remained under ventricular support for 32 days and died of mesenteric infarction following severe digestive hemorrhage and tissue hypoperfusion.

Discussion

The superiority of VADs over cardiogenic shock treatment with venous drugs has been confirmed by many authors⁴⁻⁶. The use of these devices, combined with myocardial revascularization therapy (surgical or percutaneous) in patients experiencing cardiogenic shock following AMI, not only diminishes hospital mortality, but also improves five-year survival in this group of patients².

In Brazil, where mechanical ventricular support therapy has not yet been widely adopted and patients are maintained on clinical treatment, the mortality rate in the subgroup of patients

References

- Hochman JS, Sleeper LA, Godfrey E, McKinlay SM, Sanborn T, Col J, et al. Should we emergently revascularize occluded coronaries for cardiogenic shock: an international randomized trial of emergency PTCA/CABG-trial design. The SHOCK Trial Study Group. Am Heart J. 1999;137 (2): 313-21.
- Tayara W, Starling RC, Yamani MH, Wazni O, Jubran F, Smedira N. Improved survival after acute myocardial infarction complicated by cardiogenic shock with circulatory support and transplantation: comparing aggressive intervention with conservative treatment. J Heart Lung Transplant. 2006; 25 (5): 504-9.
- 3. Morgan JA, John RJ, Rao V, Weinberg AD, Lee BJ, Mazzeo PA, et al. Bridging to transplant with the HeartMate left ventricular assist device: the Columbia Presbyterian 12-year experience. J Thorac Cardiovasc Surg. 2004; 127: 1309-16.

on the waiting list for cardiac transplantation is more than 50% in a period of slightly more than 2 months⁷.

Both patients presented late in the progression of the AMI, and revascularization of the responsible artery was also performed late. These factors point to the remote chance of myocardial recovery, and consequently, VAD was used as a bridge to cardiac transplantation. Early indication for the use of mechanical assist devices capable of generating a high blood flow and ventricular decompression is directly related to the favorable survival results obtained with this procedure⁸.

Hospital mortality rates among patients who received ventricular support are still greater than 35%, depending on the etiology of the myocardial aggression, how soon the procedure is indicated, and the patients selected, in addition to the level of experience of the institution where the implant is performed^{3,9}. The main factors that lead to the death of these patients are irreversible multiorgan dysfunction, sepsis, cerebrovascular accidents, bleeding, and malfunction of the device^{3,10}.

Conclusion

Long-term left ventricular support can revert multiorgan dysfunction secondary to cardiogenic shock following AIM in selected patients, allowing their survival after cardiac transplantation. However, early intervention, selection of patients, and level of training of the multiprofessional team are vital for achieving better results and minimizing costs.

Potential Conflict of Interest

No potential conflict of interest relevant to this article was reported.

Sources of Funding

There were no external funding sources for this study

Study Association

This study is not associated with any graduation program.

- Stevenson LW, Miller LW, Desvigne-Nickens P, Ascheim DD, Parides MK, Renlund DG, et al., REMATCH Investigators. Left ventricular assist device as destination for patients undergoing intravenous inotropic therapy: a subset analysis from REMATCH (Randomized Evaluation of Mechanical Assistance in Treatment of Chronic Heart Failure). Circulation. 2004; 110 (8): 975-81.
- Reedy JE, Pennington DG, Miller LW, McBride LR, Lohmann DP, Noedel NR, et al. Status I heart transplant patients: conventional versus ventricular assist support. J Heart Lung Transplant. 1992; 11: 246-52.
- Jaski BE, Kim JC, Naftel DC, Jarcho J, Costanzo MR, Eisen HJ, et al. Cardiac transplant outcome of patients supported on left ventricular assist device vs. intravenous inotropic therapy. J Heart Lung Transplant. 2001; 20: 449-56.
- 7. Moreira LFP, Galantier J, Benício A, Leirner AA, Fiorelli AI, Stolf NAG, et al.

Clinical perspectives of patients with Chagas cardiomyopathy listed as high priority for heart transplantation. Braz J Cardiovasc Surg. 2005; 20 (3): 261-9.

- 8. Samuels LE, Holmes EC, Thomas MP, Entwistle JC, Morris RJ, Narula J, et al. Management of acute cardiac failure with mechanical assist: experience with the ABIOMED BVS 5000. Ann Thorac Surg. 2001; 71: S67-S72.
- 9. Pagani FD, Lynch W, Swaniker F, Dyke DB, Bartlett R, Koelling T, et al.

Extracorporeal life support to left ventricular assist device bridge to heart transplant: a strategy to optimize survival and resource utilization. Circulation. 1999; 100 (Suppl II): II-206–II-210.

 Smedira NG, Moazami N, Golding CM, McCarthy PM, Apperson-Hansen C, Blackstone EH, et al. Clinical experience with 202 adults receiving extracorporeal membrane oxygenation for cardiac failure: survival at five years. J Thorac Cardiovasc Surg. 2001; 122 (1): 92-102.