Disseminated tungiasis*

Guilherme Moraes Krüger¹ Luiz Carlos Takita² Luiara Stefanelo Loro¹ Günter Hans Filho¹

DOI: http://dx.doi.org/10.1590/abd1806-4841.20177239

Abstract: The authors report an unusual case of disseminated tungiasis in a 52-year-old patient living in the city of Campo Grande, state of Mato Grosso do Sul, who had crusted-papular-nodular lesions located in feet, hands, and right thigh. Diagnosis was confirmed by dermoscopy and anatomopathological examination. **Keywords:** Tungiasis; Tunga; Skin diseases, Parasitic

A 52-year-old male patient, with low socioeconomic status, retired due to disability because of an amputation at the level of the proximal third of the right lower limb due to a car accident six years ago, without comorbidities, reported lesions with intense local pruritus, with one year of evolution, located on the left foot, right lower limb stump and hands (Figure 1). He reported appearance of lesions soon after moving to a place where previously a pigsty was located, in a neighborhood on the periphery of the city of Campo Grande. At examination, papular-nodular-keratotic-crusty lesions were observed, with blackened central elevation, in large numbers, sometimes converging in extensive plaques in the heel and anterior dorsum, being fewer in the medial region of the left foot, dispersed in the fingers and on the right thigh stump. During initial evaluation, a flea transiting between the lesions was observed by dermoscopy. Anatomopathological examination revealed presence of a female of Tunga penetrans below the stratum corneum (Figure 2).

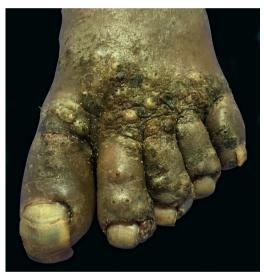

FIGURE 1: Lesions on most of the dorsum of the foot

Received on 25.04.2017.

Financial support: None. Conflict of interest: none.

¹ Dermatology Service of the Universidade Federal do Mato Grosso do Sul (UFMS) – Campo Grande (MS), Brazil.

©2017 by Anais Brasileiros de Dermatologia

Approved by the Advisory Board and accepted for publication on 09.07.2017.

 ^{*} Study conducted at Department of Dermatology of Hospital Universitário Maria Aparecida Pedrossian of the Universidade Federal do Mato Grosso do Sul (HUMAP-UFMS) – Campo Grande (MS), Brazil.

² Departament of Dermatopatology of the Universidade Federal do Mato Grosso do Sul (UFMS) - Campo Grande (MS), Brazil.

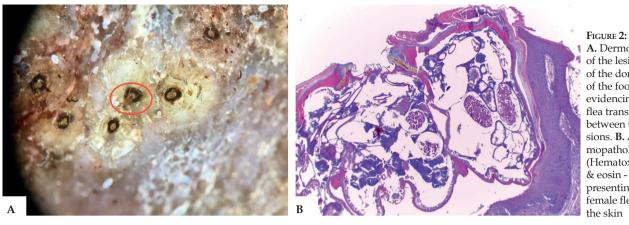

A. Dermoscopy of the lesion of the dorsum of the foot, evidencing the flea transiting between the lesions. B. Anatomopathological (Hematoxylin & eosin - X40), presenting the female flea on

Patient was initially medicated with ivermectin 6 mg, with prescription of 3 tablets/day for 7 days, and manual withdrawal of some lesions, according to literature.¹⁻³ On return, patient reported partial improvement of lesions, still complaining of pruritus and edema of extremities. Albendazole 400 mg/day for 7 days and amoxicillin 1.5 g/day for 10 days were instituted, together with left foot ankle cryotherapy and topical silver sulfadiazine in erosive-purulent lesions. Patient returned after 15 days, showing improvement of the lesions. \Box

REFERENCES

- 1. Gatti FR, Oliveira CM, Servilha TR, Sanchez APG. Tungíase disseminada tratada com ivermectina. An Bras Dermatol. 2008;83:339-42.
- Vallarelli AFA, Souza EM. Tungíase disseminada. An Bras Dermatol. 2011;86:1027-8. 2.
- Oliveira IS, Moreira BSV, Pereira SO, Castro ASB, Moreira TR, Santana LA. 3. Tungíase: atualidades clínicas. J Bras Med. 2014;102:7-10.

MAILING ADDRESS: Guilherme Moraes Krüger Av. Senador Filinto Müller, 1 **Bairro** Pioneiros 79080-190 Campo Grande, MS Brazil Email: krugergm@hotmail.com

How to cite this article: Krüger GM, Loro LS, Takita LC, Hans Filho G. Disseminated tungiasis. An Bras Dermatol. 2017; 92(5):727-8.