Rucksack palsy after military boot camp

Paralisia do mochileiro após treinamento militar

Pedro Henrique Almeida FRAIMAN^{1,2}, Igor Matheus Diniz PAPA², Bruno de Medeiros FERNANDES², Fernanda Thaysa Avelino dos SANTOS². Clecio GODEIRO-JUNIOR³

A 18-year-old soldier reported weakness on the abduction of right arm and mild right shoulder pain five days after wearing a rucksack during a 3-day boot camp training (Figure 1-A). After six weeks, he presented hypotrophy of shoulder girdle muscles and winged scapula (Figure 1-B). An electroneuromyography performed at this moment revealed signs

of progressive subacute neurogenic motor unit potentials of right deltoid, biceps brachii and anterior serratus (Figure 1-C).

Right brachial plexus, shoulder MRI and a viral serum panel were unremarkable. Rucksack palsy is most described in the military population¹. It is associated with damage to the brachial plexus as a result of wearing a heavy rucksack².

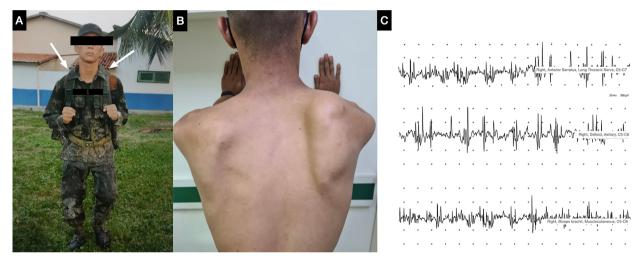

Figure 1. Rucksack palsy. (A) Military rucksack carries a load of approximately 15 kilograms; superior armpit is a point of compression (white arrows). It is the result of traction of brachial nerves on scalene muscles caused by the shoulder straps of a heavy rucksack. (B) Hypotrophy of right shoulder girdle muscles, more prominent deltoid, supraspinatus, biceps brachii muscles, and winged scapula. (C) Electroneuromyography signs of progressive subacute neurogenic motor unit potentials of right deltoid, biceps brachii, anterior serratus suggesting pathology of the brachial plexus.

References

- McCulloch R, Sheena Y, Simpson C, Power D. Brachial plexus palsy following a training run with a heavy backpack. J R Army Med Corps. 2014 Dec;160(4):317-9. https://doi.org/10.1136/jramc-2013-000139
- Daube JR. Rucksack paralysis. JAMA. 1969 Jun 30;208(13):2447-52. https://doi.org/10.1001/jama.1969.03160130031007

Correspondence: Pedro Henrique Almeida Fraiman; Email: pedro.fraiman@unifesp.br.

Conflict of interest: There is no conflict of interest to declare.

Authors' contributions: PHAF, FTA: analysis and interpretation of data, writing and drafting the manuscript; IMDP, BMF: analysis and interpretation of data; CGJ: critical revision of the manuscript for intellectual content.

Received on October 26, 2021; Received in its final form on January 24, 2022; Accepted on January 27, 2022.

¹ Universidade Federal de São Paulo, Escola Paulista de Medicina, Departamento de Neurologia, São Paulo SP, Brazil.

²Hospital de Guarnição de Natal, Exército Brasileiro, Natal RN, Brazil.

³Universidade Federal do Rio Grande do Norte, Hospital Universitário Onofre Lopes, Divisão de Neurologia, Natal RN, Brazil.