

#### **ORIGINAL ARTICLE**

# Testicular development induced by GnRH-IS in budgerigar (Melopsittacus undulatus)

José Antonio Herrera-Barragán<sup>1</sup> , Samantha Anahí Carcoba-Pérez<sup>2</sup> , Juan José Pérez-Rivero<sup>1</sup> , Samantha Anahí Carcoba-Pérez Alejandro Ávalos-Rodríguez 🗓 📵, Ana Karen Vargas-Ibarra 🗐 🕞, Fernando Gual-Sill 🗐 (), Osvaldo López-Díaz 🗓

How to cite: Antonio HBJ, Anahi CPS, Jose PRJ, Alejandro AR, Karen VIA, Fernando GS, Osvaldo LD. Testicular development induced by GnRH-IS in budgerigar (Melopsittacus undulatus). Anim Reprod. 2020;17(1):e20190103. https://doi.org/10.21451/10.21451/1984-3143-AR2019-0103

#### **Abstract**

Nowadays, the third part of parrots in the world is endangered or vulnerable; an alternative for their preservation is assisted reproduction in captivity through hormonal manipulation. In birds, GnRH is the main hormone which controls reproductive physiology, it is known there are three types: GnRH-I, GnRH-II and GnRH-III, involved in the release or inhibition of luteinizing hormone and follicle stimulant hormone to control gonadal and gametic development. The objective of this study was, to evaluate the effect of administrating synthetic GnRH-I in the testicular development of Melopsittacus undulatus. Twenty-eight adult budgerigars were randomly divided in two groups: control (n=14) and treated (n=14) with a unique dose of synthetic GnRH-I. Testicular development was assessed through ultrasonography and density was evaluated with pixels. Germinal diameter and thickness of germinal epithelium were determined with histology; there were identified and countified different cellular strains in seminiferous tubules therefore spermatobioscopy. Results. Ecographic density was: control group: 76 ± 7 pixels, treated group 41 ± 3 pixels. Thickness of germinal epitellium, 51.5 ± 2.9µm and 73.1 ± 3.1µm, for control group and treated group respectively. Sperm concentration in the treated group was 300% superior than in control group. It is concluded that the administration of synthetic GnRH-I, is a viable alternative to be used as part of the assisted reproductive techniques to induce reproduction.

Keywords: ultrasonography, parakeet, male reproduction.

## Introduction

Avian species are very diverse, as well as their life patterns and reproductive strategies, due to this diversity, it is difficult to determine the environmental factors that regulate their reproductive activity. They exist in captivity around 500 avian species (SEMARNAT, 2010). However, the reproduction of these birds is irregular, associated with an inadequate activation of the hypothalamus-hypophysical-gonada axis (Lugo, 2011).

Birds have different seasonal reproductive mechanisms, one of these is associated to photoperiods cycles, due to fact that they perceive light through photo receptors which are in the retina and pineal gland (Nakane and Yoshimura, 2019). Activation of photo receptors induce the secretion of thyroid stimulant hormone (TSH) which activates thyroid hormone in the hypothalamus controlling the secretion of gonadotropin release hormone (GnRH) and as a result, the secretion of luteinizing hormone (LH) and follicle stimulant hormone (FSH), which stimulate gonadal growth, as well as gametes productions (Bentley et al., 2006; Nakane and Yoshimura, 2019).

Studies developed in birds have demonstrated the presence of GnRH release factors; GnRH-I, which has a molecular structure similar to mammals' GnRH, which has a more long-lasting effect

<sup>\*</sup>Corresponding author: jjperez1\_1999@yahoo.com; perivet.idea@gmail.com Received: August 24, 2019. Accepted: October 24, 2019. Financial support: None. Conflicts of interest: The authors have no conflict of interest to declare.

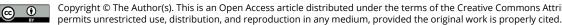

Copyright © The Author(s). This is an Open Access article distributed under the terms of the Creative Commons Attribution License, which

<sup>&</sup>lt;sup>1</sup>Departamento de Producción Agrícola y Animal, Universidad Autónoma Metropolitana Unidad Xochimilco, México

<sup>&</sup>lt;sup>2</sup>Programa de Maestría en Ciencias Agropecuarias, Universidad Autónoma Metropolitana Unidad Xochimilco, México

on gonadotropins (LH and FSH), while GnRH-II is released in the birds' non reproductive season, being 2.5 times more powerful than GnRH-I, acting on LH producing negative feedback to GnRH-I (Peralta and Miazzo, 2002). There are also studies where it has been reported that GnRH-III exists, even it has not been completely characterized (Peralta and Miazzo, 2002).

There have been developed synthetic analogs and antagonists of GnRH which have a highly specific activity in different reproductive tissues (Ottinger et al., 2002). There are synthetic GnRH-I analogs (GnRH-IS) commercially available, which have a biological effect when linking with the receptor of GnRH in the adenohypophysis (Paredes, 2010).

Reproduction of parakeets is important worldwide from the point of view of preservation and sustainable economic use (Lugo, 2011). Nevertheless, there have not been developed protocols of assisted reproduction in a specific species matter, knowing also that parakeets reproduction is particularly difficult due to its susceptibility to stress (Bradshaw and Engebretson, 2013).

On the other hand, considering the economic impact that the pets business has, which can be achieved through reproduction in captivity, it has been used as a model to be development and implementation the assisted reproduction techniques to specimens of *M. undulatus*, which could be extrapolated to other endangered parakeet species, as their reproductive characteristics are similar in order to favor parakeet production, because since the 70s 7.5 million of wild birds were exported leaving an economic spill of 500 U.S. dollars per bird (Costantini et al., 2009; Calderón et al., 2015; Whelan et al., 2015).

For the above mention, the objective of this study was to evaluate the effect of the administration of exogen GnRH-IS in gonadal development and spermatozoa production in *M. undulatus*.

#### **Methods**

The study was developed during autumn (august-October) in laboratories of the Universidad Autonoma Metropolitana Campus Xochimilco, in the central region of Mexico (19°18′08.3″N 99°06′11.2″W). Twenty-eight male adults of M. undulatus (32.0  $\pm$  2.7g body weight) were used, clinically healthy, with 1 to 2 years old. Specimens were kept individually in bird cages sized 45 cm x 30 cm x 30 cm. They were fed with a mixture of seeds (Panicum miliaceum 40%, Phalaris canariensis 10%, Panicum Avena Sativa 10%) and potable water Panicum Avena Before the beginning of the study, all birds had a 30 days period of 12 light hours and 12 dark hours. Before the beginning of the study, all birds had a 30 days period of adaptation to the same conditions. Requirements established in Norma Oficial Mexicana NOM-062-ZOO-1999 of Technical specifications for production, care and use of laboratory animals were accomplished.

They were randomly integrated 14 specimens to each group: control group (CG) and treated group (TG). Each one of the budgerigars of TG received a unique dose of 3µg of GnRH-IS (Relina 500™ [Gonadorelina] PiSA Agropecuaria, Mexico), subcutaneous in the fold of the left wing; the determinations of the study were done 5 days post treatment.

#### Seminal obtention and evaluation

Ejaculates from specimens of CG and TG were obtained through dorsoventral massage (Herrera et al., 2013). Each ejaculated was deposited in an Eppendorf tube with 20  $\mu$ l of Lake extender (sodium glutamate 0.1135 M, fructose 0.04 M, potassium acetate 0.050 M and magnesium acetate 0.0056 M) for its evaluation (Herrera et al., 2013). Sperm concentration was estimated with a Neubauer chamber and an optic microscope Optisum<sup>TM</sup>, also the percentage of spermatozoa with movement was determined at a temperature of 37 °C; in a smear prepared with eosin/nigrosine the percentage of alive spermatozoa and its morphology was determined (Herrera et al., 2013).

## Ultrasonography

The specimens of CG and TG were induced to general anesthesia with isoflurane (SofloranVet™ Pisa Agropecuaria, Mexico) at 2.5% in oxygen, they were monitored through the whole process with an oximeter OX 100™ (KONTROLab, Italy). Testicular size and density was determined for every specimen through testicular ultrasonography in mood "M", using a K10 Ultrasound™ (KONTROLab, Italy) and a transductor of 6.5 MHz positioned in the dorsal area of the bird, on the pelvis region to have an approximation with testicles (Melnychuk et al., 2002). During the study we obtained images, which were analyzed with the ImageJ software (National Institutes of Health, 2019) randomnly chosing 10 points of 2.0 mm² of each test obtaining the values of pixel intensity (Moxon et al., 2015).

### **Testicular obtention and evaluation**

At the end of the ultrasonography evaluation, 3 birds from each group were randomly chose, which were euthanatized, with an intra thoracic overdose of sodium pentobarbital (100 mg/kg). The testicles were obtained by dissection, which were fixed in Bouin solution and processed in a conventional way in paraffin; 3 semi-serial slides (2,4,6 cut) were obtained at a thickness of 3  $\mu$ m, these slides were stained with hematoxylin-eosin (Iseki et al., 2018; Prophet 1994).

## **Histological evaluation of testicles**

Using an optic microscope Optisum<sup>™</sup>, 10 microscopic fields were observed at 200X and 400X per slide of each bird. With a camera (OP900 Optisum<sup>™</sup>), images were obtained. Through a free access software LSM5 (Carl Zeiss) it was possible to obtain the area of seminiferous tubules and thickness of germinal epithelium. Also, there were morphological identified and quantified the spermatogonium, spermatocytes, round spermatids, elongated spermatids, Sertoli cells and Leydig cells (Hänse et al., 2008; Perez-Rivero et al., 2014).

### Statistical analysis

Normality of variables was verified with a Shapiro-Wilks test; it was done descriptive statistics, with the Mann-Whitney test the medians of all parameters between CG and TG were compared, taking into consideration p<0.05 as the significance value. Finally, a Spearman lineal correlation was done to compare between groups the density in pixels of germinal epithelium with the sperm concentration per ejaculated. All tests were done in the PAST 3.18 software (Hammer et al., 2001).

#### **Results**

## **Basic spermatic evaluation**

The sperm concentration in ejaculates of birds of the TG was of  $7.7 \pm 3.7 \times 10^6$  sperm/ml versus specimens of CG, which was of  $2.2 \pm 0.9 \times 10^6$  sperm/ml, making evident a significant difference (p<0.05), the other evaluated parameters did not showed differences, as shown in Table 1.

**Table 1.** Parameters of basic seminal evaluation.

	CG	TG	P value (Mann-Whitney)
% Motility	$60 \pm 7.4$	$70 \pm 7.3$	P>0.05
% Viability	97 ± 1.0	98 ± 1.0	P>0.05
% Abnormal morphology	$2.0 \pm 1.0$	$1.0 \pm 0.0$	P>0.05
Sperm concentration ×10 <sup>6</sup> sperm/ml	2.2 ± 0.9	7.7 ± 3.7	P<0.05

Total medians of basic seminal evaluation (median ± S.D.) per group, Mann Whitney (P<0.05).

## Testicular dimention and density by pixels

The testicular area obtained by ultrasonography, in specimens of CG for right testicle was of 22.6  $\pm$  5.5mm<sup>2</sup> and for left testicle 25.3  $\pm$  6.7 mm<sup>2</sup> while in TG, the area for right testicle was of 47.6  $\pm$  8 mm<sup>2</sup> and for left testicle 46  $\pm$  7.9 mm<sup>2</sup> (p<0.05).

Results obtained of intensity in pixels (Pix) were, for TG of 41.3±3 Pix, and for CG of 76±7 Pix (P<0.001). Generally in testicles of birds of TG, it was observed that they showed regions of heterogeneous testicular parenchyma, with prominent anechoic stippling (Figures 1A and 1B).

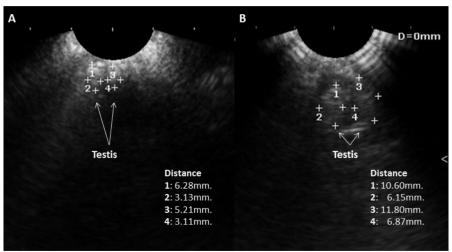

**Figure 1.** Ultrasonographic image of the testicles of the control group (A) and treated group (B). The (+) associated with 1 and 3 indicate the cranial position of each testicule and the distance to the opposite (+) indicates the length. The (+) associated with 2 and 4 and the distance to the opposite (+) indicates each testicule width.

### Lineal correlation between testicular density and sperm concentration

The evaluation of ultrasonographic images based on pixels, was correlated with the sperm concentration, obtaining as a result that the lower pixel intensity is associated with greater sperm production R=0.816 (p<0.05).

## Histological evaluation of testicles

The measurements obtained of thickness of germinal epithelium and number of germinal cells showed a significant increase in animals of the TG compared with specimens of CG (p<0.05), as shown in Figure 2 and Table 2.

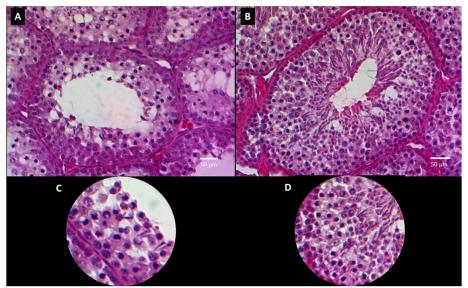

**Figure 2.** Histologic slides of test at 400X. A: the seminiferous tubule in birds of the control group show lower development of the germinal epithelium B: the seminiferous tubule of birds of the treated group show greater development of germinal epithelium. C: close up of the seminiferous tubule of birds of the control group D: close up of the seminiferous tubule of birds of the treated group.

**Table 2.** Morphometric parameters of histological morphology of testicles.

Number of cells	CG	TG	P value (Mann-Whitney)
Area of left test (mm³)	25.3 ± 6.7	46 ± 7.9	p<0.005
Area of right test (mm <sup>3</sup> )	22.6 ± 5.5	47.6 ± 8	p<0.005
Spermatogonium	$33 \pm 4.0$	58 ± 2.0	p<0.001
Spermatocytes	34 ± 2.0	52 ± 2.0	p<0.001
Sertoli cells	4.0 ± 1.0	6.0 ± 1.0	p<0.001
Leydig cells	3.0 ± 1.0	6.0 ± 1.0	p<0.001
Round spermatids	46 ± 7.0	98 ± 6.0	p<0.001
Elongated spermatids	20 ± 2.0	74 ± 5.0	p<0.001
Area of seminiferous tubules (µm²)	$67.8 \pm 9.4 \times 10^3$	$71.4 \pm 3.9 \times 10^3$	p>0.05
Thickness of seminiferous tubules (µm)	51.5 ± 2.9	73.1 ± 3.1	p<0.001

Cellular count (median ±S.E.) per group, during the experimental period. Data showing significant difference (P< 0.05) for the Mann Whitney statistical analysis.

### **Discussion**

The basic spermatic evaluation, showed an increase of the sperm concentration on TG compared with CG, providing evidence that the treatment with GnRH-IS favors the formation of gametes, these results meet the results reported by Calderón et al. (2015) who reported that with the administration of two different analogs of GnRH viability and sperm concentration of treated specimens were improved and with Hänse et al. (2008) who evaluated the spermatic production of *M. undulatus* during the annual cycle, finding that in reproductive season when GnRH is produce naturally, it is an increase in sperm viability of up to 98%, reporting also an increase in sperm concentration.

It has been proved that stimulation with gonadotropins induces cell activity in mammals' testicles (Ramaswamy et al., 2017), the results obtained in this study meet the above mention, as the administration of GnRH-IS in *M. undulatus*, induced cellular proliferation in the testicular parenchyma.

Additionally, it was possible to associate through a lineal correlation that lowers the ultrasonography density of testicular parenchyma in pixels, the greater the sperm

concentration. Our findings meet with the study made by Moxon et al. (2015), who measured the echogenicity of dogs' testicles through ultrasonography, correlating the highest spermatic production with the ultrasonography heterogenicity, concluding that this complementary methodology is useful for evaluating fertility in specimens.

Evidence of the histological morphology evaluation, in birds of the TG it was shown a higher cellular proliferation at seminiferous tubules, which is consistent with the findings of Hänse et al. (2008), who evaluated through histological morphology the testicles of *M. undulatus* in reproductive season, finding that 78% of the evaluated testicles showed an active development of the germinal epithelium and evident cellular proliferation.

## **Conclusion**

The administration of GnRH-IS is a viable alternative to be used as part of the assisted reproduction techniques, to induce a production of gametes in male parakeet that may not be in their natural reproductive season or when reproductive activity is inhibited by captivity or imbued birds, with the purpose of increasing the parakeet reproduction on captivity for its preservation or sustainable economic use.

#### References

- Bentley GE, Kriegsfeld LJ, Osugi T, Ukena K, O'Brien S, Perfito N, Moore IT, Tsutsui K, Wingfield JC. Interactions of gonadotropin-releasing hormone (GnRH) and gonadotropin-inhibitory hormone (GnIH) in birds and mammals. J Exp Zool A Comp Exp Biol. 2006;305(9):807-14. http://dx.doi.org/10.1002/jez.a.306. PMid:16902963.
- Bradshaw G, Engebretson M. 2013. Cría y tenencia de loros: impacto de su captura y cautiverio. Estados Unidos de América: Animals and Society Institute.
- Calderón G, Vargas AK, Ávalos RA, Rosales MA, Herrera JA. Caracterización y criopreservación seminal de periquito australiano Melopsittacus undulatus. Aviornis. 2015;144:72-4.
- Costantini V, Carraro C, Bucci FA, Simontacchi C, Lacalandra GM, Minoia P. Influence of a new slow-release GnRH analogue implant on reproduction in the Budgerigar (*Melopsittacus undulatus*, Shaw 1805). Anim Reprod Sci. 2009;111(2-4):289-301. http://dx.doi.org/10.1016/j.anireprosci.2008.03.010. PMid:18440734.
- Hammer Ø, Harper D, Ryan P. PAST: Paleontological Statistics Software Package for Education and Data Analysis. Palaeontol Electronica. 2001;4:9.
- Hänse M, Schmidt V, Schneider S, Della Volpe A, Krautwald-Junghanns ME. Comparative examination of testicular biopsy samples and influence on semen characteristics in budgerigars (*Melopsittacus undulatus*). J Avian Med Surg. 2008;22(4):300-9. http://dx.doi.org/10.1647/2007-057.1. PMid:19216257.
- Herrera JA, Ávalos RA, Rodríguez I, Gonzales JA, Rosales AM. Técnicas de reproducción asistida en aves domésticas y silvestres. México: Universidad Autónoma Metropolitana; 2013.
- Iseki Y, Shibutani M, Maeda K, Nagahara H, Fukuoka T, Matsutani S, Kashiwagi S, Tanaka H, Hirakawa K, Ohira M. A new method for evaluating tumor-infiltrating lymphocytes (TlLs) in colorectal cancerusing hematoxylin and eosin (H-E)-stained tumor sections. PLoS One. 2018;13(4):e0192744. http://dx.doi.org/10.1371/journal.pone.0192744. PMid:29698402.
- Lugo C. Consideraciones especiales para la reproducción de aves psitácidas nativas y exóticas.

  Memorias de la Conferencia Interna en Medicina y Aprovechamiento de Fauna Silvestre, Exótica y no Convencional. 2011;7:4-14.
- Melnychuk VL, Cooper MW, Kirby JD, Rorie RW, Anthony NB. Use of ultrasonography to characterize ovarian status in chicken. Poult Sci. 2002;81(6):892-5. http://dx.doi.org/10.1093/ps/81.6.892. PMid:12079058.
- Moxon R, Bright L, Pritchard B, Bowen IM, Souza MB, Silva LDM, England GCW. Digital image analysis of testicular and prostatic ultrasonographic echogencity and heterogeneity in dogs and the relation to semen quality. Anim Reprod Sci. 2015;160:112-9. http://dx.doi.org/10.1016/j.anireprosci.2015.07.012. PMid:26282522.

- Nakane Y, Yoshimura T. Photoperiodic regulation of reproduction in vertebrates. Annu Rev Anim Biosci. 2019;7(1):173-94. http://dx.doi.org/10.1146/annurev-animal-020518-115216. PMid:30332291.
- National Institutes of Health. ImageJ: image processing and analysis in JAVA [homepage on the Internet]. 2019 [cited 2019 Aug 10]. Available from: https://imagej.nih.gov/ij/index.html
- Ottinger MA, Abdelnabi M, Quinn M, Golden N, Wu J, Thompson N. Reproductive consequences of EDCs in birds: ¿what do laboratory effects mean in field species? Neurotoxicol Teratol. 2002;24(1):17-28. http://dx.doi.org/10.1016/S0892-0362(01)00195-7. PMid:11836068.
- Paredes H. Control hormonal de la fertilidad en animales silvestres. Memorias de la Conferencia Interna en Medicina y Aprovechamiento de Fauna Silvestre y Exotica y no Convencional. 2010;6:63-7.
- Peralta M, Miazzo R. Reproducción aviar Bases de la reproducción animal: cursos de introducción a la producción animal y producción animal I. Cordova: Facultad de Agronomia y Veterinaria, Universidad Nacional de Rio Cuatro; 2002. p. 1-11.
- Perez-Rivero J, Perez-Martinez M, Aguilar-Setien A. Histometric análisis of vampire bat (Desmodus rotundus) testicles treated with coumestrol by oral route. J Appl Anim Res. 2014;2(2):208-12. http://dx.doi.org/10.1080/09712119.2013.827578.
- Prophet E. Tissue processing: dehydration, clearing, and infiltration. In: Armed Forces Institute of Pathology. Laboratory Methods in Histotechnology. Washington: American Registry of Pathology; 1994. Chapter 5; p. 29-32.
- Ramaswamy S, Walker WH, Aliberti P, Sethi R, Marshall GR, Smith A, Nourashrafeddin S, Belgorosky A, Chandran UR, Hedger MP, Plant TM. The testicular transcriptome associated with spermatogonia differentiation initiated by gonadotrophin stimulation in the juvenile rhesus monkey (Macaca mulatta). Hum Reprod. 2017;32(10):2088-100. http://dx.doi.org/10.1093/humrep/dex270. PMid:28938749.
- SEMARNAT. Secretaria del Medio Ambiente y Recursos Naturales [home page on the internet]. Subsecretaria de Gestión para la protección Ambiental; Dirección General de Vida Silvestre; 2010 [cited 2019 Jul 3]. Available in: https://www.gob.mx/profepa/documentos/norma-oficial-mexicana-nom-059-semarnat-2010
- Whelan J, Şekercioğlu H, Wenny G. Why birds matter: from economic ornithology to ecosystem services. J Ornithol. 2015;156(S1):227-38. http://dx.doi.org/10.1007/s10336-015-1229-y.

#### **Author's Contributions:**

HBJA: Conceptualization, Metodology, Writing – original draft, Project administration; CPSA: Investigation, Data curation.; PRJJ: Writing – original draft, Metodology, Formal analysis, Supervision; ARA: Resourses, Validation; VIAK: Investigation; GFS: Writing – review & editing; LDO: Resources.

#### List of abbreviations used

CG: Control Group.

FSH: Follicle Stimulant Hormone.

GnRH: Gonadotropin Release Hormone.

GnRH-I: GnRH variant 1. GnRH-II: GnRH variant 2. GnRH-III: GnRH variant 3. GnRH-IS: GnRH-I analogs.

LH: Luteinizing Hormone.

M: Molar. Pix: Pixels.

TG: Treated Group.

TSH: Thyroid Stimulant Hormone.