CASE REPORT

Totally laparoscopic ureteroneocystostomy with intracorporeal tailoring for primary obstructive megaureter

Anuar Ibrahim Mitre, Jean Felipe Prodocimo Lestingi, Marco Antonio Arap, Antonio Marmo Lucon, Miguel Srougi

Urology - Faculdade de Medicina da Universidade de São Paulo, São Paulo, São Paulo, Brazil.

Email: anuar@mitre.com.br Tel.: 55 11 3069-8080

Laparoscopic procedures have usually been employed as an alternative to open surgery for the management of several urologic problems.¹ Laparoscopic ureteroneocystostomy is rarely reported despite the description of different techniques.²⁻⁷ Ramalingam et al. described a 3case series of successful laparoscopic Boari flap ureteral reimplantations.⁸ Gao et al. also described a 3-case series of laparoscopically ureteroplasties for the treatment of congenital obstructive megaureter with good results.⁹ Only one article considers ureteral tailoring and reimplantation, combining laparoscopic and conventional surgery to create an antireflux mechanism.¹⁰

We report, to our knowledge, the first case of laparoscopic ureteral reimplantation with intracorporeal tailoring for an obstructive megaureter in adults.

CASE DESCRIPTION

A 60-year-old male patient with hypertension, diabetes, dyslipidemia and chronic renal insufficiency not requiring dialysis (serum creatinine of 3,5 mg/dL) was diagnosed with severe left ureterohydronephrosis during a screening sonography. Voiding cystourethrogram revealed no vesicoureteral reflux. Renal dynamic scan showed a functioning left kidney with a split function of 28%. Computed tomography scan demonstrated a marked dilation of the left pyelocaliceal system with reduced thickness of the renal parenchyma associated with a primary megaureter. The right kidney was anatomically and functionally preserved (Figure 1).

The patient was submitted to laparoscopic ureteral reimplantation with intracorporeal tailoring of the distal ureter. The patient was initially positioned supine for intravenous access, general anesthesia, bladder catheterization and orogastric tube placement. He was then positioned in a 30-degree left lateral decubitus; two supportive rolls were placed under his back and pressure points were padded. The patient was taped in position so that his arms, legs and abdomen remained securely in place. The table was then bended as required to assist with gravity retraction of the bowel.

The first trocar (11 mm camera port) was inserted in the lower umbilical lip; two other trocars of 5 and 10 mm were located in the mid clavicular line on the left and right sides for the surgical instruments. A fourth 5 mm port was placed on the right anterior axillary line, immediately above the iliac crest (Figure 2).

The sigmoid was reflected medially and the dilated distal ureter was easily identified. To facilitate its dissection down to the bladder, the ureter was emptied with an 18-G laparoscopic needle. A narrowed 10 mm distal segment of the ureter was identified, ligated at its bladder insertion and ressected. The ureter was longitudinally incised in a 6 cm

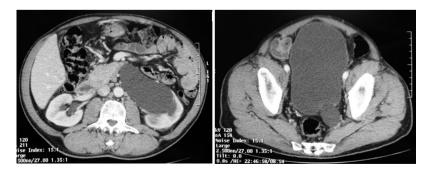

Figure 1 - Computer tomography showing (A) dilated left upper urinary tract and (B) left megaureter close to the bladder.

Copyright © 2011 **CLINICS** – This is an Open Access article distributed under the terms of the Creative Commons Attribution Non-Commercial License (http:// creativecommons.org/licenses/by-nc/3.0/) which permits unrestricted noncommercial use, distribution, and reproduction in any medium, provided the original work is properly cited. extension over a 12-F plastic urethral catheter and intracorporeally tailored using a 4-zero polyglactin running suture (Figure 3).

The bladder was then filled with saline and longitudinally opened in the left posterolateral aspect. A 2.5 cm sub-

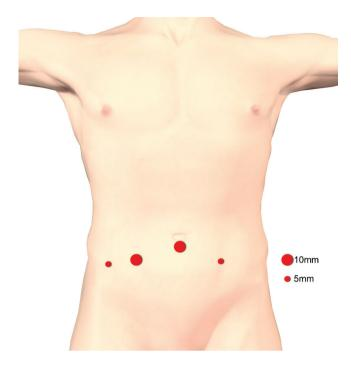

Figure 2 - Schematic drawing of the arrangement of trocars. The primary trocar (11 mm camera port) was inserted in the lower umbilical lip; two other trocars of 5 and 10 mm were located in the mid clavicular line on the left and right sides for the surgeon instruments. A fourth 5mm port was placed for the assistant on the right anterior axillary line, immediately above the iliac crest.

mucosal tunnel was created with blunt dissection at the lowest part of the bladder incision (Figure 4). The ureter was positioned through the submucosal tunnel and a mucosato-mucosa ureterovesical anastomosis was completed with 4-zero polyglactin interrupted sutures. The first stitch comprised the detrusor layer in order to avoid ureteral retraction. A 6Fr Double-J stent was introduced in substitution of the 12F catheter. A running single layer suture with 2-zero polyglactin closed the bladder. An extravesical attachment stitch between detrusor and ureteral adventitia was done with 4-zero polyglactin.

The operative time was 210 minutes. Blood loss was minimal. A left tubular vacuum drain was left in the patient for 48 hours. The Foley catheter was removed on the fourth postoperative day and the patient discharged from the hospital. The Double-J stent was left in the patient for four weeks. Histopathologic analysis of the distal ureter revealed a chronic ureteral inflammation with fibrosis between muscle fibers.

Postoperative course was uneventful and the DTPA-99mTc. DTPA (Diethylenetriaminepentaacetic acid) radioisotopic study four months after surgery demonstrated no ureteral obstruction and an improved left renal function. The voiding cystourethrogram showed no vesico-ureteral reflux on both sides.

DISCUSSION

Although open surgery currently remains the gold standard for lower urinary tract reconstruction, all operative steps can be duplicated laparoscopically.^{1,7,11} There are several techniques available for ureteral reimplantation, with success rates greater than 92%.^{1,6} Nevertheless, some of these procedures have not been widely accepted when done laparoscopically.³

In ureteral reimplantation of a primary megaureter, the ureteral diameter should be reduced from 1/5 to 1/3 of the submucosal length in order to obtain an adequate antireflux mechanism. Some authors have described a technique of extracorporeal tailoring for megaureter in order to allow laparoscopic extravesical transperitoneal antireflux ureteral reimplantation.^{10,12} Duplicating open techniques, we tailored the megaureter laparoscopicaly before its antireflux reimplantation.

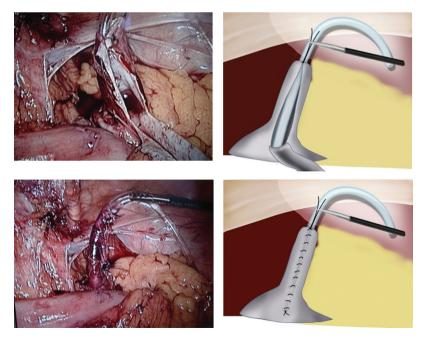

Figure 3 - Longitudinal partial incision of the ureter over a 12-F catheter demonstrated in picture (A) and drawing (B). Megaureter tailored with a running suture over a 12-F catheter showed in (C) picture and (D) drawing. Note the forceps stabilizing the ureter.

A 12-F catheter was used to establish ureteral diameter. One of the most important steps of this procedure is ureteral stabilization. It facilitates tailoring and suturing over the plastic catheter, as well as the correct positioning of the ureter inside the submucosal tunnel before bladder anastomosis. In order to stabilize the ureter, we used laparoscopic forceps and a distal ureteral stitch to fixate the catheter. The correct ureteral width could then be easily obtained and the remaining ureter sewn over the catheter.

Opening the bladder wall longitudinally down to its base facilitated the dissection of the submucosal path and avoided ureteral kinks after reimplantation. In addition, the bladder base is the recommended area for ureteral reimplantation as it is more stable and may allow easier identification of the ureteral orifice in case a stent is needed post-operatively.

The surgery was done in an adult patient and may be considered an alternative to open surgery. It facilitated correct positioning of the neoureteral orifice inside the bladder, which is harder to reach in this population because of its pelvic situation. Its feasibility should be also confirmed in pediatric patients and greater investigation is required to evaluate long-term efficacy.

REFERENCES

 Symons S, Kurien A, Desai M. Laparoscopic ureteral reimplantation: a single center experience and literature review. J Endourol. 2009;23:269-74, doi: 10.1089/end.2008.0266.

- Kamat N, Khandelwal P. Laparoscopic extravesical ureteral reimplantation in adults using intracorporeal freehand suturing: report of two cases. J Endourol. 2005;19:486-90, doi: 10.1089/end.2005.19.486.
- Anderson KR, Clayman RV. Laparoscopic lower urinary tract reconstruction. World J Urol. 2000;18:349-54, doi: 10.1007/s003450000149.
- Kutikov A, Guzzo TJ, Canter DJ, Casale P. Initial experience with laparoscopic transvesical ureteral reimplantation at the Children's Hospital of Philadelphia. J Urol. 2006;176:2222-5, doi: 10.1016/j.juro. 2006.07.082.
- Mitre AI, Pagotto VC, Crivellaro VA. Laparoscopic treatment of refluxing segmental megaureter. Int Braz J Urol. 2005;31:356-8, doi: 10. 1590/S1677-55382005000400009.
- Heidenreich A, Ozgur E, Becker T, Haupt G. Surgical management of vesicoureteral reflux in pediatric patients. World J Urol. 2004;22: 96-106.
- Gill IS, Ponsky LE, Desai M, Kay R, Ross JH. Laparoscopic cross-trigonal Cohen ureteroneocystostomy: novel technique. J Urol. 2001;166:1811-4, doi: 10.1016/S0022-5347(05)65680-7.
- Ramalingam M, Senthil K, Ganapathy M. Laparoscopic Boari flap repair: Report of 3 cases. J Laparoendosc Adv Surg Tech. 2008;18:271-5, doi: 10. 1089/lap.2007.0025.
- Gao ZL, Zhang P, Yang DD, Men CP, Wang L, Sun DK, et al. Laparoscopically ureteroplasty in treatment of congenital obstructive megaureter in childhood: report of 3 cases. Zonghua Yi Xue Za Zhi (Chin J Med Genet). 2007;87:1423-4.
- Ansari MS, Mandhani A, Khurana N, Kumar A. Laparoscopic ureteral reimplantation with extracorporeal tailoring for megaureter: a simple technical nuance. J Urol. 2006;176:2640-2, doi: 10.1016/j.juro.2006. 08.025.
- Rassweiler JJ, Gözen AS, Erdogru T, Sugiono M, Teber D. Ureteral reimplantation for management of ureteral strictures: a retrospective comparison of laparoscopic and open techniques. Eur Urol. 2007;51:512-22, doi: 10.1016/j.eururo.2006.08.004.
- Ramalingam M, Senthill K, Pai MG. Modified technique of laparoscopic assisted surgeries (transportal). J Endourol. 2008;22:2681-5, doi: 10.1089/ end.2008.0209.