einstein

Official Publication of the Instituto Israelita de Ensino e Pesquisa Albert Einstein

ISSN: 1679-4508 | e-ISSN: 2317-6385

How to cite this article:

Cruvinel Neto J, Marcondes VR, Ribeiro Junior MA. Assessing how emergency and trauma ultrasonography is taught to medical students. einstein (São Paulo). 2019;17(1):eAO4469. http://dx.doi.org/10.31744/einstein_journal/ 2019AO4469

Corresponding author:

José Cruvinel Neto Rua Prof. Enéas de Siqueira Neto, 340 Jardim das Imbuias Zip code: 04829-300 – São Paulo, SP, Brazil Phone: (55 11) 2141-8555 E-mail: jcruvinel@prof.unisa.br

Received on: Mar 10, 2018

Accepted on: Aug 21, 2018

Conflict of interest: none.

Copyright 2019

This content is licensed under a Creative Commons Attribution 4.0 International License.

ORIGINAL ARTICLE

Assessing how emergency and trauma ultrasonography is taught to medical students

Avaliação do ensino de ultrassonografia em urgência e trauma para graduandos em Medicina

José Cruvinel Neto¹, Vinicius Rinaldi Vieira Marcondes¹, Marcelo Augusto Fontenelle Ribeiro Junior²

¹ Universidade de Santo Amaro, São Paulo, SP, Brazil.
 ² Hospital São Luiz, São Paulo, SP, Brazil.

DOI: 10.31744/einstein_journal/2019A04469

ABSTRACT

Objective: To evaluate a method aimed at teaching ultrasound techniques to medical students in emergency settings. **Methods:** A prospective study conducted with 66 sixth-year undergraduate medical students. Students participated in theory and practicing sessions with a 5-hour load; knowledge acquisition was assessed through pre- and post-course and 90-day tests. A questionnaire were distributed to the students after course completion for theoretical and practical knowledge assessment. **Results:** Average pre-test grade in theoretical content evaluation was 4.9, compared to 7.6 right after course completion, and 5.9 within 90 days (p < 0.001). Questions addressing technical aspects and image acquisition were mostly answered correctly; in contrast, questions related to clinical management of patients tended to be answered incorrectly. In practical evaluation, 54 students (81.8%) were able to correctly interpret images. **Conclusion:** Ultrasound applicability and image acquisition techniques can be taught to medical students in emergency settings. However, teaching should be focused on technical aspects rather than clinical management of patients.

Keywords: Ultrasonography; Multiple trauma; Emergency medicine; Teaching; Educational measurement

RESUMO

Objetivo: Avaliar metodologia para o ensino de técnicas de ultrassom para estudantes de Medicina em ambiente de emergência. **Métodos:** Estudo prospectivo realizado com 66 alunos do sexto ano de graduação em Medicina. Os alunos participaram de aulas teóricas e práticas com carga de 5 horas, e os conhecimentos adquiridos foram avaliados em provas antes, logo depois e 90 dias após o curso. Após a conclusão das aulas, foi distribuído um questionário aos alunos, tendo sido avaliados os conhecimentos teórico e prático. **Resultados:** Nas avaliações teóricas, a média do grau de pré-teste foi de 4,9, com aumento observado para 7,6 após o término do curso, e de 5,9 para o teste de 90 dias (p < 0,001). Questões sobre aspectos técnicos e aquisição de imagens foram mais frequentemente respondidas, e aquelas relacionadas ao manejo clínico foram as mais respondidas incorretamente. Na avaliação prática, 54 alunos (81,8%) conseguiram interpretar as imagens. **Conclusão:** Foi possível ensinar o uso de técnicas de ultrassom em um ambiente de emergência para estudantes na faculdade de Medicina e instruí-los em técnicas de aquisição de imagens, mas a instrução deve se concentrar em aspectos técnicos, e não em gerenciamento clínico.

Descritores: Ultrassonografia; Traumatismo múltiplo; Medicina de emergência; Ensino; Avaliação educacional

INTRODUCTION

History-taking and physical examination are critical aspects of semiology. However, some common adverse conditions in emergency and urgent care settings, such as high levels of noise, limited space between stretchers, inability to mobilize patients and patient clinical status, may prevent proper execution of these propedeutic techniques.

Classic semiology is also ineffective in 10% of high-energy trauma patients presenting with signs of abdominal injury during physical examination, or in cases of moderate to severe traumatic brain injury with nonspecific physical signs, which may confuse the examining physician.^(1,2) The same applies to clinical emergencies involving hemodynamically unstable patients requiring monitoring, when reliable hemodynamic data cannot be obtained from vital signs, measurements of central venous pressure or even pulmonary artery catheter.⁽³⁾ Therefore, classical propedeutic procedures may fail to contribute relevant information required for decisionmaking in urgent and emergency care of trauma or non-trauma patients.

The advent of novel technologies has made it possible to develop bedside ultrasound techniques aimed to assess patients in these critical situations, in an effort to improve diagnosis and management. Examination of bedridden patients without having to transfer them to a different sector, immediate image analysis and the possibility to dispense without contrast agents and perform serial exams are some of the advantages of bedside ultrasonography (US). This technique can also be used for hemodynamic assessment, guided venous and arterial puncture, intracranial pressure measurement and deep vein thrombosis diagnosis.^(4,5)

Teaching programs aimed at medical students or residents seeking bedside US training are currently scarce in Brazil. One of these programs is offered by Faculdade Israelita de Ciências da Saúde (FICS) and combines bedside US techniques with Team Base Learning (TBL) in the first undergraduate years. Another option would be training courses provided by several medical societies and hospitals, albeit with an average load of 8 hours, including theoretical and practicing sessions.⁽⁶⁾ Given the operator-dependent nature of US, courses must define different levels of training and limits, and establish the advantages of appropriate use of US by integrating physical examination and clinical data, so as to meet learning requirements and allow the acquisition of the necessary competence for routine application of the technique.⁽⁷⁾ Physicians need to develop cognitive and psychomotor skills before they can incorporate US into their clinical practice.⁽⁸⁾ The ability to interpret images precedes mastery of image acquisition techniques due to errors associated with poor gain adjustment and ensuing inappropriate image depth, which can be overcome with persistent training.⁽⁹⁾ Bedside US specialists are thought to lose the skill level required to acquire, interpret and understand images within approximately one year.⁽¹⁰⁾

The inclusion of this new technology in medical residency and even undergraduate programs is recommended to prevent lack of continuity and facilitate the learning curve.⁽¹¹⁻¹³⁾ However, this remains to be accomplished in most services in Brazil. Alternatively, bedside US may be integrated into the medical education syllabus in an effort to mitigate ultrasound education *deficits*.

OBJECTIVE

To evaluate the current model employed to teach urgent and emergency ultrasonography to undergraduate medical students.

METHODS

A prospective study conducted at the *Hospital Geral* do Grajaú, at São Paulo (SP), Brazil, with sixth-year undergraduate medical students at *Universidade Santo Amaro*, from May to September 2015. This study was submitted to and approved by the Ethics Committee of the institution, protocol 1.070.632/20015, CAAE: 45243215.6.0000.5447. All undergraduate students agreed to participate and signed an informed consent. They were allocated to groups of eight or nine students according to medical school rotations, and were submitted to a workload of 5 hours, including theory and practicing sessions.

Program content distribution is shown in table 1. Following an introductory theory session to each topic, acoustic windows were demonstrated and practiced by all students. The same young male mannequin was used for all groups; theory and practicing sessions were taught by the same professional, namely a certified expert in urgent and emergency US.

Practical sessions began with demonstrations of Focused Assessment with Sonography for Trauma (FAST) and acoustic windows of the lung; students then practiced these until adequate visualization had been achieved. The following parameters were considered appropriate for these windows: hepatorenal space (visualization of the diaphragm, liver and kidneys); splenorenal space (visualization of the diaphragm, spleen and kidneys); perivesical space (visualization

Table 1. Syllabus content

Description	Category	Hour load (minutes)
Basic aspects of ultrasonography and transducers	Theory session	40
FAST	Theory session	40
Pulmonary ultrasound	Theory session	40
Practical session	Practical session	40
Hemodynamic evaluation - cardiac windows and vena cava	Theory session	40
Guided vascular access	Theory session	20
Practical session	Practical session	40
Case discussion	Interactive session	40
Total		300

FAST: Focused Assessment with Sonography for Trauma.

of the extra- and intraperitoneal portions of the bladder); pericardium (visualization of the heart and pericardium); lung (visualization of pleural sliding between two ribs).

Practical sessions continued with demonstrations of the long and short parasternal windows, apical window and vena cava. Visualization of the following structures was deemed appropriate in these cases: parasternal long window (left ventricle, mitral valve and left atrium); parasternal short window (left ventricle and papillary muscles); apical window (four cardiac chambers); and inferior vena cava (inferior vena cava at right atrium junction).

Students were evaluated for acquisition of theoretical and practical knowledge. Theoretical knowledge evaluation consisted of a ten-question multiple-choice test (Appendix 1) completed prior to, right after and 90 days after the course (pre-course, post-course and 90-day tests, respectively). Test questions addressed technical aspects, FAST, the lung, hemodynamic assessment, vascular accesses and clinical applications of US. Practical evaluation addressed acquired skills, as follows: one out of five pre-determined skills (hepatorenal, splenorenal, perivesical, lung or cardiac acoustic window) was selected through a draw; students then had 5 minutes to demonstrate corresponding images using Venue 50[®] ultrasound system (GE Healthcare, USA).

Students were then asked to complete a questionnaire addressing changes noted after the course, including the degree of subject knowledge enhancement. Questionnaire responses were rated according to the following Likert scale: 1 for nothing; 2, little; 3, neutral; 4, very much; and 5, extremely. Data analysis was based on average scores.⁽¹⁴⁾ Students averaging 4 or over were thought to have provided satisfactory answers.

Categorical variables (sex, evaluation, practical skills and specialty of choice) were described using frequency distributions; numerical variables (age, final grades and course time) were described using measures of central tendency and variability. Associations between final grades according to test application time (prior to, just after or 90 days after the course) were investigated using analysis of variance with repeated measures. Data normality (final grades) was tested using the Shapiro-Wilk test. Box-plots were used to display final grade data distribution. The level of significance was set at 5%. Statistical analyses were performed using software (STATA version 10.0).

RESULTS

The mean age of 66 students was 25.8 years and most (65.2%) were women. Average pre-course grade (theoretical content evaluation) was 4.9, compared to 7.6 just after the course and 5.9 3 months later (p < 0.001). Final grade distribution is shown in figure 1. Only one student failed to complete the 90-day test.

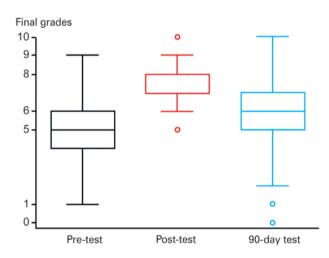

Figure 1. Test grade distribution per quartile. Black, red and blue plots represent pre-course, post-course and 90-day test grades, respectively

Pre-course, post-course and 90-day test questions are listed in table 2. Higher success rates were clearly associated with questions addressing technical aspects, FAST and hemodynamic assessment. Most students failed to provide correct answers to questions addressing clinical applications of US, even after course completion. Overall, the number of correct answers decreased between post-course and 90-day tests. As regards practical evaluation, Skill III was more frequently selected (16 cases; 24.2%), followed by Skill V (15 cases; 22.7%), Skills II and IV (12 cases; 18.2%), and Skill I (11 cases; 16.7%). Fifty-four students (81.8%) were able to obtain correct images after classes, with 100% success rate limited to the acoustic window of the lung. Distribution per selected skill is shown in table 3.

Questionnaire responses revealed that most of students considered the inclusion of ultrasound training into medical education to be important. However, most reported not feeling confident to operate a bedside ultrasound machine after such limited training (Table 4).

Table 2. Distribution of responses, by topics of questions

			Tests		
Topics of questions	Answers	Pre n (%)	Post n (%)	90-day n (%)	p value
Technical aspects	Wrong	46 (69.7)	6 (9.1)	28 (43.1)	< 0.001
	Correct	20 (30.3)	60 (90.9)	37 (56.9)	
Technical aspects	Wrong	43 (65.2)	7 (10.6)	19 (29.2)	< 0.001
	Correct	23 (34.8)	59 (89.4)	46 (70.8)	
Clinical application	Wrong	37 (56.1)	55 (83.3)	50 (76.9)	< 0.001
	Correct	29 (43.9)	11 (16.7)	15 (23.1)	
FAST	Wrong	36 (54.6)	2 (3.0)	25 (38.5)	< 0.001
	Correct	30 (45.4)	64 (97.0)	40 (61.5)	
Clinical application	Wrong	48 (72.7)	60 (90.9)	54 (83.1)	0.018
	Correct	18 (27.3)	6 (9.1)	11 (16.9)	
Lung	Wrong	62 (93.9)	9 (13.6)	36 (55.4)	< 0.001
	Correct	4 (6.1)	57 (86.4)	29 (44.6)	
Clinical application	Wrong	22 (33.3)	3 (4.6)	18 (27.7)	< 0.001
	Correct	44 (66.7)	63 (95.4)	47 (72.3)	
Vascular access	Wrong	16 (24.2)	10 (15.2)	10 (15.4)	< 0.001
	Correct	50 (75.8)	56 (84.8)	55 (84.6)	
Hemodynamic evaluation	Wrong	14 (21.2)	1 (1.5)	8 (12.3)	< 0.001
	Correct	52 (78.8)	65 (98.5)	57 (87.7)	
FAST	Wrong	13 (19.7)	6 (9.1)	9 (13.8)	
	Correct	53 (80.3)	60 (90.9)	56 (86.2)	< 0.001

p value obtained by Cochran's Q test

FAST: Focused Assessment with Sonography for Trauma

Table 3. Distribution per selected skills (66 cases)

	Conc	Concept		
Practical skill	Yes	No		
	n (%)	n (%)		
Skill I – hepatorenal window	10 (90.9)	1 (9.1)		
Skill II – splenorenal window	8 (66.7)	4 (33.3)		
Skill III – perivesical window	13 (81.2)	3 (18.8)		
Skill IV – pulmonary window	12 (100.0)	0		
Skill V – parasternal long-axis window	11 (73.3)	4 (26.7)		
Total	54 (81.8)	12 (18.2)		

 Table 4. Results of evaluation questionnaire after class, considering weighted averages from the Likert scale

Question	Min-Max	Average
The training time was ideal for acquiring knowledge	2-5	4.06
l acquired basic and technical knowledge of ultrasound	3-5	4.42
I am able to operate an ultrasound machine for bedside evaluation	2-5	3.56
I feel confident in operating an ultrasound machine	2-5	3.33
The course improved my patients' care	3-5	4.36
Ultrasound training should be part of the undergraduate syllabus	2-5	4.89
I consider a portable ultrasound machine useful in my daily life	1-5	4.52
The course met my expectations	3-5	4.74
The course provided knowledge that is important for my future professional training	3-5	4.68
The course served as motivation to make decisions about my future medical specialty		3.17

Likert scale: 1 - none/nothing; 2 - little; 3 - neutral; 4 - very; 5 - extremely.

DISCUSSION

Bedside US can be used as a work-up tool to guide quick and effective management of emergency trauma and non-trauma patients. The technique was initially investigated and applied by emergency physicians in the 1980s, and has been enjoying rapid expansion over the last 20 years.⁽¹⁵⁾ Bedside US is applicable to a myriad of medical conditions, as a procedural guiding or diagnostic assessment modality.⁽¹⁶⁾ Ferrada et al., reported US-based management changes in 96% of cases involving trauma patients aged over 65 years.⁽¹⁷⁾ Hemodynamic resuscitation can also be easily be performed in all cases under US guidance, as it allows determination of crystalloid or vasoactive drug needs in shock reversion.⁽¹⁸⁻²⁰⁾

Studies have shown that US techniques are best taught to undergraduate students in emergency and trauma settings.⁽²¹⁻²⁴⁾ The major challenge is to define the best way to offer emergency and trauma US training as part of the medical undergraduate program. In June 2014, the Association for Medical Ultrasound held a forum aimed to design a roadmap for integration of US into the medical education syllabus.⁽²⁵⁾

In a recent systematic review, Mohammad et al., analyzed 52 articles on bedside US teaching methods and concluded that 2-day courses would be ideal – 1 day dedicated to theory and practicing sessions in healthy human models (four hours each) and 1 day to practice on animal models and simulators, case discussion and videos.⁽⁶⁾ However, according to Hempel et al., only 12% of information acquired is retained within 14 days of course completion; authors of that study suggested

einstein -

shorter theory sessions and additional daily practice after the course may improve retention rates.⁽²⁶⁾ Likewise, this study revealed a 55% greater retention rate in post-course compared to pre-course tests, and a 22% drop within 90 days. Therefore, short courses do not seem to provide effective US training and should be aimed at overall update and skill enhancement.

Lewiss et al., believed optimal competence depends upon the development of image acquisition and interpretation skills, and understanding of associations between US images and therapeutic decision-making.⁽²⁷⁾ The most common errors observed over the course of the learning period are related to gain settings and insufficient image depth, failure to recognize anatomical structures and misinterpretation of free fluids. However, these deficiencies tend to be corrected as more exams are performed and more experience gained.⁽⁹⁾ As regards clinical applicability of US, the training offered proved insufficient for specific knowledge acquisition, as related questions addressed multidisciplinary issues and involved clinical management of patients, which require not only mastery of image acquisition techniques and interpretation skills, but also more specific knowledge of urgent and emergency care. Hence, the incorporation of urgent and emergency US techniques into medical training may be a good strategy to promote adequate, safe and supervised learning. Given technical skills must be acquired along with other medical course disciplines and later during specialized medical training, US teaching should be aimed at technical skill acquisition rather than clinical management of patients.

Image acquisition ability assessment revealed that most of the students were able to obtain correct images, although 100% accuracy was limited to the acoustic window to the lung, as previously reported; the splenorenal window was associated with the highest level of difficulty (66.7% accuracy).⁽²⁸⁾ Bedside US techniques were not associated with high levels of difficulty; therefore, images acquired were probably highly accurate.

Most students considered the teaching of urgent and emergency US in undergraduate medical education to be very important for improved patient care and knowledge acquisition for future training; however, they did not feel competent to operate an US machine in clinical practice.^(13,21,29,30)

As regards US teaching methodology in this study, some limitations should be taken into account. First, students were taught and evaluated by the same professional. Second, the level of difficulty of questions interrogating theoretical content required deeper specific knowledge of clinical behaviors beyond student capabilities at that point in time. Short course duration is yet another limitation. Also, the fact that undergraduates had not received any ultrasound training in preclinical years may have negatively impacted their performance in proposed assessments, as they lacked the necessary clinical background. Further studies should be conducted at different institutions for comparative analysis of teaching methods and performance in assessments aimed exclusively at US imaging skills acquired over the course of undergraduate training.

CONCLUSION

The teaching of urgent and emergency ultrasonography can be incorporated into the medical education syllabus and should enable students to learn how to acquire ultrasound images and promote further clinical reasoning development.

ACKNOWLEDGMENTS

We thank all students from *Universidade Santo Amaro* for participating in this study.

AUTHORS' INFORMATION

Cruvinel Neto J: http://orcid.org/0000-0003-3486-0845 Marcondes VR: http://orcid.org/0000-0001-8065-0465 Ribeiro Junior MA: http://orcid.org/0000-0003-0247-494X

REFERENCES

- Ali J, Rozycki GS, Campbell JP, Boulanger BR, Waddell JP, Gana TJ. Trauma ultrasound workshop improves physician detection of peritoneal and pericardial fluid. J Surg Res. 1996;63(1):275-9.
- Michetti CP, Sakran JV, Grabowski JG, Thompson EV, Bennett K, Fakhry SM. Physical examination is a poor screening test for abdominal-pelvic injury in adult blunt trauma patients. J Surg Res. 2010;159(1):456-61.
- Oren-Grinberg A, Talmor D, Brown SM. Focused critical care echocardiography. Crit Care Med. 2013;41(11):2618-26.
- 4. Ayuela Azcárate JM, Clau-Terré F, Vicho Pereira R, Guerrero de Mier M, Carrillo López A, Ochagavia A, López Pérez JM, Trenado Alvarez J, Pérez L, Llompart-Pou JA, González de Molina FJ, Fojón S, Rodríguez Salgado A, Martínez Díaz MC, Royo Villa C, Romero Bermejo FJ, Ruíz Bailén M, Arroyo Díez M, Argueso García M, Fernández Fernández JL; Grupo de Trabajo de Cuidados Intensivos Cardiológicos y RCP de la SEMICYUC. [Consensus document on ultrasound training in Intensive Care Medicine. Care process, use of the technique and acquisition of professional skills]. Med Intensiva. 2014;38(1):33-40. Spanish.
- Cruvinel Neto J. Ultrassonografia em urgências e emergências. In: Ribeiro Junior MA, editor. Fundamentos em Cirurgia do Trauma. Rio de Janeiro: Guanabara Koogan; 2016. p. 65-72.
- Mohammad A, Hefny AF, Abu-Zidan FM. Focused Assessment Sonography for Trauma (FAST) training: a systematic review. World J Surg. 2014;38(5):1009-18. Review.

- Arienti V, Di Giulio R, Cogliati C, Accogli E, Aluigi L, Corazza GR; Ultrasound SIMI Study Group. Bedside ultrasonography (US), echoscopy and US point of care as a new kind of stethoscope for Internal Medicine Departments: the training program of the Italian Internal Medicine Society (SIMI). Intern Emerg Med. 2014;9(7):805-14. Review.
- Feller-Kopman D. Ultrasound-guided internal jugular access: a proposed standardized approach and implications for training and practice. Chest. 2007; 132(1):302-9. Review.
- Jang T, Kryder G, Sineff S, Naunheim R, Aubin C, Kaji AH. The technical errors of physicians learning to perform focused assessment with sonography in trauma. Acad Emerg Med. 2012;19(1):98-101.
- Kimura BJ, Sliman SM, Waalen J, Amundson AS, Shaw DJ. Retention of ultrasound skills and training in "point-of-care" cardiac ultrasound. J Am Soc Echocardiogr. 2016;29(10):992-7.
- Parks AR, Atkinson P, Verheul G, Leblanc-Duchin D. Can medical learners achieve point-of-care ultrasound competency using a high-fidelity ultrasound simulator?: a pilot study. Crit Ultrasound J. 2013;5(1):9-14.
- Heinzow HS, Friederichs H, Lenz P, Schmedt A, Becker JC, Hengst K, et al. Teaching ultrasound in a curricular course according to certified EFSUMB standards during undergraduate medical education: a prospective study. BMC Med Educ. 2013;13(1):84-92.
- Fagley RE, Haney MF, Beraud AS, Comfere T, Kohl BA, Merkel MJ, Pustavoitau A, von Homeyer P, Wagner CE, Wall MH; Society of Critical Care Anesthesiologists. Critical care basic ultrasound learning goals for American Anesthesiology critical care trainees: recommendations from an expert group. Anesth Analg. 2015;120(5):1041-53. Review.
- 14. Likert R. A technique for the measurement of attitudes. Arch Psycology. 1932; 22:5-55.
- Arntfield R, Pace J, Hewak M, Thompson D. Focused transesophageal echocardiography by emergency physicians is feasible and clinically influential: observational results from a novel ultrasound program. J Emerg Med. 2016; 50(2):286-94.
- Moore CL, Copel JA. Point-of-care ultrasonography. N Engl J Med. 2011; 364(8):749-57.
- Ferrada P, Vanguri P, Anand RJ, Whelan J, Duane T, Aboutanos M, et al. A, B, C, D, echo: limited transthoracic echocardiogram is a useful tool to guide therapy for hypotension in the trauma bay-a pilot study. J Trauma Acute Care Surg. 2013;74(1):220-3.
- Soucy ZP, Mills LD. American Academy of Emergency Medicine position statement: ultrasound should be integrated into undergraduate medical education curriculum. J Emerg Med. 2015;49(1):89-90.

- Zieleskiewicz L, Muller L, Lakhal K, Meresse Z, Arbelot C, Bertrand PM, Bouhemad B, Cholley B, Demory D, Duperret S, Duranteau J, Guervilly C, Hammad E, Ichai C, Jaber S, Langeron O, Lefrant JY, Mahjoub Y, Maury E, Meaudre E, Michel F, Muller M, Nafati C, Perbet S, Quintard H, Riu B, Vigne C, Chaumoitre K, Antonini F, Allaouchiche B, Martin C, Constantin JM, De Backer D, Leone M; CAR'Echo and AzuRea Collaborative Networks. Point-ofcare ultrasound in intensive care units: assessment of 1073 procedures in a multicentric, prospective, observational study. Intensive Care Med. 2015; 41(9):1638-47.
- Lee CW, Kory PD, Arntfield RT. Development of a fluid resuscitation protocol using inferior vena cava and lung ultrasound. J Crit Care. 2016;31(1):96-100. Review.
- Gogalniceanu P, Sheena Y, Kashef E, Purkayastha S, Darzi A, Paraskeva P. Is basic emergency ultrasound training feasible as part of standard undergraduate medical education? J Surg Educ. 2010;67(3):152-6.
- 22. Jeppesen KM, Bahner DP. Teaching bedside sonography using peer mentoring: a prospective randomized trial. J Ultrasound Med. 2012;31(3):455-9.
- Amini R, Stolz LA, Hernandez NC, Gaskin K, Baker N, Sanders AB, et al. Sonography and hypotension: a change to critical problem solving in undergraduate medical education. Adv Med Educ Pract. 2016;7:7-13.
- Amini R, Stolz LA, Javedani PP, Gaskin K, Baker N, Ng V, et al. Point-of-care echocardiography in simulation-based education and assessment. Adv Med Educ Pract. 2016;7:325-8.
- American Institute of Ultrasound in Medicine (AIUM). Forum on Ultrasound in Medical Education. A Roadmap for Integrating Ultrasound Into Medical School Curricula [Internet]. New York: AIUM; 2014 [cited 2018 Dec 3]. Available from: http://files.aium.org/MedEd/MedEd_Forum_Handout.pdf
- Hempel D, Stenger T, Campo Dell' Orto M, Stenger D, Seibel A, Röhrig S, et al. Analysis of trainees' memory after classroom presentations of didactical ultrasound courses. Crit Ultrasound J. 2014;6(1):10.
- Lewiss RE, Hoffmann B, Beaulieu Y, Phelan MB. Point-of-care ultrasound education: the increasing role of simulation and multimedia resources. J Ultrasound Med. 2014;33(1):27-32. Review.
- Andersen GN, Viset A, Mjølstad OC, Salvesen O, Dalen H, Haugen BO. Feasibility and accuracy of point-of-care pocket-size ultrasonography performed by medical students. BMC Med Educ. 2014;14(1):156-61.
- Amini R, Stolz LA, Gross A, O'Brien K, Panchal AR, Reilly K, et al. Theme-based teaching of point-of-care ultrasound in undergraduate medical education. Intern Emerg Med. 2015;10(5):613-8.
- Rempell JS, Saldana F, DiSalvo D, Kumar N, Stone MB, Chan W, et al. Pilot point-of-care ultrasound curriculum at harvard medical school: early experience. West J Emerg Med. 2016;17(6):734-40.

einstein _____

1. A single be technical spects of discourd, which of the following is incorrent? a) In Part Part of the interformed multiple of the following is incorrent? b) The Transformed and the second multiple of the discourd and the part of the part of the part of the discourd and the discourd and the part of the discourd and the part of the discourd and the discourd and the part of the discourd and the discourd and the part of the discourd and the discourd and the part of the discourd and the discourd and the part of the discourd and the part of the discourd and the discourd and the part of the discourd and the discourd and the part of the discourd and			
		Appendix 1 – QUESTIONS	
		ng is incorrect?	
		nergy waves to the patient.	
	-		
 a) Particly and window is derived on a cooper crystale. a) Particly window into the year. Physical examination revealed clear ainveys, normal breaching sounds, BP 12080mmHg, HR 68bpm, painful addomen with no signs of perinomis and Gagoos 16. The best approach is to: a) Partom RAST. b) Phorom RAST. b) Phoromedical coloritory perinds and Gagoos 16. The best approach is to: c) Partom RAST. b) Phoromedical coloritory perinds and coloritory perinds. c) Phoromedical coloritory perinds and the application of perinds and application inprices. c) The provide window is the is of pravate fluid accumulation. c) Phoromedical coloritory detection of the aborning fluid monoton. c) Phoromedical coloritory detection of the aborning fluid monoton. c) Phoromedical coloritory detection of the aborning fluid monoton. c) Phoromedical coloritory detection of the aborning fluid monoton. c) Phoromedical coloritory of the prevent with a peretaxing lesion at the level of the 7th left intercostal space. Utrasound examination reveals lung sliding and negative FAST What is the react course of actions of adord the patient home with apperciptions. c) Phoromedical coloritory fluid prevents with a peretaxing lesion at the level of the 7th left intercostal space. Utrasound examination reveals lung sliding and negative FAST What is the react course of action? d) Phoromedical coloritory fluid prevents with apperciption proceptions. c) Phoromedical coloritory fluid prevents with apperciption.			
3. A point was admitted after having been hit by eace Physical examination revealed clear aiways, normal breathing sounds, BP 120,80mmHg, HR Bibpen, painful abdomen with no signs of phintonia ad Gaugay 15. The biest approach is to: a) Perform flagraced pointenal Wage. b) Perform flagraced pointenal Wage. c) Perform flagraced pointenation Proveated pointenation reveals Long sliding and negative PAST. What is the stere of the fifth interconsal space. c) Perform flagraced additional CC. c) Pointenation and each the patient fragrace providers. c) Perform flagraced pointenation reveals wage. c) Perform flagraced pointenating (Passian Performating Performation Perfor	c) Low frequency transducers are better suited for venipuncture, as the	e procedure requires low depth penetration.	
of periodin and Glagovi 5. The best approach is to: 9 Perform ACT 9 Perform ACT			
a) Parform farson: () Recommend exploratory logacitory interview logacits perturned logacity logacity logacity logacity perturned logacity logacity logacity perturned logacity logacit		nation revealed clear airways, normal breathing sounds, BP 120/80mmHg, HR 86bpm, painful abdomen with no signs	
 Partorn disposito patronal lange. Partorn disposito patronal lange. Partorn disposito patronal lange. Partorn disposito patronal lange. Partornal disposito disposito patronal lange. Partornal disposito disposi disposito dis	-		
 Phofon diagnostic periodeal large. Request abdominal C. A reguined SAC: A reguined SAC: The procedure should only be carried out on hemodynamically unstable patients. The procedure allows detection of free abdominal fluid from 250mi. A patient with a fistory of fall presents with a penetrating lesion at the level of the 7rd left intercostal space. Utrasound examination reveals lung sliding and negative FAST. What is the net outcas of action? Photom lagrostory Definin the crosst at the level of the fifth intercostal space. Photom lagrostory Obtain the crisst at the level of the fifth intercostal space. Request addominal CI. Obtain the crisst at the level of the fifth intercostal space. Photom lagrostory Definin the crosst at the level of the fifth intercostal space. Photom lagrostory Obtain the crisst at the level of the fifth intercostal space. Request addominal CI. Obtain the crisst at the level of the fifth intercostal space. Request addominal CI. Obtain the crisst at the level of the fifth intercostal space. Record alternative: Obtain the crisst at the level of the fifth intercostal space. Record alternative: Obtain the crisst at the level of the fifth intercostal space. Obtain the crisst at the level of the fifth intercostal space. Obtain the crisst at the level of the fifth intercostal space. Obtain the crisst at the level of the fifth intercostal space. Obtain the crisst at the level of the fifth intercostal space. Obtain the crisst at the level of the fifth intercostal space. Obtain the crisst at the level of the fifth intercostal space. Obtain the drost at space fifth esting the proteon the s			
 It Page reader advantual CT. A regards FAST: It Page reader as should only be carried out on hemodynamically unstable patients. It Page reader are builts of define backeria and specific inprise. It Page reader are builts of define backeria and specific inprise. A patient with a history of fall presents with a percentating leaion at the level of the 7ⁿ left intercostal space. Ultrasound examination reveals lung sliding and negative FAST. What is the react course of action? I Parton devine and addominal CT. I) Diam he chest at the level of the fifth intercostal space. I) Page contrast enhanced addominal CT. I) Show our entit a level of the fifth intercostal space. I) Page contrast enhanced addominal CT. I) Show our entit a level of the fifth intercostal space. I) Page contrast enhanced addominal CT. I) Show our entit a level of the fifth intercostal space. I) Page contrast enhanced addominal CT. I) Show out and space accomparate or reading page is consistent with phromaty edema. I) Almose are consistent with phromaty edema. I) Almose are consistent with phromaty edema. I) Page contrast enhanced addominal CT. I) Page contrast endities on Ling surface. What is the next course of accomparative gravity and presence of Almose on Ling surface. What is the next course of accomparative gravity and presence of Almose on Ling surface. What is the next course of accomparative gravity and presence of Almose on Ling surface. What is the next course of accomparative gravity and presence of Almose on Ling surface. What is the next course of accomparative gravity and presence of Almose on Ling surface. What is the next course of accomparative gravity and presence of Almose on Ling surface. What is the next course of accomparative gravity and presence of Almose on Ling su			
4. As regards FAST: 1) The previous indivious in the site of greater fluid accumulation. 1) The providual indivious in the site of greater fluid accumulation. 1) The providual indivious in the site of greater fluid accumulation. 2) The providual indivious interview of addominal fluid from 200mL. 5. A patient with a history of fail presents with a prestrating less in at the level of the 7 ^h left intercostal space. Ultrasound examination reveals lung sliding and negative FAST. What is the next course of action? 3) Priorin baccostry. b) Drain the cheat at the level of the fifth intercostal space. 3) Shinth evolution and and the patient tome with appropriate prescriptions. 6. Chooses the correct atternative. 3) Detection of lung sliding sign is consistent with pneumothorax. b) Allows are consistent with pulmonary odema. c) Ultrasound is less sensitive and precific ac compared to radiography. c) Ultrasound is less sensitive and specific ac compared to radiography. c) Ultrasound is less sensitive and specific ac compared to radiography. c) Ultrasound is less sensitive and specific ac compared to radiography. c) Ultrasound is less sensitive and precific ac only surface. What is the next course of action? a) Increase introdenative fluid results. c) Adverse interview of a presence of Allees on lung surface. What is the next course of action? a) Increase interview of a presence of Allees on lung surface. What is the next course of action? b) Sant dobutamine. c) Horner organization contrast with apprestry. c) All argument and a lineasive anterial pressure monitoring. c) Sant dobutamine. c) Horner organization contrast with apprestry. c) All argument and a lineasive anterial pressure monitoring. c) Sant do			
a The procedure should only be carried our on hemodynamically unstable patients. b) The procedure are builds to define hightic and grader. c) The procedure are builds to define hightic and grader. c) Procedure allows detection of free abdominal fluid from 250mL. 5. A patient with a binator of fall presents with a penetrating lesion at the level of the 7 th left intercostal space. Ultrasound examination reveals lung sliding and negative FAST. What is the next course of action? 2) Perform laparescopy. b) Dann the cheat at the level of the fifth intercostal space. 2) Beater contrast enhanced abdominal CT. 4) Stoch the wound and send the patient home with appropriate prescriptions. 5) Choose the correct atternative 3) Detection of lung sliding gin is consistent with perimethorax. b) Alnes are consistent with planmonty dema. 4) Ultrasound less ansitive and specific as compared to radiography. 4) The lung point is useful in determining the size of the perimethorax. 5) Alnes are consistent with planmonty dema. 4) Ultrasound less ansitive and specific as compared to radiography. 4) The lung point is useful in determining the size of the perimethorax. 5) Alnes are consistent with planmonty source of intercions. 7) Patient adminted to CU with pulmonary source of intercions. 6) Increase anordenaline dose. 6) Detro physical divid resonation. 6) Add vasopresin. 8) Ultrasound-guided vasoular puncture: 1) Increase in consentional puncture: 1) Increase in consentional puncture: 1) Source of the addivision plantents: 1) Alle divide to be internal [jupkity vian. 1) Alle source internal [jupkity vian. 1) Alle divide line proteined addivision statients: 1) And useful to resonated consentional punctures. 1) And useful to assess hybowodernia. 1) And useful to the following shutamenta in whigh PEEP. 1) And with the following shutamental trusma. 1) And with th	d) Request abdominal CT.		
b) The preview is the site of greater fluid accumulation. c) The procedure can be used to define hepetia and splenic injuries. d) The procedure laws detection of fluid presents with a penetrating lesion at the level of the 7 th left intercostal space. Ubrasound examination reveals lung sliding and negative FAST. What is the next course of action? b) Drain the cheat at the level of the fifth intercostal space. b) Drain the cheat at the level of the fifth intercostal space. c) Bequere contrains enhanced addominal CT. d) Bequere contrains enhanced addominal CT. d) Bequere contrains enhanced addominal CT. d) Bedien the preview individe space. c) Detection of lung sliding signi is consistent with person thoreas. b) Alines are consistent with pulmonary edema. c) Uhalows of the second the matterial be side of the preview thoreas. b) Alines are consistent with pulmonary edema. c) Uhalows of the second is second the ording preview. c) Alines are consistent with pulmonary source of infection. BP Diju@mmHp. HR 134ppm and receiving nonadrenaline 0.8mcgkg/minute. Bedside US revealed collapsed vens cave, good cardiac contractify and presence of Alines on lung surface. What is the next course of action? c) Betrinon of rule full drive results of contral ensures. b) Start doubtamine. b) Parton crystaled duit results of the fifth intercostal pressure monitoring. c) Is for the precieve in guider signi	4. As regards FAST:		
e) The procedure can be used to define hepsetic and splenic liquides. d) The procedure allows detection of fine abdominal fluid from 250mL. 5. A patient with a biotry of fall presents with a penetrating lesion at the level of the 7 th left intercostal space. Ultrasound examination reveals lung sliding and negative FAST. What is the next course of action? a) Parform laparoscopy. b) Drain the cheat at the level of the fifth intercostal space. c) Reguest contristentianced abdominal CT. d) Soft the wound and sond the patient home with appropriate prescriptions. 6. Choose the correct alternative: a) Detection of lung sliding sign is consistent with pneumothorax. b) James are consistent with plumoary defina. c) Ultrasound is less sensitive and specific as compared to radiography. d) The lung point is useful in determining the size of the pneumothorax. b) Sant downamy source of intection. BP 80/40mmHg. HR 134bpm and receiving noradrenaline 0.8mcg/kg/minute. Bedside US revealed collapsed vena cava, good cardiac contrastility and presence of Alines on lung surface. What is the next course of action? a) Increase noradrenaline dose. b) Sant dobutamine. c) Parisent admitted to ICU with pulmoary source of intection. BP 80/40mmHg. HR 134bpm and receiving noradrenaline 0.8mcg/kg/minute. Bedside US revealed collapsed vena cava, good cardiac contrastility and presence of Alines on lung surface. What is the next course of action? a) Increase noradrenaline dose. b) Sant dobutamine. c) Parisent admitted to ICU with pulmoary source of intection. BP 80/40mmHg. HR 134bpm and receiving noradrenaline 0.8mcg/kg/minute. Bedside US revealed collapsed vena cava, good cardia contrastility and presence of Alines on lung surface. What is the next course of action? a) Increase noradrenalized central central entrus use attailal pressure monitoring. b) Sant dobutamine. c) Refine theore and thermis		able patients.	
i) The procedure allows detection of free abdominal fluid from 250mL. 5. A patient with a history of fall presents with a penetrating lesion at the level of the 7" left intercostal space. Ultrasound examination reveals lung aliding and negative FAST. What is the next course of action? a) Parform baparoscopy. b) The wound and send the patient home with appropriate prescriptions. 6. Choose the correct alternative: a) Detection of lung sliding sign is consistent with pneumothorax. b) Alines are consistent with pulmonary edema. b) Ultrasound is less sensitive and specific as compared to radiography. 10 The lung point is useful in determining the size of the pneumothorax. b) Alines are consistent with pulmonary source of infection. BP 80040mmHg. HR 134bpm and receiving noradrenaline 0.8mcg/kg/minute. Bedside US revealed collapsed vena cave, good cardiac contractify and presence of Alines on lung surface. What is the next course of action? a) Darease noradrenaline dose. b) Sant dovatories. b) Sant dovatories. c) Horadowing visuo. c) Horadowing source of infection. BP 800400mmHg. HR 134bpm and receiving noradrenaline 0.8mcg/kg/minute. Bedside US revealed collapsed vena cave, good cardiac contractify and presence of Alines on lung surface. What is the next course of action? a) Increase noradrenaline dose. b) Sant dovatories. b) Sant dovatories. c) Sant dovatories. c) Aler deveload to axe distraction. c) Aler deveload to axe distraction. d) How dowatories.<			
5. A patient with a history of fail presents with a penetrating lesion at the level of the 7 ^m left intercostal space. Ultrasound examination reveals lung sliding and negative FAST, What is the next course of action? 9. Perform lapscoopy. 10 Dain the chest at the level of the fifth intercostal space. 2) Request contrast-rhanced addomial CT. 3) Distection of lung sliding sign is consistent with perumothorax. b) Alines are consistent with pulmoary defma. c) Ultrasound is less sensitive and specific as compared to radiography. 3) The lang point is useful in determining the size of the penumothorax. b) Alines are consistent with pulmoary source of infaction. BP 00/40mmHg. HR 134bpm and receiving noradrenaline 0.8mcg/kg/minute. Bedside US revealed collapsed vena cava, good cardiac contractility and presence of Alines on lung surface. What is the next course of action? a) Increase noradrenaline dose. b) Start dobutinin. b) Start dobutinine. c) Ultrasound a diversitie none starting resource of action? a) Noresen increase lang surface. What is the next course of action? c) lang are indeferrating resource and referration. b) Start dobutinine. c) Start dobutinine. c) Start dobutinine. c) Start dobutinine. c) Start dobutinine. c) Start dobutinine. c) Start dobutinine. c) Start dobutinine. c) Start dobutinine. c) Start dobutinine. c) Start dobu			
a) Perform laperoscopy. b) Drain the chees at the level of the fifth interostal space. c) Peques contrast-enhanced abdominal CT. d) Sich the wound and send the patient home with appropriate prescriptions. c. Choose the correct alternative: a) Detection of lung sliding sign is consistent with purnomptorex. b) A fines are consistent with purnomary edema. c) Utassound is eas sensitive and specific as compared to radiography. d) The lung point is useful in determining the size of the pneumothorax. c) Utassound is eas sensitive and specific as compared to radiography. d) The lung point is useful in determining the size of the pneumothorax. 7. Patient admitted to ICU with pulmonary source of infection, BP 80440mmHg, HR 134bpm and receiving noradrenaline 0.8msg/kg/minute. Bedside US revealed collapsed vena cava, good cardiac contractify and presence of Alines on lung surface. What is the next course of action? a) Increase noradrenaline dose. b) Sant dobutamine. c) Perform crystalloid fluid resuscitation. d) Had vasopressin. d) Bride for peripherally inserted central venous cathete: b) Is not applicable to arterial puncture aimed at invasive arterial pressure monitoring. c) Is limited to the internal jugular vein. d) Has no benefit over conventional punctures: a) A cuesuit to assess hypovolemia. b) Cannot be used in peritoneal dialysis patients. c) Are useful assess hypovolemia. b) Cannot be used in peritoneal dialysis patients. c) Are useful assess hypovolemia. b) Cannot be used in peritoneal dialysis patients. c) Are useful assess hypovolemia. b) Cannot be used in peritoneal dialysis patients. c) Are useful assess hypovolemia. b) Cannot be used in peritoneal dialysis patients. c) Are useful assess hypovolemia. b) Cannot be used in peritoneal dialysis patients. c) Are work to assess hypovolemia. b) Shain hing patient with experitone. c) Are work to assess hypovolemia. c) Are w	d) The procedure allows detection of free abdominal fluid from 250mL		
a) Perform laparoscopy. b) Drain the cheat at the level of the fifth intercostal space. c) Request contrast-thanaced abdominal CT. c) Stort the vound and send the patient home with appropriate prescriptions. c) Choose the correct alternative: a) Detection of lung sliding sign is consistent with pneumothorax. b) Almes are consistent with pulmonary edema. c) Ultasourd is less sensitive and specific as compared to radiography. d) The lung point is useful in determining the size of the pneumothorax. 7) Arbent admitted to ICU with pulmonary source of infection, BP 60/40mmHg, HR 134bpm and receiving noradrenaline 0.8mog/kg/minute. Bedside US revealed collapsed vena cave, good cardiac contractility and presence of Alines on lung surface. What is the next course of action? a) Increase noradenaline dose. b) Start dobutamine. c) Parform crystalloid fluid resuschation. d) Add vasopressin. c) Ultasourd-guided vascular puncture: a) Increase noradenaline dose. b) Start dobutamine. c) Parform crystalloid fluid resuschation. d) Add vasopressin. c) Ultasourd-guided vascular puncture: a) Is ideal for peripherally interted central vanous catheter. b) Is not spolleable to anterial puncture aimed at invasive anterial pressure monitoring. c) Is initifed to the internal jugutare win. d) Has no benefit over conventional punctures. c) Changes in inferior vena cave al diameter: a) Are useful to assess hypovolemia. b) Cannot be used in peritoneal dialysis patients. c) Are reliable in patients under mechanical ventifiation with high PEEP. d) Nen of the above. 10. In which of the following bluid bodominal trauma. b) Starb interior user starbing bluit abdominal trauma. b) Starbing vastient with open book pelvic fracture. d) Nene of the above. 11. In which of the following bluit abdominal trauma. b) Starbing vastient with exercation. c) Hemodynamically stable patient with open book pelvic fracture. d) None of the above. 12. In Almoster Starbing bluit abdominal trauma. b) Starbing vastient with exercatio	5. A patient with a history of fall presents with a penetrating lesion at	the level of the 7th left intercostal space. Ultrasound examination reveals lung sliding and negative FAST. What is the	
 b) Drain the chest at the level of the fifth intercostal space. c) Request contrast-enhanced abdominal CT. d) Sich the wound and send the patient home with appropriate prescriptions. c) Choose the correct atternative: a) Detection of lung sliding sign is consistent with pulmonary adema. c) Ultrasound is less sensitive and specific as compared to radiography. d) The lung point is useful in determining the size of the pneumothorax. 7. Patient admitted to ICU with pulmonary source of infection. BP 80/40mmHg. HR 134bpm and receiving noradrenaline 0.8mcg/kg/minute. Bedside US revealed collapsed vena cava, good cardiac contractify and presence of Alines on lung surface. What is the next course of action? a) Increase noradrenaline dose. b) Start dobutamine. c) Perform crystaling fluid resocitation. d) Ad vasopressin. 8. Utrasound-guided vascular puncture: a) liceda's Copresition fluid guidar vein. d) Has no benefit oven conventional punctures. a) Channet fluid in inferior una cava diameter: a) Are useful to assess hypovolemia. b) Channet be used in particular dialysis patients. c) Are of the above. 10. In which of the following situations would FAST be more sensitive to assess hemoperitoneum? a) Hypotensive patient sustaining blunt abdominal trauma. b) Sab injury patient with eviceration. c) Homodynamically stable patient with open book pelvic fracture. d) Nane of the above. 			
e) Request contrast-enhanced abdominal CT. d) Stich the wound and send the patient home with appropriate prescriptions. c) Choose the correct atternative: a) Detection of lung aliding sign is consistent with plumonary adema. c) Utrasound is less sensitive and specific as compared to radiography. d) The lung point is useful in determining the size of the pneumothorax. 7. Patient admitted to ICU with pulmonary adema. a) Increase noradrenaline dose. b) Sunt adoutamine. c) Parform crystaliol fluid resuscitation. d) Add vasopression. 8. Utrasound guided vascular puncture: a) Is deal for peripherally inserted central venous catheter. b) Is not applicable to arterial puncture sime at invasive arterial pressure monitoring. c) Is finded to the internal jugular vain. d) Has no benefit over cometional punctures. 9. Changes in inferior vano cava diameter: a) Are useful to assess hypovolemia. b) Cannot built is useful in detains would FAST be more sensitive to assess hemoperitoneum? a) Are useful to assess hypovolemia. b) Cannot finde the findenali diayisi patients. c) Are reliable in patients under mechanical venus. b) Cannot finde internal ingular vain. d) Has no benefit over conselinations would FAST be more sensitive to assess hemoperitoneum? a) Are useful to assess hypovolemia. b) Cannot finde the findenali diayisi patients. c) Are reliable insterim sublut abdominal trauma. b) Stab injury patient with evisceration. c) Homodynamically stable patient with open book pelvic fracture. c) Homodynamically stable patient with open book pelvic fracture. c) None of the above. 10. In which of the following situations would FAST be more sensitive to assess hemoperitoneum? a) Hypotensity patient with evisceration. c) Homodynamically stable patient with open book pelvic fracture. c) None of the above. ANSWERS ANSWERS A A A			
d) Stich the wound and send the patient home with appropriate prescriptions. 6. Choose the correct alternative: a) Detection of lung sliding sign is consistent with pneumothorax. b) Alnes are consistent with pulmonary edema. c) Utrasound Is less sensitive and specific as compared to radiography. d) The lung point is useful in determining the size of the pneumothora. 7. Praient admitted to ICU with pulmonary source of infection. PR 9040mmHg, HR 134bpm and receiving noradrenaline 0.8mcg/kg/minute. Bedside US revealed collapsed vena cava, good cardiac contractility and presence of A-lines on lung surface. What is the next course of action? a) Increase noradrenaline dose. b) Start dobutamine. c) Perform crystalloid fluid resuscitation. d) Advaporessin. 8. Utrasound guided vascular puncture: a) increase noradrenaline dose. b) Sart dobutamine. c) Perform crystalloid fluid resuscitation. d) Advaporessin. 8. Utrasound guided vascular puncture: a) increase in preinforenal puncture simed at invasive arterial pressure monitoring. c) Is find to the internal puncture aimed at invasive arterial pressure monitoring. c) Is find to the internal puncture aimed at invasive arterial pressure monitoring. c) Is find to the internal puncture aimed at invasive arterial pressure monitoring. c) Is find to the internal puncture aimed at invasive arterial pressure monitoring. c) Sart dobutamine. c) Sourd dobutamine. c) Sourd dobutamine. c) Perform correct and puncture aimed at invasive arterial pressure monitoring. c) Is find to the internal puncture aimed at invasive arterial pressure monitoring. c) Is find to the internal puncture aimed at invasive arterial puncture. a) Are useful to assess hyporolemia. b) Cannot bue addin performed lightly is patients. c) Are reliable in patient divelysis patients. c) Are reliable in pa			
6. Choose the correct alternative: a) Detection of lung sliding sign is consistent with pneumothorax. b) Alneas are consistent with pulmonary odema. c) Utrasound is less sensitive and specific as compared to radiography. d) The lung point is useful in determining the size of the pneumothorax. 7. Tettern admitted to (CU with pulmonary source of infection, BP 80/40mmHg, HR 134bpm and receiving noradrenaline 0.8mcg/kg/minute. Bedside US revealed collapsed vena cave, good cardiac contractific with graph cancels on lung surface. What is the next course of action? a) Increase noradrenaline dose. b) Start dobutamine. c) Perform crystalioi fluid resuscitation. d) Add vasopressin. 8. Utrasound-guided vascular puncture: a) Is deal for peripherally inserted central venous catheter. b) Is not applicable to atterial puncture aimed at invasive arterial pressure monitoring. c) Is limited to the internal jugular vein. d) Han obsenefit over conventional punctures. 9. Charges in inferior van cava diameter: a) Are useful to assess hypovolemia. b) Cannot be used in peritoneal dialysis patients. c) Are reliable in patients under mechanical ventilation with high PEEP. d) None of the above. 10. In which of the following situations would FAST be more sensitive to assess hemoperitoneum? a) Hypotensive patient sustaining blunt abdominal trauma. b) Stant injury patient with existention. c) Hemodynamically stable patient with open book pelvic fracture. d) None of the above.	c) Request contrast-enhanced abdominal CT.		
a) Detection of lung sliding sign is consistent with pneumothorax. b) Arines are consistent with pulmonary edema. c) Ultrasound is less sensitive and specific as compared to radiography. d) The lung point is useful in determining the size of the pneumothorax. 7. Patient admitted to ICU with pulmonary source of infection, BP 80/40mmHg, HR 134bpm and receiving noradrenaline 0.8mcg/kg/minute. Bedside US revealed collapsed vena cava, good cardiac contractifity and presence of A-lines on lung surface. What is the next course of action? a) Increase noradrenaline dose. b) Start dobutamine. c) Perform crystalloid fluid resuscitation. d) Add vasopressin. 8. Ultrasound-guided vascular puncture: a) Is ideal for peripherally inserted central venous catheter. b) Is not applicable to aterial puncture aimed at invasive aterial pressure monitoring. c) Is limited to the internal jugular vein. d) Has no benefit over conventional punctures. 9. Changes in inferior vena cava diameter: a) Are useful to assess hypovolemia. 1) Cannot be used in peritoneal dialysis patients. c) Are reliable in patients under mechanical ventilation with high PEEP. d) None of the above. 1) Is not the following situations would FAST be more sensitive to assess hemoperitoneum? a) Hypotensive patient sustaining blunt abdominal trauma. b) Stati jury patient with open book pelvic fracture. d) None of the above. 1) Exercise the above. 1) Exercise the above. 1) Exercise the above. 1) Such of the veisceration. c) Hemodynamically stable patient with open book pelvic fracture. d) None of the above. 1) Exercise the above. 1) Exercise the above the sustaining blunt abdominal trauma. b) Stati jury patient with open book pelvic fracture. d) None of the above. 1) Exercise the above. 1) Exercise the above. 1) Exercise the above the above. 1) Exercise the above the above. 1) Exercise the above the above the above the above the above the above. 1) Exercise the above themodynamically stable patient with open book pelvic fracture. 1)	d) Stich the wound and send the patient home with appropriate prescr	iptions.	
 b) A-lines are consistent with pulmonary edema. c) Ultrasound is less ensitive and specific as compared to radiography. d) The lung point is useful in determining the size of the pneumothorax. 7. Patient admitted to ICU with pulmonary source of infection. PP 80/40mmHg. HR 134bpm and receiving noradrenaline 0.8mcg/kg/minute. Bedside US revealed collapsed vena cava, good cardiac contractility and presence of A-lines on lung surface. What is the next course of action? a) Increase noradrenaline dose. b) Start dobutamine. c) Perform crystalioid fluid resuscitation. d) Add vasopressin. 8. Ultrasound-guided vascular puncture: a) locase and the internal jugular vein. d) Is not applicable to atrenial puncture aimed at invasive arterial pressure monitoring. c) Is limited to the internal jugular vein. d) Has no benefit over conventional punctures. a) Are useful to assess hypootemia. b) Cannote to used in perintoneal dialysis patients. c) Are reliable in patients under mechanical ventilation with high PEEP. d) None of the above. d) None of the	6. Choose the correct alternative:		
c) Ultrasound is less sensitive and specific as compared to radiography. d) The lung point is useful in determining the size of the pneumothorax. 7. Patient admitted to ICU with pulmonary source of infection, BP 80/40mmHg, HR 134bpm and receiving noradrenaline 0.8mcg/kg/minute. Bedside US revealed collapsed vena cava, good cardiac contractility and presence of A-lines on lung surface. What is the next course of action? a) Increase noradrenaline dose. b) Start dobutamine. c) Perform crystalloid fluid resuscitation. d) Add vasopressin. 8. Utrasound-guided vascular puncture: a) laces on a data at invasive arterial pressure monitoring. c) Is limited to the internal jugular vein. d) Is not applicable to arterial puncture aimed at invasive arterial pressure monitoring. c) Is limited to the internal jugular vein. d) Han obsenefit over conventional punctures. 9. Changes in inferior vena cava diameter: a) Are useful to assess hypovolemia. b) Cannot be used in peritoneal dialysis patients. c) Are diable in patients under mechanical ventilation with high PEEP. d) None of the above. 10. In which of the following situations would FAST be more sensitive to assess hemoperitoneum? a) Hypotensive patient sustaining blunt abdominal trauma. b) Stat jugu patient with evisceration. c) Hemodynamically stateling patient with open book pelvic fracture. d) None of the above. 10. In which of the following situations would FAST be more sensitive to assess hemoperitoneum? a) Hypotensive patient sustaining blunt abdominal trauma. b) Stat jugu patient with open book pelvic fracture. d) None of the above. 10. In which of the following situations would FAST be more sensitive to assess hemoperitoneum? a) Hypotensive patient sustaining blunt abdominal trauma. b) Stat jugu patient with open book pelvic fracture. d) None of the above. <td>a) Detection of lung sliding sign is consistent with pneumothorax.</td> <td></td>	a) Detection of lung sliding sign is consistent with pneumothorax.		
a) The lung point is useful in determining the size of the pneumothorax. 7. Patient admitted to ICU with pulmonary source of infection, BP 80/40mmHg, HR 134bpm and receiving noradrenaline 0.8mcg/kg/minute. Bedside US revealed collapsed vena cave, good cardiac contractility and presence of A-lines on lung surface. What is the next course of action? a) Increase noradrenaline dose. b) Start dobutamine. c) Perform crystalloid fluid resuscitation. d) Add vasopressin. 8. Utrasound-guided vascular puncture: a) Is ideal for peripherally inserted central venous catheter. b) Is not applicable to arterial puncture aimed at invasive arterial pressure monitoring. c) Is not applicable to arterial puncture. 9. Changes in inferior vena cava diameter: a) Are useful to assess hypovolemia. b) Cannot be used in peritoneal dialysis patients. c) Are useful to assess hypovolemia. b) Cannot be used in peritoneal dialysis patients. c) Are reliable in patients under mechanical ventilation with high PEEP. d) None of the above. 10. In which of the following situations would FAST be more sensitive to assess hemoperitoneum? a) Hypotensive patient sustaining blunt abdominal trauma. b) Stab injury patient with evisceration. c) Hemodynamically stable patient with open book pelvic fracture. d) None of the above. ANSWERS ANSWERS ANSWERS </td <td></td> <td></td>			
7. Patient admitted to ICU with pulmonary source of infection, BP 80/40mmHg, HR 134bpm and receiving noradrenaline 0.8mcg/kg/minute. Bedside US revealed collapsed vena cava, good cardiac contractility and presence of A-lines on lung surface. What is the next course of action? a) Increase noradrenaline dose. b) Start dobutamine. c) Perform crystalioid fluid resuscitation. d) Add vasopressin. 8. Utrasound-guided vascular puncture: a) Is ideal for peripherally inserted central venous catheter. b) Is not applicable to arterial puncture aimed at invasive arterial pressure monitoring. c) Is limited to the internal jugular vein. d) Is not applicable to arterial punctures. 9. Changes in inferior vena cava diameter: a) Are useful to assess hypovolemia. b) Cannot be used in peritoneal dialysis patients. c) Are reliable in patients under mechanical ventilation with high PEEP. d) None of the above. 10. In which of the following situations would FAST be more sensitive to assess hemoperitoneum? a) Hypotensive patient with vesceration. c) Hemodynamically stable patient with open book pelvic fracture. d) None of the above. None of the above. 10. In which of the following situations would FAST be more sensitive to assess hemoperitoneum? a) Hypotensive patient with wisceration. c) Hemodynamically stable patient with open book pelvic fracture. d) None of the above. 10. In which of the above. 10. In which of the above. 10. In which of the above. 11. In D 6 D 12 B 12 B 12 B 12 B 13 10 8 A			
cardiac contractility and presence of A-lines on lung surface. What is the next course of action? a) Increase noradrenaline dose. b) Start dobutamine. c) Perform crystalloid fluid resuscitation. d) Add vasopressin. 8. Ultrasound-guided vascular puncture: a) Is died for peripherally inserted central venous catheter. b) Is not applicable to atterial puncture aimed at invasive arterial pressure monitoring. c) Is limited to the internal jugular vein. d) Has no benefit over conventional punctures. 9. Changes in inferior vena cava diameter: a) Are useful to assess hypovolemia. b) Cannot be used in peritoneal dialysis patients. c) Are reliable in patients under mechanical ventilation with high PEEP. d) None of the above. 10. In which of the following situations would FAST be more sensitive to assess hemoperitoneum? a) Hypotensive patient sustaining blunt abdominal trauma. b) Stab jinjury patient with eviseeration. c) Hemodynamically stable patient with open book pelvic fracture. d) None of the above. 10. In which of the above. 10. In which of the following situations would FAST be more sensitive to assess hemoperitoneum? a) Hypotensive patient with open book pelvic fracture. d) None of the above. 10. In which of the above. 11. In Massure Massure Massa Mass			
a) Increase noradrenaline dose. b) Start dobutamine. c) Perform crystalloid fluid resuscitation. d) Add vasopressin. 8. Ultrasound-guided vasoular puncture: a) Is ideal for peripherally inserted central venous catheter. b) Is not applicable to arterial puncture aimed at invasive arterial pressure monitoring. b) Is not applicable to arterial puncture aimed at invasive arterial pressure monitoring. c) Is limited to the internal jugular vein. d) Has no benefit over conventional punctures. 9. Changes in inferior vena cava diameter: a) Are useful to assess hypovolemia. b) Cannot be used in peritoneal dialysis patients. c) Are reliable in patients under mechanical ventilation with high PEEP. d) None of the above. 10. In which of the following situations would FAST be more sensitive to assess hemoperitoneum? a) Hypotensive patient with open book pelvic fracture. d) None of the above. 2) Stab injury patient with open book pelvic fracture. d) None of the above. 2) Remodynamically stable patient with open book pelvic fracture. d) None of the above.			
b) Start dobutamine. c) Perform crystalloid fluid resuscitation. d) Add vasopressin. 8. Utrasound-guided vascular puncture: a) Is dida for peripherally inserted central venous catheter. b) Is not applicable to atterial puncture aimed at invasive arterial pressure monitoring. c) Is limited to the internal jugular vein. d) Has no benefit over conventional punctures. 9. Changes in inferior vena cava diameter: a) Are useful to assess hypovolemia. b) Cannot be used in peritoneal dialysis patients. c) Are reliable in patients under mechanical ventilation with high PEEP. d) None of the above. 10. In which of the following situations would FAST be more sensitive to assess hemoperitoneum? a) Hypotensive patient with evisceration. b) Stab injury patient with evisceration. c) Hemodynamically stable patient with open book pelvic fracture. d) None of the above. 10. In which of the following situations would FAST be more sensitive to assess hemoperitoneum? a) Hypotensive patient with open book pelvic fracture. b) Stab injury patient with evisceration. c) Hemodynamically stable patient with open book pelvic fracture. d) None of the above.		ne next course of action?	
 c) Perform crystalloid fluid resuscitation. d) Add vasopressin. 8. Ultrasound-guided vascular puncture: a) Is ideal for peripherally inserted central venous catheter. b) Is not applicable to atterial puncture aimed at invasive arterial pressure monitoring. c) Is limited to the internal jugular vein. d) Has no benefit over conventional punctures. 9. Changes in inferior vena cava diameter: a) Are useful to assess hypovolemia. b) Cannot be used in peritoneal dialysis patients. c) Are reliable in patients under mechanical ventilation with high PEEP. d) None of the above. e) Hemodynamically stable patient with open book pelvic fracture. d) None of the above. 			
 d) Add vasoressin. 8. Ultrasound-guided vascular puncture: a) Is ideal for peripherally inserted central venous catheter. b) Is not applicable to arterial puncture aimed at invasive arterial pressure monitoring. c) Is limited to the internal jugular vein. d) Has no benefit over conventional punctures. 9. Changes in inferior vena cava diameter: a) Are useful to assess hypovolemia. b) Cannot be used in peritoneal dialysis patients. c) Are reliable in patients under mechanical ventilation with high PEEP. d) None of the above. 10. In which of the following situations would FAST be more sensitive to assess hemoperitoneum? a) Hypotensive patient sustaining blunt abdominal trauma. b) Stab injury patient with evisceration. c) Hemodynamically stable patient with open book pelvic fracture. d) None of the above. 10. In which of the following situations would FAST be more sensitive to assess hemoperitoneum? a) Hypotensive patient sustaining blunt abdominal trauma. b) Stab injury patient with evisceration. c) Hemodynamically stable patient with open book pelvic fracture. d) None of the above. 			
 8. Ultrasound-guided vascular puncture: a) Is ideal for peripherally inserted central venous catheter. b) Is not applicable to arterial puncture aimed at invasive arterial pressure monitoring. c) Is limited to the internal jugular vein. d) Has no benefit over conventional punctures. 9. Changes in inferior vena cava diameter: a) Are useful to assess hypovolemia. b) Cannot be used in peritoneal dialysis patients. c) Are reliable in patients under mechanical ventilation with high PEEP. d) None of the above. 10. In which of the following situations would FAST be more sensitive to assess hemoperitoneum? a) Hypotensive patient sustaining blunt abdominal trauma. b) Stab injury patient with evisceration. c) Hemodynamically stable patient with open book pelvic fracture. d) None of the above. None of the above. 			
a) Is ideal for peripherally inserted central venous catheter. b) Is not applicable to arterial puncture aimed at invasive arterial pressure monitoring. c) Is limited to the internal jugular vein. d) Has no benefit over conventional punctures. 9. Changes in inferior vena cava diameter: a) Are useful to assess hypovolemia. b) Cannot be used in peritoneal dialysis patients. c) Are reliable in patients under mechanical ventilation with high PEEP. d) None of the above. 10. In which of the following situations would FAST be more sensitive to assess hemoperitoneum? a) Hypotensive patient sustaining blunt abdominal trauma. b) Stab injury patient with evisceration. c) Hemodynamically stable patient with open book pelvic fracture. d) None of the above. The above. 10. In which of the above. 10. In which of the following situations would FAST be more sensitive to assess hemoperitoneum? a) Hypotensive patient sustaining blunt abdominal trauma. b) Stab injury patient with evisceration. c) Hemodynamically stable patient with open book pelvic fracture. d) None of the above. 11. D 12. B 17. C 13. D 8. A			
b) Is not applicable to arterial puncture aimed at invasive arterial pressure monitoring. c) Is limited to the internal jugular vein. d) Has no benefit over conventional punctures. 9. Changes in inferior vena cava diameter: a) Are useful to assess hypovolemia. b) Cannot be used in peritoneal dialysis patients. c) Are reliable in patients under mechanical ventilation with high PEEP. d) None of the above. 10. In which of the following situations would FAST be more sensitive to assess hemoperitoneum? a) Hypotensive patient sustaining blunt abdominal trauma. b) Stab injury patient with evisceration. c) Hemodynamically stable patient with open book pelvic fracture. d) None of the above. $\frac{ANSVVERS}{1 D 6 D}$			
c) Is limited to the internal jugular vein. d) Has no benefit over conventional punctures. 9. Changes in inferior vena cava diameter: a) Are useful to assess hypovolemia. b) Cannot be used in peritoneal dialysis patients. c) Are reliable in patients under mechanical ventilation with high PEEP. d) None of the above. 10. In which of the following situations would FAST be more sensitive to assess hemoperitoneum? a) Hypotensive patient sustaining blunt abdominal trauma. b) Stab injury patient with evisceration. c) Hemodynamically stable patient with open book pelvic fracture. d) None of the above. $\frac{ANSWERS}{1 D 6 D D}$ $\frac{1 D 6 D D}{2 B 7 C}$			
d) Has no benefit over conventional punctures. 9. Changes in inferior vena cava diameter: a) Are useful to assess hypovolemia. b) Cannot be used in peritoneal dialysis patients. c) Are reliable in patients under mechanical ventilation with high PEEP. d) None of the above. 10. In which of the following situations would FAST be more sensitive to assess hemoperitoneum? a) Hypotensive patient sustaining blunt abdominal trauma. b) Stab injury patient with evisceration. c) Hemodynamically stable patient with open book pelvic fracture. d) None of the above. $\frac{ANSVVERS}{1 D 6 D}$ $\frac{1 D 6 D}{2 B 7 C}$		ure monitoring.	
9. Changes in inferior vena cava diameter: a) Are useful to assess hypovolemia. b) Cannot be used in peritoneal dialysis patients. c) Are reliable in patients under mechanical ventilation with high PEEP. d) None of the above. 10. In which of the following situations would FAST be more sensitive to assess hemoperitoneum? a) Hypotensive patient sustaining blunt abdominal trauma. b) Stab injury patient with evisceration. c) Hemodynamically stable patient with open book pelvic fracture. d) None of the above.			
a) Are useful to assess hypovolemia. b) Cannot be used in peritoneal dialysis patients. c) Are reliable in patients under mechanical ventilation with high PEEP. d) None of the above. 10. In which of the following situations would FAST be more sensitive to assess hemoperitoneum? a) Hypotensive patient sustaining blunt abdominal trauma. b) Stab injury patient with evisceration. c) Hemodynamically stable patient with open book pelvic fracture. d) None of the above.			
b) Cannot be used in peritoneal dialysis patients. c) Are reliable in patients under mechanical ventilation with high PEEP. d) None of the above. 10. In which of the following situations would FAST be more sensitive to assess hemoperitoneum? a) Hypotensive patient sustaining blunt abdominal trauma. b) Stab injury patient with evisceration. c) Hemodynamically stable patient with open book pelvic fracture. d) None of the above.			
c) Are reliable in patients under mechanical ventilation with high PEEP. d) None of the above. 10. In which of the following situations would FAST be more sensitive to assess hemoperitoneum? a) Hypotensive patient sustaining blunt abdominal trauma. b) Stab injury patient with evisceration. c) Hemodynamically stable patient with open book pelvic fracture. d) None of the above. ANSWERS 1 D 6 D 2 B 7 C 2 B 7 C 3 D 8 A			
 d) None of the above. 10. In which of the following situations would FAST be more sensitive to assess hemoperitoneum? a) Hypotensive patient sustaining blunt abdominal trauma. b) Stab injury patient with evisceration. c) Hemodynamically stable patient with open book pelvic fracture. d) None of the above. ANSVERS 1 D 6 D 2 8 7 C 3 D 8 A 			
10. In which of the following situations would FAST be more sensitive to assess hemoperitoneum? a) Hypotensive patient sustaining blunt abdominal trauma. b) Stab injury patient with evisceration. c) Hemodynamically stable patient with open book pelvic fracture. d) None of the above. Image: Comparison of the above. </td <td colspan="3">•</td>	•		
a) Hypotensive patient sustaining blunt abdominal trauma. b) Stab injury patient with evisceration. c) Hemodynamically stable patient with open book pelvic fracture. d) None of the above.		to assess hemoneritoneum?	
b) Stab injury patient with evisceration. c) Hemodynamically stable patient with open book pelvic fracture. d) None of the above.			
c) Hemodynamically stable patient with open book pelvic fracture. d) None of the above.			
d) None of the above. ANSWERS 1 D 6 D 2 B 7 C 3 D 8 A			
ANSWERS 1 D 6 D 2 B 7 C 3 D 8 A			
1 D 6 D 2 B 7 C 3 D 8 A		ANSWERS	
2 B 7 C 3 D 8 A			
3 D 8 A			
		4 D 9 A	
5 A 10 A		5 A 10 A	