Serratus plane block with sedation for patients submitted to axillary dissection: a prospective case series

Bloqueio do plano do músculo serrátil guiado por ultrassonografia associado à sedação venosa como técnica anestésica em cirurgia de linfadenectomia axilar: uma série de casos prospectiva

DANIELE THEOBALD¹⁽¹⁾; BRUNO LUÍS DE CASTRO ARAUJO¹⁽¹⁾; LUIZ CLAUDIO SANTOS THULER^{2,3}⁽¹⁾; ROSSANO KEPLER ALVIM FIORELLI TCBC-RJ⁴⁽¹⁾.

ABSTRACT

Axillary dissection is a standard surgical procedure for stage III skin and soft tissue tumors and is usually performed under general anesthesia. This study aimed to investigate the feasibility of performing axillary dissection with Serratus muscle plane block plus intravenous sedation. Fifteen patients undergoing axillary dissection were prospectively recruited. The patients were evaluated during their preoperative anesthetic appointment, during their procedure, and at post-operative days 1 and 30. The blockade was performed superficial to the Serratus muscle at the level of fourth rib. Sedation was performed using propofol, fentanyl, dexmedetomidine, and S-ketamine. None of the patients required conversion to general anesthesia. Surgeons showed a highly positive response when asked about the anesthetic technique, and most of them found the technique "indistinguishable" from general anesthesia. The median (interquartile range) pain scores at rest over all time frames was 0 (0-0). Furthermore, no patients developed nausea, hemodynamic instability, or any complications associated with the technique. The Serratus plane block associated with intravenous sedation proved feasible for axillary lymphadenectomy, however, further clinical trials should evaluate potential advantages compared to other techniques.

Keywords: Melanoma. Skin Neoplasms. Anesthesia, Conduction.

INTRODUCTION

A sillary lymphadenectomy is a standard procedure for clinically positive stage III cutaneous melanoma of the upper limbs and trunk. Patients undergoing it are at high risk of postoperative and chronic pain, shoulder functional limitation, and lymphedema, leading to impaired health-related quality of life¹. Previous studies have evaluated the feasibility of tumescent local anesthesia with sedation for patients undergoing axillary dissection².

Since the description of the ultrasound-guided serratus anterior plane block (SPB) in the last decade by Blanco et al., there has been great interest in the potential of this nerve block for changing outcomes such as opioid consumption and postoperative pain³. The aim of this study was to investigate the feasibility of axillary dissection with SPB associated with intravenous sedation.

METHODS

The protocol was approved by the Ethics in Research Committee of the National Cancer Institute (CEP-INCA), Rio de Janeiro, Brazil (President CHD Silva) on June 2, 2018 (registration number CAAE 89037818.0.0000.5274) registered on the ClinicalTrials. gov on June 25, 2018 (NCT03740815). Specific informed consent for this research was obtained from all participants.

This study consisted of a single-center, prospective case series, described according to the Preferred Reporting Of CasE Series in Surgery (PROCESS) guidelines⁴. We evaluated patients with skin and soft

^{1 -} Instituto Nacional de Câncer (INCA), Departamento de Anestesiologia, Hospital do Câncer II - Rio de Janeiro - RJ - Brasil 2 - Instituto Nacional de Câncer (INCA), Divisão de Pesquisa Clínica - Rio de Janeiro - RJ - Brasil 3 - Universidade Federal do Estado do Rio de Janeiro (UNIRIO), Programa de Pós-Graduação em Neurologia - Rio de Janeiro - RJ - Brasil 4 - Universidade Federal do Estado do Rio de Janeiro (UNIRIO), Programa de Pós-Graduação em Medicina - Rio de Janeiro - RJ - Brasil

tissue neoplasms who required axillary lymphadenectomy at the National Cancer Institute, Rio de Janeiro. We excluded patients with classification of the American Society of Anesthesiologists (ASA) greater than III, younger than 18 years old, weighing less than 40kg, or with ulceration, infection, or coagulopathy. Cases were non-consecutive due to logistical and human resource limitations stemming from the COVID-19 epidemic, which suspended recruitment for part of 2020. Recruitment began in September 2018 and ceased in February 2021. Patients were evaluated at the outpatient preanesthetic evaluation visit, during the surgical procedure, on the first postoperative day (PO1), and after 30 days (PO30). The research team continued follow-up until PO30.

After standard monitoring, obtaining a peripheral venous line, and initial sedation, SPB was performed between the latissimus dorsi and serratus anterior muscles (superficial approach) at the level of the fourth rib, in the supine position or in lateral decubitus in the operating room. All SPB were performed by the same two anesthesiologists, experienced in regional anesthesia. This reduced the risk of inconsistency between cases. The initial volume was 40ml of a solution of 0.5% ropivacaine, 1% lidocaine, and epinephrine (1:200,000). Five minutes after the block, the research team performed an ultrasound evaluation of the axilla to explore the local anesthetic spread and classified it as poor, fair, good or excellent.

Surgeon and patient satisfaction were also assessed. Immediately after surgery, the primary surgeons rated their satisfaction with the anesthetic technique using a Likert scale such as "extremely satisfied", "satisfied", "neither satisfied nor dissatisfied", "dissatisfied", and "extremely dissatisfied". They also compared the technique to general anesthesia. On PO1, we also measured patient satisfaction with the anesthetic technique using the same Likert scale, and the quality of recovery with the 40-item Quality of Recovery scale (QoR-40). Between the postoperative days 28 and 35, we reassessed the participants, with the application of the European Organization for Research and Treatment of Cancer Quality of Life Questionnaire Core 30 (EORTC QLQ-C30), recording the presence of surgical wound infection, skin necrosis, seroma, lymphedema, lymphatic fistula, and date of drain removal.

RESULTS

We recruited 15 patients, whose baseline characteristics are available in Table 1. Nine patients (60%) were classified as having good or excellent dispersion of the local anesthetic in the ultrasound evaluation. An additional 20ml solution of 1% lidocaine was administered at the discretion of the anesthesia team in five patients with fair or poor axillary local anesthetic distribution. All patients underwent the procedure under moderate to deep sedation with propofol, fentanyl, dexmedetomidine, and S-ketamine. Median operative time was 85 minutes, and no patient required conversion to general anesthesia or any airway device other than an oxygen mask. The median number of lymph nodes extracted was 16 (Interquartile range 12.5-17).

| | All patients (n=15) |
|--|---------------------|
| Age, years | 58.8 (10.8) |
| Male sex | 9 (50%) |
| Skin color | |
| White | 13 (87%) |
| Non-white | 2 (13%) |
| Weight, kg | 83.5 [73.2-96.5] |
| Height, cm | 167.5 (10.7) |
| Formal education | |
| <8 years | 9 (60%) |
| ≥8 years | 6 (40%) |
| Surgical procedures | |
| Axillary lymphadenectomy | 13 (87%) |
| Axillary lymphadenectomy and tumor resection | 2 (13%) |
| Arterial hypertension | 10 (67%) |
| Coronary artery disease | 2 (13%) |
| Cerebrovascular disease | 1 (6.7%) |
| Chronic obstructive pulmonary disease | 1 (6.7%) |
| Diabetes | 2 (13%) |
| Smoking | |
| None | 7 (47%) |
| Previous | 4 (27%) |
| Current | 7 (27%) |

| | All patients (n=15) | | All patients (n=15) |
|--|---------------------------------------|-----------------------------------|----------------------|
| ASA Physical State Classification | | Fair | 3 (20%) |
| I | 1 (6.7%) | Poor | 3 (20%) |
| II | 9 (60%) | Systemic anesthetics in the OR | |
| Ш | 5 (33%) | Propofol, mg | 922.5 [706.8-1031.8] |
| ECOG performance rating | | Fentanyl, mg | 0.070 [0.060-0.080] |
| 0 | 7 (47%) | Ketamine, mg/kg | 0.59 [0.36-0.72] |
| 1 | 8 (53%) | Dexmedetomidine, µg/kg | 1.46 [0.89-1.59] |
| Revised cardiac index, class | | Total time, min | |
| I | 12 (80%) | Block execution | 10 [6.5-12.5] |
| II | 2 (13%) | From block to incision | 20 [16-27.5] |
| 111 | 1 (7%) | Surgery time | 85 [77.5-91.5] |
| Laboratory parameters | | In OR | 140 [137.5-150] |
| Hemoglobin, g/dL | 14.16 (1.05) | At PACU | 124 [120-134] |
| Creatinine, mg/dL | 0.9 (0.2) | Use of analgesics at the visit on | |
| Glucose, mg/dL | 98.0 [94.5-115.5] | the first postoperative day | |
| Albumin, mg/dLª | 4.54 (0.28) | Non-controlled analgesics | |
| Histological type ^b | | Dipyrone | 13 (87%) |
| Melanoma | 12 (80%) | Paracetamol | 1 (6.7%) |
| non-melanomª | 3 (20%) | None | 1 (6.7%) |
| Melanoma staging ^b | , , , , , , , , , , , , , , , , , , , | Oral morphine equivalents | |
| llla | 1 (8.3%) | 0 | 13 (87%) |
| llib | 3 (25%) | 40 | 1 (6.7%) |
| | 6 (50%) | 50 | 1 (6.7%) |
| IIId | 2 (17%) | Late postoperative data | |
| Non-melanoma staging | | Number of lymph nodes | 16 [12.5-17] |
| | 2 (67%) | Lenght of stay | 1 [1-1] |
| IV | 1 (33%) | Seromaa | 3 (23%) |
| Data are presented as n (%), mean (standar | · · · | Lymphedemaa | 2 (15%) |

Data are presented as n (%), mean (standard deviation) and median [interquartile range]. ASA: American Society of Anesthesiologists; ECOG: Eastern Cooperative Oncology Group . ^aData from 13 cases; ^bStaging was stratified by histological type and grouped according to the 8th Edition of the American Joint Committee on Cancer Manual.

Table 2 - Postoperative data.

| | All patients (n=15) |
|--|---------------------|
| Intraoperative data | |
| Features of the serratus anterior muscle Plane block | |
| Ropivacaine dose, mg | 200 [200-200] |
| Dose of Lidocaine, mg | 400 [400-400] |
| Volume | 40 [40-60] |
| Axillary dispersion, USG | |
| Excellent | 6 (40%) |
| Good | 3 (20%) |

^aData from 13 cases available; Data are presented as n (%) and median [interquartile range]; OR: Operating Room; PACU: Post-Anesthetic Care Unit; USG: Ultrasound.

Lymphatic fistulaa

Wound infectiona

1 (7.7%)

3 (23%)

The primary surgeon rated the anesthesia on the Likert scale as "satisfied" or "extremely satisfied" on 14 occasions, and "neither satisfied nor dissatisfied", once. The technique used was classified by surgeons, when compared with general anesthesia, as "indistinguishable from general anesthesia" in 10 cases and "slightly challenging/adequate" in five occasions. On PO1, six patients classified themselves as "satisfied" and nine as "extremely satisfied". Satisfaction scores are listed in Figure 1.

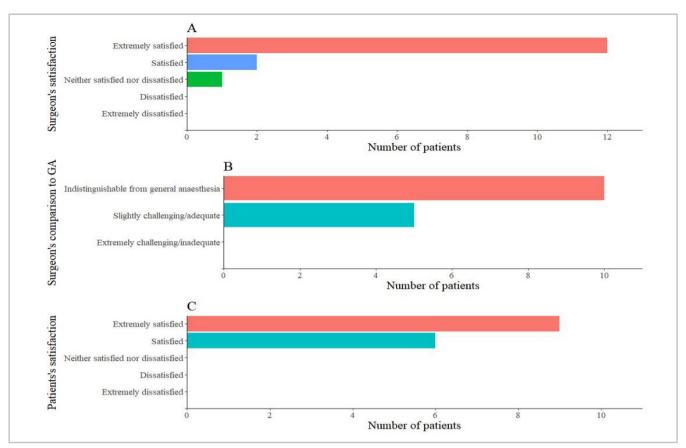

Figure 1. Surgeon's and patient's satisfaction scores. GA: General Anesthesia.

Pain scores at rest in all evaluated periods had a median of 0 (Interquartile Range 0-0), as described in Figure 2. The distribution of pain scores at 90° abduction is presented as a cumulative distribution in Figure 3. No patient developed nausea, vomiting, dizziness, or hemodynamic instability during the first 24h of followup.

The postoperative QOR-40 scores were 8.27 points higher than the preoperative scores (95% CI 1.75-14.78, p=0.017). Two patients did not return to POD30 follow-up. Thus, only 13 patients were available for analysis during this period. None of the EORTC QLQ-C30 domains achieved statistically significant difference between preoperative and postoperative scores.

DISCUSSION

In a recent systematic review, Araujo et al. compared general anesthesia with other types of anesthesia in surgical procedures for the treatment of malignant melanoma and developed a conceptual framework of potential benefits for choosing regional anesthesia². The elimination of inhalational anesthetics and high-dose opioids, associated with the use of regional anesthesia in appropriate concentrations, may improve early and late clinical outcomes and reduce costs in this population². Additionally, there have been recommendations to avoid general anesthesia during the COVID-19 pandemic. This may affect environmental exposure and ventilator-associated lung injury, possibly impacting the high mortality in the COVID-19 cancer population^{5,6}.

Few case reports have investigated the use of SPB associated with sedation as an anesthetic technique for surgical procedures in the axilla. Luo et al. described the successful association between SPB at the level of the sixth rib and brachial plexus block via interscalene approach in a patient who underwent resection of a large axillary tumor⁷. Yayik et al. used SPB superficial to the serratus anterior muscle between the fourth and fifth ribs for the resection of a giant axillary lipoma⁸. SPB with 25ml of 0.75% ropivacaine has also been effectively used for lumpectomy and axillary lymphadenectomy⁹. Jajur described a modified SPB between the second and third ribs in the midaxillary line with 10ml of 0.75% ropivacaine associated with adrenaline as effective for a patient undergoing axillary dissection¹⁰. In another case report, hypnosis and remifentanil techniques were combined with SPB superficial to the servatus anterior

muscle to perform a lateral lumpectomy and axillary dissection¹¹. Oliveira et al. described the use of SPB and supraclavicular brachial plexus block combined with sedation with dexmedetomidine and ketamine for a patient undergoing debridement of axillary necrotizing fasciitis¹². Thus, to the best of our knowledge, we describe the first prospective series assessing the feasibility of this technique for patients undergoing axillary dissection.

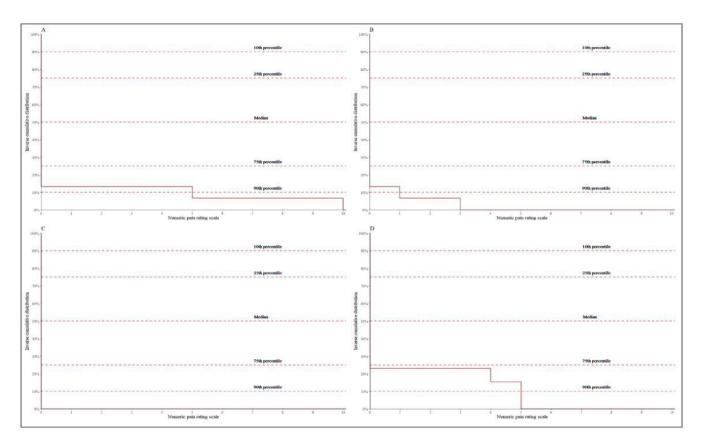

Figure 2. Cumulative distribution of resting 11-item numerical scale pain scores. The x-axis corresponds to the numeric rating scale. The y-axis corresponds to the inverse cumulative distribution of pain scores. The horizontal lines illustrate the 10th, 25th, 50th (median), 75th, and 90th percentiles. Pain scores were recorded (A) upon admission to the Post-Anesthetic Care Unit, (B) 2 hours postoperatively, (C) 24 hours postoperatively, and (D) at the 30-day post-operative visit.

Based on a cohort study that evaluated data from 2,526 patients who underwent axillary dissection due to stage III cutaneous melanoma, the identification of 10 to 15 lymph nodes in the surgical specimen is consistent with a procedure of adequate quality¹³ The number of lymph nodes obtained in the surgical procedure in the studied sample, the high levels of surgeons' satisfaction, and the comparability of surgical field conditions with general anesthesia denote the feasibility of performing this surgical procedure with this technique¹.

The blockade was performed superficially to the serratus anterior muscle in the current series of cases, at the level of the fourth rib. The block thus performed dissects and occupies the axillary lymphadenectomy surgical field, especially facilitating the resection of level I and II lymph nodes. En bloc resection of the surgical specimen and part of the local anesthetic could potentially reduce the duration of the blockade, but also the risk of toxicity. Axillary dispersion measured by anesthesiologists was evaluated as good or excellent (60%), in agreement with a cadaveric study of SPB with 40ml¹⁴, and can be improved with other techniques capable of more consistent axillary spread¹⁵.

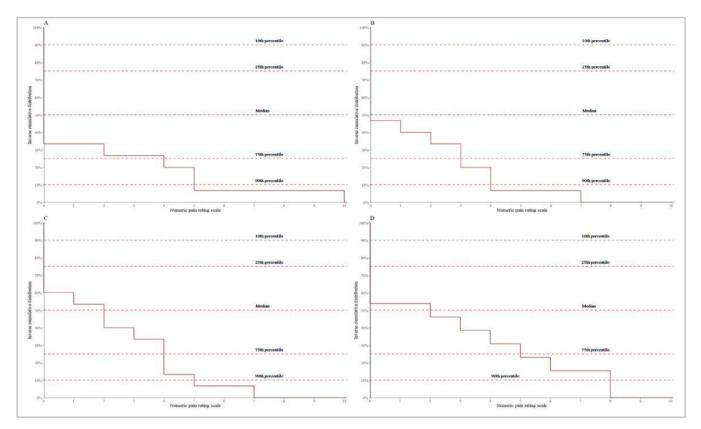

Figure 3. Cumulative distribution of pain scores on the 11-item numeric scale in 90° abduction. The x-axis corresponds to the numeric rating scale. The y-axis corresponds to the inverse cumulative distribution of pain scores. The horizontal lines illustrate the 10th, 25th, 50th (median), 75th, and 90th percentiles. Pain scores were recorded (A) upon admission to the Post-Anesthetic Care Unit, (B) 2 hours postoperatively, (C) 24 hours postoperatively, and (D) at the 30-day post-operative visit.

| | ' | , , | | |
|----------------------------|--------------|---------------|----------------------|---------|
| | Preoperative | Postoperative | Mean difference (CI) | p-value |
| QoR-40ª | 181.7 (12.1) | 190.0 (6.6) | 8.27 (1.75-14.78) | 0.017 |
| EORTC QLQ-C30 ^b | | | | |
| Overall health status / QL | 76.9 (23.1) | 78.2 (13.4) | 1.3 (-14.4-16.9) | 0.861 |
| Functional scales | | | | |
| Physical capacity | 82.0 (15.5) | 81.0 (17.0) | -1.0 (-11.1-9.1) | 0.829 |
| Functional capacity | 83.3 (21.5) | 75.6 (21.1) | -7.7 (-20.4-5.1) | 0.213 |
| Emotional capacity | 69.2 (22.7) | 78.2 (23.5) | 9.0 (-6.5-24.4) | 0.230 |
| Cognitive ability | 82.1 (17.3) | 88.3 (15.2) | 1.3 (-5.2-7.7) | 0.672 |
| Social ability | 88.5 (14.2) | 89.7 (14.5) | 1.3 (-9.9-12.5) | 0.809 |
| Symptom scales | | | | |
| Fatigue | 14.5 (20.0) | 17.9 (16.1) | 3.4 (-7.0-13.8) | 0.487 |
| Nausea and vomiting | 3.8 (7.3) | 3.8 (10.0) | 0.0 (-7.1-7.1) | 1 |
| | | | | |

| | Preoperative | Postoperative | Mean difference (CI) | p-value |
|------------------------|--------------|---------------|----------------------|---------|
| Pain | 11.5 (14.2) | 23.1 (23.1) | 11.5 (-5.6-28.7) | 0.168 |
| Dyspnoea | 5.1 (12.5) | 5.1 (18.5) | 0 (-8.2-8.2) | 1 |
| Insomnia | 20.5 (21.7) | 25.6 (36.3) | 5.1 (-16.4-26.7) | 0.613 |
| Loss of appetite | 10.3 (21.0) | 10.3 (21.0) | 0 (-8.2-8.2) | 1 |
| Constipation | 7.7 (14.6) | 20.5 (34.8) | 12.8 (-2.6-28.3) | 0.096 |
| Diarrhea | 7.7 (14.6) | 0 (0) | -7.7 (-15.5-1.1) | 0.082 |
| Financial difficulties | 28.2 (38.1) | 25.6 (38.9) | -2.6 (-15.5-10.3) | 0.672 |

Preoperative and postoperative scores were presented as mean (SD), mean difference (95% CI) and paired t-test p-value; CI: Confidence Interval; EORTC QLQ-C30: European Organization for Research and Treatment of Cancer Quality of Life Questionnaire Core 30; QoR-40: 40-item Quality of Recovery Score; ^aQoR-40 was obtained from all 15 patients at the preoperative assessment and on the first postoperative day; ^bEORTC QLQ-C30 was obtained from all 15 patients at the preoperative assessment and from 13 patients at the 30-day postoperative visit. Only 13 patients with 2 completed consultations were used for statistical analysis.

CONCLUSION

The practice of axillary lymphadenectomy using SPB without the combination with general anesthesia has potential economic, organizational, and analgesic advantages to be confirmed in clinical trials.

ACKNOWLEDGEMENTS

We thank the teams of the Anesthesiology Service and the Department of Bone and Connective Tissue Surgery at INCA for their support during the research. No external funding was received to carry out this study. Data supporting the findings of this study are available from the corresponding author, BLCA, upon request.

RESUMO

A linfadenectomia axilar é um procedimento cirúrgico padrão para tratamento de tumores de pele e partes moles no estádio III e usualmente é realizada sob anestesia geral. A presente serie de casos prospectiva tem por objetivo investigar a viabilidade da realização da linfadenectomia axilar com o uso do bloqueio do plano do músculo serrátil anterior associado a sedação endovenosa. Foram incluídos 15 pacientes no estudo. Os participantes foram recrutados e avaliados durante consulta pré-anestésica ambulatorial, acompanhados durante o dia da cirurgia, no primeiro e no trigésimo dias de pós-operatório. O bloqueio foi realizado anterior ao músculo serrátil anterior ao nível da quarta costela na linha axilar média. A sedação foi realizada com o uso de propofol, fentanil, dexmedetomidina e dextrocetamina. Não houve necessidade de conversão para anestesia geral em nenhum paciente. Os cirurgiões apresentaram resposta altamente positiva quando questionados sobre a técnica anestésica, considerando na maior parte dos casos "indistinguível" da anestesia geral. A mediana (intervalo interquartil) da dor em repouso em todos os momentos avaliados foi 0 (0-0). Além disso, nenhum paciente desenvolveu náuseas, vômitos, instabilidade hemodinâmica ou qualquer complicação relacionada à técnica empregada. O bloqueio do plano do músculo Serrátil anterior associado a sedação venosa se mostrou viável para execução de linfadenectomia axilar, entretanto ensaios clínicos adicionais são necessários para avaliar potenciais vantagens em comparação com outras técnicas.

Palavras-chave: Melanoma. Neoplasias Cutâneas. Anestesia por Condução.

REFERENCES

- Andersen KG, Jensen MB, Tvedskov TF, Kehlet H, Gärtner R, Kroman N. Persistent pain, sensory disturbances and functional impairment after immediate or delayed axillary lymph node dissection. Eur J Surg Oncol. 2013;39:31-5. doi: 10.1016/j.ejso.2012.10.010.
- 2. Araujo BLC, de Oliveira JL, Corrêa FM, Fontes LES, de Melo AC, Thuler LCS. General anaesthesia

versus other types of anaesthesia in patients undergoing surgery for treatment of cutaneous melanoma: A systematic review and meta-analysis. Eur J Dermatol 2021;31(4):473-85. doi: 10.1684/ ejd.2021.4109.

 Helander EM, Webb MP, Kendrick J, Montet T, Kaye AJ, Cornett EM, et al. PECS, serratus plane, erector spinae, and paravertebral blocks: A comprehensive review. Best Pract Res Clin Anaesthesiol. 2019;33(4):573-81. doi: 10.1016/j. bpa.2019.07.003.

- Agha RA, Sohrabi C, Mathew G, Franchi T, Kerwan A, O'Neill N, PROCESS Group. The PROCESS 2020 Guideline: Updating Consensus Preferred Reporting Of CasE Series in Surgery (PROCESS) Guidelines. Int J Surg. 2020;84:231-5. doi: 10.1016/j.ijsu.2020.11.005.
- Melo AC, Thuler LCS, Silva JL, Albuquerque LZ, Pecego AC, Rodrigues L, et al. Cancer inpatients with COVID-19: A report from the Brazilian National Cancer Institute. PLOS ONE. 2020;15:e0241261. doi: 10.1371/journal.pone.0241261.
- Shanthanna H, Uppal V. Surgery during the COVID-19 pandemic. Lancet. 2020;396:e74. doi: 10.1016/S0140-6736(20)32279-0.
- Luo R, Gu Y, Deng X, Wu W, Yao Y. Giant axillary tumor resection using ultrasoundguided interscalene brachial plexus block and serratus anterior plane block. J Int Med Res. 2020;48:0300060520954719. doi: 10.1177/0300060520954719.
- Yayik AM, Ahiskalioglu A, Celik EC, Celik S, Inaloz A. Awake axillary giant lipoma excision under serratus plane block. Braz J Anesthesiol. 2018;68:540-1. doi: 10.1016/j.bjan.2018.03.008.
- 9. Pedrosa FP, Cravo H. Serratus Anterior Plane Block for Awake Breast Surgery: A Case Report.

A A Pract 2020;14(14):e01354. doi: 10.1213/ XAA.00000000001354.

- Jajur S, Manickam B. Modified serratus plane block for axillary lymph node dissection. J Clin Anesth. 2021;75:110416. doi: 10.1016/j. jclinane.2021.110416.
- Fuzier R, Achelous S, Salvignol G, Jouve E. Hypnosis and Axillary Compartment Block for Breast Cancer Surgery: A Case Report. A A Case Rep 2017;9:81-3. doi: 10.1213/XAA.00000000000532.
- Oliveira LSG, Chaves RA. Debridement of axillary necrotizing fasciitis under anesthetic blocks of the serratus plane and supraclavicular brachial plexus: a case report. Braz J Anesthesiol. 2021;S0104-0014(21)00143-3. doi: 10.1016/j. bjane.2021.02.055.
- Rossi CR, Mozzillo N, Maurichi A, Pasquali S, Macripò G, Borgognoni L, et al. Number of Excised Lymph Nodes as a Quality Assurance Measure for Lymphadenectomy in Melanoma. JAMA Surg. 2014;149:700-6. doi: 10.1001/ jamasurg.2013.5676.
- Biswas A, Castanov V, Li Z, Perlas A, Kruisselbrink R, Agur A, et al. Serratus Plane Block: A Cadaveric Study to Evaluate Optimal Injectate Spread. Reg Anesth Pain Med. 2018;43:854-8. doi: 10.1097/ AAP.00000000000848.

Received in: 19/06/2022 Accepted for publication: 19/09/2022 Conflict of interest: no. Funding source: none.

Mailing address: Bruno Luís de Castro Araujo

E-mail: brunoaraujomed@yahoo.com.br

