Revista da Sociedade Brasileira de Medicina Tropical

Journal of the Brazilian Society of Tropical Medicine Vol.:54 | (e0469-2021) | 2021



https://doi.org/10.1590/0037-8682-0469-2021

Images in Infectious Diseases

COVID-19-associated leukoencephalopathy and brain microhemorrhages

João Vitor Sabino^[1], Eduardo Sellan Lopes Gonçales^[2] and Fabiano Reis^[2]

[1]. Universidade Estadual de Campinas, Faculdade de Ciências Médicas, Departamento de Radiologia, Campinas, SP, Brasil. [2]. Universidade Estadual de Campinas, Faculdade de Ciências Médicas, Departamento de Clínica Médica, Campinas, SP, Brasil.

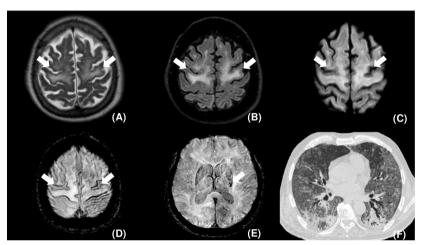

FIGURE 1: Axial T2 (A), FLAIR (B), and diffusion (C) weighted images demonstrating symmetric diffuse hyperintensity (arrows) and mild restricted diffusion (arrows) involving the subcortical white matter in the precentral gyrus and the posterior portions of the superior and middle frontal gyrus. Axial susceptibility-weighted images, (D) and (E), depict punctate microhemorrhagic foci on the cortical surface of the precentral gyrus, middle frontal gyrus, and superior frontal gyrus (arrows in D) and in the posterior limb of the internal capsule (arrow in E). Chest CT, pulmonary window, axial: diffuse areas of ground-glass opacities and consolidations (F).

The dissemination and persistence of coronavirus disease 2019 (COVID-19) worldwide have increased recognition of the ability of this disease to cause brain lesions. Herein, we describe a patient with COVID-19-associated leukoencephalopathy with microhemorrhages, a pattern that has been previously described^{1,2}.

A 62-year-old male patient with hypertension (managed with losartan, 100 mg/day) presented with upper respiratory symptoms that persisted for seven days, along with myalgia. Real-time reverse-transcription polymerase chain reaction testing of a nasopharyngeal swab sample confirmed SARS-CoV-2 infection. The patient was on

Corresponding author: Fabiano Reis. e-mail: fabianoreis2@gmail.com https://orcid.org/0000-0003-2256-4379 Received 10 August 2021

Accepted 19 August 2021

mechanical ventilation for 37 days, and the lowest recorded blood oxygen saturation level was 90%. The platelet count was normal (311,000/mL).

A brain magnetic resonance imaging (MRI) scan showed confluent symmetric T2 hyperintensity and restricted diffusion in the subcortical white matter of the precentral gyrus and the centrum semiovale, with small punctate hemorrhagic foci in the posterior limb of the left internal capsule and the subcortical white matter (Figure 1 A-E). Chest computed tomography revealed ground-glass opacities and consolidations in both lungs (Figure 1F). The patient died three days after MRI.

Although the findings in this case were nonspecific and may be observed in vasculitides^{1,3}, acute hemorrhagic encephalomyelitis¹ and delayed post-hypoxic leukoencephalopathy², leukoencephalopathy, and microhemorrhages in critically ill patients with COVID-19



may be related to demyelination, endothelial lesions, and cytokine release syndrome^{1,2}. These lesions may be viewed as potential late brain complications of COVID-19 in patients with a diminished mental status, and these patients usually have a poor prognosis^{1,2}.

ACKNOWLEDGMENTS

We offer our deepest thanks to the institutions that provided technical support for the development and implementation of this study.

AUTHORS' CONTRIBUTION

JVS: Conception and design of the study, Drafting the article, Acquisition of data; ESLG: Conception and design of the study, Analysis and interpretation of data, Final approval of the version to be submitted; FR: Conception and design of the study, Acquisition of data, Drafting the article, Final approval of the version to be submitted.

FINANCIAL SUPPORT

None.

ORCID

João Vitor Sabino: 0000-0002-2856-9843

Eduardo Sellan Lopes Gonçales: 0000-0002-0180-4292

Fabiano Reis: 0000-0003-2256-4379

REFERENCES

- Sachs JR, Gibbs KW, Swor DE, Sweeney AP, Williams DW, Burdette JH, et al. COVID-19-associated leukoencephalopathy. Radiology. 2020;296(3):E184-E185.
- Radmanesh A, Derman A, Lui YW, Raz E, Loh JP, Hagiwara M, et al. COVID-19-associated diffuse leukoencephalopathy and microhemorrhages. Radiology. 2020; 297(1):E223-E227.
- 3. de Amorim JC, Torricelli AK, Frittoli RB, Lapa AT, Dertkigil SSJ, Reis F, et al. Mimickers of neuropsychiatric manifestations in systemic lupus erythematosus. Best Pract Res Clin Rheumatol. 2018; 32(5):623-39.